

### **ARAŞTIRMA / RESEARCH**

# Efficacy of boric acid therapy in a *pseudomonas aeruginosa*-induced chronic otitis media model in rats

Sıçanlarda *pseudomonas aeruginosa* ile indüklenen kronik otitis media modelinde borik asit tedavisinin etkinliği

Abdulkadir Şahin¹℗, Ayhan Kars₂℗, Korhan Kılıc¹℗, Muhammed Sedat Sakat¹℗, Sinan Köyceğiz³℗, Serkan Yıldırım⁴℗

<sup>1</sup>Ataturk University Faculty of Medicine, Department of Otorhinolaryngology, Erzurum, Turkey <sup>2</sup>Kastamonu University Faculty of Medicine, Department of Otorhinolaryngology, Kastamonu, Turkey <sup>3</sup>Maresal Cakmak State Hospital, Department of Otorhinolaryngology, Erzurum, Turkey <sup>4</sup>Ataturk University Faculty of Veterinary, Department of Pathology, Erzurum, Turkey

Cukurova Medical Journal 2022;47(3):1163-1171

Öz

#### Abstract

**Purpose:** Chronic otitis media (COM) is one of the common infectious diseases of the middle ear caused by bacterial or viral pathogens. The purpose of the present study was to investigate the efficacy of boric acid (BA) in the treatment of COM by comparing topical 4% and 8% BA applications with systemic ciprofloxacin in a *Pseudomonas aeruginosa* (*P. aeruginosa*) inoculation-induced model of COM in rats.

**Materials and Methods:** Forty-two Sprague Dawley rats were divided into seven equal groups. The COM model was created with *P. aeruginosa*. Clinical, histopathological and, immunohistochemical comparisons were performed between the control, COM, topical 4% and 8% BA treatment, a systemic ciprofloxacin treatment, and topical 4% and 8% BA contact groups.

**Results:** In the COM model, moderate edema, inflammation, degeneration and moderate tumor necrosis factor-alpha (TNF- $\alpha$ ) expression were detected with the application of 4% BA. Mild edema, inflammation, degeneration, and mild TNF- $\alpha$  expression were detected with 8% BA application.

**Conclusion:** Both 4% and 8% BA treatment provided significant clinical, histopathological and immunohistochemical improvement. The application of 8% BA was found to exhibit greater therapeutic efficacy, with no harmful effect on the middle ear mucosa.

Keywords:. Boric acid, chronic otitis media, *pseudomonas* aeruginosa, rat, tumor necrosis factor-alpha

Amaç: Kronik otitis media (KOM), bakteriyel veya viral patojenlerin neden olduğu orta kulağın sık görülen enfeksiyöz hastalıklarından biridir. Bu çalışmanın amacı, sıçanlarda *Pseudomonas aeruginosa* (*P. aeruginosa*) ile indüklenen KOM modelinde topikal %4'lük ve %8'lik borik asit (BA) uygulamasını sistemik siprofloksasin ile karşılaştırarak KOM tedavisinde borik asidin etkinliğini araştırmaktır.

Gereç ve Yöntem: 42 Sprague Dawley cinsi sıçan 7 eşit gruba ayrıldı. *P. aeruginosa* ile KOM modeli oluşturuldu. Kontrol grubu, KOM grubu, topikal %4'lük ve %8'lik BA tedavi grubu, sistemik siprofloksasin tedavi grubu ve topikal %4'lük ve %8'lik BA temas grubu arasında klinik, histopatolojik ve immünohistokimyasal karşılaştırmalar yapıldı.

**Bulgular:** KOM modelinde %4'lük BA uygulaması ile orta derecede ödem, enflamasyon, dejenerasyon ve orta derecede tümör nekroz faktör-alfa (TNF- $\alpha$ ) ekspresyonu tespit edildi. %8'lik BA uygulaması ile hafif ödem, inflamasyon, dejenerasyon ve hafif TNF- $\alpha$  ekspresyonu tespit edildi.

**Sonuç:** %4'lük ve %8'lik BA tedavisinin önemli klinik, histopatolojik ve immünohistokimyasal iyileşme sağladığı görüldü. %8'lik BA uygulamasının daha yüksek tedavi etkinliğine sahip olduğu ve orta kulak mukozasına zararlı bir etkisinin olmadığı gösterildi.

Anahtar kelimeler: Borik asit, kronik otitis media, pseudomonas aeruginosa, sıçan, tümör nekroz faktörü-alfa

Yazışma Adresi/Address for Correspondence: Dr. Abdulkadir Sahin, Ataturk University Faculty of Medicine, Department of Otorhinolaryngology, Erzurum, Turkey E-mail: sahinacademy@gmail.com Geliş tarihi/Received: 05.06.2022 Kabul tarihi/Accepted: 08.08.2022 Sahın et al.

# INTRODUCTION

Otitis media (OM), one of the most common infectious diseases, particularly in developing countries, is caused by bacterial or viral pathogens in the middle ear<sup>1,2</sup>. The prevalence in different regions and ethnic groups can range between 0.4% and 46%, and it can be seen in all age groups<sup>3,4</sup>. Chronic OM (COM) is characterized by a perforated tympanic membrane, a persistent discharge from the middle ear, and hearing loss<sup>1,5</sup>. Bacteria can be isolated from the purulent discharge in at least 70% of cases of COM<sup>4</sup>. These patients frequently seek medical assistance and use antibiotics5. Significant intra- and extracranial complications such as hearing loss, meningitis, brain abscess, and facial nerve paralysis may develop in patients treated inappropriately or left untreated<sup>5,6</sup>.

COM generally derives from bacterial infections<sup>7</sup>. In refractory COM, otorrhea is thought to derive from a biofilm layer caused by bacteria<sup>8</sup>. *Pseudomonas aeruginosa* (*P. aeruginosa*) is reported to be the most widely isolated pathogen in COM<sup>9</sup>. *P. aeruginosa* adheres to the damaged epithelium caused by COM in the middle ear mucosa, and can produce a biofilm<sup>5</sup>. Local antibiotics and topical agents are employed to treat the condition. One of the most frequently used antibiotics in that context is ciprofloxacin<sup>10</sup>. Systemic antibiotics are also used in COM in case of unsuccessful treatment or intracranial compression<sup>7</sup>. Ciprofloxacin is the most effective and important of the systemic antibiotics against *P. aeruginosa* infections<sup>9,11</sup>.

Pathogen resistance to antibiotics is an important problem in the treatment of COM infections<sup>12</sup>. Antiseptic and acidic topical agents are also employed in treatment, in addition to antibiotics<sup>13</sup>. Due to its mildly acidic nature, the outer ear canal is bacteriostatic in character. Lowering pH in COM may be beneficial to treatment by enhancing this bacteriostatic character<sup>3</sup>. The advantages of topical applications in otology include high concentrations being achieved in the area of application, the fact that no side-effects are caused, and lower bacterial resistance. However, topical agents can also give rise to vestibular complications by passing from the middle ear to the inner ear through the round window<sup>13</sup>.

Boric acid (BA) is a weak acid with antiseptic properties used as an insecticide, preservative, lubricant, and industrial agent. It can be used in the treatment of small cuts and burns, aphthous lesions, in cases with discharge such as gonorrhea vaginitis, and cystitis, and to treat middle ear infections. It is frequently employed in the form of a 4% solution prepared with 70% alcohol or distilled water<sup>13</sup>.

To the best of our knowledge, no previous studies have used an 8% BA solution and examined its effectiveness against *P. aeruginosa* causing refractory COM infection. As a result, this research hypothesizes that in the treatment of COM, 8% BA application may be more effective than 4% BA application without creating additional side effects.

The purpose of the present study was to investigate the efficacy of BA in treatment of COM by comparing topical 4% and 8% BA applications with systemic ciprofloxacin in a *P. aeruginosa* inoculationinduced model of COM in rats.

#### MATERIALS AND METHODS

#### Animals

Approval for the study was granted by the Ataturk University Animal Experiments Local Ethical Committee (date: 27.12.2018, decision no: 237). The research was conducted in conformity with the principles concerning laboratory animals set out in the Declaration of Helsinki14. The study was performed in the Ataturk University Medical Experimental Application and Research Center (ATADEM) Erzurum, Turkey. Forty-two healthy female Sprague Dawley rats weighing a mean 220-250 g were included in the study. All animals were treated in accordance with the applicable animal protection laws and experimental ethical principles. Throughout the study, the rats were housed in transparent plastic cages in a well-ventilated environment in a 12-h light: dark cycle, at a mean temperature of 23º C and mean humidity of 42%. The rats were fed with standard chow, and no weight loss or death were observed during the study. The animals were divided into seven groups of six rats each. All rats' otoscopic examinations were evaluated as normal.

# Experimental protocol and drug administration

Following clinical evaluations, general anesthesia was administered with intraperitoneal (i.p.) administration of ketamine hydrochloride (Ketalar vial, Pfizer, Istanbul, Turkey) 40 mg/kg + xylazine hydrochloride (Rompun vial, Bayer, Istanbul) 10 mg/kg. Procedures

were performed under sterile conditions by the same surgeon. Rats were randomly assigned into seven groups of six animals each. Since alcohol has been shown to exhibit ototoxic effects in perforated ears in some studies, BA solutions prepared with distilled water were employed in the present research<sup>15,16</sup>. The tympanic membranes of 24 rats not belonging to the control or BA contact groups were perforated 50% bilaterally. Using a dental injector, 0.1 ml 1x108 colony P. aeruginosa strains (ATCC-27853) were then inoculated into the middle ear via the perforation. The same procedure was repeated one week subsequently. The rats were then observed without treatment for the next three weeks. COM and purulent discharge from the outer ear canal were subsequently observed otomicroscopy at examinations. P. aeruginosa was isolated in cultures.

The study design was as follows:

Group 1, the control group: (n=6; 12 temporal bones): these six rats were defined as the control group.

Group 2, the COM group: (COM, n=6; 12 temporal bones): the tympanic membranes of these six rats were perforated by 50%, after which COM was induced through injection of *P. aeruginosa*.

Group 3, the COM and 4% BA treatment group: (COM-%4 BA, n=6; 12 temporal bones): six rats were treated with topical BA following COM induction; 1 ml 4% BA was applied topically to the middle ear through the outer ear canal for 14 days.

Group 4, the COM and 8% BA treatment group: (COM- %8 BA, n=6; 12 temporal bones): six rats were treated with topical BA following COM induction; 1 ml 8% BA was applied topically to the middle ear through the outer ear canal for 14 days.

Group 5, the COM and ciprofloxacin treatment group: (COM-ciprofloxacin, n=6; 12 temporal bones): six rats were treated with systemic ciprofloxacin following COM induction; 20 mg/kg i.p. ciprofloxacin was administered for 14 days.

Group 6, the group receiving 4% BA administration to the healthy middle ear: (Healthy middle ear-4% BA, n=6; 12 temporal bones): The tympanic membranes of the six rats in this group were perforated by 50%, after which 4% topical BA was applied to the middle ear. One milliliter of 4% BA was applied topically via the outer ear canal for 14 days. Group 7, the group receiving 8% BA administration to the healthy middle ear: (Healthy middle ear-8% BA, n=6; 12 temporal bones): The tympanic membranes of the six rats in this group were perforated by 50%, after which 8% topical BA was applied to the middle ear. One milliliter of 8% BA was applied topically via the outer ear canal for 14 days.

At the end of the study the rats were euthanized under general anesthesia with thiopental sodium (80 mg/kg Pentothal; Abbott, Campoverde di Aprilia, Italy). The temporal bones were then removed, and the middle ear mucosa were dissected. The specimens were set aside for histopathological and immunohistochemical examination. Histopathological and immunohistochemical examination were performed by the same pathologist who was unaware of the rat groups.

#### Histopathological examination

Ear tissue specimens collected at necropsy for histopathological evaluation were fixed in 10% formalin solution for 48 h. The tissues were then decalcified. Following routine bone tissue procedures, the specimens were embedded in paraffin blocks, sections 4  $\mu$ m in thickness being taken from each block. The preparates made ready for histopathological analysis were stained with hematoxylin-eosin (H&E) and examined under a light microscope (Olympus BX-51; Olympus, Tokyo, Japan). Histopathological findings in the studied sections were graded on the basis of their severity none (-), mild (+), moderate (++), or severe (+++).

# Immunohistochemical examination

All sections were placed onto slides containing adhesive (poly-L-Lysine) for immunoperoxidase were passed through xylol and alcohol series. After washing with PBS, the sections were kept for 10 min in 3% H<sub>2</sub>O<sub>2</sub> for endogenous peroxidase inactivation. Following treatment with antigen retrieval solution in a microwave at 500 Watts for 2x5 min in order to reveal antigens in the tissues, the specimens were left to cool. The tissues were then incubated with tumor necrosis factor alpha (TNF-α) (Catalog no. sc-52746, diluent ratio: 1/100 Santa Cruz, EU) for 30 min at 37° C in order to detect inflammation. The tissues accordance with were treated in the immunohistochemistry kit procedure (Abcam IHC HRP/DAB Detection kit). 3-3' Diaminobenzidine (DAB) was used as the

chromogen. Background staining was performed using H&E. The sections were then graded depending on their immune positivity – none (-), mild (+), moderate (++), or severe (+++).

#### Statistical analysis

Statistical analyses were performed on Statistical Package for the Social Sciences (SPSS) version 20.0 software (IBM Corporation, New York, NY, USA). The non-parametric Kruskal-Wallis test was used to analyze differences in data obtained semiquantitatively at histopathological examination between the groups, and the Mann Whitney U test was used for two-group comparisons. p values <0.05 were regarded as significant for all tests.

# RESULTS

#### **Clinical findings**

The ears of all rats were examined after the study. The clinical findings were as follows:

Group 1 (Control): The external auditory canals were dry and the tympanic membranes were intact in the 12 ears of the six rats in this group.

Group 2 (COM): Purulent discharge was present together with tympanic membrane perforation in the 12 ears of the six rats in this group. Group 3 (COM+4% BA): The tympanic membranes of the 12 ears were perforated. The external auditory canals were dry, and wetness was present in the middle ear cavity in eight ears, while purulent discharge was also present in the external auditory canal in four.

Group 4 (COM+8% BA): Tympanic membranes of the 12 ears were perforated. The external auditory canal was dry in 11 ears, with wetness being detected only in the middle ear cavity. Discharge reaching the external auditory canal was present in one ear.

Group 5 (COM+ ciprofloxacin): The tympanic membranes were perforated in all 12 ears. The external auditory canals were dry in seven ears, with wetness in the middle ear cavity. Purulent discharge also was also observed in the external auditory canal in five ears.

Group 6 (Healthy+4% BA): All tympanic membranes were perforated. Wetness was observed only in the middle ear cavities of all rats.

Group 7 (Healthy+8% BA): The tympanic membranes of all 12 ears were perforated. Wetness was present only in the middle ear cavities of all rats.

#### Histopathological findings

The histopathological findings are summarized in Table 1 and Figure 1, and the immunohistochemical findings in Table 1 and Figure 2.

	Thickening of the tympanic membrane	Inflammation and edema in the submucosa	Degeneration and desquamation of the mucosa	Inflammation in the tympanic cavity	TNF-α expression
Group 1	-	-	-	-	-
Group 2	+++	+++	+++	+++	+++
Group 3	++	++	++	++	++
Group 4	+	+	+	+	+
Group 5	+	++	+	+	+
Group 6	-	-	-	-	-
Group 7	-	-	-	-	-

Table 1. Scoring of histopathological and immunohistochemical findings in middle ear tissues

Group 1 (Control): Examination of the ear tissue specimens from the rats in this group revealed a normal histological appearance (Figure 1-A).

Group 2 (COM): Ear tissue specimens from this group exhibited revealed severe exudate in the tympanic cavity, debris consisting of exfoliated epithelium, neutrophils and leukocytes, and thickening caused by severe edema in the tympanic membrane (Figure 1-B). In addition, severe edema in the middle ear submucosa, inflammation, hyperemia in vessels, and desquamation and degeneration in the mucosal epithelia were also observed (Figure 1-C).

Group 3 (COM + 4% BA): Histopathological examination of the middle ear tissue specimens from

#### Cilt/Volume 47 Yıl/Year 2022

this group revealed thickening due to moderate edema and inflammation in the tympanic membrane, moderate inflammation and edema in the middle ear submucosa, and moderate degeneration in the mucosal epithelia (Figure 1-D). A statistically significant difference was determined compared to the COM group (p<0.05).

Group 4 (COM + 8% BA): The middle ear tissue specimens from this group exhibited mild thickening in the tympanic membrane, very mild inflammation in the submucosa, and mild degeneration in the mucosal epithelia (Figure 1-E). A statistically significant difference was determined compared to both the COM group and the 4% BA group (p<0.05).

Group 5 (COM + ciprofloxacin): Histopathological examination of the middle ear tissue specimens from this group revealed mild thickening in the tympanic membrane, mild degeneration in the middle ear mucosa, and mild edema and inflammation in the submucosa (Figure 1-F). A statistically significant difference was determined compared to the COM group (p<0.05).

Group 6 (Healthy ear + 4% BA): a normal histological appearance was observed in this group (Figure 1-G).

Group 7 (Healthy ear + 8% BA): Histopathological examination of the middle ear tissue specimens from this group also revealed a normal histological appearance (Figure 1-H).

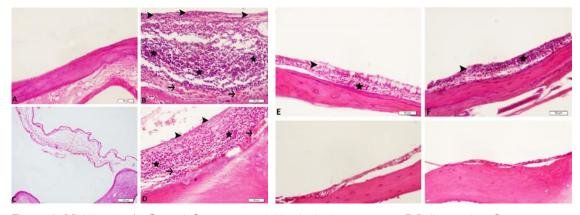

Figure 1. Middle ear, A: Control Group, normal histological appearance, B:Inflammation Group, severe degeneration at mucosal epithelium (arrow heads), severe inflammation at submucosa (asterisks), hyperemia (arrows), C: severe thickening of tympanic membrane, D:Inflammation+ 4% BA Group, moderate inflammation at submucosa (asterisks), moderate degeneration at epithelium of mucosa (arrow heads), hyperemia (arrows), E: Inflammation + 8% BA Group, mild inflammation at submucosa (asterisk), mild degeneration at epithelium of mucosa (arrow heads), F: Inflammation + Cipro Group, mild degeneration at epithelium of mucosa (arrow heads), mild inflammation at submucosa (asterisks), G: Healthy + 4% BA Group, normal histological appearance, H: Healthy + 8% BA Group, normal histological appearance, H&E, Bar: 50  $\mu$ m.

#### Immunohistochemical findings

Group 1 (Control): Immunohistochemical examination of the middle ear tissue specimens from this group revealed negative TNF- $\alpha$  expression (Figure 2-A).

Group 2 (COM): Immunohistochemical examination of the middle ear tissue specimens from this group revealed severe TNF- $\alpha$  expression in inflammatory cells in the submucosa, mucosal epithelia, and debris (Figure 2-B). Group 3 (COM + 4% BA): The middle ear tissue specimens from this group exhibited moderate TNF- $\alpha$  expression in neutrophils and leukocytes in the submucosa and mucosal epithelia (Figure 2-C). A statistically significant difference was determined compared to the COM group (p<0.05).

Group 4 (COM + 8% BA): Immunohistochemical examination of the middle ear tissue specimens from this group revealed mild TNF- $\alpha$  expression in neutrophils and leukocytes in the submucosa and mucosal epithelia (Figure 2-D). A statistically

Sahın et al.

significant difference was determined compared to both the COM group and the 4% BA group (p<0.05).

Group 5 (COM + ciprofloxacin): Immunohistochemical examination of the middle ear tissue specimens from this group revealed mild TNF- $\alpha$  expression in neutrophils and leukocytes in the submucosa and mucosal epithelia (Figure 2-E). A statistically significant difference was determined compared to the COM group (p<0.05).

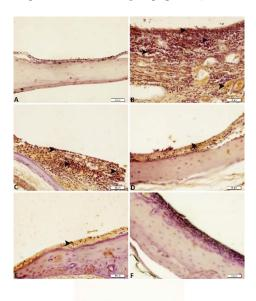

Group 6 (Healthy ear + 4% BA): The middle ear tissue specimens from this group exhibited negative TNF- $\alpha$  expression (Figure 2-F).

Group 7 (Healthy ear + 8% BA): TNF- $\alpha$  expression was also evaluated as negative in this group (Figure 2-G).



Figure 2. Middle ear, A: Control Group, Negative TNF- $\alpha$  expression, B: Inflammation Group, severe TNF- $\alpha$  expression at epithelium of mucosa and inflammatory cells at submucosa (arrow heads), C: Inflammation + 4% BA Group, moderate TNF- $\alpha$  expression at epithelium of mucosa and inflammatory cells at submucosa (arrow heads), D: Inflammation + 8% BA Group, mild TNF- $\alpha$  expression at inflammatory cells (arrow heads), E: Inflammation + Cipro Group, mild TNF- $\alpha$  expression at inflammatory cells (arrow heads), F: Healthy + 4% BA Group, Negative TNF- $\alpha$  expression, G: Healthy + 8% BA Group, Negative TNF- $\alpha$  expression, H&E, Bar: 50 µm.

# DISCUSSION

To the best of our knowledge, no previous studies have employed an 8% BA solution in an experimental COM model. This study investigated the effectiveness of topical 4% and 8% solutions of the antiseptic agent BA against *P. aeruginosa* in an experimental COM model. The fact that bacteria such as *P. aeruginosa* exhibit different resistance patterns in COM, an important health problem, may result in failure of treatment.<sup>5</sup> Studies investigating the treatment of COM have examined the therapeutic options and have reported that topical agents are more effective than systemic ones<sup>17,18</sup>. Topical antiseptics can be as efficacious as topical antibiotics in the treatment of COM. In addition, topical antibiotics entail various disadvantages, such as high cost, requiring patient compliance, and the development of resistance. BA is a less costly alternative to topical antibiotics and exhibits bactericidal and bacteriostatic effects against *P. aeruginosa*<sup>1</sup>.

BA solution has been shown to be safe and effective in the treatment of suppurative OM in children<sup>18</sup>. BA prevents the formation of the biofilm produced by bacteria that makes COM more refractory to antimicrobial agents1. A study evaluating the bactericidal effect of BA reported no bactericidal effect at concentrations of 0.5%, 0.75%, or  $1\%^{19}$ . Another study showed that the use of 3% BA in patients with COM inhibited the growth of P. aeruginosa<sup>20</sup>. Research in which BA was employed at concentrations of 2%, 4%, and 6% showed that its antibacterial effectiveness increased in line with the degree of concentration<sup>21</sup>. The BA concentration has therefore been linked to its antibacterial efficacy<sup>1</sup>. Similarly in the present study, 8% BA emerged as then 4% BA at clinical, effective more histopathological immunohistochemical and examinations. It may thus be concluded that the therapeutic effectiveness of BA increases in line with the concentration.

Previous studies have also investigated BA ototoxicity<sup>15</sup>. A guinea pig study reported that BA solution prepared with 70% alcohol exhibited ototoxic effects on auditory brainstem responses (ABRs)<sup>22</sup>. Another study involving guinea pigs also showed that BA solutions prepared with 40% and 60% alcohol exhibited ototoxic effects on ABRs23. In addition, a different study showed that the application of topical BA to the rat middle ear is safe for the inner ear<sup>15</sup>. A study involving two groups, one with BA powder application and one without, determined no statistically significant difference between the two groups in terms of distortion product otoacoustic emission (DPOAE)13. A study of children with suppurative OM reported that BA prepared with 70% alcohol was effective in treatment and did not impact on hearing thresholds18. No adverse effect of 4% or 8% BA solutions applied to healthy ears were observed at histopathological and immune histochemical examinations in the present study. It may therefore be concluded that BA solution can be safely used in patients with OM.

Due to their broad antimicrobial efficacy and ototoxic effects, quinolones began being employed in the treatment of middle ear infections. However, no consensus was achieved regarding whether topical or systemic therapies were more effective in COM<sup>9</sup>. One study described topical antibiotic as the first-line treatment and that due to its side-effect profile and antibiotic resistance, intravenous antibiotherapy was disadvantageous<sup>24</sup>. Another study reported that 88%

of 25 P. aeruginosa strains were resistant to ciprofloxacin<sup>5</sup>. In other research, ciprofloxacin was applied in oral or oral + topical form. Orally applied systemic ciprofloxacin was reported to make no positive contribution to treatment, and in contrast led Other systemic side-effects9. research to recommended that floroquinolones should not be used as first-line treatment in COM7. Additional therapeutic alternatives are therefore needed, in addition to ciprofloxacin, described as the most important and effective agent in P. aeruginosa infections<sup>11</sup>. Both 4% and 8% BA were found to be effective against P. aeruginosa in the present study. In addition, 8% BA also exhibited similar efficacy against P. aeruginosa to that of ciprofloxacin. The equivalent efficacy revealed in the study suggested that topical BA application may be more advantageous then systemic ciprofloxacin therapy in terms of preventing the development of resistance.

Levels of the pro-inflammatory cytokine tumor necrosis factor-alpha (TNF- $\alpha$ ) have been reported to increase in both the acute and chronic periods of OM<sup>25</sup>. TNF- $\alpha$  has also been reported to increase microvascular permeability and to cause neutrophil infiltration and subepithelial edema<sup>26</sup>. TNF- $\alpha$ expression was similar in the COM groups in the present study. The decrease in TNF- $\alpha$  expression observed at immunohistochemical examination in our treatment groups shows that both BA and systemic ciprofloxacin suppress inflammation in COM.

The principal limitation of this study is that potential ototoxicity status in rats was not examined using tests such as ABR and DPOAE. Another limitation is the absence of a topical ciprofloxacin group.

The effectiveness of BA at high concentrations in COM has been shown in previous studies, although to the best of our knowledge no previous research has employed 8% BA. The results of this study showed the antimicrobial efficacy of 4% and 8% BA against P. aeruginosa, reported as the most widespread pathogen in experimentally-induced COM in rats. Eight percent BA was found to exhibit similar effects to those of systemic ciprofloxacin at clinical, and histopathological immunohistochemical examination. We therefore think that BA can be used instead of systemic ciprofloxacin, with its high sideeffect and resistance profile, in COM resulting from P. aeruginosa. Whether or not 8% BA causes ototoxicity might usefully be investigated in future studies.

Sahın et al.

Cukurova Medical Journal

Etik Önay: Bu çalışma için Atatürk Üniversitesi Rektörlüğü Hayvan Deneyleri Yerel Etik Kurulu Başkanlığının 27.12.2018 tarih ve 13-237 sayılı karan ile etik onay alınmıştır.

Hakem Değerlendirmesi: Dış bağımsız.

Çıkar Çatışması: Yazarlar çıkar çatışması olmadığını beyan etmişlerdir. Finansal Destek: Yazarlar finansal destek almadıklarını beyan etmişlerdir.

Yazarın Notu: We want to thank to Mr. Carl Austin Nino Rossini for his precious contribution.

Author Contributions: Concept/Design : AS, AK, KK, MSS, SK, SY; Data acquisition: AS, AK, KK, MSS, SK, SY; Data analysis and interpretation: AS, AK, KK, MSS, SK, SY; Drafting manuscript: AS, AK, MSS; Critical revision of manuscript: AS, AK, MSS, SK, SY; Final approval and accountability: AS, AK, KK, MSS, SK, SY; Technical or material support: AS, AK, KK, MSS, SK, SY; Supervision: AS, AK, KK, MSS, SK, SY; Securing funding (if available): n/a.

Ethical Approval: Ethical approval was obtained for this study by the decision of the Local Ethics Committee for Animal Experiments of the Rectorate of Ataturk University dated 27.12.2018 and numbered 13-237. **Peer-review:** Externally peer-reviewed.

Conflict of Interest: Authors declared no conflict of interest.

Financial Disclosure: Authors declared no financial support Acknowledgement: Sayın Carl Austin Nino Rossini'ye değerli katkılarından dolayı teşekkür etmek istiyoruz.

#### REFERENCES

- Adriztina I, Adenin LI, Lubis YM. Efficacy of boric acid as a treatment of choice for chronic suppurative otitis media and its ototoxicity. Korean J Fam Med. 2018;39:2-9.
- Sun PP, Won J, Choo-Kang G, Li S, Chen W, Monroy GL et al. Inactivation and sensitization of *pseudomonas* aeruginosa by microplasma jet array for treating otitis media. NPJ Biofilms Microbiomes. 2021;7:48.
- Van Straten AF, Blokland R, Loock JW, Whitelaw A. Potential ototopical antiseptics for the treatment of active chronic otitis media: an in vitro evaluation. Otol Neurotol. 2020;41:1060-5.
- Birdane L, Muluk NB, Cingi C, Burukoglu D, Fidan V, Incesulu A. Evaluation of the efficacy of curcumin in experimentally induced acute otitis media in rats. Ann Otol Rhinol Laryngol. 2014;123:325-32.
- Sahu MC, Swain SK, Kar SK. Genetically diversity of pseudomonas aeruginosa isolated from chronic suppurative otitis media with respect to their antibiotic sensitivity pattern. Indian J Otolaryngol Head Neck Surg. 2019;71:1300-8.
- Aydogan F, Tastan E, Aydın E, Senes M, Akgedik S, Berkem R et al. Antioxidant role of selenium in rats with experimental acute otitis media. Indian J Otolaryngol Head Neck Surg. 2013;65:541-7.
- Xu J, Du Q, Shu Y, Ji J, Dai C. Bacteriological profile of chronic suppurative otitis media and antibiotic susceptibility in a tertiary care hospital in Shanghai, China. Ear Nose Throat J. 2021;100:391-6.
- 8. Ersoy Callioğlu E, Bercin S, Basdemir G, Kiris M, Tatar I, Tuzuner A et al. The effect of N-acetyl

cysteine on biofilm layers in an experimental model of chronic otitis media. Acta Otorhinolaryngol Ital. 2020;40:457-62.

- Onali MA, Bareeqa SB, Zia S, Ahmed SI, Owais A, Ahmad AN. Efficacy of empirical therapy with combined ciprofloxacin versus topical drops alone in patients with tubotympanic chronic suppurative otitis media: a randomized double-blind controlled trial. Clin Med Insights Ear Nose Throat. 2018;11:1179550617751907.
- Hirt D, Oualha M, Pasquiers B, Blanot S, Rubinstazjn R, Glorion C et al. Population pharmacokinetics of intravenous and oral ciprofloxacin in children to optimize dosing regimens. Eur J Clin Pharmacol. 2021;77:1687-95.
- Charpentier E, Doudet L, Allart-Simon I, Colin M, Gangloff SC, Gérard S et al. Synergy between indoloquinolines and ciprofloxacin: an antibiofilm strategy against pseudomonas aeruginosa. Antibiotics (Basel). 2021;10:1205.
- Cetinkaya EA, Ciftci O, Alan S, Oztanır MN, Basak N. The efficacy of hesperidin for treatment of acute otitis media. Auris Nasus Larynx. 2019;46:172-7.
- Salihoglu M, Dogru S, Cesmeci E, Caliskan H, Kurt O, Kucukodaci Z et al. Ototoxicity of boric acid powder in a rat animal model. Braz J Otorhinolaryngol. 2018;84:332-7.
- 52nd WMA General Assembly. World medical association declaration of helsinki: ethical principles for medical research involving human subjects. JAMA. 2000;284:3043-9.
- Ozdemir S, Tuncer U, Tarkan O, Akar F, Surmelioglu O. Effects of topical oxiconazole and boric acid in alcohol solutions to rat inner ears. Otolaryngol Head Neck Surg. 2013;148:1023-7.
- Perez R, Freeman S, Sohmer H, Sichel JY. Vestibular and cochlear ototoxicity of topical antiseptics assessed by evoked potentials. Laryngoscope. 2000;110:1522-7.
- Loock JW. A randomised controlled trial of active chronic otitis media comparing courses of eardrops versus one-off topical treatments suitable for primary, secondary and tertiary healthcare settings. Clin Otolaryngol. 2012;37:261-70.
- Minja BM, Moshi NH, Ingvarsson L, Bastos I, Grenner J. Chronic suppurative otitis media in Tanzanian school children and its effects on hearing. East Afr Med J. 2006;83:322-5.
- Kumara DU, Fernando SS, Kottahachchi J, Dissanayake DM, Athukorala GI, Chandrasiri NS et al. Evaluation of bactericidal effect of three antiseptics on bacteria isolated from wounds. J Wound Care. 2015;24:5-10.
- Moshi NH, Minja BM, Ole-Lengine L, Mwakagile DS. Bacteriology of chronic otitis media in Dar es Salaam, Tanzania. East Afr Med J. 2000;77:20-2.
- Zan R, Hubbezoglu I, Ozdemir AK, Tunc T, Sumer Z, Alici O. Antibacterial effect of different concentration of boric acid against enterococcus

faecalis biofilms in root canal. Marmara Dent J. 2013;1:76-80.

- Ozturkcan S, Dundar R, Katilmis H, Ilknur AE, Aktas S, Haciomeroglu S. The ototoxic effect of boric acid solutions applied into the middle ear of guinea pigs. Eur Arch Otorhi-nolaryngol. 2009;266:663-7.
- Aktas S, Basoglu MS, Aslan H, Ilknur AE, Dundar R, Katilmis H et al. Hearing loss effects of administering boric alcohol solution prepared with alcohol in various degrees on guineapigs (an experimental study). Int J Pediatr Otorhinolaryngol. 2013;77:1565-8.
- 24. Mittal R, Lisi CV, Gerring R, Mittal J, Mathee K, Narasimhan G et al. Current concepts in the pathogenesis and treatment of chronic suppurative otitis media. J Med Microbiol. 2015;64:1103-6.
- Maeda K, Hirano T, Ichimiya I, Kurono Y, Suzuki M, Mogi G. Cytokine expression in experimental chronic otitis media with effusion in mice. Laryngoscope. 2004;114:1967-72.
- Lee DH, Park YS, Jung TT, Yeo SW, Choi YC, Jeon E. Effect of tumor necrosis factor-alpha on experimental otitis media with effusion. Laryngoscope. 2001;111:728-33.