

RESEARCH ARTICLE Abnormal Fetal Cardiac Function and Umbilical Cord Blood Brain Natriuretic Peptide Levels in Intrahepatic Cholestasis of Pregnancy

Ramazan Denizli¹, Ezgi Turgut¹, Nihat Farisogullari¹, Bedri Sakcak¹, Atakan Tanacan¹, Kadir Cetinkaya², Nuray Yazihan³, Fuat Emre Canpolat⁴, Dilek Sahin¹

¹Division of Perinatology, Department of Obstetrics and Gynecology, Ministry of Health, Ankara City Hospital, Ankara, Turkey ²Department of Obstetrics and Gynecology, Ministry of Health, Ankara City Hospital, Ankara, Turkey

³Institute of Health Sciences, Interdisciplinary Food, Metabolism and Clinical Nutrition Department, Ankara University, Ankara, Turkey /Faculty of Medicine, Department of Pathophysiology, Ankara University, Ankara, Turkey

⁴Department Of Neonatology, Ministry Of Health, Ankara City Hospital, Ankara, Turkey

Abstract

Introduction:We aim to evaluate fetal cardiac function and umbilical cord blood pro-BNP (pro-brain natriuretic peptide) levels in ICP (intrahepatic cholestasis of pregnancy).

Methods: The study included 41 ICP cases and 41 controls. All participants were evaluated after 34 weeks of gestation. The pro-BNP levels in umbilical cord blood were assayed, and perinatal outcomes were compared between the groups. **Results:** In the ICP group SBA (serum bile acid) and pro-BNP levels were higher than the control group (p<0.001 and p=0.001). The left MPI (myocardial performance index) of ICP group was higher among the control group (p=0.043). A positive correlation was evaluated between the pro-BNP levels and MPI values (p<0.001).

Conclusion: Both the high MPI values obtained via ultrasonography and the high pro-BNP levels detected in umbilical cord blood may be attributable to the adverse fetal cardiac effects of ICP.

Article Info

Received Date: 23.03.2023 Accepted Date: 04.05.2023

Keywords:

Fetal cardiac function, Fetal Doppler ultrasound, Intrahepatic cholestasis of pregnancy, Pro-brain natriuretic peptide, Serum bile acid.

Correspondence Address: Üniversiteler Mahallesi 1604. Cadde No: 9 Çankaya Ankara - Türkiye **Phone: +90** 5057028410/ **e-mail:** dr.rdenizli@gmail.com

Follow this and additional works at: https://achmedicaljournal.com

Introduction

ICP (Intrahepatic cholestasis of pregnancy) is one of the specific liver diseases for pregnancy.¹ This liver disorder is accompanied by pruritus and high SBA (serum bile acid) concentrations, and its incidence ranges from 0.3–27.6%2,3. ICP typically develops during the late second and/or third trimester and is associated with an elevated risk of perinatal complications (e.g., premature birth, fetal distress, meconium-stained amniotic fluid, respiratory disorders, and stillbirth).³⁻⁴ The mechanism of ICP-associated stillbirths is unknow²⁻⁵

However, the arrhythmic event is thought to cause intrauterine death and fetal cardiac dysfunction has been investigated in studies.⁶ In addition, an increase in pro-BNP (pro-brain natriuretic peptide) levels has been observed and linked to heart failure and cardiac dysfunction.⁷⁻⁸

In the present study, we aim to evaluate fetal cardiac function and umbilical cord blood pro-BNP levels in pregnancies complicated by intrahepatic cholestasis.

Material and Methods

The prospective case-control study was conducted in Ankara City Hospital between March 1, 2021, and September 1, 2021. Approval for the study was obtained from Ankara City Hospital Ethics Committee with the decision number E2-21-166. Written consent was obtained from all participants. The study included 41 patients with ICP as the study group (ICP group) and 41 healthy pregnant women as the control group. ICP was diagnosed when SBA concentrations were $>10 \mu mol/L$ in maternal blood serum. Patients with ICP were treated with UDCA (ursodeoxycholic acid) (750-1000 mg daily) upon diagnosis. All fetuses underwent cardiac scanning at 20-22 weeks. Exclusion criteria were maternal chronic medical or heart disease, twin pregnancy, maternal tobacco use, fetal chromosomal abnormality, and fetal anomaly. Gestational age was confirmed by first-trimester ultrasonography. Fetal 2D, PW (pulsed wave) Doppler, and M-mode ultrasonographic evaluations were performed using a Voluson S10 (GE Medical Systems, Solingen, NRW, Germany) Ultrasound machine C1-5-RS convex probe. The fetal cardiac function and morphology of all participants were evaluated after 34 weeks of gestation. The cardiothoracic ratio (obtained by dividing the heart circumference by the thoracic circumference), area of ventricles, vent-



ricle wall thickness, interventricular septal thickness, and SI (sphericity indices) were measured in four-chamber view at end diastole.9 The right and left ventricular areas were measured in the four-chamber view by tracing of the endocardium. The SI is derived by calculating the ratio between the base-apex diameter and transverse length.¹⁰ Left MPI (myocardial performance index) shows both diastolic and systolic function as assessed by PW Doppler. The PR interval and the left MPI were measured in the junction between the mitral valve and the left ventricular outflow tract. The PR interval was measured from the beginning of the mitral wave to the end of the left ventricular isovolumetric contraction.¹¹ The MPI was obtained as follows: ((isovolumetric contraction time + isovolumetric relaxation time) /ejection time), i.e., ((IVCT + IVRT) ÷ ET).¹² Mitral and tricuspid annular plane systolic excursion (MAPSE/ TAPSE) were measured in a four-chamber view by placing the cursor at the atrioventricular lateral annulus. Measuring the left MPI, MAPSE, and TAPSE, and the peak velocities of the pulmonary and aortic arteries evaluated for fetal cardiac systolic function.13 The mitral and tricuspid E/A ratio is the ratio between E (early) and A (late) ventricular filling velocity for evaluation of the diastolic function of fetal heart.14 Maternal and fetal demographic data, delivery details, and the cardiac parameters of the participants were compared between the study groups. Umbilical cord blood serum was obtained and centrifuged for 10 minutes at 3,000 rpm after delivery. The Serum was frozen and stored at -80 C. The umbilical cord blood proB-NP levels were observed with a human proBNP kit (Elabscience, Houston, ELISA Texas).

Statistical analysis was enforced using IBM SPSS Statistics 17.0 (IBM Corporation, Armonk, NY, USA). Descriptive statistics were given as mean ± standard deviation for numerical data with normal distribution or median and minimum-maximum values for numerical data which do not follow a normal distribution. The normality of the variables was tested with both Shapiro–Wilk and Kolmogorov–Smirnov tests. Groups were compared with The Student's t-test and Mann-Whitney U test. The Spearman correlation test was used to investigate the strength of association between pro-BNP values and MPI. A type-1 error below 0.05 was considered statistically significant.

Results

Forty-one cases of ICP and 41 control cases were recruited in the study. Table-1 shows demographic data of the study and there was no significant difference. At the date of ultrasound and laboratory assessment, the mean gestational age of the participants in the ICP group was $36,6\pm1,3$ and that of the control group was $37,1\pm1,4$ (p=0,110).

Table 1. Baseline data and characteristics of the groups.

	Control group (n=41)	ICP group (n=41)	P-Values
Maternal age, years	29,8 ± 6,1	29,6 ± 6,1	0,738
BMI	27,7 ±6,2	$28,5 \pm 4,1$	0,846
Smoking	2 (4,9%)	0	0,152
Nulliparity	12 (29,3)	13 (31,7)	0,810
Gestational age at	$37,1 \pm 1,4$	36,6 ± 1,3	0,110
ultrasound and			
laboratuary assessment	(week)		
ALT (IU/L)	$16,4 \pm 8,6$	92,4 ± 12,0	<0,001
AST (IU/L)	$16,4 \pm 8,6$	$92,4 \pm 12,0$	<0,001
SBA at diagnosis	$5,2 \pm 0,4$	$22,3 \pm 9,4$	<0,001
(µmol/L)			
Pro-BNP (pg/mL)	117,7 ± 23,5	$182,7 \pm 78,1$	0,001

Data given as median (interquartile range), mean \pm SD, number, percentile (n,%). ICP: Intrahepatic cholestasis of pregnancy, BMI: Body mass index, ALT: alanine aminotransferase, AST: aspartate aminotransferase, SBA: serum bile acid, pro-BNP: pro-brain natriuretic peptide.

The alanine aminotransferase, aspartate aminotransferase, and SBA levels were increased among the ICP group than among the control group (p<0,001, p<0,001, and p<0,001, respectively). Furthermore, umbilical cord blood pro-BNP levels were higher in the ICP group than in the control group (p=0,001). Perinatal outcomes are shown in Table-2. The average gestational age (in weeks) at delivery was 36,6±1,2 in the ICP group and 38,0±1,8 in the control group (p=0,001). In the ICP group, preterm delivery, birth weight, cesarean section rate, and neonatal intensive care needs were high (p=0,031, p=0,035, p=0,008, and p=0,043, respectively). The indications for hospitalization of newborns in a NICU (neonatal intensive care unit) were prematurity, polycythemia, neonatal tachypnea, and sepsis. Stillbirth was not observed in either study or control groups.



	Control group (n=41)	ICP group (n=41)	P-Values
GA at delivery (weeks)	38,0 ± 1,8	36,6 ± 1,2	0,001
Meconium-stained	1 (2,4%)	3 (7,3%)	0,305
amniotic fluid			
Stillbirth	-	-	
Preterm delivery	9 (22%)	17 (44,7%)	0,031
Cesarean section rate	14 (34,1%)	26 (63,4%)	0,008
Indications of	7 (17,1%)6	(14,6%)	
cesarean section			
Previous cesarean1	(2,4%)	2 (4,9%)	
Breech presentation1	(2,4%)	4 (9,8%)	
Fetal distress			
Birthweight (g)	3044 ± 670	2944 ± 354	0,035
1-min Apgar score < 7	-	2 (4,9%)	0,152
5-min Apgar score < 7			
Hospitalization in NICU	J 6 (14,6%)	13 (31,7%)	0,043
Composite adverse	6 (14,6%)	14 (34,1%)	0,038
pregnancy outcomes			

Table 2. Perinatal outcomes of the groups.

Data given as median (interquartile range), mean \pm SD, number, percentile (n,%). ICP: İntrahepatic cholestasis of pregnancy, NICU: neonatal intensive care unit. Composite adverse pregnancy outcomes includes meconium-stained amniotic fluid, low APGAR score, fetal distress, and hospitalization in NICU.

Composite adverse pregnancy outcomes include meconium-stained amniotic fluid, low APGAR score, fetal distress, and hospitalization in NICU. Composite adverse pregnancy outcomes were increased in the study group than in the control group (p=0,038). Fetal cardiac morphological assessments are shown in Table-3 and there was no difference between groups (p>0,005).

Table 3. Fetal cardiac morphological assessment

	Control group (n=41)	ICP group (n=41)	P-Values
Fetal heart rate	138 ± 23	143 ± 12	0,513
CTR	$0,53 \pm 0,02$	$0,53 \pm 0,02$	0,127
Cardiac axis angle	42,9 ± 9,6	39,3 ± 8,6	0,119
Left sphericity index	$1,63 \pm 0,26$	$1,74 \pm 0,35$	0,105
Right sphericity index	$1,53 \pm 0,23$	$1,53 \pm 0,32$	0,809
Interventricular	$3,3 \pm 0,67$	$3,1 \pm 0,54$	0,623
septum (mi	m)		
Left wall thickness (mm) 3,4 ± 0,59	$3,2 \pm 0,67$	0,296
Right wall thickness (ma	m) $3,4 \pm 0,57$	$3,3 \pm 0,52$	0,605
Left ventricular area	$2,56 \pm 0,53$	$2,53 \pm 0,85$	0,464
(mm2)			
Right ventricular area (mm2)	2,44 ± 0,53	2,58 ± 0,96	0,616

Data given as mean ± SD. ICP: İntrahepatic cholestasis of pregnancy, CTR: cardiothoracic ratio.



Cardiac Function and proBNP in Cholestasis

Table 4 shows functional changes in the fetal heart. The left MPI values were significantly higher in the study group than in the control group (p=0,043). The correlation between cord blood pro-BNP and left MPI data is presented in Table-5 and figure-1. A positive correlation was observed between the pro-BNP levels and left MPI values (p<0,001).

Table 4. Fetal cardiac functional assessment.

	Control group (n=41)	ICP group (n=41)	P-Values
Aortic peak velocity (cm/s)	73,1 ± 18,7	72,6 ±16,6	0,792
Pulmonary peak velocity (cm/s)	67,5 ± 16,6	63,8 ±17,3	0,358
Left MPI	0,58 (0,42-0,91)	0,64 (0,40-1,02)	0,043
TAPSE (mm)	8,24 (4,48-12,30)	7,82 (4,70-12,00)	0,340
MAPSE (mm)	7,07 (3,70-12,30)	6,49 (4,00-10,70)	0,121
Tricuspit E/A	0,78 ±0,08	0,81 ± 0,09	0,169
Mitral E/A	0,77 ±0,08	$0,73 \pm 0,10$	0,098
PR interval	123,5 ±15,6	$127,1 \pm 11,1$	0,086

Data given as median (interquartile range), mean ± SD. ICP: İntrahepatic cholestasis of pregnancy, MPI: myocardial performance index, TAP-SE: tricuspid annular plane systolic excursion, MAPSE: mitral annular plane systolic excursion.

Table 5. Correlation of cord blood pro-BNP values with MPI data.

	MPI	
	r value	p value
Pro-BNP	0,656	<0,001

Pro-BNP: pro-brain natriuretic peptide, MPI: myocardial performance index r, Correlation coefficient, Significant values (p<0,05).

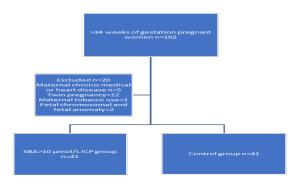

Figure 1. Flow diagram of study and control groups.

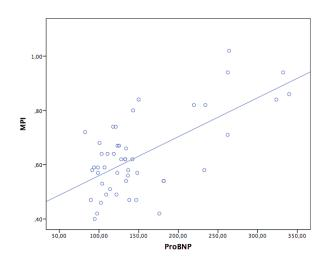

Discussion

In the current study, we investigated fetal cardiac function and morphology in women with ICP. We detected higher left MPI values and pro-BNP levels in the ICP group, indicating impaired cardiac function. Furthermore, we observed a positive correlation between the left MPI values and pro-BNP levels.

Patients with ICP are considered to have a high-risk pregnancy, and ICP is associated with obstetric complications even caused by IUFD (intrauterine fetal demise)2,4. The etiology of IUFD is speculative, as studies have failed to prove its association with chronic hypoxia, and it is considered a sudden event2,11. In addition, clinical evidence suggests that IUFD is associated with the alteration of cardiac events7,8,15. Kotake et al. reported that bile acids affect the sinoatrial node by suppressing the nodal action potentials15. A prolonged fetal mechanical PR interval has been demonstrated in the fetuses of mothers with ICP14. Furthermore, a positive correlation has been shown between fetal PR interval and disease severity16. In our study, the PR interval was higher among the ICP group than in the control group, but the difference observed was not significant. However, we found an impairment in cardiac function. ICP is not only associated with fetal cardiac arrhythmias but it also causes increased myocardial and contractile complications14,17,18. Ozel et al. evaluated 40 women with ICP and 40 healthy controls. They observed ventricular dysfunction with high left MPI values

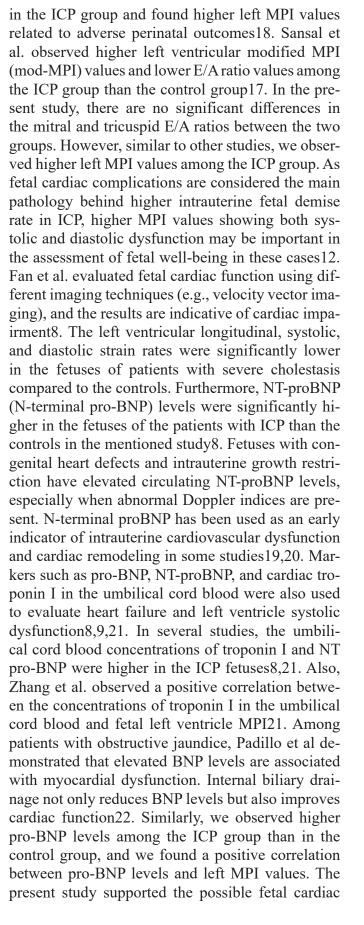



impairment in ICP cases with both ultrasonographic and biochemical markers. To the best of our knowledge, this is the first study in the literature evaluating the MPI values and cord blood pro-BNP levels in ICP. We acknowledge that this study has limitations. Firstly, cord NT-proBNP samples were not collected at the time of diagnosis, so the fetal cardiac function was compared with postnatal cord NT-proBNP in cases of ICP. There may be a difference between the cord NT-proBNP values at the time of diagnosis and the values measured after delivery. Secondly, our sample size was small because the study was planned at a single center. On the other hand, the strength of our article is the prospective design of the study. In addition, we evaluated the level of cord NT-proB-NP and evaluated fetal cardiac function in all cases. Conclusion

Functional assessment of the fetal heart reflects fetal well being. Our study with ultrasonographic findings and biochemical data seems to support this situation. Future studies with a larger population may guide physicians for the timing of delivery in pregnancies complicated with ICP. Moreover, earlier detection of fetal cardiac dysfunction may decrease adverse pregnancy outcomes in this specific patient group.

Funding

There is no funding, costs are paid by the authors' own budgets.

Authors contributions:

Concept: RD, DŞ, AT, BS, NF, ET, KE, NY, EC Design: ET, RD, AT, DŞ Data collecting: BS, NF, ET, RD Experiments and procedures; RD, DŞ, AT, ET Writing of article: RD, ET, DS, AT

Disclosure statement

No potential conflict of interest was reported by the authors

Data availability statement

The data set that was created during the study is not publicly available. However, suggestion for data analysis can be made to corresponding author.

References

1- Pusl T, Beuers U. Intrahepatic cholestasis of pregnancy. Orphanet J Rare Dis. 2007;2:26. Published 2007 May 29. doi:10.1186/1750-1172-2-26 Cardiac Function and proBNP in Cholestasis



2-Geenes V, Williamson C. Intrahepatic cholestasis of pregnancy. World J Gastroenterol. 2009;15(17):2049-2066. doi:10.3748/wjg.15.2049 Laifer SA, Stiller RJ, Siddiqui DS, Duns-3ton-Boone G. Whetham JC. Ursodeoxycholic acid for the treatment of intrahepatic cholestasis of pregnancy. J Matern Fetal Med. 2001;10(2):131-135. doi:10.1080/714052719 4-Piechota J, Jelski W. Intrahepatic Cholestasis in Pregnancy: Review of the Lite-Clin Med. rature. J 2020;9(5):1361. Publisdoi:10.3390/jcm9051361 hed 2020 May 6. Geenes V, Chappell LC, Seed PT, Steer 5-PJ, Knight M, Williamson C. Association of severe intrahepatic cholestasis of pregnancy with adverse pregnancy outcomes: a prospective population-based case-control study. Hepatology. 2014;59(4):1482-1491. doi:10.1002/hep.26617 6-Glantz A, Marschall HU, Mattsson LA. Intrahepatic cholestasis of pregnancy: Relationships between bile acid levels and fetal complication rates. Hepatology. 2004;40(2):467-474. doi:10.1002/hep.20336 Ataalla WM, Ziada DH, Gaber R, Oss-7man A, Bayomy S, Elemary BR. The impact of total bile acid levels on fetal cardiac function in intrahepatic cholestasis of pregnancy using fetal echocardiography: a tissue Doppler imaging study. J Matern Fetal Neonatal Med. 2016;29(9):1445-1450. doi:10.3109/14767058.2015.1051020 8-Fan X, Zhou Q, Zeng S, et al. Impaired fetal myocardial deformation in intrahepatic cholestasis of pregnancy. J Ultrasound Med. 2014;33(7):1171-1177. doi:10.7863/ultra.33.7.1171 9-Awadh AM, Prefumo F, Bland JM, Carvalho JS. Assessment of the intraobserver variability in the measurement of fetal cardiothoracic ratio using ellipse and diameter methods. Ultrasound Obstet Gynecol. 2006;28(1):53-56. doi:10.1002/uog.2813 10-DeVore GR, Klas B, Satou G, Sklansky M. 24-segment sphericity index: a new technique to evaluate fetal cardiac diastolic shape. Ultrasound Obstet Gynecol. 2018;51(5):650-658. doi:10.1002/uog.17505 Rodríguez M, Moreno J, Márquez R, et al. 11-Increased PR Interval in Fetuses of Patients with Intrahepatic Cholestasis of Pregnancy. Fetal Diagn Ther. 2016;40(4):298-302. doi:10.1159/000444297 Patey O, Gatzoulis MA, Thilaganathan B, 12-Carvalho JS. Perinatal Changes in Fetal Ventri-

cular Geometry, Myocardial Performance, and Cardiac Function in Normal Term Pregnancies. J Am Soc Echocardiogr. 2017;30(5):485-492.e5. doi:10.1016/j.echo.2017.01.011 13-Cruz-Lemini M, Crispi F, Valenzuela-Alcaraz B, et al. Value of annular M-mode displacement vs tissue Doppler velocities to assess cardiac function in intrauterine growth restriction. Ultrasound Obstet Gynecol. 2013;42(2):175-181. doi:10.1002/uog.12374 Appleton CP, Hatle LK, Popp RL. Rela-14tion of transmitral flow velocity patterns to left ventricular diastolic function: new insights from a combined hemodynamic and Doppler echocardiographic study. J Am Coll Cardiol. 1988;12(2):426-440. doi:10.1016/0735-1097(88)90416-0 15-Kotake H, Itoh T, Watanabe M, Hisatome I, Hasegawa J, Mashiba H. Effect of bile acid on electrophysiological properties of rabbit sino-atrial node in vitro. Br J Pharmacol. 1989;98(2):357-360. doi:10.1111/j.1476-5381.1989.tb12604.x Yakut K, Öcal FD, Öztürk M, Öztürk FH, 16-Oğuz Y, Çelen Ş. Assessment of Mechanical Fetal PR Interval in Intrahepatic Cholestasis of Pregnancy and Its Relationship with the Severity of the Disease. Am J Perinatol. 2020;37(14):1476-1481. doi:10.1055/s-0039-1694726 Sanhal CY, Kara O, Yucel A. Can fe-17tal left ventricular modified myocardial performance index predict adverse perinatal outcomes in intrahepatic cholestasis of pregnancy?. J Matern Fetal Neonatal Med. 2017;30(8):911doi:10.1080/14767058.2016.1190824 916. 18-Ozel A, Alici Davutoglu E, Eric Ozdemir M, Oztunc F, Madazli R. Assessment of fetal left ventricular modified myocardial performance index and its prognostic significance for adverse perinatal outcome in intrahepatic cholestasis of pregnancy. J Matern Fetal Neonatal Med. 2020;33(12):2000doi:10.1080/14767058.2018.1535588 2005. 19-Merz WM, Kübler K, Albers E, Stoffel-Wagner B, Gembruch U. N-terminal pro-B-type natriuretic peptide in the circulation of fetuses with cardiac malformations. Clin Res Cardiol. 2012;101(2):73-79. doi:10.1007/s00392-011-0366-4 20-Bahlmann F, Krummenauer F, Spahn S, Gallinat R, Kampmann C. Natriuretic peptide levels in intrauterine growth-restricted fetuses with absent and reversed end-diastolic flow of the umbilical artery in



relation to ductus venosus flow velocities. J Perinat Med.2011;39(5):529-537.doi:10.1515/jpm.2011.065 21- Zhang LJ, Xiang H, Ding YL. Influence of total bile acid in maternal serum and cord blood on neonatal cardiac function from intrahepatic cholestasis of pregnancy. Zhonghua Fu Chan Ke Za Zhi. 2009;44(3):188-190. 22- Padillo J, Puente J, Gómez M, et al. Improved cardiac function in patients with obstructive jaundice after internal biliary drainage: hemodynamic and hormonal assessment. Ann Surg. 2001;234(5):652-656. doi:10.1097/00000658-200111000-00010