

Medical Science and Discovery 2017; 5(2):116-8

# Case Report

### Doi: 10.17546/msd.390936

# An uncommon complication in the drainage of a chest wall skin abscess: pneumothorax and subcutaneous emphysema

Mustafa Enes Demirel<sup>1\*</sup>, Shukri Said Mohamed<sup>2</sup>, Ibrahim Hussein Ali<sup>1</sup>, Abdishakur Mohamed Abdi<sup>2</sup>, Naim Koku<sup>2</sup>

# Abstract

**Objective:** Skin and soft tissue infections are frequent cases of emergency services. Treatment of these patients is usually performed ambulatory in the form of abscess drainage and oral antibiotic therapy.

In this article, it was aimed to draw attention to the fact that a rib fracture may be seen after an abscess drainage made by inexperienced persons and that might lead to presentation with more complicated situation.

Keywords: Child, subcutaneous abscess, abscess drainage, pneumothorax, emphysema

# Introduction

Skin and soft tissue infections affecting the pediatric age group are often encountered in the Emergency Department (ED). A common cause of these infections is gram positive bacteria, especially Staphylococcus Aureus (1). When these infections become an abscess, there may be a need for intervention by a pediatric surgeon. The traditional treatment method for abscess is to make an incision of approximately 1-1.5cm in the skin, drain the abscess, apply irrigation to the abscess pouch and if necessary place a mesh in the pouch and follow up with antibiotic therapy (2, 3). The majority of patients applied with incision and drainage can be discharged on the same day with antibiotic therapy following the necessary procedures, but potential complications should always be kept in mind (4, 5). The pediatric age group in particular is more sensitive to the possibility of complications. Patients who develop complications must be followed up and hospitalized if necessary.

Unlike most cases, this report is of a female child who presented with respiratory problems and air leakage from the wound site which developed following abscess drainage. The aim of this case report was to draw attention to the uncommon complication of pneumothorax that could develop following abscess drainage (6, 7).

# **Case Presentation**

A 2-year old girl was brought to the ED with the complaint of air leakage from the wound site following with abscess drainage. From the anamnesis it was learned that 10 days previously the patient had been taken to a doctor because of redness in the shoulder and high temperature. She had been discharged with antibiotics then as the redness increased and widespread swelling developed on the anterior of the right side of the chest, she was taken to a different hospital. As a result of pulmonary radiographs taken there, abscess drainage was applied at the level of the 8th-9th rib on the right side of the chest. The use of antibiotics and daily dressings were recommended and due to the subsequent development of air leaking from the site of the abscess drainage, the patient was brought to our hospital.

In the first examination, the patient was conscious and the general status was fair. The patient had tachypnea and respiratory problems, axillary temperature was 36.8°C, heartrate was 154/min, O2 saturation was 95%, blood glucose was 156 mg/dl and other laboratory test results were within normal limits. On auscultation, no respiratory sounds could be obtained in the right lung. On the anterior wall of the right thorax, there was widespread redness and increased temperature and there was widespread subcutaneous emphysema. When the abscess drainage dressing was removed, there was seen to be an air outlet from the wound site. Pneumothorax and subcutaneous emphysema were seen in the right hemi-thorax of the patient (Figure 1).

Received 06-02-2018 Accepted 19-02-2018 Available Online 28-02-2018

2 Department of Pediatric Surgeon, Mogadishu Somalia Turkish Education and Research Hospital, Somali

<sup>\*</sup> Corresponding Author: Mustafa Enes Demirel E-mail: mnsdmrl@hotmail.com Phone: +252 61 292 21 69



<sup>1</sup> Department of Emergency Medicine, Mogadishu Somalia Turkish Education and Research Hospital, Somali

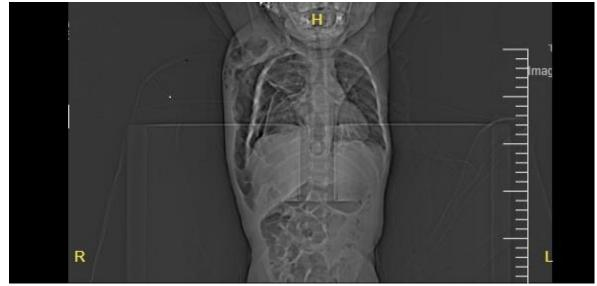

Figure 1.Pneumothorax and subcutaneous emphysema were seen in the right hemi-thorax

On the thorax tomography, pneumothorax, pleural effusion and rib fracture were reported on the right side. A pediatric surgical specialist was consulted and the patient was hospitalized with intravenous antibiotic therapy started of ceftriaxone (Unacefin® Yavuz Ilac San.Tic.A.S, Istanbul, Turkey) at a dose of 75 mg/kg/day. Under general anesthesia, the wound site was explored and the abscess pouch was irrigated A hemovac drain was placed subcutaneously and a thorax tube was attached to closed underwater drainage. Then vacuum-assisted closure (VAC) was applied for 3 days at 75mmHg pressure. On the 11th day after admittance, the thoracic drain was removed and on the 27th day, the patient was discharged with no complications.

## Discussion

Skin and soft tissue infection is a problem often encountered by ED doctors and pediatric surgeons. Treatment includes making an incision of approximately 1 cm on the skin for drainage and irrigation of the abscess and when necessary the placement of a mesh, then follow-up with antibiotic therapy (2, 3). There are many references in literature stating that pediatric group patients can be discharged following the necessary skin incision and drainage of skin abscess (5).

Unlike many cases of abscess and emphysema seen following rib fracture, in the current case, rib fracture and pneumothorax were observed as a result of abscess drainage performed by inexperienced healthcare personnel (6, 7).

# Conclusion

Abscess drainage of patients presenting at ED performed by experienced physicians provides a significant reduction in potential complications. The complications that developed in this patient show the necessity of a more careful approach, especially in pediatric patients.

#### Acknowledgments, Funding: None

**Conflict of Interest:** The authors declare no potential conflicts of interest with respect to the research, authorship, and/or publication of this article.

Author's Contributions: MED, SSM, IHA, AMA, NK: Research concept and design; Patients examination Procedures, data collecting, biochemical, image etc. analysis and interpretation of data. All authors approved the final version of the manuscript,

**Ethical issues:** All Authors declare that Originality of research/article etc... and ethical approval of research, and responsibilities of research against local ethics commission are under the Authors responsibilities. The study was conducted due to defined rules by the Local Ethics Commission guidelines and audits.

#### References

- Ladd AP, Levy MS, Quilty J. Minimally invasive technique in treatment of complex, subcutaneous abscesses in children. Journal of pediatric surgery. 2010;45(7):1562-6.
- Bruns NE, Shah MA, Dorsey AN, Ponsky TA, Soldes OS. Pediatric surgery–a changing field: national trends in pediatric surgical practice. Journal of pediatric surgery. 2016;51(6):1034-8.
- Duong M, Markwell S, Peter J, Barenkamp S. Randomized, controlled trial of antibiotics in the management of community-acquired skin abscesses in the pediatric patient. Annals of emergency medicine. 2010;55(5):401-7.
- Stevens DL, Bisno AL, Chambers HF, Dellinger EP, Goldstein EJ, Gorbach SL, et al. Practice guidelines for the diagnosis and management of skin and soft tissue infections: 2014 update by the Infectious Diseases Society of America. Clinical infectious diseases. 2014;59(2):e10-e52.

- Glenn IC, Bruns NE, Craner D, Gibbons AT, Hayek D, McNinch NL, et al. Same-day discharge after incision and drainage of soft-tissue abscess in diaper-age children is safe and effective. Pediatric surgery international. 2017;33(5):601-4.
- Schute L. Pneumothorax and subcutaneous emphysema following rib fracture. Deutsche medizinische Wochenschrift (1946). 2007;132(13):698; author reply
- García VC, Sagarra LA, Japón SF. Pneumomediastinum and subcutaneous emphysema due to ribs fractures. Medicina clínica. 2014;143(1):48.

Copyright © 2018 The Author(s); This is an open-access article distributed under the terms of the Creative Commons Attribution License (http://creativecommons.org/licenses/by/4.0), which permits unrestricted use, distribution, and reproduction in any medium, provided the original work is properly cited. All Rights reserved by international journal of Medical Science and Discovery.