MALIGNANT OSTEOCLAST-LIKE GIANT CELL TUMOR OF THE UTERINE IN A DOG

Şule Yurdagül ÖZSOY¹, Oğuz KUL²

¹Mustafa Kemal Üniversitesi, Veteriner Fakültesi, Patoloji Anabilim Dalı, Hatay, Türkiye ²Kırıkkale Üniversitesi, Veteriner Fakültesi, Patoloji Anabilim Dalı, Kırıkkale, Türkiye

> Geliş Tarihi: 06.04.2018 Kabul Tarihi: 14.06.2018 Makale Kodu:413241

Bu makaleye attfta bulunmak için/To cite this article: Özsoy ŞY, Kul O. Malignant Osteoclast-Like Giant Cell Tumor of The Uterine in a Dog. MAE Vet Fak Derg. 2018;3(1):71-78.

ABSTRACT

In this case report an unusual case of an osteoclast-like giant cell tumor of the uterine is reported in 10 year old, Setter, female dog. Macroscopically a tumoral mass that measured 27x24x11 cm was situated from the base of cervix. Histopathologically atypic spindle-spheroidal shaped cells with high mitotic rate admixed with scattared osteoclast-like multinucleated giant cells were observed. Tumor cells were stained positive with antibodies against both vimentin, CD 117, LCA. In contrast, the same cells were not stained with antibodies against cytokeratin, CD 34, S100 and SMA. In summary, although rare malignant osteoclast-like giant cell tumor of the uterine in first reported in a dog.

Key Words: Dog, osteoclast-like giant cell, tumor, uterine

BİR KÖPEĞİN UTERUSUNDA MALİGN OSTEOKLAST-BENZERİ DEV HÜCRELİ TÜMÖR

ÖZ

Bu vaka raporunda 10 yaşlı, dişi, Setter ırkı, bir köpekte uterusta nadir gözlenen osteoklast-benzeri dev hücreli tümör bildirilmiştir. Makroskobik olarak 27x24x11 cm ölçülen tümöral kitle serviks tabanında yer alıyordu. Histopatolojik olarak atipik iğ-küresel şekilli yüksek mitotik aktiviteye sahip hücreler ile dağınık halde osteoklast benzeri çok çekirdekli dev hücreler gözlendi. Tümör hücreleri vimentin, CD 117, LCA antikorları ile pozitif boyandı. Bunun tersine, aynı hücreler sitokeratin, CD 34, S100 ve SMA antikorları ile boyanmadı Bu bir köpeğin uterusunda ilk defa bildirilen malign osteoklast-benzeri dev hücreli tümördür. **Anahtar kelimeler:** Köpek, osteoklast-benzeri dev hücre, tümör, uterus

İletişim / Correspondence Mustafa Kemal Üniversitesi, Veteriner Fakültesi, Patoloji Anabilim Dalı, Hatay, Türkiye.



+90 326 245 5845 - 1519

suleozsoy@yahoo.com

ORCİDŞule Yurdagül ÖZSOY: 0000-0002-0743-2063 Oğuz KUL: 0000-0002-1282-650X

INTRODUCTION

Osteoclast-like giant cells (OLGCs) are multinucleated cells of histiocytic lineage and have been identified in a wide array of neoplasms (3, 7, 8). In humans and animals osteoclast-like giant cell tumor (OGCT) has been reported in a number of extraskeletal locations (2, 4, 10, 12). OGCT are resembled giant cell tumor of bone (6). Giant cell tumors that involving soft tissues such as subcutaneous fibrous tissue, fascia, tendon, tendon sheets, muscle have been reported in cat, dog and horses (4, 5, 15). Also addition the this tissues Haziroglu et al (2005) (6) firstly reported OGCT arising from visceral organ in animals. In humans OGCT has been diagnosed in visceral organs including the uterus, kidney and pancreas (2, 8, 16, 17). In consequence the case reported here, which involves malignant osteoclast-like giant cell tumor of the uterine in a dog, is very unusal documentation.

MATERIALS AND METHODS

A 10-year-old, Setter, female dog was brought to clinical department with complaint lack of appetite. The dog was sterilized three years ago. Clinically a mass was palpated on abdominal examination.

The dog was euthanized and then the necropsy was done. The tissue samples initially were fixed in 10% buffered formalin for histological examination. Subsequently, sections were cut in 5 μ m in thickness, one for routine haematoxylin and eosin (H&E) method, the others for adhesive slide for immunoperoxidase staining. The streptavidin biotin-peroxidase method was

done. Initially; slides were put in 0.3% hydrogen peroxide in methanol for 20 minutes to blocked endogenous peroxidase activity and then incubated with normal goat serum for 20 min at 40°C. Afterwards sections were incubated for one hour at 40°C with each of the following monoclonal antibodies (all obtained from Dako/Denmark and all used at a 1:500 dilution) against vimentin: cytokeratin; Smooth Muscle Actin (SMA), CD 117, CD 34, S100, LCA (Leucocyte Common antigen, CD45). Sequential incubation with biotinylated goat anti-rabbit IgG and streptavidin-peroxidase reagent (Dako/Denmark) was done. 3-amino-9-ethyl-carbazole (AEC, Dako/Denmark) was used for colour labelling for five minutes at room temperature and then counterstain was done with haematoxylin. Following each incubation step, phosphate buffered saline (PBS) solution (except the step using normal goat sera) was used for washing of the sections. As a control step, sections were treated as above replacing the various primary antibodies with normal rabbit sera.

RESULTS

Macroscopically the tumoral mass was measured as 27x24x11 cm and it was situated from the debris of cervix. On the cut surface of it; well circumscribed, mostly soft, and yellowish with small hemorrhage areas were observed. The tumoral mass had any relationship with other structures. Microscopical examination of the tumor revealed sheets of atypic, pleomorphic, spindle-spheroidal shaped cells with hyperchromatic nuclei and with high mitotic activity. Admixed with these atypic cells numerous osteoclast-like giant cells which contained large numbers of bland nuclei. Widespread haemorrgahic, oedomatous and necrotic areas were also observed (Figures 1a-c). No osteoid matrix, bone or cartilage was present. Tumor cells and osteoclast-like giant cells were stained positive with antibodies against both vimentin (Figure 2), CD 117 (Figure 3), LCA (Figure 4). In contrast, the same cells were not stained with antibodies against cytokeratin, monocyte origin due in part to the frequent presence of OGCT in areas of haemorrhage or necrosis. The giant cell components can be diagnosed in tumors. They are quite similar to giant cell malignant fibrous histiocytomas (MFH) and extraskeletal osteosarcoma (5, 12). Expression of cytokeratins (CKs) is generally confined to epithelia and their neoplasms but they are not specific tumor markers. On the other hand it was reported that the highly diverse expression patterns of

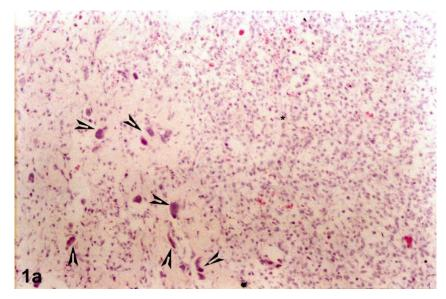

Figure 1a. Pleomorphic tumour cells (*) and osteoclast-like giant cells (arrow heads), H&EX20.

Resim 1a. Pleomorfik tümör hücreleri (*) ve osteoklast-benzeri dev hücreler (ok başları), H&EX20.

CD 34 and S100. In additon to these results except for tumor surface area and vessels, tumor cells and osteoclast-like giant cells were not stained with antibody SMA (Figures 5ab).

DISCUSSION

Ultrastuctural studies of multinucleated giant cells in the neoplasms presented revealed a marked resemblance to those described in giant cell tumors of bone in man (1, 8). Many investigators have appropriated a histiocyte/ CKs have been correlated with different pathways of epithelial differentiation (10). Neoplastic, predominantly spindle-shaped cells and osteoclast-like giant cells were positive for mesenchymal markers Vimentin, CD117 and LCA. In contrast, osteoclast-like giant cells, but they were not stained with epithelial markers such as cytokeratin. Also tumor cells and CD 34, SMA and S100. These results showed the mesenchymal origin of cells. In addition to these the peritumoral and

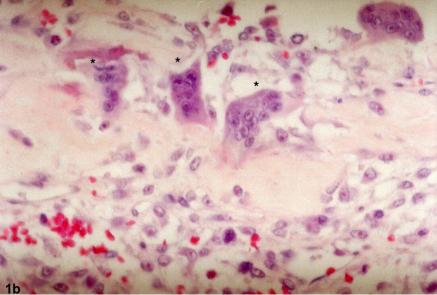

Figure 1b. Haemorrhagia in the tumoral area, the inner appearance of osteoclast-like giant cells (*) with atypic tumoral cells, H&EX40.

Resim 1b. Tümöral alanda kanama, osteoklast-benzeri dev hücreler (*) ile atipik tümör hücrelerinin yakından görünümü, H&EX40.

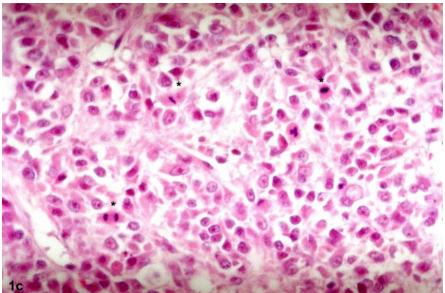

Figure 1c. Spindle-shaped, atypic, pleomorphic tumor cells with mitotic figures, H&EX40. **Resim 1c.** Fuziform şekilli, atipik, pleomorfik tümör hücreleri ile, mitotik figürler, H&EX40.

perivascular staining with SMA suggested that these tumors originate from the cervix. The giant cell variant could be confused with either fibrosarcoma with giant cells or osteosarcoma. In fibrosarcoma and osteosarcoma, the giant cell component is not the predominant cell type. Also any neoplastic osteoid or bone presence found in giant cell MFH.

Differentation of OGCT from an extraskeletal osteosarcoma may be difficult. Less obvious and more localised presence or complate absence of osteoid and boWne formation is important distinctive finding (3, 14). In the study, no osteoid matrix, bone or cartilage was present.

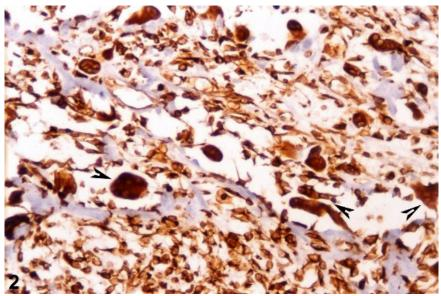

Figure 2. Vimentin positive tumor cells and osteoclast-like giant cells (arrow heads), IHCX40.

Resim 2. Vimentin pozitif tümör hücreleri ve osteoklast-benzeri dev hücreleri (ok başları), IHCX40.

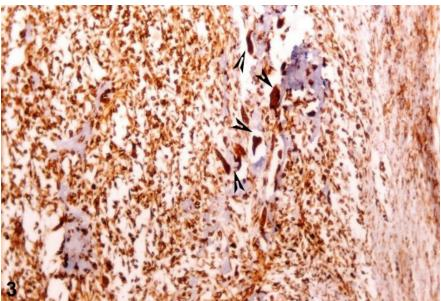

Figure 3. CD117 positive tumor cells and osteoclast-like giant cells (arrow heads), IHCX40. **Şekil 3.** CD117 pozitif tümör hücreleri ve osteoklast-benzeri dev hücreleri (ok başları), IHCX40.

Our case OGCT contained a histologically malignant cell component and displayed agressive behavior. In humans similar cases have been reported by other authors previously (7, 11, 13, 14, 17) but the present report with the histopathological and immunohistochemical findings, is the first candidate case of malignant OGCT tumor of uterine in

a dog.

REFERENCES

1.Bennett JA, Sanada S, Selig MK, Hariri LP, Nielsen GP, Oliva E. Giant Cell Tumor of the Uterus. A Report of 3 Cases with a spectrum of morphologic features. Int J Gynecol Pathol. 2015; 34: 340-350. doi: 10.1097/PGP.00000000000164.

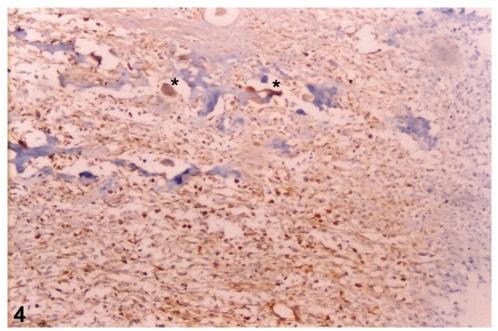

Figure 4. LCA positive tumor cells and osteoclast-like giant cells (*), IHCX40. **Resim 4.** LCA pozitif tümör hücreleri ve osteoklast-benzeri dev hücreleri (*), IHCX40.

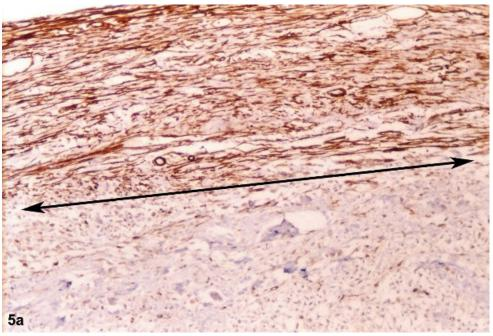

Figure 5a. Tumor surface area and vessels (\leftrightarrow) stained positive with SMA antibody but any staining observed at tumor cells and osteoclast-like giant cells, IHCX20.

Resim 5a. Tümör yüzey alanında ve damarlarda SMA pozitif boyanma mevcut (\longleftrightarrow) ancak tümör hücreleri ve osteoklast-benzeri dev hücrelerinde antikora karşı boyanma gözlenmedi, IHCX20.

2.Borg-Grech A, Morris JA, Eyden BP. Malignant osteoclastoma-like giant cell tumor of renal pelvis. Histopathology. 1987; 11: 415–425. MTJ. Study of 7 cases of giant cell tumour of soft tissue. MJAFI. 2006; 62: 138-140.
doi: 10.1016/S0377-1237(06)80056-0.
4.Ford GH, Empson RN, Plopper CG, Brown PH. Giant cell tumour of soft part: a report of

3.Chand CK, Bhardwaj LCRK, Rappai

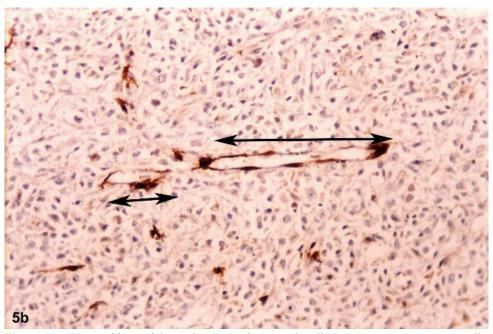

Figure 5b. SMA positive staining only observed at vessel walls (\leftrightarrow), not seen at tumor cells, IHCX40.

Resim 5b. SMA pozitif boyanma sadece damar duvarlarında gözlendi (\leftrightarrow), tümör hücrelerinde boyanma mevcut değil, IHCX40.

an equine and a feline case. Vet Pathol, 1975; 12: 428-433.

5.Hamir AN. Equine giant cell tumour of soft tissues. Cornell Vet, 1989; 79: 173-177.
6.Hazıroglu R, Kul O, Tunca R, Guvenc T. Osteoclast-like giant cell tumour arising from the kidney in a dog. *Acta. Vet. Hung.*, 2005, 53, 225-230. doi: 10.1556/AVet.53.2005.2.7.

7.Kishanprasad, HL, Lobo, L, Shetty, J. K, Impana, BD. Giant cells in soft tissue tumors! Is it a clue to diagnosis or cytologists mystery??? An unusual case report. Journal of cancer research and therapeutics .14.2, 2018; 444. doi: 10.4103/0973-1482.199433.
8.Manglik N, Sawicki J, Saad A, Fadare O, Soslow R, Liang SX. Giant cell tumor of uterus resembling osseous giant cell tumor. NTJ Surg Pathol. 2012; 6: 618-622. doi: 10.1177/1066896912436554

9.Mannan R, Khanna M, Bhasin TS, Misra V, Singh PA. Undifferentiated carcinoma with osteoclast-like giant cell tumor of the pancreas: a discussion of rare entity in comparison with pleomorphic giant cell tumor of the pancreas. Indian. J Pathol. Microbiol. 2010; 53: 867-868. doi:10.4103/0377-4929.72016. 10.Moll R, Lowe A, Laufer J, Franke WW: Cytokeratin 20 in human carcinomas. A new histodiagnostic marker detected by monoclonal antibodies. Am J Pathol. 1992; 140: 427-447.

11.O'connell JX, Wehrli BM, Nielse GP, Rosenberg AE. Giant cell tumors of soft tissue: a clinicopathologic study of 18 benign and malignant tumors. Am J Surg Pathol. 2000; 24: 386-395.W

12.Oliveira AM, DeiiTos AP, Fletcher CDM, Nascimento AG. Primary giant cell tumor of soft tissues. A study of 22 cases. Am J Surg Pathol. 2000; 24: 248-256.

13.Priore, Salvatore F., Lauren E. Schwartz, and Jonathan I. Epstein. An expanded immunohistochemical profile of osteoclast-rich undifferentiated carcinoma of the urinary tract. Modern Pathol, 2018; 1. doi: 10.1038/ s41379-018-0012-z.

14.Ren, R, Mueller, S, Kraft, AO, Powers, C. N. Giant cell tumor of temporomandibular joint presenting as a parotid tumor: Challenges in the accurate subclassification of giant cell tumors in an unusual location. Diag Cytopathol 46.4, 2018; 340-344. doi: 10.1002/ dc.23848.

15.Sieinski W. Malignant giant-cell tumor associated with leiomyosarcoma of the uterus. Cancer. 1990; 65: 1838-1842.

16.Sivanandham S, Subashchandrabose P, Muthusamy KR. FNA diagnosis of osteoclast-like giant cell tumor of the pancreas. J Cytol. 2012; 29: 270-272. doi: 10.4103/0970-9371.103951.

17.Temesgen WM, Wachtel M, Dissanaike S. Osteoclastic giant cell tumor of the pancreas. Int J Surg, 2014; 5: 175-179. doi: 10.1016/j. ijscr.2014.01.002.

18.Thomsen BW, Myers RK. Extraskeletal osteosarcoma of the mandibular salivary gland in a dog. Vet Pathol, 1999; 36: 71-73. doi: 10.1354/vp.36-1-71.