Journal of Surgery and Medicine

e-ISSN: 2602-2079

Sarcomatoid carcinoma of the urinary bladder: A case report and short review of the literature

Mesanenin sarkomatoid karsinomu: Olgu sunumu ve literatürün kısa gözden geçirilmesi

Engin Kölükçü¹, Şahin Kılıç², Nihat Uluocak³, Doğan Atılgan³, Faik Alev Deresoy⁴

¹ Tokat State Hospital, Department of Urology,

Tokat, Turkev ² Fethiye State Hospital, Department of Urology, Fethiye, Mugla, Turkey ³Gaziosmanpasa University, Faculty of Medicine, Department of Urology, Tokat, Turkey ⁴Gaziosmanpasa University, Faculty of

Medicine, Department Of Pathology, Tokat, Turkev

> **ORCID ID** of the authors EK: 0000-0003-3387-4428 SK: 0000-0003-2458-1893 NU: 0000-0001-8315-466X DA: 0000-0001-8584-2124 FAD: 0000-0002-2243-9394

Abstract

Although the most common malignant formations in the bladder are urothelial carcinomas, there are also tumors with different differentiation degrees like sarcomatoid carcinoma of the urinary bladder. It is a rare and highly aggressive type of tumor and consists of malignant epithelial and sarcomatous components. The literature about the subject is extremely limited, and there is no consensus on treatment protocols. This case report aims to present a case of 71-yearold man who presented with macroscopic hematuria and diagnosed with sarcomatoid carcinoma of the urinary bladder. Keywords: Sarcomatoid, Carcinoma, Bladder

Öz

Mesanede en sık izlenen malign oluşumlar ürotelyal karsinomlar olmakla birlikte sarkomatoid karsinom gibi farklı diferansiyasyon gösteren tümörler de bulunmaktadır. Bu nadir izlenen tümoral yapılar malign epitelyal ve sarkomatöz komponentler içeren oldukça agresif davranışlı oluşumlardır. Bu konu ile ilgili literatür bilgileri son derece sınırlı olup tedavi protokolleri hakkında fikir birliğine varılan bir rejim mevcut değildir. Bu olgu sunumunda makroskopik hematüri ile başvuran ve mesanenin sarkomatoid karsinomu tanısı alan 71 yaşındaki erkek hastanın literatür bilgileri esliğinde tartısılması amaclanmıştır.

Anahtar kelimeler: Sarkomatoid, Karsinom, Mesane

Introduction

Bladder cancer is a significant health problem with increasing incidence in parallel with the growing prevalence of tobacco smoking worldwide. It is the ninth most common cancer in the world and ranks second among all types of cancer in the urinary tract. Besides, clinical studies showed that more than 100,000 patients were diagnosed with a muscle-invasive or advanced disease each year around the globe [1,2]. The majority of bladder tumors (95-98%) consist of transitional cell (urothelial) cancers [2]. There are also some rare malignant tumors such as hemangiopericytoma, leiomyosarcoma, liposarcoma, rhabdomyosarcoma, small cell bladder cancer, angiosarcoma, chondrosarcoma, malignant fibrosis histiocytoma, malignant peripheral nerve sheath tumor, sarcoma, and primitive neuroectodermal tumor in the bladder [3].

Sarcomatoid carcinoma of the urinary bladder accounts for approximately 0.3% of all bladder tumors [4]. It is defined by the World Health Organization as a biphasic tumor consisting of malignant epithelial and mesenchymal components [5]. More than 70% of the diagnosed patients are advanced-stage, and the most common presenting complaint is hematuria. Compared with conventional urothelial carcinomas in the bladder, it appears as a cancer with rather a poor prognosis showing more invasive and aggressive behavior [6].

A literature search showed that there are a very limited number of publications on sarcomatoid cancer of the bladder, as opposed to the common malignant formations of the bladder. Herein, we aimed to present a case with bladder cancer whose pathological results indicated sarcomatoid carcinoma.

Corresponding author / Sorumlu yazar: Engin Kölükçü Address / Adres: Tokat Devlet Hastanesi, Üroloji Bölümü, Tokat, Türkiye e-Mail: drenginkolukcu@gmail.com

Informed Consent: The author stated that the written consent was obtained from the patient presented in the study.

Hasta Onamı: Yazar çalışmada sunulan hastadan yazılı onam alındığını ifade etmiştir.

Conflict of Interest: No conflict of interest was declared by the authors. Çıkar Çatışması: Yazarlar çıkar çatışması bildirmemişlerdir.

Financial Disclosure: The authors declared that this study has received no financial support. Finansal Destek: Yazarlar bu çalışma için finansal destek almadıklarını beyan etmişlerdir.

> Received / Geliş tarihi: 08.01.2019 Accepted / Kabul tarihi: 14.01.2019 Published / Yayın tarihi: 14.01.2019

Copyright © 2019 The Autnor(5, Published by JOSAM This is an open access article distributed under the terms of the Creative Commons Attribution-Non Commercial-NoDerivatives License 4.0 (CC BY.NC-ND 4.0) where it is permissible to download, share, remix, transform, and buildup the work provided it is properly cited. The work



How to cite / Atti ficin: Kölükcü E, Kılıç S, Uluocak N, Atılgan D, Deresoy FA. Sarcomatoid carcinoma of the urinary bladder: A case report and short review of the literature. J Surg Med. 2019;3(1):118-120.

Case presentation

A 71-year-old male patient presented with a 1-year history of occasional macroscopic hematuria. A detailed history revealed that he had been smoking three packs a day for 40 years. Besides, he had undergone transurethral resection due to a bladder tumor at another hospital about ten years ago and yet he did not attend follow-ups. The operative and pathological details were not available. He had no other history of surgery or a systemic disease. On physical examination, the only pathological finding was suprapubic sensitivity. His laboratory test results were as follows: creatinine 1.31 mg/dl; urea 47.45 mg /dl; hemoglobin 7.11 g/dl.

The patient was hospitalized and three units of blood transfused. Computed tomography revealed a heterogeneously enhancing mass which boundaries cannot be selected clearly and reaching the widest 160mm x102 mm dimensions and covering the bladder lumen almost completely. It was considered as bladder tumor and tumor-associated hematoma. The perivesical fat tissue was normal. Imaging procedure showed no additional major pathological finding (Figure 1).

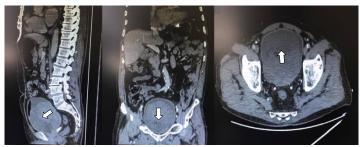

Figure 1: Computed tomography scan showing heterogeneously enhancing bladder mass with hematoma (white arrows)

Bladder irrigation was performed through catheterization and endourological examination was carried out under general anesthesia. Pre-cystoscopy bimanual palpation was unremarkable. Cystoscopy revealed hematoma filling the bladder lumen almost completely, and a broad-based solid tumor with necrotic material on the surface occupying the trigon and right wall of the bladder. Transurethral resection was performed. Surgical pathology report revealed that sarcomatoid carcinoma was present, and the muscularis propria was positive for tumor. Then the patient underwent radical cystectomy and ileal loop diversion. The microscopic evaluation of tissue samples demonstrated that the tumor was composed of epithelioid cells with irregular vesicular nuclei and pale cytoplasm with indistinct borders. Some cells showed spindle morphology with bipolar nuclei and formed bundles with storiform-like growth pattern. The tumor infiltrated both the detrusor muscle and perivesical fat tissue (Figure 2). Immunohistochemical analysis revealed bladder mucosa to be the primary site of origin (Figure 3).

The patient was followed up in the intensive care unit due to respiratory disorder postoperatively and died of respiratory failure on postoperative day three.

Our study was conducted in accordance with the Helsinki Declaration Principles, and was performed after patient's approval with informed consent.

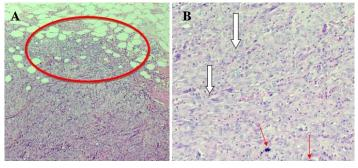

Figure 2: Histopathological examination of the bladder mass, A: Tumoral invasion through muscularis propria to the perivesical fat tissue (red ellipse) (x10), B: Semi epitheloid-spindle cells arranged in trabeculae and bundles (white arrows), frequent mitoses and highly variable nuclear atypia (red arrows) (x20)

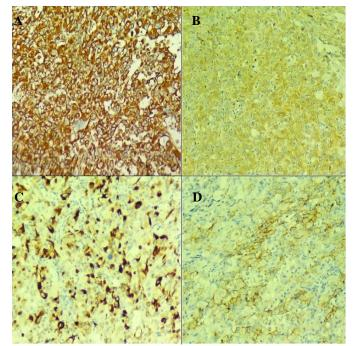

Figure 3: Immunohistochemical analyses of the bladder mass: Vimentin (A), Fascin (B), CK7 (C) and EMA (D) expressions in tumor cells

Discussion

Sarcomatoid carcinoma can be seen in many different parts of the body such as the genital system, thymus, skin, breast, spleen, pancreas, peritoneum and upper and lower respiratory system. However, the most common organ involved is the uterus in postmenopausal women, and the bladder in men [4,7]. The location of sarcomatoid cancers is also important in the clinical course of the tumor. Those seen in the upper respiratory tract or gastrointestinal system have a rather better prognosis. However, the tumors diagnosed in the urogenital system, such as the bladder, show a highly aggressive course [4]. Sarcomatoid cancers are seen most commonly in individuals over 60 years of age and less frequently in women than men. In previous publications, sarcomatoid cancers of the bladder have been described using a variety of terminologies such as carcinosarcoma, metaplastic cancers, Müllerian tumors, spindle cell cancer, heterologous differentiated tumors or malignant mixed mesodermal tumors [4,8].

Symptomatology in sarcomatoid cancers of the bladder is very similar to the transitional cell tumors frequently observed in the bladder. As the macroscopic hematuria is the main complaint, the recurrent urinary tract infections, suprapubic pain, and dysuria are the other signs and symptoms [3,9]. Similarly, the main symptom was macroscopic hematuria in our case. There are many factors strongly associated with sarcomatoid cancer of bladder such as smoking, the radiation exposure, cyclophosphamide use, and recurrent cystitis [6,10]. The patient discussed in this report had a history of heavy smoking. Previous studies showed that tumor diameters were highly variable. The most common site of tumor cells is in the bladder base, and most of them are exophytic, ulcerated, invasive in-nature with bleeding and necrotic areas [4,11]. Pathological evaluation revealed that the tumor consists of transitional epithelial cells as well as sarcomatoid components. The sarcomatoid component comprises a mixture of a spindle or round pleomorphic cells resembling those seen in leiomyosarcoma, chondrosarcoma or other sarcomatoid neoplasms. The carcinomatous component may show a papillary or non-papillary configuration with features of adenocarcinoma, squamous cell carcinoma or small cell carcinoma; or may be present only as carcinoma in situ. The tumor may contain myxoid or sclerosing areas, as well as necrosis [12].

Perret et al. [13] analyzed 47 patients with sarcomatoid cancers of the bladder and concluded that 83% of them had muscularis propria involvement. Erdemir et al. [4] evaluated 159 patients who underwent radical cystectomy in their department and found that only 0.031% of them had sarcomatoid cancer. They also reported that all patients diagnosed with sarcomatoid cancer were in stage 2 and above. In a similar study, Beltran et al. [10] found that all patients evaluated in their clinical analysis were in advanced stages. Similarly, the case in our study was in the advanced stage.

There are several treatments for sarcomatoid cancers of the bladder. These are transurethral tumor resection, partial cystectomy, radical cystectomy, and radiotherapy and/or chemotherapy protocols applied with these treatment modalities. However, all these treatment options have highly limited efficacy [4,14]. The survival time is quite short, below 24 months after surgery [4]. A retrospective study involving 221 cases with sarcomatoid cancers of the bladder reported that the 5-year cancer-specific survival rate after radical cystectomy was 20.3%. In the same study 1, 5 and 10 year survival rates were reported to be 53.9%, 28.4% and 25.8%, respectively [15]. In another study evaluating patients with the diagnosis of sarcomatoid cancers of the bladder, Wright et al. [6] performed transurethral resection in 119 patients and cystectomy in 79 patients, and a total of 34 patients received postoperative radiotherapy. The researchers reported the mean survival time was 14 months. In our study, the patient died of postoperative respiratory failure. Therefore, we do not have disease-related survival data.

Transurethral resection is a very critical procedure for diagnostic and therapeutic purposes in patients with an image suggesting a mass within the bladder lumen. With this endourological intervention applied in almost all urology clinics, the type and extent of the cancer cells and the prognosis are determined, and treatment of the disease is planned. The patient in our report had presented with macroscopic hematuria. The first invasive procedure he underwent was cystourethroscopy followed by transurethral resection. There is no standardized approach to the treatment of sarcomatoid cancers of the bladder. However, many urology units carry out radical cystectomy and then chemotherapy or radiotherapy [14]. In our case, radical In conclusion, we think that clinicians should consider rare biphasic tumors such as sarcomatoid carcinomas of the bladder in patients presenting with hematuria in the differential diagnosis and a multidisciplinary treatment approach should be adopted.

References

- Antoni S, Ferlay J, Soerjomataram I, Znaor A, Jemal A, Bray F. Bladder Cancer Incidence and Mortality: A Global Overview and Recent Trends. Eur Urol. 2017;71(1):96-108. doi: 10.1016/j.eururo.2016.06.010.
- Çakan M, Özer U, Aldemir M, Yalçınkaya F, Altuğ U. Treatment Results of Radical Cystectomy+Chemotherapy and Transurethral Resection+Chemotherapy in Patients with Invasive Bladder Carcinomas. Turk J Urol. 2006;32(4):453-7.
- Yücel C, Keskin MZ. Rare Malign Tumors of Bladder: Review of the Literature. J Reconstr Urol. 2017;7(1):19-24. doi: 10.5336/urology.2016-52091.
- Erdemir F, Uluocak N, Tunç M, Özcan F, Gökçe Ö, Kılıçaslan I. Sarcomatoid Carsinoma of the Urinary Bladder. Turk J Urol. 2006;32(4):462-6.
- Wick MR, Swanson PE. Carcinosarcomas: current perspectives and an historical review of nosological concepts. Semin Diagn Pathol. 1993;10(2):118-27.
- Wright JL, Black PC, Brown GA, Porter MP, Kamat AM, Dinney CP et al. Differences in survival among patients with sarcomatoid carcinoma, carcinosarcoma and urothelial carcinoma of the bladder. J Urol. 2007;178(6):2302-6. doi: 10.1016/j.juro.2007.08.038.
- Tan A, Ünal E, Özdemir NÖ, Çelen İ. Sarcomatoid Carcinoma of the Urinary Bladder: Case Report. Clin Anal Med. 2015;6(Suppl 2):188-90. doi:10.4328/JCAM.1401.
- Okatan KB, Mollamehmetoğlu B, Okatan AE. Bladders osteosarcoma component dominant sarcomatoid carcinoma. Pam Med J. 2015;8(3):247-50. doi: 10.5505/ptd.2015.65902.
- Yıkılmaz TN, Baş O, Arık Aİ, Hızlı F, Başar H. Rare malignancies of the bladder: Case series and review of the liiterature. Dicle Medical Journal. 2014;41(4):767-72. doi:10.5798/diclemedj.0921.2014.04.0518
- Lopez-Beltran A, Pacelli A, Rothenberg HJ, Wollan PC, Zincke H, Blute ML, et al. Carcinosarcoma and sarcomatoid carcinoma of the bladder: Clinicopathological study of 41 cases. J Urol. 1998;159(5):1497-503. doi:10.1097/0000539219980500000023
- Jones EC, Young RH. Myxoid and sclerosing sarcomatoid transitional cell carcinoma of the urinary bladder: a clinicopathologic and immunohistochemical study of 25 cases. Mod Pathol. 1997;10(9):908-16.
- Ikegami H, Iwasaki H, Ohjimi Y, Takeuchi T, Ariyoshi A, Kikuchi M. Sarcomatoid carcinoma of the urinary bladder: a clinicopathologic and immunohistochemical analysis of 14 patients. Hum Pathol. 2000;31(3):332-40.
- 13. Perret L, Chaubert P, Hessler D, Guillou L. Primary heterologous carcinosarcoma (metaplastic carcinoma) of the urinary bladder: a clinicopathologic, immunohistochemical, and ultrastructural analysis of eight cases and a review of the literature. Cancer. 1998;15;82(8):1535-49.
- Özkan A, Can Balcı MB, Hazar Aİ, Gezmiş CT, Kurtuluş FO, Nuhoğlu B. Sarcomatoid and Lymphoepithelioma Like Differentiated Carcinoma of the Urinary Bladder: Partial Cystectomy a Case Report. JAREM. 2014;1:35-7. doi: 10.5152/jarem.2014.511.
- Wang J, Wang FW, Lagrange CA, Hemstreet GP, III, Kessinger A. Clinical features of sarcomatoid carcinoma (carcinosarcoma) of the urinary bladder: analysis of 221 cases. Sarcoma. 2010;2010:7:454792. doi: 10.1155/2010/454792