

EDİTÖRE MEKTUP / LETTER TO THE EDITOR

Loculated transudate

Loküle transüde

Uğur Gönlügür¹**©**, Tanseli Gönlügür²**©**, Şule Özer¹**©**

- ¹ Canakkale 18 Mart University, School of Medicine, Canakkale, Turkey
- ² Canakkale State Hospital, Department of Chest Diseases, Canakkale, Turkey

Cukurova Medical Journal 2020;45(3):1263-1264

To the Editor,

The association between heart failure and phantom tumor has been well known for years. Because drainage mechanism exists in parietal pleura, phantom tumors generally localize between fissures. Loculated transudate in peripheral lung areas is extremely rare^{1,2}. We present an interesting case of encapsulated transudative pleural effusion associated with pneumonia.

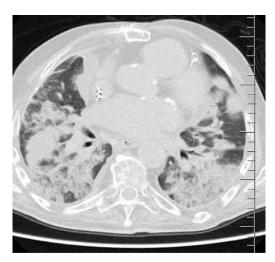

Figure 1: Chest CT-scan showing bilateral parenchymal infiltrations without pleural effusionin lower zones.

A 79-year-old man presented with a productive cough and dyspnea of one week in duration. He had diabetes mellitus for 20 years. There was left

ventricular diastolic dysfunction and ejection fraction 40 per cent.

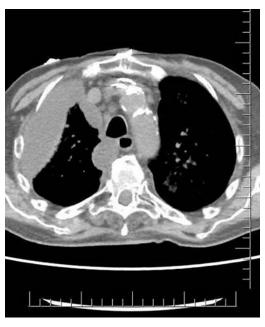

Figure 2: Chest CT-scan demonstrating loculated pleural effusion in right upper zone

He received implantable cardioverter defibrillator in 2018 for ventricular arrhythmia. Computed tomography (CT) of the chest showed bilateral pulmonary infiltrations. He was diagnosed with pneumonia and treated with ampicillin/sulbactam (4x1 gram). Chest CT demonstrated a loculated pleural effusion at the apical region of the right upper

Yazışma Adresi/Address for Correspondence: Dr. Uğur Gönlügür, Canakkale 18 Mart University, School of Medicine, Department of Chest Diseases, Canakkale, E-mail: gonlugur@gmail.com

Geliş tarihi/Received: 12.10.2019 Kabul tarihi/Accepted: 17.11.2019 Çevrimiçi yayın/Published online: 30.08.2020

lobe (Figure 1). Pleural fluid LDH was 97 U/L, protein 1.7 g/dL, albumin 1.2 g/dL, and glucose 135 mg/dL whereas LDH was 411 U/L, protein 6.3 g/dL, albumin 3.2 g/dL, and glucose 118 mg/dL in simultaneous blood sample. He lost consciousness suddenly at the third day of hospitalization. At this point, no pulse was present and the monitor displayed ventricular fibrillation. Chest compressions were started and regular sinus rhythm was restored after one biphasic external defibrillation at a dose of 200 Joules.

The pleural fissures, formed by a double layer of visceral pleura, represent extensions of the pleural space between lobes of the lungs. Localized transudative effusion between fissures, known as phantom tumor or vanishing tumor, can be seen during fluid overload 1. Because most pleural fluid drainage occurs through parietal pleural lymphatics 3, effusions tend to localize in visceral site rather than parietal pleura. We found only two reports of loculated transudates in peripheral lung regions 1,2. Encapsulated transudative effusion was affected right upper region in one paper 1 and in our patient. The predilection of this area may be due to higher negativity in the intrapleural pressure 4 or pleural adhesions caused by repeated thoracentesis1. In conclusion, loculated transudate strongly suggests an unstable cardiac event, and it can present with atypical localization.

Yazar Katkıları: Çalışma konsepti/Tasarımı: UG, TG, ŞU; Veri toplama: UG, TG, ŞU; Veri analizi ve yorumlama: UG, TG, ŞU; Yazı taslağı: UG, TG, ŞU; Çeriğin eleştirel incelenmesi: UG, TG, ŞU; Son onay ve sorumluluk: UG, TG, ŞU; Teknik ve malzeme desteği: yok; Süpervizyon: UG, TG, ŞU; Fon sağlama (mevcut ise): yok.

Hakem Değerlendirmesi: Dış bağımsız.

Çıkar Çatışması: Yazarlar çıkar çatışması beyan etmemişlerdir. Finansal Destek: Yazarlar finansal destek beyan etmemişlerdir.

Author Contributions: Concept/Design: UG, TG, ŞU; Data acquisition: UG, TG, ŞU; Data analysis and interpretation: UG, TG, ŞU; Drafting manuscript: UG, TG, ŞU; Critical revision of manuscript: UG, TG, ŞU Final approval and accountability: UG, TG, ŞU; Technical or material support: n/a; Supervision: UG, TG, ŞU; Securing funding (if available): n/a.

Peer-review: Externally peer-reviewed.

Conflict of Interest: Authors declared no conflict of interest. Financial Disclosure: Authors declared no financial support

KAYNAKLAR

- Kho SS, Tay PS, Lee J, Tie ST. Loculated transudative pleural effusion masquerading as right upper lobe consolidation in a haemodialysis patient. AME Case Rep. 2017;1:4.
- Miserocchi G. Mechanisms controlling the volume of pleural fluid and extravascular lung water. Eur Respir Rev. 2009;18:244-52.
- Pereira W Jr, Kovnat DM, Snider GL. Subcostal loculated pleural effusion in congestive heart failure: an unusual case of vanishing tumor. Am J Med Sci. 1975;269:395-8.
- Banyai AL. Predilection of the right hemithorax for diseases. Chest 1969; 56: 23.