

Oral Candidosis: Aetiology, Clinical Manifestations, Diagnosis and Management

Birsay Gümrü Tarçın

Marmara University Faculty of Dentistry, Department of Oral Diagnosis and Radiology, Istanbul-Turkey

Yazışma Adresi / Address reprint requests to: Birsay Gümrü Tarçın
Marmara University Faculty of Dentistry, Department of Oral Diagnosis and Radiology, Büyükgiftlik Sok. No: 6 34365 Nişantaşı, Şişli, İstanbul-Turkey
Telefon / Phone: +90-212-231-9120 Faks / Fax: +90-212-246-5247 Elektronik posta adresi / E-mail address: bgumru@marmara.edu.tr
Kabul tarihi / Date of acceptance: 22 Ağustos 2011 / August 22, 2011

ÖZET

Oral kandidozis: Etiyoloji, klinik özellikler, tanı ve tedavi

Oral kandidozis dişhekimliği pratiğinde en sık karşılaşılan fungal enfeksiyondür. Birçok farklı klinik görünümde ortaya çıkabildiğinden, klinik tanı ve tedavisi genellikle zordur. Hastalık sıklıkla sistemik rahatsızlığı olan spesifik hasta gruplarında ortaya çıkmaktadır. Bu nedenle, oral kandidozis tedavisi öncelikle predispozisyon yaratan durumların kapsamlı tetkikini içermelidir. Bu derlemede sık karşılaşılan oral kandidal lezyonların etiyojisi, klinik görünümü, tanı ve tedavi stratejileri kapsamlı bir şekilde gözden geçirilmektedir.

Anahtar sözcükler: Oral kandidozis, candida, predispozan faktörler, antifungal tedavi

ABSTRACT

Oral candidosis: aetiology, clinical manifestations, diagnosis and management

Oral candidosis is the most common fungal infection encountered in dental practice. Clinical diagnosis and management of oral candidosis is usually complicated, because it is encountered in a wide variety of clinical presentations. The disease often manifests in specific patient groups that are systemically compromised. Therefore, the management should always cover a thorough investigation of underlying predisposing conditions. This review provides a comprehensive overview of the aetiology, clinical presentations, diagnosis, and management strategies of common oral candidal lesions.

Key words: Oral candidosis, candida, predisposing factors, antifungal therapy

INTRODUCTION

In recent years, the number of immunocompromised individuals dramatically increased due to various factors including increasing incidence of diabetes, prolonged average life expectancies, the widespread use of broad-spectrum antibiotics and immunosuppressive agents, invasive surgical procedures such as solid organ or bone marrow transplantation and the advent of the human immunodeficiency virus (HIV). In connection to this, the incidence of opportunistic infections -oral candidosis being the most clinical relevant for dental health professionals- has increased.

This review provides a comprehensive overview of the aetiology, clinical presentations, diagnosis, and management strategies of oral candidosis commonly encountered in dental practice.

1. AETIOLOGY and PATHOGENESIS

Candidosis is the most common fungal infection of the oral cavity and is caused by an overgrowth of commensal *Candida* species. *Candida albicans* (*C. albicans*) is the most commonly isolated species in both health and disease. Less common species include *C. glabrata*, *C. tropicalis*, *C. guilliermondii*, *C. krusei*, *C. parapsilosis*, and *C. kefyr*, and more recently, *C. dubliniensis* (1-5).

Colonization by *Candida* in the oral cavity does not necessarily equate to infection; a significant proportion of healthy individuals continuously harbor strains of *C. albicans* (1,4). Reported symptom-free oral carriage rate varies between 25-75%, depending on the population sampled and the sensitivity of the sampling technique (2-7). In oral cavity, *C. albicans* is most commonly isolated from the dorsum of the tongue followed by the palate and

Table 1: Host factors predisposing to oral candidosis

Systemic factors	Local factors
<ul style="list-style-type: none"> ➤ Physiological factors infancy, old age ➤ Endocrine disorders diabetes mellitus, hypothyroidism ➤ Nutritional factors iron, folate, or vitamin B12 deficiency ➤ Blood dyscrasias and malignancies acute leukemia, agranulocytosis ➤ Immune defects, immunosuppression AIDS, thymic aplasia 	<ul style="list-style-type: none"> ➤ Xerostomia Sjögren's syndrome, radiotherapy, medications ➤ Medications broad spectrum antibiotics, corticosteroids ➤ High-carbohydrate diet ➤ Dentures changes in environmental conditions, trauma, overnight denture wearing, denture hygiene ➤ Smoking

the buccal mucosa (2,6,8).

Candida species are harmless commensal members of the normal oral microbial flora just as they are in the skin, gastrointestinal tract and vagina (7-9). Whether the organism remains as a commensal, or proliferates and causes disease, is usually determined by virulence factors of the pathogen and predisposing factors of the host (1,4,5,8-12).

The transition from commensalism to disease may be associated with the virulence characteristics of Candida such as adherence, germ tube formation, dimorphism, phenotypic switching, toxins, and hydrolytic enzymes (13-15). However, it is widely accepted that predisposing host factors are of paramount importance in the development of the candidal infection (Table 1). The most relevant of these host factors are discussed below.

Predisposing Host Factors

Endocrine disorders

Diabetes mellitus (DM) may increase susceptibility to development of candidal infections owing to immune system aberrations such as impaired opsonization and decreased chemotactic activity of neutrophils and monocytes (16).

Candida-associated lesions including denture stomatitis, median rhomboid glossitis, and angular cheilitis have been reported to be more prevalent in patients with DM (17). The individuals with DM are more prone to candidal infections, particularly when host resistance is modified due to local factors such as smoking and denture wearing (17,18).

Patients with poorly controlled DM may exhibit reduced salivary flow rates, reduced salivary pH, increased salivary glucose levels -factors known to facilitate oral candidal growth and colonization (18-21). While some studies have

demonstrated an increased prevalence of Candida in the oral cavity of diabetic subjects (17-19,22), comparable studies present contradictory findings with reduced rates of candidal carriage in diabetic patients compared with healthy controls (23,24).

Nutritional factors

Several nutritional deficiencies may result in a diminished host defense and loss of epithelial integrity, which may facilitate subsequent fungal invasion and infection (10).

Iron deficiency anemia has been proposed as an important factor in the aetiology of oral candidosis (9,25). Decreased lymphocyte response to Candida antigens in some iron-deficient subjects was associated with an increased frequency of *C. albicans* in the oral cavity, suggesting that iron deficiency may predispose to oral candidosis by depressing cell-mediated immunity (9,26). Deficiencies of vitamin B12 and folic acid may also predispose to oral candidosis (27).

Blood dyscrasias and malignancies

Solid organ or haematological malignancies and their treatment with cytotoxic chemotherapy or radiotherapy are associated with impairment of host defense mechanisms, and increase the risk for development of oral candidosis. Reduced salivary function, epithelial alterations, and mucositis may result from chemotherapy or radiotherapy, and produce an oral environment favorable to fungal penetration and infection (10,28).

Immune defects, immunosuppression

Oral candidosis is a common manifestation in a variety of immunodeficiencies. Both humoral and cell-mediated

immune systems participate in the prevention and elimination of candidosis (28,29). Reduced or defective immune function increases susceptibility to such infections. In HIV infection, the immunodeficiency affecting T-helper lymphocytes makes the infected patients more predisposed to secondary infections, notably opportunistic candidal infections (28,30).

Candidosis is also a common manifestation of a variety of other immunodeficiencies, including severe combined immunodeficiency syndrome, DiGeorge syndrome, hereditary myeloperoxidase deficiency and Chediak-Higashi syndrome (30).

Xerostomia

Saliva is important in maintaining the normal oral microflora. It dilutes pathogenic antigens and mechanically cleanses the mucosa. Salivary antibodies and numerous non-specific antimicrobial factors are important in decreasing fungal adherence and colonization. The flow of saliva may be compromised by aging, radiotherapy of the head and neck, medications and Sjögren's syndrome leading to an increased risk of oral candidosis (2,4,10,31).

Medications

Use of broad-spectrum antibiotics may predispose patients to oral candidal infections by eliminating the normal symbiosis between bacterial and yeast flora (4,10,16). Use of glucocorticoids (systemic or topical) increases the risk of oral candidosis by suppressing the cell-mediated immunity (4,10,32).

Immunomodulatory and cytotoxic drugs administered in the treatment of an extensive range of immune-mediated, inflammatory and neoplastic disorders, and to prevent rejection following blood and solid organ transplants lower resistance to fungal overgrowth by inducing neutropenia and suppressing cell-mediated immunity (28).

A large number of prescribed drugs elicit xerostomic side effects. Those most commonly implicated include antidepressants, antipsychotics, anticholinergics, diuretics, antihypertensives and antiadrenergics (33). The reduction in salivary cleansing action and antifungal salivary constituents (lactoferrin, lysozyme, histatins and immunoglobulins) may provide a favorable environment for fungal overgrowth.

High-carbohydrate diet

High-carbohydrate intake has been assumed to predispose to oral candidosis. This is supported by in vitro studies showing that the growth of *Candida* in saliva is enhanced by glucose despite the presence of a nutrient-competing bacterial salivary flora (34). Furthermore, the adhesive properties of *C. albicans* to oral epithelial cells and to acrylic surfaces are augmented by dietary carbohydrates (9). In studies investigating the effects of dietary sugars on candidal adhesion and biofilm formation, glucose was shown to be the most effective followed by galactose and sucrose (35,36).

Dentures

Dentures may produce a local environment with relatively acidic and anaerobic conditions by decreasing the flow of oxygen and saliva to the underlying tissue (4,8-10,37,38). In such an environment, extracellular hydrolytic enzymes of *C. albicans* may be active (39-41).

Overnight denture wearing contributes to increased irritation from denture and enhanced growth of *Candida* in a moist, occluded environment (12). Mechanical trauma from a poorly fitting denture may reduce tissue resistance and increase the permeability of the epithelium to soluble *Candida* antigens and toxins thereby promoting infection (9,10,27,37).

Smoking

Smoking, either alone or in combination with other factors, appears to be an important predisposing factor for oral candidosis (6,23,42,43). However, the exact mechanism of action has not yet been established (44). One possible explanation could be that smoking may lead to localized epithelial alterations that facilitate candidal colonization (45). An alternative hypothesis is that cigarette smoke may contain nutritional factors for *C. albicans*. Aromatic hydrocarbons contained in cigarette smoke may be converted to carcinogen end products by *Candida* species (46). These partly explain why smokers may be more prone to candidal infections.

2. CLINICAL MANIFESTATIONS

Oral candidosis may present in a variety of clinical forms. The most commonly used classification of oral candidosis is the one proposed by Lehner in 1967 (47).

Table 2: Revised classification of oral candidosis (48)

PRIMARY ORAL CANDIDOSIS	SECONDARY ORAL CANDIDOSIS
<ul style="list-style-type: none"> ➤ Acute forms <ul style="list-style-type: none"> Pseudomembranous Erythematous ➤ Chronic forms <ul style="list-style-type: none"> Pseudomembranous Erythematous Hyperplastic (nodular or plaque-like) ➤ Candida-associated lesions <ul style="list-style-type: none"> Denture stomatitis Median rhomboid glossitis Angular cheilitis ➤ Keratinized primary lesions superinfected with Candida <ul style="list-style-type: none"> Leukoplakia Lichen planus Lupus erythematosus 	<p>Oral manifestations of systemic mucocutaneous candidosis</p>

However, in this review, it was preferred to use the revised classification proposed by Axéll et al. (48) as it is clinically more appropriate (Table 2).

2.1. PRIMARY ORAL CANDIDOSIS

Acute and Chronic Forms

1. Pseudomembranous candidosis

This form of the disease is the most common in immunocompromised individuals such as infants, the elderly, those on corticosteroid or long term broad-spectrum antibiotic therapy, those with severe underlying conditions such as poorly controlled diabetes mellitus, leukemia, and HIV infection/AIDS.

It is characterized by whitish creamy plaques resembling



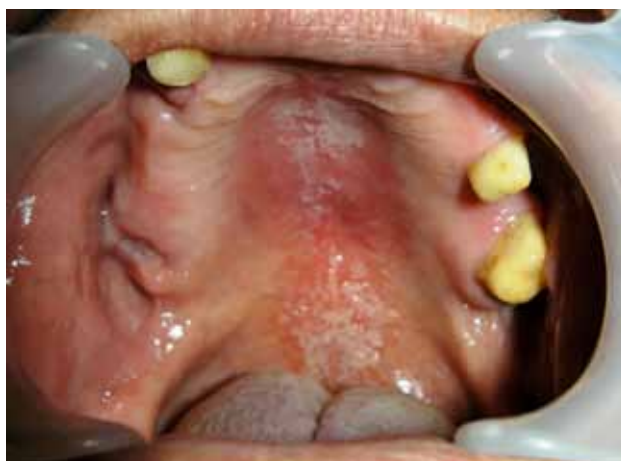

Figure 1: Pseudomembranous candidosis in a patient using steroid inhaler for management of asthma

milk curds on the tongue, palate and buccal mucosa (Fig. 1) (2-5,8,10-12,49). The lesions can be wiped away leaving behind an erythematous mucosal surface which may bleed slightly. The plaques consist of necrotic material, desquamated epithelial cells, fibrin, yeast cells and hyphae, food debris, and bacteria.

2. Erythematous candidosis

This variant, previously known as “antibiotic sore mouth”, is mainly associated with the chronic use of broad-spectrum antibiotics. Broad-spectrum antibiotics lower the oral bacterial population and facilitate subsequent overgrowth of *Candida* by alleviating competitive pressures.

Clinically, erythematous candidosis is characterized by localized erythematous areas commonly on the dorsum of the tongue and palate, and less commonly on the buccal mucosa (2-4,8,10-12,49). Erythematous candidosis is the only form of oral candidosis that is consistently painful.

This variant is sometimes referred to as “atrophic candidosis”. The value of using the term “atrophic” to describe a red area is not comprehensive enough. Because redness may be caused not only by reduced epithelial thickness (atrophy) but also by increased vascularity. Therefore the use of the term “erythematous” which means red/reddened should be preferred (49).

3. Hyperplastic candidosis

Chronic hyperplastic candidosis, occasionally referred to as “candidal leukoplakia”, appears as well-demarcated,



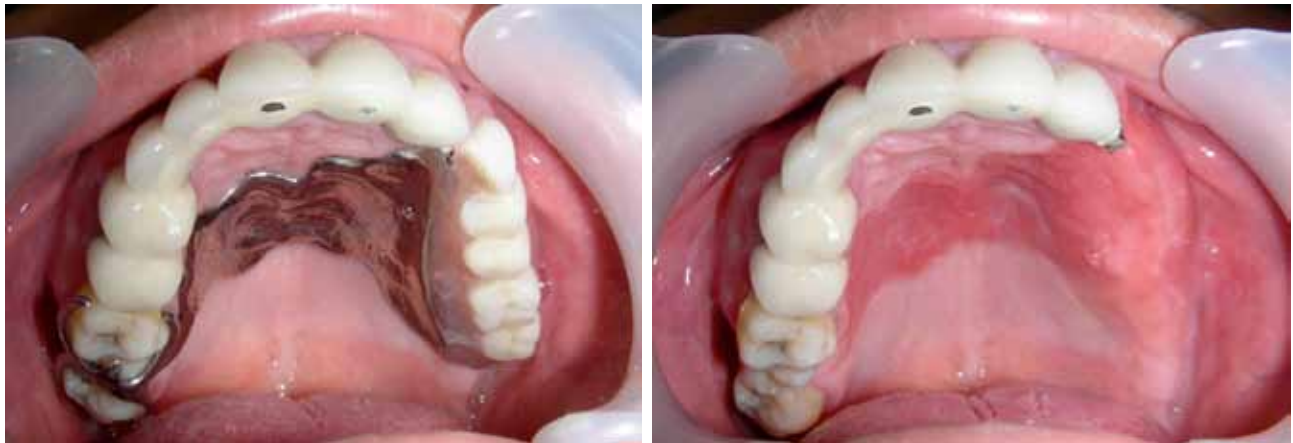

Figure 2a&b: Denture stomatitis, showing localized erythema of tissues covered by dentures

slightly elevated, adherent homogeneous or nodular white plaques that cannot be wiped away (2-5,8,10-12). The most common location is the commissural region of the buccal mucosa, and less frequently the dorsum of the tongue.

Almost all patients with hyperplastic candidosis are smokers. Recognition of such lesions is important, as the condition has been associated with varying degrees of dysplasia and malignancy (8).

Candida-associated Lesions

1. Denture stomatitis (Denture-associated erythematous candidosis)

Denture stomatitis is a chronic inflammation of denture-bearing mucosa (Fig. 2a&b). Classically, the lesion presents as erythema restricted only to the denture supporting area (2,3,12). The condition is usually asymptomatic. However, patients may complain of slight soreness or burning sensation. Denture stomatitis is commonly associated with angular cheilitis and median rhomboid glossitis (11,42,50).

2. Median rhomboid glossitis

Median rhomboid glossitis is characterized by an erythematous, elliptical or rhomboid-like area representing atrophy of the filiform papillae located on the midline of the dorsum of the tongue just anterior to the circumvallate papillae (42,49). Although median rhomboid glossitis was accepted as a developmental anomaly for a long time, recent evidence indicates that it may be an acquired chronic oral candidosis (42).

3. Angular cheilitis

Clinically, angular cheilitis appears as erythematous, fissured lesions affecting the corners of the mouth (2,3,5,10,12). Facial skin folds and wrinkling along the labial commissures and nasolabial folds, especially in older individuals, may cause saliva accumulation and a moist environment that predisposes to angular cheilitis. This is seen commonly in denture-wearing patients with reduced vertical occlusal dimension. While nutritional factors, such as iron or vitamin B12 deficiency, have all been implicated in the development of these lesions, it is now accepted that most are caused by *Candida* species and/or *Staphylococci* and *Streptococci* (4, 51).

Keratinized Primary Lesions Superinfected with Candida

Candida is usually present in non-homogeneous leukoplakias, and it is believed that the organisms are secondary invaders (52). In patients with oral lichen planus, the lesions are frequently infected by *Candida* (52,53). The underlying cause of secondary candidal infection of these lesions may be structural changes of the epithelial surface or alterations in the cell-mediated immune response against *C. albicans* (9,53).

2.2. SECONDARY ORAL CANDIDOSIS

Chronic Mucocutaneous Candidosis

Chronic mucocutaneous candidosis (CMC) is characterized by persistent or recurrent superficial

candidosis of the skin, nails, and mucosal membranes (5,51). CMC is associated with a defect in cell-mediated immunity that may either be limited to *Candida* antigens or be part of a more general immune abnormality (51). CMC is associated with a variety of primary immunodeficiencies, such as severe combined immunodeficiency syndrome, Nezelof syndrome (thymic aplasia), DiGeorge syndrome (congenital thymic aplasia), hyperimmunoglobulin E syndrome, myeloperoxidase deficiency, and endocrinopathies, especially Addison's disease and hypoparathyroidism (54).

3. DIAGNOSIS

In most cases, the diagnosis of oral candidosis is based on clinical signs and symptoms in conjunction with a thorough medical and dental history (4,8,28). When the clinical diagnosis is unclear, additional tests, such as exfoliative cytology, culture, or tissue biopsy, may be useful (3,8,55,56). Each additional test has specific advantages and disadvantages, and the decision about the test to be done depends on the nature of the lesion to be investigated (28).

Exfoliative cytology involves scraping the suspected lesion with a sterile metal spatula or wooden tongue blade, and smearing the sample onto a glass slide. The specimen is then air dried and fixed in alcohol (8,56). Identification of the fungal pseudohyphae within exfoliative cytologic preparations, often provided by periodic acid-Schiff (PAS) staining, is the optimal standard for the diagnosis of oral candidosis (38,56). Because *Candida* is a member of the endogenous flora in a high percentage of individuals, the presence of blastospores (budding yeasts) without hyphae in the absence of clinical signs and symptoms indicates the commensal status (10).

To obtain cells for culture, a sterile cotton swab is scraped over the suspected area and cultured on specific media to verify the presence of a fungal infection. Sabouraud's dextrose agar (SDA) is usually recommended, often in combination with a second differential medium (e.g., commercial chromogenic agars) (55). Aerobic culturing on SDA at 37°C for 24-48 hours results in the formation of convex, cream colonies (3,7,55).

Biopsy is particularly useful for the diagnosis of chronic hyperplastic candidosis (56). If the lesion is clinically suggestive of chronic hyperplastic candidosis but does not

respond to antifungal therapy, a biopsy should be performed to rule out the possibility of *C. albicans* superimposed on epithelial dysplasia, squamous cell carcinoma, leukoplakia, or lichen planus (3).

4. MANAGEMENT

Successful management of patients with oral candidosis requires identification, and where possible correction, of the underlying predisposing factors. Without this recognition, subsequent treatment using antifungal therapy may only result in the temporary relief of the infection, with inevitable relapses. Therefore, acquiring a thorough medical and dental history is an essential component of the management process (4,10,30,51,56).

Any nutritional deficiency states (iron, folate and vitamin B12), diabetes mellitus, and any immunodeficiencies should be excluded (28,51,56). Any pharmacologic agents that may contribute should be identified, and if practical, substituted for an alternative drug. Use of corticosteroid inhalers for asthma should be coupled with rinsing the mouth with water after each use (51). Instructions should be provided on appropriate oral hygiene practices.

If the correction of the underlying predisposing factor(s) is not possible, such as an underlying disease as HIV infection or immunosuppressive therapy following organ or bone marrow transplant, antifungal therapy is necessary. Antifungal drug choice is determined by several factors, including the patient's medical history, oral symptoms, severity of infection and predicted compliance with application method (10,28). Classification of antifungal agents is based on the target of activity, and in the treatment of oral candidosis the two classes most commonly used are the polyene and azole antifungal agents.

The treatment of mild, localized oral candidosis usually consists of topical antifungal therapy. Nystatin has been the traditional drug of choice. Nystatin oral suspension (100000 IU/ml) is used as a mouthrinse four times a day for approximately 2 minutes, then swallowed (10,28). Patients should avoid eating or drinking for 20 minutes after using Nystatin oral suspension. Intraoral appliances should be removed during the treatment as the medication works topically and must be in contact with the tissue (4,38,57). Oral suspension of Nystatin contains abundant sucrose, so patients with natural teeth should be advised to brush

thoroughly before each use of the agent. In order to assess the effectiveness of therapy, a follow-up appointment is usually scheduled 3 to 7 days after the beginning of antifungal treatment (10). Treatment duration varies between 7-14 days, with therapy continued at least for 2-3 days after the last clinical signs and symptoms have disappeared. Some authors have recommended that the use of antifungal agents should be continued for at least twice the time required for the resolution of clinical signs and symptoms in order to ensure that *Candida* levels are back at the normal level (10,12). On the other hand, Nystatin is proposed to be ineffective for candidal lesions in cancer patients (56). Also, because of its high sucrose content, it is contraindicated in the treatment of oral candidosis in patients with diabetes mellitus (4). In these cases, oral suspension of Fluconazole (5mg/ml) can be considered as another topical treatment option.

A wide variety of mouthwashes, including chlorhexidine gluconate, trichlosan and essential oils, exhibits anti-candidal activity (51). Studies have shown that 0.2% chlorhexidine gluconate mouth rinses present clinical benefit in the treatment of oral candidosis. However, there are reports of reduced efficacy of Nystatin when used in combination with chlorhexidine gluconate, and therefore it is often advised to delay Nystatin treatment for 30 min after the use of chlorhexidine mouthwash (4,38,51).

Failure to respond clinically to the topical therapy might be the initial sign of underlying immunosuppression arising from undiagnosed systemic diseases. In this case, the use of systemic antifungal agents may be warranted. Once-daily regimen of Fluconazole may be an excellent systemic

therapeutic choice with few side effects and drug interactions (10,51). The effects of Fluconazole in the oral cavity are enhanced as it is secreted in saliva at levels equivalent to those achieved in the plasma (4,51). In the course of the systemic treatment, topical antifungal therapy may be continued as it reduces the dose and duration of the systemic treatment required (4).

In patients with denture stomatitis, in addition to the use of antifungal agents and strict oral and denture hygiene measures, the fit of the dentures should be evaluated and corrected (9,38,56,58). Recommendations would include the regular use of antimicrobial denture cleansers with anti-candidal properties such as the mouthwashes mentioned above, together with the removal of dentures at night (51,58). Other chemical cleansers such as alkaline peroxides, alkaline hypochlorites, acidic solutions, ethylenediaminetetraacetic acid (EDTA) may also be employed.

In summary, dental practitioners should be prepared to play a central role in the diagnosis and management of oral candidal infections. The diagnosis of oral candidosis is generally based on clinical signs and symptoms, and can be supported by additional tests such as exfoliative cytology, culture and biopsy. Management should be based on the patient's medical history, clinical presentation and symptoms. In case of failure to respond to topical antifungal therapy, systemic antifungal therapy should be considered; and the patient should be evaluated for the presence of undiagnosed predisposing systemic diseases. Patient's response and compliance to antifungal therapy should be monitored by follow-up appointments in order to maximize therapeutic effectiveness.

REFERENCES

1. Cannon RD, Holmes AR, Mason AB, Monk BC. Oral Candida: Clearance, colonization, or candidiasis? *J Dent Res.* 1995;74: 1152-1161.
2. Marsh P, Martin M. Oral fungal infections. *Oral Microbiology.* 4th ed. Oxford: Wright; 1999. p.153-162.
3. Neville BW, Damm DD, Allen CM, Bouquot JE. Fungal and protozoal diseases. *Oral & Maxillofacial Pathology.* 2nd ed. Philadelphia: Saunders; 2002. p.189-197.
4. Akpan A, Morgan R. Oral candidiasis. *Postgrad Med J.* 2002;78: 455-459.
5. de Almeida OP, Scully C. Fungal infections of the mouth. *Braz J Oral Sci.* 2002;1: 19-26.
6. Oliver DE, Shillitoe EJ. Effects of smoking on the prevalence and intraoral distribution of *Candida albicans*. *J Oral Pathol.* 1984;13: 265-270.
7. Webb BC, Thomas CJ, Willcox MD, Harty DW, Knox KW. Candida-associated denture stomatitis. Aetiology and management: A review Part 1. Factors influencing distribution of *Candida* species in the oral cavity. *Aust Dent J.* 1998;43: 45-50.
8. Muzyka BC. Oral fungal infections. *Dent Clin North Am.* 2005;49: 49-65.
9. Budtz-Jørgensen E. Etiology, pathogenesis, therapy, and prophylaxis of oral yeast infections. *Acta Odontol Scand.* 1990;48: 61-69.
10. Sherman RG, Prusinski L, Ravenel MC, Joralmon RA. Oral candidosis. *Quintessence Int.* 2002;33: 521-532.

11. Webb BC, Thomas CJ, Willcox MD, Harty DW, Knox KW. Candida-associated denture stomatitis. Aetiology and management: A review. Part 2. Oral diseases caused by Candida species. *Aust Dent J.* 1998;43: 160-166.
12. Zegarelli DJ. Fungal infections of the oral cavity. *Otolaryngol Clin North Am.* 1993;26: 1069-1089.
13. Calderone RA, Fonzi WA. Virulence factors of *Candida albicans*. *Trends Microbiol.* 2001;9: 327-335.
14. Cutler JE. Putative virulence factors of *Candida albicans*. *Annu Rev Microbiol.* 1991;45: 187-218.
15. Ghannoum MA, Abu-Elteen KH. Pathogenicity determinants of *Candida*. *Mycoses.* 1990;33: 265-282.
16. van Burik JA, Magee PT. Aspects of fungal pathogenesis in humans. *Annu Rev Microbiol.* 2001;55: 743-772.
17. Guggenheimer J, Moore PA, Rossie K, Myers D, Mongelluzzo MB, Block HM, Weyant R, Orchard T. Insulin-dependent diabetes mellitus and oral soft tissue pathologies: II. Prevalence and characteristics of candida and candidal lesions. *Oral Surg Oral Med Oral Pathol Oral Radiol Endod.* 2000;89: 570-576.
18. Dorocka-Bobkowska B, Budtz-Jørgensen E, Wloch S. Non-insulin-dependent diabetes mellitus as a risk factor for denture stomatitis. *J Oral Pathol Med.* 1996;25: 411-415.
19. Bánóczy J, Albrecht M, Rigó O, Ember G, Ritlop B. Salivary secretion rate, pH, lactobacilli and yeast counts in diabetic women. *Acta Diabetol Lat.* 1987;24: 223-228.
20. Bartholomew GA, Rodu B, Bell DS. Oral candidiasis in patients with diabetes mellitus: A thorough analysis. *Diabetes Care.* 1987;10: 607-612.
21. Bell GW, Large DM, Barclay SC. Oral health in diabetes mellitus. *Dent Update.* 1999;26: 322-330.
22. Belazi M, Velegraki A, Fleva A, Gidarakou I, Papanau L, Baka D, Daniilidou N, Karamitsos D. Candidal overgrowth in diabetic patients: potential predisposing factors. *Mycoses.* 2005;48: 192-196.
23. Shulman JD, Rivera-Hidalgo F, Beach MM. Risk factors associated with denture stomatitis in the United States. *J Oral Pathol Med.* 2005;34: 340-346.
24. Manfredi M, McCullough MJ, Al-Karaawi ZM, Hurel SJ, Porter SR. The isolation, identification and molecular analysis of *Candida* spp. isolated from the oral cavities of patients with diabetes mellitus. *Oral Microbiol Immunol.* 2002;17: 181-185.
25. Paillaud E, Merlier I, Dupeyron C, Scherman E, Poupon J, Bories PN. Oral candidiasis and nutritional deficiencies in elderly hospitalised patients. *Br J Nutr.* 2004;92: 861-867.
26. Sweeney MP, Bagg J, Fell GS, Yip B. The relationship between micronutrient depletion and oral health in geriatrics. *J Oral Pathol Med.* 1994;23: 168-171.
27. Davenport JC, Basker RM, Heath JR, Ralph JP, Glantz PO, Hammond P. Initial prosthetic treatment. *Br Dent J.* 2001;190: 235-244.
28. Farah CS, Lynch N, McCullough MJ. Oral fungal infections: An update for the general practitioner. *Aust Dent J.* 2010;55 (Suppl 1): 48-54.
29. Edgerton M. Myeloperoxidase deficiency associated with atypical oral candidiasis: A clinical report. *J Prosthet Dent.* 1999;82: 263-265.
30. Farah CS, Ashman RB, Challacombe SJ. Oral candidosis. *Clin Dermatol.* 2000;18: 553-562.
31. Wu AJ, Ship JA, Arbor A. A characterization of major salivary gland flow rates in the presence of medications and systemic diseases. *Oral Surg Oral Med Oral Pathol.* 1993;76: 301-306.
32. Ellepola AN, Samaranyake LP. Inhalational and topical steroids, and oral candidosis: a mini review. *Oral Dis.* 2001;7: 211-216.
33. Scully C. Drug effects on salivary glands: dry mouth. *Oral Dis.* 2003;9: 165-176.
34. Basson NJ. Competition for glucose between *Candida albicans* and oral bacteria grown in mixed culture in a chemostat. *J Med Microbiol.* 2000;49: 969-975.
35. Chandra J, Mukherjee PK, Leidich SD, Faddoul FF, Hoyer LL, Douglas LJ, Ghannoum MA. Antifungal resistance of candidal biofilms formed on denture acrylic in vitro. *J Dent Res.* 2001;80: 903-908.
36. Jin Y, Samaranyake LP, Samaranyake Y, Yip HK. Biofilm formation of *Candida albicans* is variably affected by saliva and dietary sugars. *Arch Oral Biol.* 2004;49: 789-798.
37. Budtz-Jørgensen E. Ecology of *Candida*-associated denture stomatitis. *Microb Ecol Health Dis.* 2000;12: 170-185.
38. Jeganathan S, Lin CC. Denture stomatitis - A review of aetiology, diagnosis and management. *Aust Dent J.* 1992;37: 107-114.
39. Samaranyake LP, Raeside JM, MacFarlane TW. Factors affecting the phospholipase activity of *Candida* species in vitro. *Sabouraudia.* 1984;22: 201-207.
40. Gumru B, Kadir T, Uygun-Can B, Ozbayrak S. Distribution and phospholipase activity of *Candida* species in different denture stomatitis types. *Mycopathologia.* 2006;162: 389-394.
41. Kadir T, Gumru B, Uygun-Can B. Phospholipase activity of *Candida albicans* isolates from patients with denture stomatitis: The influence of chlorhexidine gluconate on phospholipase production. *Arch Oral Biol.* 2007;52: 691-696.
42. Arendorf TM, Walker DM. Tobacco smoking and denture wearing as local aetiological factors in median rhomboid glossitis. *Int J Oral Surg.* 1984;13: 411-415.
43. Sakki T, Knuuttilla M. Controlled study of the association of smoking with lactobacilli, mutans streptococci and yeasts in saliva. *Eur J Oral Sci.* 1996;104: 619-622.
44. Soysa NS, Ellepola AN. The impact of cigarette/tobacco smoking on oral candidosis: An overview. *Oral Dis.* 2005;11: 268-273.
45. Arendorf TM, Walker DM. The prevalence and intraoral distribution of *Candida albicans* in man. *Arch Oral Biol.* 1980;25: 1-10.
46. Hsia CC, Sun TT, Wang YY, Anderson LM, Armstrong D, Good RA. Enhancement of formation of the esophageal carcinogen benzylnitrosoamine from its precursors by *Candida albicans*. *Proc Natl Acad Sci USA.* 1981;78: 1878-1881.
47. Lehner T. Oral candidosis. *Dent Pract Dent Rec.* 1967;17: 209-216.

48. Axéll T, Samaranayake LP, Reichart PA, Olsen I. A proposal for reclassification of oral candidosis. *Oral Surg Oral Med Oral Pathol Oral Radiol Endod.* 1997;84: 111-112.
49. Reichart PA, Samaranayake LP, Philipsen HP. Pathology and clinical correlates in oral candidiasis and its variants: A review. *Oral Dis.* 2000;6: 85-91.
50. Gümrü Tarçın B, Özbayrak S. Denture stomatitis: Management strategies in regard to aetiology (Part I). *TDBD.* 2010;117: 64-68. (article in Turkish)
51. Williams DW, Kuriyama T, Silva S, Malic S, Lewis MA. Candida biofilms and oral candidosis: treatment and prevention. *Periodontol* 2000. 2011;55: 250-265.
52. Krogh P, Holmstrup P, Thorn JJ, Vedtofte P, Pindborg JJ. Yeast species and biotypes associated with oral leukoplakia and lichen planus. *Oral Surg Oral Med Oral Pathol.* 1987;63: 48-54.
53. Lundström IM, Anneroth GB, Holmberg K. Candida in patients with oral lichen planus. *Int J Oral Surg.* 1984;13: 226-238.
54. Porter SR, Scully C. Chronic mucocutaneous candidosis and related syndromes. In: Samaranayake LP, MacFarlane TW, eds. *Oral Candidosis.* London: Wright; 1990. p.200-211.
55. Williams DW, Lewis MA. Isolation and identification of candida from the oral cavity. *Oral Dis.* 2000;6: 3-11.
56. McCullough MJ, Savage NW. Oral candidosis and the therapeutic use of antifungal agents in dentistry. *Aust Dent J.* 2005;50(Suppl 2): S36-39.
57. Webb BC, Thomas CJ, Willcox MD, Harty DW, Knox KW. Candida-associated denture stomatitis. Aetiology and management: A review. Part 3. Treatment of oral candidosis. *Aust Dent J.* 1998;43: 244-249.
58. Gümrü Tarçın B, Özbayrak S. Denture stomatitis: Management strategies in regard to aetiology (Part II). *TDBD.* 2010;118: 72-76. (article in Turkish)