CASE REPORT

A case of granulocytic sarcoma during complete remission of acute myeloid leukemia with multiple masses involving the larynx and nasopharynx

Akut miyeloid löseminin tam remisyon döneminde ortaya çıkan ve multipl kitleler ile birlikte larenks ve nazofarenksi eşzamanlı tutan granülositik sarkom olgusu

Tülay ÖZÇELİK, M.D.,¹ Rıdvan ALİ, M.D.,¹ Fahir ÖZKALEMKAŞ, M.D.,¹ Vildan ÖZKOCAMAN, M.D.,¹ Hakan COŞKUN, M.D.,² Levent ERİŞEN, M.D.,² Gülaydan FİLİZ, M.D.³

A thirty-seven-year-old male patient presented with dysphagia and hoarseness six months after complete remission of acute myeloid leukemia (AML-M₀), which had been treated with chemotherapy. Physical examination revealed left vocal cord paralysis and involvement of the 9th, 10th, and 12th cranial nerves. Sagittal and axial magnetic resonance scans of the nasopharynx and neck showed a mass in the left retropharyngeal and perivertebral regions, 6x4 cm in size; another mass in the left vallecula, and infiltration of the right preepiglottic tissue by another mass of 2 cm. There was no bone marrow involvement. A diagnosis of granulocytic sarcoma without leukemia relapse was made and the FLAG-Ida regimen was administered, after which partial regression of the masses was observed. However, the patient died due to a pulmonary infection on the 17th day of chemotherapy.

Key Words: Antineoplastic combined chemotherapy protocols; laryngeal neoplasms; leukemia, myeloid; lymph nodes; nasopharyngeal neoplasms; sarcoma, granulocytic; thymus neoplasms.

Akut miyeloid lösemi (AML-M₀) tanısıyla uygulanan kemoterapiden sonra komplet remisyona giren 37 yaşındaki erkek hastada, remisyon sonrası altıncı ayda disfaji ve ses kısıklığı şikayetleri görüldü. Fizik muayenesinde sol vokal kord paralizisi ve 9, 10 ve 12. kranyal sinir tutulumu saptandı. Nazofarenks ve boynun sagittal ve aksiyal manyetik rezonans kesitlerinde, sol retrofarenjeal ve perivertebral bölgede yerleşim gösteren 6x4 cm boyutlarında bir kitle, sol vallekulada başka kitle ve sağ preepiglottik dokuda infiltrasyona yol açan 2 cm büyüklüğünde başka bir kitle belirlendi. Kemik iliği tutulumu saptanmadı. Lösemi nüksü olmaksızın granülositik sarkom tanısıyla FLAG-Ida rejimi uygulanmasından sonra kitlelerde kısmi gerileme görülmesine rağmen, kemoterapinin 17. gününde hasta pulmoner enfeksiyon nedeniyle yaşamını yitirdi.

Anahtar Sözcükler: Antineoplastik birleşik kemoterapi protokolü; larenks neoplazileri; lösemi, miyeloid; lenf nodu; nazofarenks neoplazileri; sarkom, granülositik; timus neoplazileri.

Granulocytic sarcoma (GS) is a rare localized proliferation of immature granulocytic cells infiltrating one or more extramedullary sites. Its incidence is 2.9% to 9% in patients with myeloid leukemia or myeloproliferative disorders.^[1-3] It tends to occur in young patients, with 60% below 15 years of age.^[3]

- Uludağ Üniversitesi Tıp Fakültesi, 'İç Hastalıkları Anabilim Dalı Hematoloji Bölümü, 'Kulak Burun Boğaz Hastalıkları Anabilim Dalı, 'Patoloji Anabilim Dalı, Bursa.
- Dergiye geliş tarihi: 10 Haziran 2003. Yayın için kabul tarihi: 29 Eylül 2003.
- İletişim adresi: D r. Ridvan Ali. Uludağ Üniversitesi Tıp Fakültesi, İç Hastalıkları Anabilim Dalı Hernatoloji Bölümü, 16059 Görükle, Bursa. Tel: 0224 - 442 84 00 / 1087 Faks: 0224 - 442 80 60 e-posta: ridvanali@uludag.edu.tr

 ¹Division of Hematology, Department of Internal Medicine, Departments of ²Otolaryngology, and ³Pathology, Medicine Faculty of Uludağ University, Bursa, Turkey.

[•] Received: June 10, 2003. Accepted for publication: September 29, 2003.

Correspondence: Dr. Ridvan Ali. Uludağ Üniversitesi Tıp Fakültesi, İç Hastalıkları Anabilim Dalı Hematoloji Bölümü, 16059 Görükle, Bursa, Turkey. Tel: +90 224 - 442 84 00 / 1087 Fax: +90 224 - 442 80 60 e-mail: ridvanali@uludag.edu.tr

Granulocytic sarcomas may occur in three patient groups, including those (*i*) with acute myeloid leukemia (AML), (*ii*) with myelodysplastic disorders undergoing leukemic transformation or chronic myelogenous leukemia with impending blast crisis, and (*iii*) in nonleukemic patients in the absence of AML, a myeloproliferative disorder, or a myelodysplastic syndrome.^[4-7] Usually GS and AML are diagnosed simultaneously. The most common presentation of GS is a mass lesion involving soft tissues, the periosteum, bones, lymph nodes, and the skin.^[5]

We report a case of minimally differentiated acute myeloid leukemia (AML-M₀) during first complete remission in which multiple GSs were found involving the larynx, nasopharynx, and mediastinal regions without evidence of AML.

CASE REPORT

A thirty-seven-year-old man presented with complaints of weakness and dizziness. On physical examination, there was no lymphadenopathy or organomegaly. Neurological examination was normal. A complete blood count on admission showed the following: hemoglobin 9.9 g/dl, white blood cells 1.2x10[°]/L, platelets 15x10[°]/L, and blasts on blood smear. Bone marrow aspirate was hypercellular with 99% of cell blasts. Flow cytometric analysis and cytochemical stains yielded a diagnosis of AML, type M₀. Cytogenetic analysis confirmed a normal XY male genotype. Treatment was instituted with intravenous idarubicin (12 mg/m², 3 days) and cytosine arabinoside (100 mg/m², 7 days). On Day 24, he was in complete remission and the first consolidation treatment was initiated with a combination of idarubicin (10 mg/m², 3 days) and cytosine arabinoside (1000 mg/m², 6 days). He was evaluated for allogeneic stem cell transplantation, but no HLA-matched donor was available.

Six months after the diagnosis, he presented with dysphagia and hoarseness. Physical examination showed left vocal cord paralysis, involvement of the 9th, 10th, and 12th cranial nerves, a left supraclavicular mass with a diameter of 2 cm, and right cervical anterior masses 0.5 cm in size. Endoscopic examination revealed a mass extending from the left wall of the nasopharynx to the left wall of the hypopharynx and the left vallecula, and left vocal cord paralysis. The uvula and the left palatine tonsils were displaced to the right by the mass effect. The tongue was deviated. No lymphadenomegaly or organomegaly was noted. A complete blood count showed white blood cells 8x10⁹/L, hemoglobin 13 g/dl, platelets $264 \times 10^{\circ}$ /L with the following differential: neutrophils 67%, monocytes 9%, and lymphocytes 24%. The erythrocyte sedimentation rate was 70 mm/h; lactate dehydrogenase was 730 EU/L, and serum β_2 -microglobulin was 279 ng/ml. Bone marrow aspiration showed no evidence for leukemic infiltration. Although cranial magnetic resonance imaging (MRI) was normal, sagittal and axial MRI scans of the nasopharynx and the neck revealed a mass, 6x4 cm in size, in the left retropharyngeal and perivertebral regions, extending to the hypoglossal duct at the level of the first cervical vertebra and the foramen magnum (Fig. 1a, b). Both the premedullary and lateral cisternae were obliterated by the mass. The left vertebral artery was enwrapped. The medulla oblongata was dis-

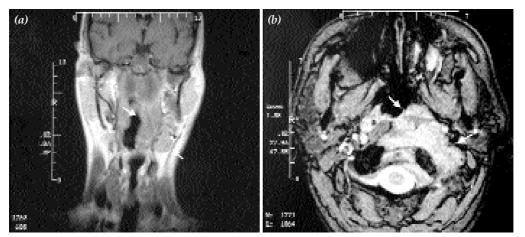

Fig. **1** - (*a*, *b*) *Magnetic resonance imaging scans of the mass in the left nasopharyngeal area.*

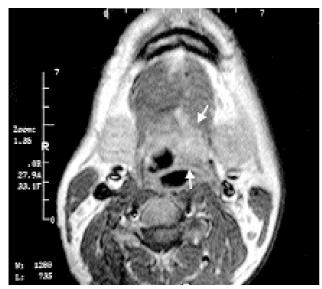

Fig. 2 - Magnetic resonance imaging scan of the mass in the right preepiglottic area.

placed to the right. The thickness of the left nasopharyngeal wall was increased and the constituents of this area were displaced anteriorly. Another mass was found in the left vallecula. The right preepiglottic tissue was infiltrated by another mass of 2 cm size (Fig. 2). Multiple lymph nodes with a diameter of 2 cm were present at levels II, III, and IV. Finally, axial MRI sections demonstrated another mass, 3x2 cm in size, on the left side of the first costochondral junction located paravertebrally.

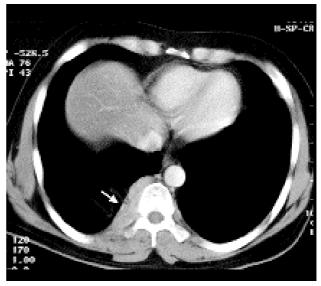

Fig. 3 - Computed tomography scan showing a right paraverte - bral mass at the diaphragm level.

Computed tomography of the thorax revealed multiple masses on both sides of the paravertebral regions, one of which was located on the right side of the diaphragm, measuring 4 cm in length and 2 cm in diameter (Fig. 3). There was another mass of thymic localization in the anterior mediastinum, that measured 1.5x2.5 cm. The patient underwent biopsy from the left supraclavicular mass. Microscopic examination disclosed diffuse infiltration of blast cells with round to oval nuclei and p rominent nucleoli (Fig. 4) The cells were diffusely

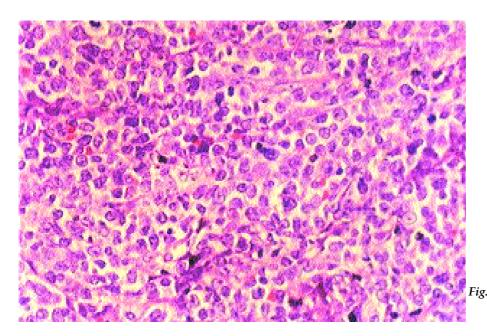

Fig. 4 - Histologic appearance of granulo cytic sarcoma showing immature granulocytic cells (H-E x 200).

and strongly stained for CD34, but were negative for CD3, CD30, CD45, and CD79.

After clinical, radiologic, and histologic examinations, a diagnosis of "granulocytic sarcoma without leukemia relapse" was made and the FLAG-Ida regimen was administered (fludarabine 30 mg/m^2 , 5 days; idarubicin 12 mg/m², 3 days; cytosine arabinoside 2 g/m^2 , 5 days; granulocyte colony-stimulating factor 5 μ g/kg/day). Due to the presence of dysphagia and aspiration associated with cranial nerve palsies, the patient received parenteral nutrition during and after chemotherapy. On Day 26 of his chemotherapy he was re-evaluated. Complete regression of the masses was noted in the cervical regions, but hoarseness and dysphagia still persisted. On endoscopic examination, the submucosal mass in the left hypopharyngeal lateral wall disappeared, the mass in the left wall of the nasopharynx largely regressed, but left vocal cord paralysis still persisted. There was no improvement in the involvement of the 9th, 10th, and 12th cranial nerves. Radiologically, all the enlarged lymph nodes regressed, and all the paravertebral masses of the mediastinum including that of thymic localization disappeared. However, cervical MRI scans showed that the nasopharyngeal mass did not completely regress, whereas the preepiglottic mass showed complete regression. To aid his eating and to prevent aspiration, a left vocal cord medialization was performed by injecting abdominal fat tissue to the left vocal cord area. This operation resulted in partial improvement in his hoarseness and he was able to drink without aspiration. Persisting lesions required another course of FLAG-Ida chemotherapy, on 17th day of which he died due to a pulmonary infection.

DISCUSSION

Granulocytic sarcomas usually occur during a leukemic episode in 80% of the cases, and they precede the onset of leukemia in only 20%.^[8] Although they may develop in almost every location,^[9-13] involvement of the larynx and nasopharynx is rare.^[14-17] Some factors have been described that predispose leukemia patients to the development of an extramedullary myeloid tumor, including certain chromosome abnormalities [t (8;21), inv (16)], morphologic subtype (FAB type M₂, M₄, M₅) and expression of surface markers such as CD56, CD2, CD4,

and CD7.^[10] Other chromosomal abnormalities have also been reported.^[18,19] The diagnosis of GS can be made histologically with the use of immunochemical staining. However, in the absence of systemic leukemia, the diagnosis may be challenging, because primitive granulocytes may lack visible granules under light microscopy and can easily be confused with lymphoma, anaplastic carcinoma, Ewing's sarcoma, eosinophilic granuloma, soft tissue sarcoma, and a poorly differentiated epithelial tumor.^[24,5,10,11,20]

Treatment strategies for GS may vary. The best results have been achieved with antileukemic therapy containing high-dose Ara-C (cytosine arabinoside).^[10] However, there is still no agreement about the kind or intensity of induction and postinduction chemotherapy. Surgery may be a choice of treatment for acute spinal cord compression.^[21] Apart from this, the role of surgery in GS is no more than a tool to obtain a tissue diagnosis.^[3,22] Since these tumors are radiosensitive, local radiotherapy may also be used alone or with chemotherapy.^[3,8,234]

In our case, GS developed six months after the diagnosis of leukemia, during which the patient showed hematological remission. He did not have special karyotypes or subtypes predisposing to GS, but he had very high CD7 levels. Granulocytic sarcoma involved multiple sites in our patient, including supraclavicular and cervical regions, the nasopharynx, preepiglottic area, vallecula, superior and inferior mediastinum, and the thymus. Histologic verification was obtained from only one lesion in the supraclavicular region. Attempts to obtain histologic verification from the nasopharynx failed because of insufficient material. Since the patient was suffering from dysphagia, aspiration, and hoarseness, we immediately started chemotherapy. Complete regression of the masses at thymic and mediastinal paravertebral locations, and partial regression of the nasopharyngeal mass after therapy served to corroborate the diagnosis of these masses as GS. Initially, we obtained a good response from the chemotherapy regimen containing high-dose Ara-C. Since it was suboptimal a second course was initiated. However, unanticipated death of the patient from a pulmonary infection p revented us from monitoring the eventual efficacy of chemotherapy.

Although radiotherapy was another treatment option for the nasopharyngeal mass in our patient, chemotherapy was thought to be more convenient to deal with multiple masses at different sites.

The pathogenesis of GS and even multiple GSs has yet to be elucidated. For spinal GS, embryonic hematopoietic nests in the spinal dura mater are thought to be the origin of tumor cells.^[4] Another explanation is that GS cells arise in the bone marrow, travel via the haversian canals to reach the subperiosteal region of the bone, whence they spread to other parts of the body.^[22] For cutaneous GS, trauma-induced extravasation of myelodysplastic cells is thought to be responsible for the local replication of tumor cells within the skin.^[25] Chromosomal translocations have been demonstrated including t(8;21) and t(9;11) in some cases with multiple GSs.^[24,26]

In conclusion, GS involving the larynx and nasopharynx is a rare condition, and to our knowledge, involvement of the larynx and nasopharynx in association with other sites has not been reported, making our case interesting for the evaluation of multiple GSs. In case of GSs occurring after the onset of leukemia, aggressive antileukemic chemotherapy should be considered to improve prognosis because bone marrow relapse almost always follows GS. Further studies are required to elucidate the pathogenesis of multiple GSs.

REFERENCES

- Grande M. Central nervous system granulocytic sarcoma in a patient with essential thrombocythemia. Am J Hematol 1996;51:64-7.
- Kim FS, Rutka JT, Bernstein M, Resch L, Warner E, Pantalony D. Intradural granulocytic sarcoma presenting as a lumbar radiculopathy. J Neurosurg 1990; 72:663-7.
- 3. Kaufman BA, Jones L, Zutter MM, Park TS. Megakaryoblastic leukemia presenting as a temporal bone granulocytic sarcoma. J Neurosurg 1993;79: 128-31.
- 4. Deme S, Deodhare SS, Tucker WS, Bilbao JM. Granulocytic sarcoma of the spine in nonleukemic patients: report of three cases. Neurosurgery 1997;40: 1283-7.
- Magliocco AM, Demetrick DJ, Jones AR, Kossakowska AE. Granulocytic sarcoma of the ovary. An unusual case presentation. Arch Pathol Lab Med 1991;115:830-4.
- Meis JM, Butler JJ, Osborne BM, Manning JT. Granulocytic sarcoma in nonleukemic patients. Cancer 1986;58:2697-709.
- 7. Hancock JC, Prchal JT, Bennett JM, Listinsky CM.

Trilineage extramedullary myeloid cell tumor in myelodysplastic syndrome. Arch Pathol Lab Med 1997; 121:520-3.

- Cartwright PC, Faye-Petersen O, Bybee B, Snow BW. Leukemic relapse presenting with ureteral obstruction caused by granulocytic sarcoma. J Urol 1991; 146:1354-5.
- Karnak I, Ciftci AO, Senocak ME, Gogus S. Granulocytic sarcoma of the scapula: an unusual presentation of acute myeloblastic leukemia. J Pediatr Surg 1997;32:121-2.
- Binder C, Tiemann M, Haase D, Humpe A, Kneba M. Isolated meningeal chloroma (granulocytic sarcoma)-a case report and review of the literature. Ann Hematol 2000;79:459-62.
- 11. Novick SL, Nicol TL, Fishman EK. Granulocytic sarcoma (chloroma) of the sacrum: initial manifestation of leukemia. Skeletal Radiol 1998;27:112-4.
- 12. McCluggage WG, Boyd HK, Jones FG, Mayne EE, Bharucha H. Mediastinal granulocytic sarcoma: a report of two cases. Arch Pathol Lab Med 1998;122: 545-7.
- Bagg MD, Wettlaufer JN, Willadsen DS, Ho V, Lane D, Thrasher JB. Granulocytic sarcoma presenting as a diffuse renal mass before hematological manifestations of acute myelogenous leukemia. J Urol 1994;152:2092-3.
- Vassallo J, Altemani AM, Cardinalli IA, Crespo AN, Lima CS, Eid KA, et al. Granulocytic sarcoma of the larynx preceding chronic myeloid leukemia. Pathol Res Pract 1993;189:1084-6.
- Horny HP, Kaiserling E. Involvement of the larynx by hemopoietic neoplasms. An investigation of autopsy cases and review of the literature. Pathol Res Pract 1995; 191:130-8.
- Remacle M, Marza L, Marbaix E. Granulocytic sarcoma of the larynx. Report of a case and literature review. Acta Otorhinolaryngol Belg 1995;49:11-7. [Abstract]
- 17. Au WY, Kwong YL, Ho WK, Shek TW. Primary granulocytic sarcoma of the nasopharynx. Am J Hematol 2001; 67:273-4.
- Bown NP, Rowe D, Reid MM. Granulocytic sarcoma with translocation (9;11) (p22;q23): two cases. Cancer Genet Cytogenet 1997;96:115-7.
- Au WY, Ma SK, Chan AC, Liang R, Lam CC, Kwong YL. Near tetraploidy in three cases of acute myeloid leukemia associated with mediastinal granulocytic sarcoma. Cancer Genet Cytogenet 1998;102:50-3.
- 20. Hishima T, Fukayama M, Hayashi Y, Shiozawa Y, Funata N, Sakamaki H, et al. Granulocytic sarcoma of the thymus in a nonleukaemic patient. Virchows Arch 1999;435:447-51.
- 21. Mostafavi H, Lennarson PJ, Traynelis VC. Granulocytic sarcoma of the spine. Neurosurgery 2000;46:78-4.
- 22. Bassichis B, McClay J, Wiatrak B. Chloroma of the masseteric muscle. Int J Pediatr Otorhinolaryngol 2000; 53:57-61.
- 23. Uyesugi WY, Watabe J, Petermann G. Orbital and facial granulocytic sarcoma (chloroma): a case report. Pediatr Radiol 2000;30:276-8.
- 24. Byrd JC, Weiss RB. Recurrent granulocytic sarcoma. Cancer 1994;73:2107-12.

Granulocytic sarcoma during complete remission of acute myeloid leukemia with multiple masses involving the larynx and nasopharynx

- 25. Harris DW, Ostlere LS, Rustin MH. Cutaneous granulocytic sarcoma (chloroma) presenting as the first sign of relapse following autologous bone marrow transplantation for acute myeloid leukaemia. Br J Dermatol 1992;127:182-4.
- 26. Johansson B, Fioretos T, Kullendorff CM, Wiebe T, Bekassy AN, Garwicz S, et al. Granulocytic sarcomas in body cavities in childhood acute myeloid leukemias with 11q23/MLL rearrangements. Genes Chromosomes Cancer 2000;27:136-42.