

CASE REPORT

A RARE PRIMARY PULMONARY TUMOR IN CHILDREN:RHABDOMYOSARCOMA

Emine Türkkan¹, Su Gülsün Berrak², Cengiz Canpolat², Müferet Ergüven³, Ufuk Abacioglu⁴, Atiye Fedakar³

¹Ministry of Health, Okmeydanı Education and Research Hospital, Pediatric Hematology, Istanbul, Türkiye ²Marmara Medical Faculty, Pediatric Hematology-Oncology, Istanbul, Türkiye ³Ministry of Health, Goztepe Education and Research Hospital, Pediatrics, Istanbul, Türkiye ⁴Marmara Medical Faculty, Radiation Oncology, Istanbul, Türkiye

ABSTRACT

After 4 cycles of chemotherapy to treat a locally advanced tumor CT (computerized tomography) showed minimal regression of the tumor. As the locally advanced tumor was still adjacent to vital structures at the 12th week of chemotherapy, radiation therapy was given to achieve local control. The treatment was stopped after 3 additional VAC (vincristine, actinomycin D, and cyclophosphamide) courses following radiotherapy because of continued tumor progression. The patient died nine months after the diagnosis. We discussed prognostic features of primary pulmonary rhabdomyosarcoma (RMS) and recommend that it should be considered in the differential diagnosis of children with persistent pulmonary symptoms or chest X-ray abnormalities.

Keywords: Malignancy, Chest, Rhabdomyosarcoma, Childhood

ÇOCUKLUK ÇAĞINDA NADİR BİR PULMONER TÜMÖR: RABDOMYOSARKOMA

ÖZET

Lokal olarak yaygın olan tümör, 4 kür kemoterapi sonrası çekilen bilgisayarlı tomografide minimal regresyon gösterdi. Kemoterapinin 12. haftasında halen hayati yapılara yaypışıklık gösteren tümörün lokal kontrolünü sağlamak amacı ile radyoterapi uygulandı. Radyoterapiyi takiben 3 VAC (vinkristin, aktinomisin D, siklofosfamid) kürü daha verildikten sonra tümörün progresyon göstermeye devam etmesi nedeni ile tedavi sonlandırıldı. Tanıdan 9 ay sonra hasta kaybedildi. Primer pulmoner rabdomyosarkomun prognostik özellikleri tartışıldı; persistan pulmoner semoptomları ve göğüs röntgeninde anormallikleri olan çocukların ayırıcı tanısında akla gelmesi gerektiği vurgulandı.

Anahtar Kelimeler: Malignite, Göğüs, Rabdomyosarkoma, Çocukluk

INTRODUCTION

Rhabdomyosarcoma (RMS), a primary mesenchymal malignant tumor with rhabdomyoblastic differentiation, is the most common soft tissue malignancy in childhood.

RMS can arise at any site, even where striated muscle is not normally present. The most common primary sites for RMS are the head and neck, the genitourinary tract, and the extremities^{1,2}. Primary pulmonary

İletişim Bilgileri:

Emine Türkkan, M.D.

Ministry of Health, Okmeydanı Education and Research Hospital,
Pediatric Hematology, Istanbul, Türkiye
e-mail: emineturkkan@yahoo.com

Marmara Medical Journal 2010;23(1);56-59



rhabdomyosarcomas are extremely rare with only thirty-one pediatric cases reported in the English-language literature³⁻⁶. We report a child with primary pulmonary RMS. This case is presented for its rare occurrence in that particular location.

CASE REPORT

A twelve-year-old female patient was admitted to the Pediatrics Ward of a local hospital with a one month history of fever, chest pain and cough. Her chest X-ray revealed complete opacity of the left hemithorax. On the 23rd day after her admission, she was referred to our hospital for evaluation of the mass and the unilateral pleural effusion in the left hemithorax that had been non-responsive to prolonged intravenous antibiotic therapy. Physical examination was within normal limits except the presence of pallor, dyspnea, and abnormal lung auscultation signs. Breath sounds were decreased in the lower zone and crepitant rales were detected in the upper zone of the left hemithorax. On chest computed tomography (CT) scan, the entire left hemithorax was found to be filled with a heterogeneous mass and unilateral left pleural effusion that was compressing and causing a total collapse of the left lung (Figure 1). All other laboratory investigations were within normal limits. No chest wall involvement was noted on magnetic resonance imaging (MRI) of the chest (Figure 2). Cytological evaluation of the pleural effusion did not reveal any malignant cells. As systemic scans and a bone marrow aspiration/biopsy failed to reveal any other primary tumor, the mass was considered as a primary intra-thoracic tumor. CT-guided trans-thoracic tru-cut biopsy specimens revealed small round cells and cross-striation. Immunohistochemically these cells stained with antibodies to the myogenic markers desmin, and myogenin. The patient was diagnosed as clinical group IIIa, stage III embryonal RMS. A VAC regimen (vincristine 1.5 mg/m, actinomycin D 1.35 mg/m, and cvclophosphamide 2.2 gr/ m) was begun according to the **IRS** (Intergroup Rhabdomyosarcoma Study)V protocol. The

CT of the chest after 4 cycles of VAC chemotherapy revealed minimal regression of the tumor (Figure 3). As the locally advanced tumor was still adjacent to vital structures at the 12week of chemotherapy, radiation therapy was given for 6 weeks (180 cGy per day for 28 treatment days) to achieve local control. This therapy was stopped after 3 additional VAC courses following radiotherapy because of tumor progression. passed The patient died nine months after the diagnosis.

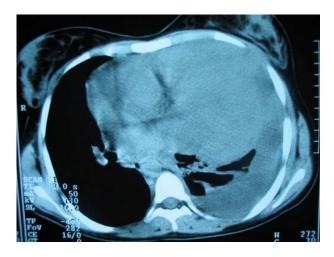

Figure 1: Axial CT scan shows a large mass on the left hemithorax

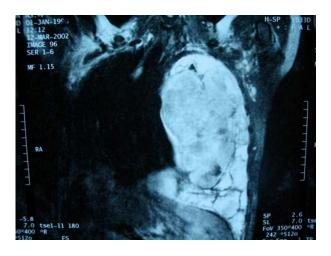

Figure 2: Coronal T2-weighted MRI images of the tumor on the left hemithorax

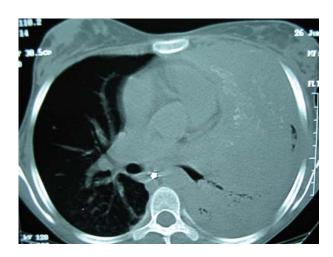

Figure 3: Follow-up chest CT revealed minimal regression of tumor mass on the left hemithorax

DISCUSSION

Primary intrathoracic tumors arising from the lung in the pediatric age group are extremely rare and represent a wide spectrum of pathological conditions (pneumoblastoma. fibrosarcoma, mucoepidermoid RMS. carcinoma, pulmonary endodermal tumour and benign tumours)^{5,7}. RMS, one of these rare pathological conditions, originates from primitive mesenchyme that has retained the striated skeletal capacity for differentiation. RMS can arise at any site, even where striated muscle is not normally present, presumably from pluripotent cells that are capable of differentiating into neurogenic and myogenic elements. The head and neck are the most frequent sites of origin for RMS^{1,2}. RMS occasionally arises in the trunk, chest wall, abdomen (including the retroperitoneum and biliary tract), and the perineal/anal region^{8,9}. Intrathoracic region is a less common localization for RMS¹⁰⁻¹⁴. Primary pulmonary rhabdomyosarcomas are extremely rare and occur in a minority of patients with thoracic rhabdomyosarcomas. Prior to this case, a literature rewiev disclosed only thirty reported cases of primary pulmonary rhabdomyosarcomas^{3,4}. Primary pulmonary RMS can be divided into two groups: tumors in the normal lung, and tumors in congenital cystic malformation of the lung^{4,6,10}. Tumor behavior is different in each group. Some investigators have reported

that the presence of cystic malformations can be considered as a favorable prognostic feature in pediatric patients with pulmonary RMS⁴. This seems to be due to early detection and complete surgical removal of the tumor associated with cystic lesions. In our case there was no pre-existing lung malformation. According to the data of the 31 reported cases with follow-up (3 months to 12 years), there were 16 patients who had associated cystic lesions. The number of disease free patients were 11/16 (68%) with associated cystic lesions and 7/15 (46%) in the group without any detectable lung cysts⁴⁻⁶. The site of the primary tumor is an important determinant of the prognosis. Thoracic RMS usually presents late and has become quite large by the time of diagnosis. The tumor burden at diagnosis is also a statistically significant prognostic factor. Patients with smaller tumors (<5 cm) have improved survival compared with children with larger tumors, whereas children with metastatic disease at diagnosis have the poorest prognosis^{3,15,16}. In addition, patients with otherwise localized disease but with proven regional lymph node involvement have a poorer prognosis than patients without regional nodal involvement^{17,18}. In our case, the big tumor burden was the leading cause of the short survival. The extent of disease following the primary surgical procedure (i.e., the clinical group) is another determinant of outcome¹. In the IRS III, patients with gross residual disease after initial surgery (Clinical Group III) had a 5-year survival rate of approximately 70% compared with a greater than 90% 5-year survival rate for patients with no residual tumor after surgery (Clinical Group 1)^{1,19}. In our case, gross total or incomplete resection of the tumor was not feasible. The eventual poor prognosis was inferred the big tumor burden. by unresectability of the tumor mass and the probable absence of a preexisting pulmonary cystic malformation.

Primary pulmonary RMS, although very rare in the pediatric age group, should be considered in young patients with a pulmonary mass. Since it usually presents as a large mass at the time of diagnosis that is



adherent to adjacent vital structures, wide and complete resection of the primary tumor is less applicable. For this reason, we recommend that RMS should be considered in the differential diagnosis of children with persistent pulmonary symptoms or abnormalities on chest X-ray.

REFERENCES

- Crist W, Gehan EA, Ragab AH, et al. The Third Intergroup Rhabdomyosarcoma Study. J Clin Oncol 1995;13:610-630.
- Maurer HM, Gehan EA, Beltangady M, et al. The Intergroup Rhabdomyosarcoma Study-II. Cancer 1993;71:1904-1922.
- 3. Schiavetti A, Dominici C, Matrunola M, et al. Primary pulmonary rhabdomyosarcoma in childhood: clinico-biologic features in two cases with review of the literature. Med Pediatr Oncol 1996;26:201-207.
- 4. Iqbal Y, Abdullah MF, Al Ja-Daan S, et al. Embryonal rhabdomyosarcoma of the lung in a child: Case report and literature rewiev. Ann Saudi Med 2002;22:91-92.
- Kotiloglu E, Kaya H, Kiyan G, et al. A rare primary pulmonary tumor of childhood. Turk J Pediatr 2002;44:156-159.
- 6. Ozcan C, Celik A, Ural Z, et al. Primary pulmonary rhabdomyosarcoma arising within cystic adenomatoid malformation: a case report and review of the literature. J Pediatr Surg 2001;36:1062-1065.
- Hancock BJ, Di Lorenzo M, Youssef S, et al. Childhood primary pulmonary neoplasms. J Pediatr Surg 1993;28:1133-1136.
- 8. Spunt SL, Lobe TE, Pappo AS, et al. Aggressive surgery is unwarranted for biliary tract rhabdomyosarcoma. J Pediatr Surg 2000;35:309-316.
- Parham DM. Pathologic classification of rhabdomyosarcomas and correlations with molecular studies. Mod Pathol 2001;14:506-514.

- Ramachandran PV . Intrathoracic rhabdomayosarcoma. A case report. Ultrasound international 2003; 9:16-19.
- McDermott VG, Mackenzie S, Hendry GM. Case report: primary intrathoracic rhabdomyosarcoma: a rare childhood malignancy. Br J Radiol 1993;66:937-941
- 12. Eustace S, Fitzgerald E. Primary rhabdomyosarcoma of the diaphragm: an unusual cause of adolescent pseudo-achalasia. Pediatr Radiol 1993;23:622-623.
- Gupta AK, Mitra DK, Berry M. Primary embryonal rhabdomyosarcoma of the diaphragm in a child: case report. Pediatr Radiol 1999;29:823-825.
- Almberger M, Iannicelli E, Matrunola M, et al. Integrated diagnostic imaging of primary thoracic rhabdomyosarcoma. Eur Radiol 2001;11:506-508.
- Koscielniak E, Jurgens H, Winkler K, et al. Treatment of soft tissue sarcoma in childhood and adolescence. A report of the German Cooperative Soft Tissue Sarcoma Study. Cancer 1992;70:2557-2567.
- Lawrence W Jr, Anderson JR, Gehan EA, Maurer H. Pretreatment TNM staging of childhood rhabdomyosarcoma: a report of the Intergroup Rhabdomyosarcoma Study Group. Children's Cancer Study Group. Pediatric Oncology Group. Cancer. 1997;80:1165-1170.
- 17. Lawrence W Jr, Hays DM, Heyn R, et al. Lymphatic metastases with childhood rhabdomyosarcoma. A report from the Intergroup Rhabdomyosarcoma Study. Cancer 1987;60:910-915.
- Mandell L, Ghavimi F, LaQuaglia M, Exelby P. Prognostic significance of regional lymph node involvement in childhood extremity rhabdomyosarcoma. Med Pediatr Oncol 1990;18:466-471
- 19. Smith LM, Anderson JR, Qualman SJ, et al. Which patients with microscopic disease and rhabdomyosarcoma experience relapse after therapy? A report from the soft tissue sarcoma committee of the children's oncology group. J Clin Oncol 2001;19:4058-4064.