

Abdominal Giant Mass in An Adolescent Girl: Uterine Leiomyoma

Adölesan Bir Kızda Abdominal Dev Kitle: Uterus Leiomyomu

Vildan Selin CAYHAN¹, Can Ihsan OZTORUN², Ayse Selcen OGUZ ERDOGAN³, Dogus GUNEY², Mujdem Nur AZILI², Emrah SENEL²

- ¹ Department of Pediatric Surgery, Ankara City Hospital, Ankara, Turkey
- ² Department of Pediatric Surgery, Ankara Yildırim Beyazit University, School of Medicine, Ankara, Turkey
- ³ Department of Pathology, Ankara City Hospital, Ankara, Turkey



ABSTRACT

Uterine leiomyoma is very common in women, but it is extremely rare in adolescence. Herein, we present the case report of uterine leiomyoma in a 14-year-old girl. She was admitted to the hospital with complaints of abdominal distension and a palpable mass. Transabdominal ultrasound and magnetic resonance imaging revealed a mass with a diameter of 16 cm. Laparotomy and myomectomy were performed. The postoperative period was uneventful. The pathology report was uterine leiomyoma. In the follow-up, there was no pathological sign. Uterine leiomyomas should be considered in the differential diagnosis of abdominal pain and pelvic mass in adolescent girls.

Key Words: Adolescent, Myomectomy, Uterine leiomyoma

ÖZ

Uterus leiomyomu kadınlarda çok sık görülür, ancak ergenlik döneminde oldukça nadir görülür. Bu olgu sunumunda, 14 yaşında bir kız çocuğundaki uterus leiomyom olgusunu sunuyoruz. Karında şişkinlik ve ele gelen kitle şikayeti ile hastaneye başvurdu. Transabdominal ultrason ve manyetik rezonans görüntülemede 16 cm çapında kitle saptandı. Laparatomi ve myomektomi yapıldı. Postoperatif dönem sorun olmadı. Patoloji raporu uterus leiomyomuydu. Takipte patolojik bulguya rastlanmadı. Adolesan kızlarda karın ağrısı ve pelvik kitle ayırıcı tanısında uterus leiomyomu düşünülmelidir

Anahtar Kelimeler: Adolesan, Myomektomi, Uterus leiomyomu

INTRODUCTION

Uterine leiomyomas are benign gynecological tumors originating from smooth muscle cells of the uterine wall. Although they are very common among women of reproductive age, are found in an estimated 20% to 30% of women under 50 years of age, are infrequently seen in children and adolescents, with few reported cases in the literatüre (1-3). In this case report, we presented a uterine leiomyoma in an adolescent girl with an abdominal giant mass.

CASE REPORT

A 14-year-old girl was admitted to the hospital with complaints of abdominal distension for the last six months. In her history, complaints increased over time, swelling became apparent during the menstruation period and she had no menorrhagia or pain. On physical examination, a mass, approximately 17 cm, starting from the umbilicus into the pubis was palpated. On the abdominal ultrasonography, a mass of 12x10x16 cm size which could not be separated from the uterus was seen



0000-0002-9769-1754 : CAYHAN VS 0000-0002-5408-2772 : OZTORUN CA 0000-0001-8350-8704 : OGUZ ERDOGAN AS 0000-0001-7168-2123 : GUNEY D 0000-0002-5137-7209 : AZILI MN 0000-0002-0383-4559 : SENEL E

Conflict of Interest /Çıkar Çatışması: On behalf of all authors, the corresponding author states that there is no conflict of interest

Financial Disclosure / Finansal Destek: The authors declared that this case has received no financial support.

Confirmation / Onay: The written consent was received from the patient who was presented in this study.

How to cite / Attf Yazım Şekli: Cayhan VS, Oztorun Cl, Oguz Erdogan AS, Guney D, Azılı MN, Senel E. Abdominal Giant Mass in An Adolescent Girl: Uterine Leiomyoma. Turkish J Pediatr Dis 2023;17:171-173.

Correspondence Address / Yazışma Adresi :

Department of Pediatric Surgery, Ankara City Hospital, Ankara, Turkey E-posta: vselinsahin@gmail.com

Received / Geliş tarihi : 16.05.2022 Accepted / Kabul Tarihi : 16.08.2022 Online published : 14.09.2022

Elektronik yayın tarihi

DOI: 10.12956/tchd.1117144

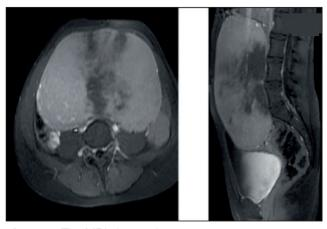

Figure 1: The MRI view of the mass.

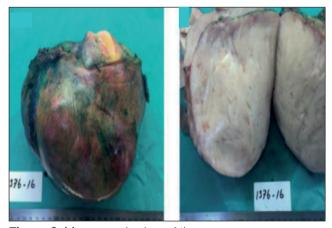

Figure 2: Macroscopic view of the mass

in the midline. In magnetic resonance imaging (MRI), a mass that extends from the level of the umbilicus to the pelvis, with heterogeneous enhancement in T1 and T2 weighted sequences and 17x18 cm in size, was detected (Figure 1). The ovaries could not be detected in the MRI. The patient's complete blood count, blood biochemistry, serum BhCG, and AFP levels were in the normal range. Only, the serum CA125 level was high (CA125=450(0-35)). Laparotomy was performed by midline incision under general anesthesia. In the exploration, a mass was observed in the pelvis with 15x20x20 cm size. The mass was invasive to the tube and uterus and pushed the right and left ovaries. Myomectomy was performed, mass excised by dissections, and preserved the ovaries, tubes, uterus, and bladder. The patient was followed up post-operatively. Oral feeding was started on the first day. She was discharged on the postoperative third day.

In the macroscopic examination, the mass was observed as 1808 g weighted, 20.5x15.5x11 cm in size, and with a smooth surface (Figure 2). In the pathological examination, the specimen was diagnosed as leiomyoma of the uterine which origins with tumor cells with strong staining of actin, desmin, and nuclear estrogen receptors. In the follow-up, ultrasonography was performed and there were no pathological signs in the ovaries and uterus.

DISCUSSION

Leiomyomas are seen as rare in adolescents. Patients are usually admitted with the complaint of abdominal pain, back pain, palpation of an abdominal mass, increased abdominal volume, and abnormal menstrual bleeding (4). In adolescents, the leiomyoma size ranges from 7 to 30 cm (5). The etiology of uterine leiomyoma in adolescents is also unknown. There are some suggestions such as; leiomyomas might originate from intrinsic anomalies in the myometrium; congenitally elevated levels of sex steroids; and an endometrial injury acquired during menstruation (6). The biological behavior of these tumors in this age group is unknown, but the surgical treatment results are good with a low recurrence rate (4).

Although there are various treatment options such as medical treatment, uterine artery embolization, abdominal myomectomy, and hysterectomy in adult leiomyomas (7). The treatment of uterine leiomyoma in adolescents is myomectomy preserved fertility, also hysteroscopic myomectomy, and abdominal hysterectomy were reported (8). In our case, we performed a myomectomy. Recurrence after myomectomy is very rare, but patients should be followed up along with the adolescent (9). We followed up on our patient for two years by physical examination and ultrasonography. We did not find any pathological signs.

In conclusion, uterine leiomyomas should be considered in the differential diagnosis of abdominal pain and pelvic mass in adolescent girls. Although optimal treatment of uterine leiomyoma is still not defined, myomectomy is preferable, considering fertility in the future.

Informed consent: Informed consent was obtained from the patient and parents for publication of this case report.

REFERENCES

- 1. Borgfeldt C, Andolf E. Transvaginal ultrasonographic findings in the uterus and the endometrium: low prevalence of leiomyoma in a random sample of women age 25-40 years. Acta Obstet Gynecol Scand 2000;79:202-7.
- Chen CR, Buck GM, Courey NG, Perez KM, Wactawski-Wende J. Risk factors for uterine fibroids among women undergoing tubal sterilization. Am J Epidemiol 2001;153: 20-6.
- 3. Morita N, Tanaka T, Hashida S, Tsunetoh S, Taniguchi K, Komura K, Ohmichi M. Uterine leiomyoma in a 13-year-old adolescent successfully treated with laparoscopic myomectomy: A case report.Medicine (Baltimore) 2019; 98: e18301.
- 4. Diesen DL, Price TM, Skinner MA. Uterine leiomyoma in a 14-year-old girl.Eur J Pediatr Surg 2008;18:53-5.
- Practice Committee of American Society for Reproductive Medicine in collaboration with Society of Reproductive Surgeons. Fertil Steril 2008;90:S125-30.
- Parker WH. Etiology, symptomatology, and diagnosis of uterine myomas. Fertil Steril 2007;87:725-36.

- 7. William H Parker. Uterine myomas: management. Fertil Steril 2007;88: 255-271.
- Moroni RM, Vieira CS, Ferriani RA, Reis, RM, Nogueira AA, Brito LGO. Presentation and treatment of uterine leiomyoma in adolescence: a systematic review. BMC Women's Health 2015;15: 4.
- 9. Wright KN, s Laufer MR. Leiomyomas in adolescents. Fertility and Steril 2011;95:2434.e15-7