

ÖZGÜN MAKALE/ORIGINAL ARTICLE

CONSEQUENCES OF WEDGE RESECTION PROCEDURE WITH A NEW SUTURE TECHNIQUE IN THE TREATMENT OF INGROWN TOENAILS

Tırnak Batmalarının Tedavisinde Kama Şeklinde Çıkarımla Birlikte Yeni Bir Sütür Tekniğinin Sonuçları

Metin Temel¹, Ebru Çelik², Raif Özden³, A. Çiğdem Doğramacı², Yunus Doğramacı³, Vedat Uruç³

¹Mustafa Kemal Üniversitesi Tıp Fakültesi, Plastik ve Rekonstrüktif Cerrahi Anabilim Dalı, HATAY ²Mustafa Kemal Üniversitesi Tıp Fakültesi, Dermatoloji Anabilim Dalı, HATAY ³Mustafa Kemal Üniversitesi Tıp Fakültesi, Ortopedi ve Travmatoloji Anabilim Dalı, HATAY

ABSTRACT

Aim: The narrowing of the nail plate or debulking of soft tissues is the mainstay of the different surgical techniques used to treat ingrown toenails. However, neither of these methods is sufficient alone to treat all types of ingrown toenail. The aim of this study was to present a new surgical wedge resection procedure for an ingrown toenail that includes a definitive narrowing of the nail plate, debulking of the lateral fold and attachment of the remaining lateral fold to the nail plate using a novel suturing technique.

Material and Methods: Fifty two patients with grade 2-3 ingrown toenails were operated on. Twelve of these cases involved bilateral toes and 11 toes had bilateral lesions; 75 lesions on 64 toes were therefore surgically treated. Recurrence and cosmetic satisfaction were the main outcomes to be assessed.

Results: No recurrence was detected in any subject and all patients were satisfied with the cosmetic results.

Conclusion: Our new surgical procedure is a very effective alternative treatment for an ingrown toenail which produces excellent cosmetic results.

Key words: Ingrown toenail, surgical procedures.

ÖZET

Amaç: Tırnak batmalarında tırnak yatağının daraltılması ve yumuşak dokudaki şişliklerin giderilmesi birçok cerrahi müdahalenin ortak noktasıdır. Ancak bu cerrahi tekniklerin hiçbiri tek başına cerrahi tedavide yeterli olmamaktadır. Bu çalışmada amaç kama şeklinde etraf yumuşak dokuda eksizyon yapılarak tırnak yatağının daraltılması ve kalan yumuşak dokuların ise yeni geliştirilen bir sütür tekniği ile yeniden tırnak yatağı oluşturulmasını sağlamaktır.

Gereç ve Yöntem: Çalışmamıza sınıf 2-3 tırnak batması olan 52 hasta dahil edildi. Bu olguların 12'sinde her iki ayakta ve 11'inde ise aynı ayakta tırnağın her iki tarafındatırnak batması mevcuttu. Toplam 64 ayaktaki 75 lezyon cerrahi olarak tedavi edildi. Nüks ve kozmetik memnuniyet açısında sonuçlar değerlendirildi.

Bulgular: Hiçbir hastada nüks görülmedi ve tüm hastalar kozmetik sonuçlardan memnundu

Sonuç: Yeni geliştirilen bu cerrahi tekniğin tırnak batması tedavisinde çok etkili, mükemmel kozmetik sonuçlar doğuran alternatif bir yöntem olduğunu düşünmekteyiz.

Anahtar kelimeler: Tırnak batması, cerrahi işlemler.

Tel: 0543 690 46 81 E-posta: drmetintemel@hotmail.com

INTRODUCTION

Ingrown toenails are widely encountered among patients presenting to orthopedic, family medicine and dermatology outpatient clinics. Teenagers and young adults are mostly affected. The most common symptom is pain and difficulty in walking, which adversely affects patient quality of life. The pathology of an ingrown nail begins with the penetration of the lateral nail fold by the edge of the nail plate. This causes inflammatory responses, infections and granulated tissue formation (1). The primary cause of these conditions may be the nail plate itself or the bulky soft tissues of the lateral fold (2, 3). The most common predisposing factors for ingrown toenails are poorly fitting shoes, improperly trimmed toenails, excessive sweating and nail infections (4, 5).

Treatments of ingrown toenails differ according the stage of the lesion, previous interventions, and recurrence of the lesion. Mild to moderate lesions with minimal erythema and no purulent drainage (Grade I-II) can be treated using conservative methods. Moderate to severe lesions (Grade II-III) and lesions with substantial recurrent granulomatous tissue and purulent drainage usually require surgical intervention (6, 7). Surgical techniques in these cases are mainly based on either narrowing of the nail plate or the debulking of soft tissues. Although there are numerous reported surgical methods for treating an ingrown toenail, none of these procedures is sufficient alone to treat all types of such lesions. However, these techniques can result in delayed wound healing, a poor cosmetic result, and recurrence of ingrowth (8,9). Hence the surgical approach changes

according to the type of pathology in these cases (2).

The aim of this study was to present the results of a new surgical wedge resection procedure for the treatment of an ingrown toenail and to compare other wedge resection techniques.

MATERIAL AND METHOD

Patients with an ingrown toenail that were seen as outpatients at University Hospital Departments of Orthopedics, Plastic and ReconstructiveSurgery and Dermatology were enrolled in the study. The study protocol was reviewed and approved by the ethics board of University and written informed consent was obtained from all patients. The surgical procedures were conducted by VU and MT. Lesions were evaluated according to the Heifetz staging system: grade I, swelling and erythema is present; grade II, additional wound drainage and infection is present; grade III, chronic inflammation, and granulation tissue formation is evident (10). Patients were classified according to this staging system.

From March 2011 to February 2013, this study started with 61 patients, but the patients with nail fungal infections (n:5), diabetes mellitus (n:3), circulating problems (n:1) in the same extremity and patients who refused surgery were excluded from this study. Then, the study included 52 patients with grade 2-3 ingrown toenails were operated on at our hospital

Surgical technique and patient management

Prophylactic intravenous cefazolin was infused 30 minutes prior to surgery. Local anesthesia was performed with a digital nerve block (1% lidocaine). Surgical latex gloves were cut and used as a digital tourniquet. A longitudinal incision was made to the nail plate beginning 5

mm proximally to the eponychium and 3-4 mm far from the edge of the nail plate. A number 15 blade was used, and the incision was extended down to the bone. The proximal part of the incision was continued 5 mm proximally with a 45-degree inclined line. The proximal and distal ends of the incision were connected by an elliptic incision that included a small amount of normal tissue from the lateral fold. The latter incision was curved obliquely at a 45degree angle to the initial incision to reach the most lateral margin of the germinal matrix (Fig. 1). After the wedge excision, the lateral horn where the germinal matrix is most likely to remain was cauterized using a monopolar tip at a 40-V setting. The wound was closed with 3/0 cutting polypropylene suture materials. The proximal part was closed with one vertical mattress or a plain suture. The middle of the remaining lateral fold was attached to the nail plate by a new suture technique: the first bite was made at the surface of the nail plate.

The needle was passed through the nail plate emerged from the wound subsequently from the corresponding lateral fold. (Fig. 2a, 2b) The tip of the needle was then reversed and passed through the skin to emerge just near the edge of the wound. (Fig. 2c) This enabled us to recreate the normal anatomical curve of the lateral fold. Finally, the last suture bite was made at the middle of the distance between the first suture bite and the edge of the nail plate. (Figure 2d) The sutures were then tied on the surface of the nail plate. The distal corner of the wound was closed with one normal suture. (Fig. 2e) The tourniquet was removed, and fusidic acid was applied topically. The dressing remained in place for 24 to 48 hours. Cefaclor Monohydrate (1500mg/day)

was given orally for antibiotic prophylaxis over a 10-day postoperative period. Etodolac (800mg/day) was used for postoperative pain control. The sutures were removed at the end of the second week. The patients were initially followedup at one, three and six months after surgery and then at one subsequent visit.

Figure 1. The shape of incision

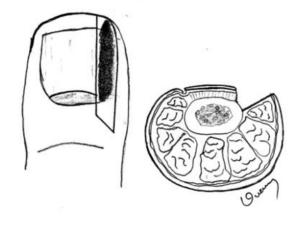

Figure 2. The suture technique.

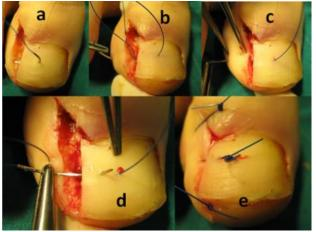

2a: Starting from the middle of the nail surface.
2b:The needle is passing through the corresponding lateral fold. 2c. The tip of the needle is reversed and passed through the skin to emerge just near the edge of the wound. 2d. The last suture bite at the middle of the distance between the first suture bite and the edge of the nail plate. 2e. Final appearance.

Figure 3. The appearance of an ingrown toenail before surgery, just after surgery and one month after surgery.

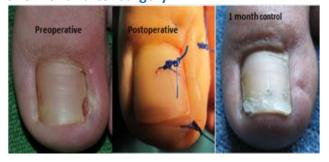

RESULTS

The authors included 75 lesions from 64 big toes from 52 patients (40 male and 12 female) in our current study. Of these, 25 had grade 2 and 50 had grade 3 ingrown nails, and 12 cases involved bilateral toes, and 11 toes had bilateral lesions. Sixteen of the patients had previously undergone surgery for ingrown nails. Forty-five of these lesions with active drainage and infection were treated orally for 10 days with 2000 mg/day cefaclor monohydrate prior to surgery. The median age of the patients was 31 years (range, 20-48). Patients were followed up for 10 months (range, 6-24 months). At each follow-up visit, the subjects were examined for recurrence, infection. No recurrence or infection was detected in any subject, and none of the patients required additional surgery during the follow-up period. The patients were interviewed to express their postoperative term satisfaction. They asked to evaluate their satisfaction as "Excellent, acceptable, poor". Their answers were rated, and 50 patients were postoperative assessed the results "excellent". However, 2 patients were assessed as "acceptable." All of the patients reported that pain was substantially reduced after surgery, and foot-related quality of life was increased. The majority of patients involved in the study were satisfied with the cosmetic results of our surgical treatment. Additionally the natural view of the nail and the lateral fold tissue (bulkv) were evaluated independent dermatologist according to the postoperative pictures. Moreover, dermatologist was asked to assess the results "Excellent, acceptable, poor". dermatologist reported the evaluation of the results 48 as excellent and 4 as acceptable.

DISCUSSION

The skill of the surgeon is a critical determinant of the outcome of all surgical procedures. The best treatment of ingrown toenails should be an effective, simple, inexpensive outpatient procedure with little postoperative discomfort and a rapid return to normal activities. Moreover, low complication and recurrence rates with acceptable cosmetic outcomes are of great importance (11, 7). We believe that our technique covers most of these requirements. The anatomy of the nail matrix must be accurately determined, and all residue of the germinal matrix must be excised to prevent recurrence. In our novel surgical technique, the trapezoidal shape of the incision at the proximal side provided an excellent view of the germinal matrix and enabled us to remove it without any residue. Debulking of the lateral fold and our suture technique, which keeps the lateral fold under the nail plate, contributed to the prevention of recurrence. Another aspect of our technique is that when the proximal part of the incision, which has a trapezoidal shape, is closed the lateral fold translates a little bit proximally. The distal corner of the lateral fold, which plays a significant role in the pathogenesis of an ingrown toenail, is thereby decompressed.

Plication of the skin with our suture technique contributed to the reconstruction of a normal anatomic convexity of the lateral fold that gave excellent cosmetic outcomes (Fig. 3). This technique is an easy surgical procedure and has several advantages, including no requirement for specific chemicals, or surgical tools and patients can resume work after the surgery.

Various methods have been used to treat ingrown or pincer-like(curved) toenails, including taping (12), cotton wool packing, (13) gutter treatment (14) with a tube (15) and with or without formable acrylic (16) 3TO (VHO-Osthold brace) treatment, (17) and surgical procedures (18, 7).

The conservative treatment approaches for the ingrown nails are chosen by dermatologists or family doctors. Moreover such conservative interventions results with frequent recurrences (19). The treatment materials cause dermatologic problems due to skin irritations (20). For the patients who are unsuitable for the surgical interventions or rejecting any surgical procedure, the conservative therapy techniques could be considered.

Surgical treatments of ingrown toenails are mainly based on definitive narrowing of the nail plate or debulking of the periungual soft tissues (2). Definitive narrowing of the nail plate can be achieved by chemical cauterization (21), wedge excision (22) ablative CO2 lasers (23-25) and radiosurgery (26). Techniques for debulking of the periungual soft tissues include the Howard-Dubois' procedure (27), Vanden Bos' procedure (28), super U technique (29), Noel's procedure [30] and Tweedie and Ranger's transposition flap (29).

Our current technique can be considered to be a type of wedge resection. Several variants of our surgical method have been described such as the Winograd, Zadik, or Emmert procedures (31, 32, 17). The common feature of these proceedings is a bloc resection of the lateral part of the nail plate, and its corresponding bed and matrix and conflicting results from these approaches have been reported in the literature.

Huang JZ et al. (33) reported a study that they compared the Winograd technique with the total nail plate avulsion tecnique associated with wedge resection. They showed that there was not any significient difference between the two techniques from the aspect of recurrence. They stated that the Winograd technique was resulted with better cosmetic results. In our technique, the cosmetic results were satisfactory for both, the patient, and the surgeon. The simultanous correction of the lateral nail fold by wedge resection and the destruction of the stem cells by cauterisation prevents recurrencies. The nail plate avulsion technique has an adverse effect over the life quality of the patient and delays the beginning to the work. Thus, it is not a widely chosen technique. The healing time is too short than then the techniques, so our technique also shortens the return time back to daily life.

Aksoy B et al. (34) have reported a surgical technique for composing a lateral fold at the ingrown nail. Their technique is more invasive than the wedge resection, and themintervene mostly to the lateral fold. The authors have reported one flap failure. In their technique, the resection from the germinal matrix is limited to 2 mm for preventing the narrowing of the nail width. A 3% of recurrence is reported. In our technique, no flap is used for restoring the lateral fold. Thus, the healing

process is faster, and there is no complication risk depended on the flap failure.

Kayalar et al. reported good results with surgical block wedge resection (22). However, Kose et al. reported a high recurrence rate and poor cosmetic results with the Winograd technique (32). The recurrence rate of wedge resection is reported at between 6.5% and 20.4% (22, 32, 35, 36). Lower recurrence rates have been reported with chemical matrixectomy (36, 37), but higher a postoperative infection frequency is reported (38). In our current study series, no recurrences were detected during the follow-up period, and all patients were satisfied with the cosmetic results. We think that destructing the germinal matrix cells by monopolar cauterization or chemical matrix ectomy is associated with the absence of the recurrence.

Good outcomes have also been reported for soft tissue debulking procedures (27, 28, 30, 34). Noel et al. reported a complete cure in 23 ingrown toenail patients treated with a vertical wedge shape resection procedure. The incision in that technique resembles the one we use in our new surgical method but includes only the soft tissue of the lateral fold without any part of the nail plate or matrix (30). In our technique, the excess tissue of lateral fold is removed.

In the "Knot Technique" study of Ince B. et al. (39), they use only the suspension force of suture. They resected only the tissue excess of the lateral fold without excising the in growing part of the germinal matrix at the lateral aspect of the nail. Then they suspend the lateral of the nail by suturing bν monofilament polypropylene suture. The long-term recurrence is inevitable if there is a lack of germinal matrix resection at the lateral aspect of the ingrowth nail. Moreover, the monofilament sutures have a higher opening potential and tensile power reduction. In our study, the technique is depended on the restoration of the lateral nail tissue than the tensile strength of sutures. As a result, we achieve a flat surface for nail location.

Rusmir et al. retrospectively reviewed the postoperative infection rate after toenail matrixectomy and found high rates of clean foot surgery. Routine antibiotic prophylaxis after surgery is, therefore, warranted (40). In our present study, no infection arose in any of our patient subjects during the postoperative period.

The inadequate number of the patients and excluding the patients with comorbidities such as fungal infections, diabetes and peripheral vessel diseases due insufficient patient number are the limiting aspects of this study. Furthermore, the study includes only the healthy individuals. It is also a limiting factor the limiting factors of the study can be eliminated by increasing the number of the patients with and without comorbidities.

In conclusion, our novel surgical procedure for an ingrown toenail is an alternative treatment approach that is very effective and produces excellent cosmetic results.

REFERENCES

- Baran R. The nail in the elderly. Clinics in dermatology. 2011;29(1):54-60. doi:10.1016/j.clindermatol.2010.07.008.
- Richert B. Surgical management of ingrown toenails an update overdue. Dermatologic therapy. 2012;25(6):498-509. doi:10.1111/j.1529-8019.2012.01511.x.
- Chapeskie H. Ingrown toenail or overgrown toe skin?: Alternative treatment for onychocryptosis. Canadian family physician Medecin de famille canadien. 2008;54(11):1561-2.
- **4.** Daniel CR, 3rd, Iorizzo M, Tosti A, Piraccini BM. Ingrown toenails. Cutis. 2006;78(6):407-8.
- 5. Langford DT, Burke C, Robertson K. Risk factors in onychocryptosis. The British journal of surgery. 1989;76(1):45-8.
- 6. Zuber TJ, Pfenninger JL. Management of ingrown toenails. American family physician. 1995;52(1):181-90
- 7. Heidelbaugh JJ, Lee H. Management of the ingrown toenail. American family physician. 2009;79(4):303-8.
- 8. Uruc V CN, Selcuk CT, Donmez M. . Partial wedge resection of nail, nail bed and nail matrix in ingrown toenail treatment. . Klinik Ve Deneysel Arastirmalar Dergisi 2010;1:37-40.
- 9. G. G. Nail surgery for beginners. Turkderm 2010;44:123-7.
- **10.** Heifetz CJ. Operative management of ingrown toenail. Missouri medicine. 1945;42:213-6.
- **11.** Gerritsma-Bleeker CL, Klaase JM, Geelkerken RH, Hermans J, van Det RJ. Partial matrix excision or segmental phenolization for ingrowing toenails. Arch Surg. 2002;137(3):320-5.
- **12.** Nishioka K, Katayama I, Kobayashi Y, Takijiri C. Taping for embedded toenails. The British journal of dermatology. 1985;113(2):246-7.
- **13.** Senapati A. Conservative outpatient management of ingrowing toenails. Journal of the Royal Society of Medicine. 1986;79(6):339-40.
- **14.** Wallace WA, Milne DD, Andrew T. Gutter treatment for ingrowing toenails. British medical journal. 1979;2(6183):168-71.
- 15. Schulte KW, Neumann NJ, Ruzicka T. Surgical pearl: nail splinting by flexible tube--a new noninvasive treatment for ingrown toenails. Journal of the American Academy of Dermatology. 1998;39(4 Pt 1):629-30.
- 16. Arai H, Arai T, Nakajima H, Haneke E. Formable acrylic treatment for ingrowing nail with gutter splint and sculptured nail. International journal of dermatology. 2004;43(10):759-65. doi:10.1111/j.1365-4632.2004.02342.x.

- 17. Harrer J, Schoffl V, Hohenberger W, Schneider I. Treatment of ingrown toenails using a new conservative method: a prospective study comparing brace treatment with Emmert's procedure. Journal of the American Podiatric Medical Association. 2005;95(6):542-9.
- **18.** Karaca N, Dereli T. Treatment of ingrown toenail with proximolateral matrix partial excision and matrix phenolization. Annals of family medicine. 2012;10(6):556-9. doi:10.1370/afm.1406.
- 19. Watabe A, Yamasaki K, Hashimoto A, Aiba S. Retrospective Evaluation of Conservative Treatment for 140 Ingrown Toenails with a Novel Taping Procedure. Acta dermato-venereologica. 2015. doi:10.2340/00015555-2065.
- **20.** Tsunoda M, Tsunoda K. Patient-controlled taping for the treatment of ingrown toenails. Annals of family medicine. 2014;12(6):553-5. doi:10.1370/afm.1712.
- 21. Bostanci S, Ekmekci P, Gurgey E. Chemical matricectomy with phenol for the treatment of ingrowing toenail: a review of the literature and follow-up of 172 treated patients. Acta dermatovenereologica. 2001;81(3):181-3.
- 22. Kayalar M, Bal E, Toros T, Ozaksar K, Gurbuz Y, Ademoglu Y. Results of partial matrixectomy for chronic ingrown toenail. Foot & ankle international. 2011;32(9):888-95.
- 23. Andre P. Ingrowing nails and carbon dioxide laser surgery. Journal of the European Academy of Dermatology and Venereology : JEADV. 2003;17(3):288-90.
- 24. Ozawa T, Nose K, Harada T, Muraoka M, Ishii M. Partial matricectomy with a CO2 laser for ingrown toenail after nail matrix staining. Dermatologic surgery: official publication for American Society for Dermatologic Surgery [et al]. 2005;31(3):302-5.
- 25. Lin YC, Su HY. A surgical approach to ingrown nail: partial matricectomy using CO2 laser. Dermatologic surgery: official publication for American Society for Dermatologic Surgery [et al]. 2002;28(7):578-80.
- **26.** Hettinger DF, Valinsky MS, Nuccio G, Lim R. Nail matrixectomies using radio wave technique. Journal of the American Podiatric Medical Association. 1991;81(6):317-21. doi:10.7547/87507315-81-6-317.
- 27. Sarifakioglu E, Sarifakioglu N. Crescent excision of the nail fold with partial nail avulsion does work with ingrown toenails. European journal of dermatology: EJD. 2010;20(6):822-3. doi:10.1684/ejd.2010.1062.
- 28. Chapeskie H, Kovac JR. Case Series: Soft-tissue nailfold excision: a definitive treatment for ingrown toenails. Canadian journal of surgery Journal canadien de chirurgie. 2010;53(4):282-6.

- 29. Tweedie JH, Ranger I. A simple procedure with nail preservation for ingrowing toe-nails. Archives of emergency medicine. 1985;2(3):149-54.
- **30.** Noel B. Surgical treatment of ingrown toenail without matricectomy. Dermatologic surgery: official publication for American Society for Dermatologic Surgery [et al]. 2008;34(1):79-83. doi:10.1111/j.1524-4725.2007.34012.x.
- **31.** Shaath N, Shea J, Whiteman I, Zarugh A. A prospective randomized comparison of the Zadik procedure and chemical ablation in the treatment of ingrown toenails. Foot & ankle international. 2005;26(5):401-5.
- **32.** Kose O, Guler F, Gurcan S, Arik HO, Baz AB, Akalin S. Cosmetic results of wedge resection of nail matrix (Winograd technique) in the treatment of ingrown toenail. Foot & ankle specialist. 2012;5(4):241-4. doi:10.1177/1938640012444729.
- 33. Huang JZ, Zhang YJ, Ma X, Wang X, Zhang C, Chen L. Comparison of wedge resection (Winograd procedure) and wedge resection plus complete nail plate avulsion in the treatment of ingrown toenails. The Journal of foot and ankle surgery: official publication of the American College of Foot and Ankle Surgeons. 2015;54(3):395-8. doi:10.1053/j.jfas.2014.08.022.
- 34. Aksoy B, Aksoy HM, Civas E, Oc B, Atakan N. Lateral foldplasty with or without partial matricectomy for the management of ingrown toenails. Dermatologic surgery: official publication for American Society for Dermatologic Surgery [et al]. 2009;35(3):462-8. doi:10.1111/j.1524-4725.2009.01067.x.
- 35. Aydin N, Kocaoglu B, Esemenli T. [Partial removal of nail matrix in the treatment of ingrowing toe nail]. Acta orthopaedica et traumatologica turcica. 2008;42(3):174-7.
- **36.** Herold N, Houshian S, Riegels-Nielsen P. A prospective comparison of wedge matrix resection with nail matrix phenolization for the treatment of ingrown toenail. The Journal of foot and ankle surgery: official publication of the American College of Foot and Ankle Surgeons. 2001;40(6):390-5.
- **37.** Shaikh FM, Jafri M, Giri SK, Keane R. Efficacy of wedge resection with phenolization in the treatment of ingrowing toenails. Journal of the American Podiatric Medical Association. 2008;98(2):118-22.
- Rounding C, Bloomfield S. Surgical treatments for ingrowing toenails. The Cochrane database of systematic reviews. 2005(2):CD001541. doi:10.1002/14651858.CD001541.pub2.
- 39. Ince B, Dadaci M, Altuntas Z. Knot technique: a new treatment of ingrown nails. Dermatologic surgery: official publication for American Society for Dermatologic Surgery [et al]. 2015;41(2):250-4. doi:10.1097/DSS.0000000000000271.

40. Rusmir A, Salerno A. Postoperative infection after excisional toenail matrixectomy: a retrospective clinical audit. Journal of the American Podiatric Medical Association. 2011;101(4):316-22.