

Dicle Üniversitesi Veteriner Fakültesi Dergisi

https://dergipark.org.tr/tr/pub/duvetfd

Araştırma Makalesi/Research Article

ISSN:1307-9972

Dicle Üniv Vet Fak Derg 2024;17(1):46-56 DOI: 10.47027/duvetfd.1450989 e-ISSN:1308-0679



Comparative Investigation of Bulbus Oculi in Akkaraman and Morkaraman Sheep

Funda AKSUNGER KARAAVCI¹,a,≅, Muhammet Bahaeddin DORTBUDAK²,b, Muhammed DEMIRCIOGLU³,c, Barıs Can GUZEL⁴,d

¹Department of Anatomy, Faculty of Veterinary Medicine, Bingol University, Bingol, TÜRKİYE,
²Department of Pathology, Faculty of Veterinary Medicine, Harran University, Sanlıurfa, TÜRKİYE

³Department of Histology and Embryology, Health Sciences Institute, Dicle University, Diyarbakır, TÜRKİYE

⁴ Department of Anatomy, Faculty of Veterinary Medicine, Siirt University, Siirt, TÜRKİYE

^a ORCID: 0000-0001-8311-1723, ^b ORCID: 0000-0001-5777-964X, ^c ORCID: 0000-0001-8082-8630, ^d ORCID: 0000-0002-2504-120X

Geliş Tarihi/Received	Kabul Tarihi/Accepted	Yayın Tarihi/Published
22.11.2023	15.05.2024	30.06.2024

Abstract

Akkaraman and Morkaraman sheep breeds constitute more than half of the sheep breeds in Turkey. The eye is one of the most complex organs of the body in humans and animals that receives and processes light impulses from the environment, converts them into electrical signals through anatomical and physiological mechanisms, and transmits them to the visual cortex of the central nervous system. Anatomical-morphometric and histological investigations of the bulbus oculi in Akkaraman and Morkaraman sheep breeds will provide reference data for veterinary sciences and human medicine where sheep are used as models. For this purpose, a total of 80 bulbus oculi, right and left, from both breeds and sexes were used in the study. For morphometric measurements, 20 parameters were evaluated. Hematoxylin and eosin-stained preparations were examined under a light microscope after routine tissue monitoring procedures for histologic examination. In the statistical evaluation of the data, it was determined that significant differences according to sex were less in Akkaraman breed than in Morkaraman breed. In the comparison between the species, it was noteworthy that the differences in females were higher. It is thought that the results of the study will provide data both to the disciplines working in the field of veterinary medicine and to different disciplines, especially ophthalmology, as sheep are frequently used as a model in human medicine.

Key Words: Akkaraman, bulbus oculi, histologia, morkaraman, morphometrics anatomy

Akkaraman ve Morkaraman Koyunlarında Bulbus Oculi'nin Komparatif Olarak İncelenmesi

Öz

Akkaraman ve Morkaraman koyun ırkları Türkiyede'ki koyun ırklarının yarısından fazlasını oluşturmaktadır. Göz insan ve hayvanlarda çevreden gelen ışık uyarılarını alıp işleyebilen, bunları anatomik ve fizyolojik mekanizmalarla elektrik sinyaline dönüştürerek merkezi sinir sistemi kortekste görme alanına ileten, vücudun en karmaşık organlarından biridir. Akkaraman ve Morkaraman koyun ırklarında bulbus oculi'nin anatomik-morfometrik ve histolojik incelemeleri, veteriner bilimleri ve koyunların model olarak kullanıldığı beşeri hekimlik bilimleri için referans veriler sağlayacaktır. Bu amaçla çalışmada her iki ırk ve cinsiyetten sağ ve sol olmak üzere toplam 80 bulbus oculi kullanıldı. Çalışmada her iki ırk ve cinsiyetten sağ ve sol olmak üzere toplam 80 adet bulbus oculi kullanılmıştır. Morfometrik ölçümler için 20 parametre değerlendirildi. Histolojik inceleme için rutin doku takibi prosedürleri sonrası Hematoksilen eozin boyalı preparatlar ışık mikroskobu altında incelendi. Verilerin istatistiki değerlendirilmesinde Akkaraman ırkında cinsiyete göre anlamlı farklılıkların Morkaraman ırkına göre daha az olduğu belirlendi. Türler arasındaki karşılaştırmada ise dişilerdeki farklılıkların daha fazla olduğu dikkat çekti. Çalışma sonuçları hem veteriner hekimlik alanında çalışan bilim dallarına hem de beşeri hekimlikte sıklıkla model olarak koyunun kullanması açısından oftalmoloji başta olmak üzere farklı bilim dallarına veri sağlayacağı düşünülmektedir.

Anahtar Kelimeler: Akkaraman, bulbus oculi, histoloji, morfometrik anatomi, morkaraman

INTRODUCTION

The eye is one of the most complex organs of the body in humans and animals that receives and processes light impulses from the environment, converts them into electrical signals through anatomical and physiological mechanisms, and transmits them to the visual cortex of the central nervous system (1-3). Vision consists of bulbus oculi, organa oculi accessoria, and nervus opticus (4). Bulbus oculi is located wit-

hin the orbit and is protected by this bone wall, and its morphometric characteristics vary between species and breeds. In mammals, it is spherical and thick, but in sheep, pigs, horses, and cattle, it is slightly flattened in the anteroposterior axis (5,6).

The structure known as the tunica bulbi is composed of three distinct layers. These layers include the tunica fibrosa bulbi, which consists of the cornea and sclera, the tunica vasculosa bulbi, which encompasses the choroidea, corpus ciliare, and iris, and finally, the tunica interna bulbi, which is comprised of the retina. Contained within the ocular structure are the vitreous body, lens, and aqueous humor, which are encompassed by the layers of the eye (7-9).

Akkaraman and Morkaraman sheep breeds constitute more than half of the sheep breeds in Turkey. The Akkarman breed ranks first, followed by Morkaraman in terms of population density. These breeds, which are bred especially in Central Anatolia and Eastern Anatolia, have adapted well to the regional conditions (10).

Anatomical-morphometric and histologic investigations of the bulbus oculi in these breeds will provide reference data for veterinary sciences and human medicine where sheep are used as a model.

MATERIAL AND METHODS

The eyes obtained from the craniums, which were approved Bingöl University Animal Experiments Local Ethics Committee (BÜ-HADYEK) (Decision No: 2023/E.106395), were used

in the study. The study materials consisted of Akkaraman and Morkaraman sheep breeds (Table 1, n numbers), which were brought to a local slaughterhouse in Bingöl province for slaughter, did not have any disease, and were determined to be adults during the dental examination. The volume of the dissected bulbus oculi was calculated according to the Archimedes principle and the morphometric data of the bulbus oculi were measured by digital caliper and steromicroscope. The measurement parameters and their definitions are given in Table 2 (11,12).

Table 1. Bulbus oculi "n" numbers according to breeds

	Breeds										
Sex	Akkarama	n Sheep	Morkarar	nan Sheep							
	Right	Left	Right	Left							
Female	10	10	10	10							
Male	10	10	10	10							

Table 2. Morphometric parameters and their definitions

Parameters		Definitions						
	Dorso-Ventral (DV) diamater	The length between the endpoints of the bulbus oculi in the dorsal and ventral directions						
Bulbus oculi	Medio-Lateral (ML) diamater	Length between the endpoints of the bulbus oculi in the temporal and nasal directions						
buibus ocuii	Axial diamater	Length between polus anterior and polus posterior						
	Weight	Weighing with a precision balance after dissection of the muscles						
	Volume	Volume calculation with Archimedes principle after dissection of muscles						
	Dorso-Ventral (DV) diamater	Length between the endpoints of the cornea in the dorsal and vent- ral directions						
Cornea	Medio-Lateral (ML) diamater	The length between the endpoints of the cornea in the temporal and nasal directions						
	Thickness (periphery)	Mean thickness from dorsal, ventral, medial and lateral endpoints						
	Thickness (center)	Length taken from the intersection of DV-C and ML-C measure- ments						
	Thickness (anterior)	Length taken from the junction with the cornea						
Sclera	Thickness (middle)	Length taken from the middle of the anterior and posterior distances						
	Thickness (posterior)	Length taken from the polus posterior of the bulbus oculi						
	Dorso-Ventral (DV) diamater	Length between the dorsal and ventral endpoints of the pupil						
Pupil	Medio-Lateral (ML) diamater	The length between the endpoints of the pupil in the temporal and nasal directions						
	Dorso-Ventral (DV) diamater	The length between the dorsal end point of the lens and the ventral end point						
	Medio-Lateral (ML) diamater	The length between the temporal and nasal endpoints of the lens.						
	Thickness (periphery)	Average of thicknesses from temporal and nasal ends						
Lens	Thickness (center)	The length between the anterior and posterior endpoints of the midpoint of the lens.						
	Weight	Weighing with precision scales						
	Volume	Volume calculation with Archimedes principle						

For histologic examination, tissues were fixed in a 10% buffered formaldehyde solution. After fixation, the tissues were washed in tap water and subjected to routine tissue processing. After dehydration, transparency, and impregression procedures, the tissues were paraffin blocked. From each prepared block, 5μ thick sections were taken on a normal slide. The tissue sections were deparaffinized, rehydrated, and stained with hematoxylin. The sections were decolorized in tap water and stained with eosin. Finally, the tissues were passed through alcohol

and xylol series, dripped with entellan, and covered with coverslips. Hematoxylin and eosin-stained slides were examined under a light microscope.

The mean values and standard deviations of the data obtained and the pearson correlation coefficients between these features were evaluated using the SPSS 22 program. Photographs were taken with a Canon (EOS-700D, Japan) digital camera. Nomina Anatomica Veterinaria (13) was used as a reference for terminology.

RESULTS

Morphometric Results

Mean, standard error, and P values of the morphometric measurements of the bulbus oculi are given as intraspecific sex comparisons in Tables 3-4 and interspecific comparisons in Tables 5-6. Pearson correlation analyses of these data are presented in Table 7 for the right bulbus oculi and Table 8 for the left. All right and left eyes were evaluated as symmetrical, regardless of species and sex. It was determined that there were positive correlations in other parameters, but less so in corneal thickness, pupil dv and ml diameters. Negative correlation was detected only between lens volume-corneal thickness and bulbus oculi volume-corneal thickness. When the morphometric data were analyzed, it was

determined that the anterior-middle-posterior thicknesses of the sclera in Akkaraman were significant at P<0.01 and P<0.001 except the left middle thickness, while the left middle thickness was not significant (P>0.05). In the sex comparison of Akkaraman sheep, left pupil DV diameter was determined as P<0.05. The analysis of other parameters in this breed was determined as P>0.05. In Morkaraman sheep, intraspecies variations were determined in more parameters compared to Akkaraman sheep. It was observed that the ML diameter of Cornaea was longer than the DV diameter in both breeds, thus its shape was elliptical.

In the correlation analysis of the data, it was found that there were positive and negative correlations between each other, mostly positive.

Table 3. Morphometric data of right and left bulbus oculi in Akkaraman according to sex (mm)

			Right			Left				
Parameters		Breed	Mean	S.E.	P value	Mean	S.E.	P valu		
	DV diameter	Ak-M	26.48	0.30	N.C	26.18	0.40	NI 6		
	DV diamater	Ak-F	26.51	0.28	N.S.	26.78	0.15	N.S		
	NAL diamantan	Ak-M	27.87	0.32	N.C	27.85	0.32	N		
	ML diamater	Ak-F	27.54	0.22	N.S.	27.79	0.22	N.		
	Aial diamatan	Ak-M	25.73	0.32	N.C	25.57	0.28	N.		
	Axial diamater	Ak-F	24.89	0.34	N.S.	25.11	0.22	N.		
Dullana aguli	\Maight	Ak-M	10.61	0.19	N.S.	10.40	0.27	N.		
Bulbus oculi	Weight	Ak-F	10.32	0.27	N.S.	10.16	0.31	IN.		
	Maluma	Ak-M	10.22	0.40	N.C	10.26	0.35	N.		
	Volume	Ak-F	9.88	0.17	N.S.	9.89	0.19	N.		
	DV diameter	Ak-M	14.22	0.27	N.C	14.10	0.30	N.		
	DV diamater	Ak-F	13.37	0.32	N.S.	13.61	0.37	N.		
	NAL diamantan	Ak-M	19.73	0.31	N.C	19.60	0.26			
	ML diamater	Ak-F	18.88	0.24	N.S.	19.16	0.28	N.		
	Thickness (perip-	Ak-M	0.91	0.12		0.91	1.01			
C	hery)	Ak-F	0.90	0.14	N.S.	1.01	0.32	N.S.		
Cornea	- 1:1 /	Ak-M	1.28	0.02		1.26	0.01			
	Thickness (center)	Ak-F	1.25	0.03	N.S.	1.18	0.04	N.S		
	Thickness (anterior)	Ak-M	0.85	0.09	**	0.85	0.08			
		Ak-F	0.99	0.13	ጥጥ	0.98	0.09	**		
		Ak-M	0.96	0.03	***	11.69	0.16			
	Thickness (middle)	Ak-F	0.72	0.03	***	11.68	0.16	N		
Sclera	Thickness (poste-	Ak-M	1.26	0.14	***	1.30	0.12	4		
	rior)	Ak-F	1.48	0.24	***	1.64	0.28	***		
		Ak-M	4.11	0.14		4.04	0.09			
	DV diamater	Ak-F	4.17	0.22	N.S.	4.45	0.15			
Pupilla		Ak-M	10.07	0.20		9.92	0.19			
	ML diamater	Ak-F	9.77	0.19	N.S.	9.81	0.19	N		
		Ak-M	11.74	0.17		11.69	0.16			
	DV diamater	Ak-F	11.75	0.20	N.S.	11.68	0.16	N		
		Ak-M	12.09	0.15		12.08	0.16			
	ML diamater	Ak-F	11.98	0.18	N.S.	12.02	0.31	N		
	Thickness (perip-	Ak-M	4.36	0.55		4.24	0.49			
	hery)	Ak-F	4.31	0.60	N.S.	4.19	0.37	N		
		Ak-M	8.51	0.18		8.39	0.17			
	Thickness (center)	Ak-F	8.45	0.21	N.S.	8.27	0.22	N.S.		
_ens		Ak-M	0.70	0.02		0.70	0.02			
	Weight	Ak-F	0.70	0.03	N.S.	0.71	0.03	N.S.		
		Ak-M	0.60	0.02		0.60	0.02			
	Volume	Ak-F	0.54	0.02	N.S.	0.54	0.02	N.		

(Ak: Akkaraman, M: Male, F: Female *: P<0.05, **: P<0.01, ***: P<0.001, N.S.: Not significant)

Table 4. Morphometric data of right and left bulbus oculi according to sex in Morkaraman (mm)

	rable 4. Morph	Right	ta of right and left	baibas ocaii a	ccording to s	Left	()	
Parameters		Breed	Mean	S.E.	P Value	Mean	S.E.	P Value
		Mor-M	26.20	0.33	بلد باد باد	26.28	0.35	**
	DV diamater	Mor-F	28.19	0.27	***	27.92	0.28	**
		Mor-M	27.49	0.35	***	27.71	0.37	
	ML diamater	Mor-F	29.17	0.18	***	28.92	0.20	*
		Mor-M	24.97	0.31		25.29	0.31	*
	Axial diamater	Mor-F	26.50	0.32	**	26.30	0.35	*
Bulbus oculi		Mor-M	10.38	0.25	**	10.08	0.33	**
	Weight	Mor-F	11.90	0.29	**	11.77	0.29	**
		Mor-M	9.95	0.18	**	10.04	0.30	**
	Volume	Mor-F	11.35	0.25	**	11.23	0.27	**
		Mor-M	14.85	0.23		13.63	0.30	
	DV diamater	Mor-F	14.62	0.17	N.S.	14.25	0.07	N.S.
		Mor-M	21.35	0.24	**	18.79	0.22	*
	ML diamater	Mor-F	20.45	0.12	**	19.55	0.22	*
	Thickness (perip-	Mor-M	0.93	0.15		0.93	0.08	
Cornea	hery)	Mor-F	0.86	0.06	*	0.86	0.06	*
		Mor-M	1.28	0.04		1.38	0.06	
	Thickness (center)	Mor-F	1.10	0.05	*	1.19	0.04	*
		Mor-M	0.89	0.07		0.95	0.12	
	Thickness (anterior)	Mor-F	0.89	0.06	N.S.	0.87	0.06	*
		Mor-M	1.00	0.09		11.48	0.22	deale
Sclera	Thickness (middle)	Mor-F	1.07	0.03	N.S.	12.37	0.16	**
Sciera	Thickness (poste-	Mor-M	1.06	0.20		1.07	0.23	
	rior)	Mor-F	1.29	0.17	**	1.43	0.22	**
		Mor-M	4.20	0.17		4.20	0.17	
	DV diamater	Mor-F	3.97	0.13	N.S.	3.95	0.13	N.S.
Pupilla		Mor-M	10.36	0.22		10.27	0.19	
	ML diamater	Mor-F	9.95	0.20	N.S.	9.93	0.18	N.S.
		Mor-M	11.62	0.26		11.48	0.22	deale
	DV diamater	Mor-F	12.46	0.16	*	12.37	0.16	**
		Mor-M	11.76	0.22	*	11.76	0.21	**
	ML diamater	Mor-F	12.54	0.17	*	12.06	0.15	**
	Thickness (perip-	Mor-M	4.60	0.33	**	4.44	0.32	**
	hery)	Mor-F	4.31	0.18	**	4.19	0.08	**
		Mor-M	8.49	0.21		8.53	0.21	
Lama	Thickness (center)	Mor-F	9.03	0.08	*	9.02	0.16	N.S.
Lens		Mor-M	0.67	0.04	.4. *	0.66	0.04	
	Weight	Mor-F	0.83	0.03	**	0.80	0.03	*
	N	Mor-M	0.58		.4. *	0.57	0.04	at. ·
	Volume	Mor-F	0.77	0.03	**	0.79	0.04	**

(Mor: Morkaraman, M: Male, F: Female * : P<0.05, ** : P<0.01, *** : P<0.001, N.S. : Not significant)

 Table 5. Morphometric data of right and left bulbus oculi of female animals according to breeds (mm)

		Female I	Right			Female Left			
Parameters		Breed	Mean	S.E.	P Value	Mean	S.E.	P Value	
	DV 11	Ak	26.51	0.28	***	26.78	0.15	**	
	DV diamater	Mor	28.19	0.27	<u> </u>	27.92	0.28		
	NAL diameter	Ak	27.54	0.22	***	27.79	0.22	**	
	ML diamater	Mor	29.17	0.18	<u> </u>	28.92	0.20	**	
	A. dal diamatan	Ak	24.89	0.34	**	25.11	0.22	*	
	Axial diamater	Mor	26.50	0.32		26.30	0.35	 *	
Bulbus oculi	147-1-b-1	Ak	10.32	0.27	***	10.16	0.31	**	
	Weight	Mor	11.90	0.29		11.77	0.29		
	Malamaa	Ak	9.88	0.17	***	9.89	0.19	***	
	Volume	Mor	11.35	0.25	<u> </u>	11.23	0.27	<u> </u>	
	DV diameter	Ak	13.37	0.32	**	13.61	0.37	N.C	
	DV diamater	Mor	14.62	0.17		14.25	0.07	— N.S.	
	MI diamatar	Ak	18.88	0.24	***	19.16	0.28	N.C	
	ML diamater	Mor	20.45	0.12	T T T	19.55	0.22	─ N.S.	
	Thickness (perip-	Ak	0.90	0.14	N.C	1.01	0.32	*	
Cornea	hery)	Mor	0.86	0.06	─ N.S.	0.86	0.06	 *	
	-1.1.	Ak	1.25	0.03	JL	1.18	0.04		
	Thickness (center)	Mor	1.10	0.05	*	1.19	0.04	— N.S.	
	-1.1. ()	Ak	0.99	0.13	*	0.98	0.09		
	Thickness (anterior)	Mor	0.89	0.06		0.87	0.06	 *	
	-1.1.	Ak	0.72	0.03	***	11.68	0.16	*	
Sclera	Thickness (middle)	Mor	1.07	0.03	<u> </u>	12.37	0.16		
Sciciu	Thickness (poste-	Ak	1.48	0.24	at at at	1.64	0.28	***	
	rior)	Mor	1.29	0.17	***	1.43	0.22	***	
		Ak	4.17	0.22		4.45	0.15	*	
	DV diamater	Mor	3.97	0.13	— N.S.	3.95	0.13	*	
Pupil	NAL diament	Ak	9.77	0.19	N.C	9.81	0.19	N.C	
	ML diamater	Mor	9.95	0.20	— N.S.	9.93	0.18	— N.S.	
	DV diat	Ak	11.75	0.20	*	11.68	0.16	*	
	DV diamater	Mor	12.46	0.16	— т	12.37	0.16	<u>—</u> т	
	NAL diameter:	Ak	11.98	0.18	*	12.02	0.31	N.C	
	ML diamater	Mor	12.54	0.17		12.60	0.15	— N.S.	
	Thickness (perip-	Ak	4.31	0.60	N. C	4.19	0.37	N.C	
	hery)	Mor	4.31	0.18	— N.S.	4.19	0.08	— N.S.	
	This leaves of the high	Ak	8.45	0.21	*	8.27	0.22	*	
Lens	Thickness (center)	Mor	9.03	0.08	— ↑	9.02	0.16	*	
LCIIS		Ak	0.70	0.03	ala de de	0.71	0.03		
	Weight	Mor	0.83	0.03	***	0.80	0.03	— N.S.	
		Ak	0.54	0.03	ale ale al-	0.54	0.02	نة داريان	
	Volume				***			***	

(Ak: Akkaraman, Mor: Morkaraman, *: P<0.05, **: P<0.01, ***: P<0.001, N.S.: Not significant)

Table 6. Morphometric data of right and left bulbus oculi of male animals according to breeds (mm)

	Table 6. Morphon	Male Rig				Male Left		
Parameters		Breed	Mean	S.E.	P Value	Mean	S.E.	P Value
	DV diamater	Ak	26.48	0.30	N.S.	26.18	0.40	N.S.
		Mor	26.20	0.33		26.28	0.35	
	ML diamater	Ak	27.87	0.32	N.S.	27.85	0.32	N.S.
Bulbus oculi		Mor	27.49	0.35		27.71	0.37	
	Axial diamater	Ak	25.73	0.32	N.S.	25.57	0.28	N.S.
		Mor	24.97	0.31		25.29	0.31	
	Weight	Ak	10.61	0.19	N.S.	10.40	0.27	N.S.
		Mor	10.38	0.25		10.08	0.33	
	Volume	Ak	10.22	0.40	N.S.	10.26	0.35	N.S.
		Mor	9.95	0.18		10.04	0.30	
	DV diamater	Ak	14.22	0.27	N.S.	14.10	0.30	N.S.
		Mor	14.85	0.23		13.63	0.30	
	ML diamater	Ak	19.73	0.31	***	19.60	0.26	N.S.
Cornea		Mor	21.35	0.24		18.79	0.22	
	Thickness (perip-	Ak	0.91	0.12	N.S.	0.91	0.01	N.S.
	hery)	Mor	0.93	0.15		0.93	0.08	
	Thickness (center)	Ak	1.28	0.02	***	1.26	0.01	*
		Mor	1.28	0.04		1.38	0.06	
	Thickness (anterior)	Ak	0.85	0.09	N.S.	0.85	0.08	*
		Mor	0.89	0.07		0.95	0.12	
Sclera	Thickness (middle)	Ak	0.96	0.03	N.S.	11.69	0.16	N.S.
		Mor	1.00	0.09		11.48	0.22	
	Thickness (poste-	Ak	1.26	0.14	**	1.30	0.12	***
	rior)	Mor	1.06	0.20		1.07	0.23	
Pupilla	DV diamater	Ak	4.11	0.14	N.S.	4.04	0.09	N.S.
		Mor	4.20	0.17		4.20	0.17	
	ML diamater	Ak	10.07	0.20	N.S.	9.9	0.19	N.S.
		Mor	10.36	0.22		10.27	0.19	
	DV diamater	Ak	11.74	0.17	N.S.	11.69	0.16	N.S.
		Mor	11.62	0.26		11.48	0.22	
	ML diamater	Ak	12.09	0.15	N.S.	12.08	0.16	N.S.
		Mor	11.76	0.22		11.76	0.21	
Lens	Thickness (perip-	Ak	4.36	0.55	**	4.24	0.49	N.S.
	hery)	Mor	4.60	0.33		4.44	0.32	
	Thickness (center)	Ak	8.51	0.18	N.S.	8.39	0.17	N.S.
	, ,	Mor	8.49	0.21		8.53	0.21	
	Weight	Ak	0.70	0.02	N.S.	0.70	0.02	N.S.
	- 0 -	Mor	0.67	0.04		0.66	0.04	
	Volume	Ak	0.60	0.02	N.S.	0.60	0.02	N.S.
		Mor	0.58	0.04	: -: -:	0.57	0.04	

(Ak: Akkaraman, Mor: Morkarman, * : P<0.05, ** : P<0.01, *** : P<0.001, N.S.: Not significant)

Table 7. Correlation analysis of morphometric data of the right bulbus oculi (* P<0.05, ** P<0.01)

	L-ML	L- Thick- ness (cen- ter)	L- Weight	L- Vo- lume	S- Thick- ness (middle)	Bo- DV	Bo-ML	Bo-Axial diama- ter	Bo- We- ight	Bo- Vo- lume	C-DV	C-ML	C- Thick- ness (cen- ter)	P-DV	P-ML
L-DV	0.937**	0.549**	0.748**	0.519**	0.308	0.630**	0.576**	0.508**	0.326*	0.451**	0.290	0.163	-0.091	0.076	0.108
L-ML		0.549**	0.774**	0.528**	0.157	0.613**	0.593**	0.510**	0.299	0.436**	0.272	0.117	-0.078	0.093	0.073
L- Thick- ness (cen- ter)			0.637**	0.303	0.242	0.533**	0.605**	0.457**	0.483**	0.577**	0.113	-0.014	-0.103	-0.122	0.086
L- Weight				0.604**	0.169	0.671**	0.668**	0.651**	0.286	0.565**	0.304	0.157	-0.244	0.245	0.122
L- Volume					0.134	0.538**	0.516**	0.393*	0.468**	0.480**	.508**	0.312	-0.401*	0.155	0.053
S- Thick- ness (middle)						0.307	0.315*	0.326*	0.239	0.230	0.262	0.375*	0.023	0.022	0.284
Bo- DV							0.859**	0.746**	0.465**	0.648**	0.235	0.189	-0.160	-0.036	-0.049
Bo-ML								0.834**	0.560**	0.773**	0.245	0.150	-0.170	0.027	0.035
Bo-Axial diamater									0.401*	0.758**	0.182	0.152	-0.187	0.105	-0.002
Bo- Weight										0.511**	0.095	0.023	-0.331*	-0.271	0.031
Bo-Volume											0.158	0.058	-0.252	-0.022	-0.140
C-DV												0.682**	-0.143	0.350*	0.393*
C-ML													-0.068	0.107	0.218
C- Thick- ness (cen- ter)														-0.083	-0.069
P- DV															0.311

Table 8. Correlation analysis of morphometric data of the left bulbus oculi (* P<0.05 ** P<0.01)

	L-ML	L- Thick- ness (cen- ter)	L- We- ight	L- Vo- lume	S- Thick- ness (middle)	Bo- DV	Bo-ML	Bo-Axial diamater	Bo- Weight	Bo- Vo- lume	C-DV	C-ML	C- Thick- ness (cen- ter)	P-DV	P-ML
L-DV	0.894**	0.674**	0.582**	0.652**	1.000**	0.504**	0.614**	0.579**	0.401*	0.561**	0.576**	0.490**	-0.134	0.142	0.257
L-ML		0.591**	0.394*	0.526**	0.894**	0.458**	0.567**	0.503**	0.419**	0.547**	0.474**	0.506**	-0.194	0.204	0.316*
L- Thick- ness (center)			0.404**	0.387*	0.674**	0.530**	0.506**	0.583**	0.387*	0.598**	0.282	0.138	0.168	-0.031	0.243
L- Weight				0.623**	0.582**	0.281	0.354*	0.476**	0.296	0.354*	0.379*	0.178	-0.020	-0.053	0.026
L- Vo- lume					0.652**	0.332*	0.437**	0.472**	0.374*	0.416**	0.467**	0.301	-0.122	-0.220	-0.001
S- Thick- ness (middle)						0.504**	0.614**	0.579**	0.401*	0.561**	0.576**	0.490**	-0.134	0.142	0.257
Bo- DV							0.717**	0.618**	0.510**	0.621**	0.127	0.343*	-0.178	0.065	-0.137
Bo-ML								0.756**	0.608**	0.799**	0.221	0.428**	-0.014	0.087	0.003
Bo-Axial diamater									0.546**	0.743**	0.322*	0.292	0.117	0.059	0.006
Bo- We- ight										0.571**	0.159	0.204	0.131	-0.044	0.137
Bo-Vo- lume											0.179	0.240	-0.071	-0.009	-0.008
C-DV												0.623**	0.064	0.113	0.376*
C-ML													-0.033	0.143	0.161
C- Thick- ness (center)														0.036	0.348*
P- DV															0.179

Histological Results

In the microscopic examination, no pathological lesion was found in the eye tissues of Akkaraman and Morkaraman sheep breeds and a normal histological appearance was observed in each sample. The eyes basically consisted of tunica fibrosa, tunica vasculosa and tunica nervosa from outside to inside.

Tunica fibrosa bulbi corneal layer consisted of corneal epithelium layer, bowman's membrane, corneal stroma and descemenet membrane and corneal endothelium (Figure 1). The tunica vasculosa bulbi was found to contain numerous iris pigments, contractor and dilator muscles, capillary arteries and neural plexuses (Figure 2).

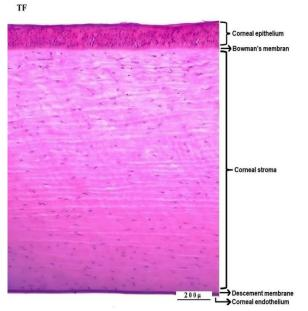

Figure 1. Structure of the tunica fibrosa (TF: Tunica fibrosa) (Male-Akkaraman/ Hematoksilen&Eozin)

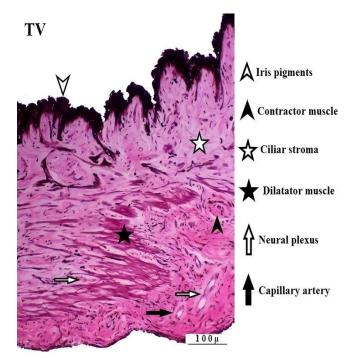

Figure 2. Structure of the tunica vasculosa (TV: Tunica vasculosa) (Male-Morkaraman/ Hematoksilen&Eozin)

Tunica nervosa, which is characterized as the retina, was seen to consist of different histologic compartments. At the outermost part of the tunica nervosa, rod and conical cells were observed side by side. Below these, a layer of outer nuclear cells was observed. Under the outer nuclear cells, the outer plexiform, also known as the outer limiting membrane, was observed. A layer of inner nuclear cells was observed under the outer plexiform. Below the outer nuclear layer, the inner plexiform, also known as the inner limiting membrane, was observed. The inner plexiform layer had an array of ganglion cells and beneath it were nerve fibers connected to the ganglion cells (Figure 3). It was determined that this multilayered structure in the tunica nervosa was the same in both breeds and there was no histological difference between the two breeds in this layer of the eye. In general, it was observed that the eye tissues of Akkaraman and Morkaraman sheep had the same histologic structure.

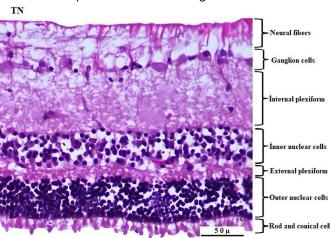

Figure 2. Structure of the tunica vasculosa (TV: Tunica vasculosa) (Male-Morkaraman/ Hematoksilen&Eozin)

DISCUSSION AND CONCLUSION

The weight of bulbus oculi was determined as in females right 10.32±0.27 g and left 10.16±0.31 g in Akkaraman sheep and 11.90±0.29 g and 11.77±0.29 g in Morkaraman sheep, respectively. These data were 10.61±0.19 g and 10.40±0.27 g for Akkaraman and 10.38±0.25 g and 10.08±0.33 g for Morkaraman males. In similar studies, it was reported that in Awassi sheep females, right 15.69±0.47 g, left 15.57±0.48 g and males 11.92±0.37 g and 12.39±0.37 g (11). In Sahel, West African dwarf and Red Sokoto goats, these data were reported as 7.43±0.87 g, 5.93±1.57 g and 6.35±0.65 g for the left bulbus oculi in males and 7.42±1.37 g, 8.00±1.19 g and 8.96±0.85 g in females, respectively. The right bulbus oculi of these goat breeds were reported as 7.27±0.73 g, 5.88±1.22 g and 6.43±0.48 g in males, 7.28±1.18 g, 7.94±0.82 g and 8.74±0.65 g in females (14). In buffaloes (15), it was expressed as 20.35±0.17 g. Demircioğlu and Yılmaz (11), the volume of bulbus oculi in Awassi sheep was reported to be 12.15-16.31 cm³ on average and there was a significant difference between the sexes for both eyes. In this study, the volume of the bulbus oculi was 10.22-9.88 cm³ in females and males, which was not statistically significant, while it was between 11.35-9.95 cm³ in Morkaraman and a significant difference was found between sexes for both eyes.

Verma et al. (15) in buffaloes, Olopade et al. (14) in three goat breeds in Nigeria, Demircioglu and Yılmaz (11) in Awassi sheep reported that the DV diameter of the bulbus oculi was smaller than the ML diameter. In this study, ML diameters of right and left bulbus oculi of Akkaraman and Morkaraman sheep were found to be longer in both sexes in accordance with the literature. It has been reported that the cornea of Marwari sheep is elliptical in shape and its horizontal diameter is larger than its vertical diameter (16). It has been reported that the mean ML diameter of the cornea for both eyes of male and female Awassi sheep is between 24.09-21.99 mm and the mean DV diameter is between 16.87-18.66 mm (11). The mean value of ML diameter of cornea in Akkaraman sheep was 20.27 mm and DV diameter was 14.08 mm (12). In this study, the ML diameter of the cornea was found to be longer than the DV diameter in both sexes and both eyes of Akkaraman and Morkaraman sheep and it was observed that the cornea had an elliptical shape in these species in accordance with the literature.

In Marwari sheep, the mean value of corneal thickness was reported to be 0.85±0.03 mm on both sides, 0.91±0.04 in the center and 0.79±0.02 mm in the periphery (16). In Akkaraman sheep, corneal thickness in females was reported to be 0.73±0.09 mm in the periphery and 0.61±0.08 mm in the center, while in males these values were 0.87±0.03 mm and 0.83±0.05 mm, respectively (12). In this study, it was determined that the cornea was thicker in the center in both eyes and both sexes in Akkaraman and Morkaraman sheep in accordance with the data of Barhaiya et al. (16). Dalga et al. (17) reported pupil DV and ML diameters of Morkaraman sheep as 6.07±0.66 mm and 11.39±0.37 mm in females and 5.50±1.32 mm and 11.50±0.62 mm in males, respectively. In the same study, in Norduz sheep, pupil DV and ML diameters were reported as 3.17±0.30 mm and 4.45±1.00 mm in females and 10.34±0.45 mm and 10.97±0.88 mm in males, respectively. Abuagla et al. (18) reported that pupil diameter in camels was 2.08±0.23 cm left and 2.04±2.1 cm right. In this study, it was determined that the ML diameter of the pupil was larger than the DV diameter in both sexes and both eyes of Akkaraman and Morkaraman sheep.

The average lens thickness reported in Barbary sheep is $9.04\pm0.33~\text{mm}$ (19), in buffaloes it is $8.67\pm0.15~\text{mm}$ (15), in Awassi sheep it is $8.87\pm21~\text{mm}$ on the right and $9.26\pm0.16~\text{mm}$ on the left in males (11), and Dalga et al. (17) reported $7.09\pm0.24~\text{mm}$ in females and $8.42\pm0.63~\text{mm}$ in males in Morkaraman sheep, and $5.08\pm0.87~\text{mm}$ and $5.57\pm0.81~\text{mm}$ in Norduz sheep, respectively. In this study, the thickness at the center of the lens was $8.51\pm0.18~\text{mm}$ on the right and $8.39\pm0.17~\text{mm}$ on the left in males and $8.45\pm0.21~\text{mm}$ and $8.27\pm0.22~\text{mm}$ in females in Akkaraman sheep, in morkaraman sheep, right $8.49\pm0.21~\text{mm}$ and left $8.53\pm0.21~\text{mm}$ in males and $9.03\pm0.08~\text{mm}$ and $9.02\pm0.16~\text{mm}$ in females, respectively.

While the thickest part of the sclera is the region where the plexus venosus is located in cats and dogs, it was reported to be polus posterior in equus and ruminates. In this study, the thickest part of the sclera in both sexes was found to be polus posterior in the thickness measurements made from the anterior - middle and posterior parts of the sclera in Akkaraman and Morkaraman sheep.

It is thought that knowing the anatomical characteristics of Akkaraman and Morkaraman sheep, which constitute an important part of sheep breeds in Turkey, will contribute to different branches of science. In the study, it was observed that significant differences according to sex were less in Akkarman sheep but more in Morkaraman sheep. In this study in which two breeds were compared, it is noteworthy that the differences in females were higher according to sex.

The use of animal models in scientific research is an important step for both animal and human health. When some studies are examined, it is seen that there are many similarities between humans and sheep in terms of bone ratio, size and microstructure. Therefore, sheep bones are the most suitable animal models preferred in various biomedical research fields (20-23). A recent comprehensive literature review described various animal models for implant biomaterial research (24). Additionally, Sakarya et al. (25) stated in their research where they applied an eye autotransplantation model in sheep that a complete postoperative vascularization was formed. It is thought that determining the sexual dimorphism and symmetrical variations of bulbus oculi will contribute to both veterinary ophthalmology and human ophthalmology where sheep are preferred as model animals.

CONFLICTS OF INTEREST

The author declares that the research was conducted in the absence of any commercial or financial relationships that could be construed as a potential conflict of interest.

REFERENCES

- Guyton DL. (1989). Sights and Sounds in Ophthalmology. Ocular Motility and Binocular Vision. 6th ed. Mosby Co. Louis, Missouri, US.
- Akın F, Samsar E. (2005). Göz Hastalıkları. Medipres Yayıncılık, Ankara, Türkiye.
- Dyce KM, Sack WO, Wensing CJG. (2016). Textbook of Veterinary Anatomy. 4th ed. Elsevier Science, Missouri, US.
- 4. Serbest A. (2010). Evcil Memeli ve Kanatlı Hayvanların Duyu Organları Anatomisi, Uludağ Üniversitesi Veteriner Fakültesi Yayınları, Yayın No: 2010-3, Bursa, Türkiye.
- 5. Prince JH, Diesem CD, Eglitis I, Ruskell GL. (1960). Anatomy and Histology of the Eye and Orbit in Domestic Animals. Thomas Publisher, Springfield, US.
- Kirk NG. (2003). Veterinary Ophthalmology. 4th ed., Blackwell Publishion, John Wiley & Sons, New York, USA.
- 7. Dursun N. (2008). Veteriner Anatomi III. Medisan Yayınevi, Ankara, Türkiye.
- König HE, Liebich HG (Ed), Kürtül İ, Türkmenoğlu İ (Çeviri Editörleri) (2015). Veteriner Anatomi (Evcil Memeli Hayvanlar). 6. Baskı, Medipres, Malatya, Türkiye.
- 9. O'dwyer PA, Akova YA. (2015). Temel Göz Hastalıkları. 3rh ed. Güneş tıp Evi, Ankara.
- 10. Akçapınar H, Aydın İ. (1984). Morkaraman Kuzularının Erzurum'da Özel Bir İşletmede Yarı Entansif Şartlarda Büyüme ve Yaşama Gücü. Atatürk University J Vet Sci. 31(1): 128-136.

Aksunger Karaavcı ve ark., Dicle Üniv Vet Fak Derg 2024;17(1):46-56

- Demircioğlu İ, Yılmaz B. (2019). Morphometric Investigation of Bulbus Oculi of Awassi Sheep (Ovis aries). Dicle Üniv Vet Fak Derg. 12(2): 108-111.
- 12. Okşar D, Orhan İ, Alan A, Köse F, Düzler A. (2021). Anatomical Study of Bulbus Oculi in Akkaraman Sheep. Erciyes Üniv Vet Fak Derg. 18(3): 145-151.
- Nomina Anatomica Veterinaria. (2017). International Committee on Veterinary Gross Anatomical Nomenclature (ICVGAN), Published by the Editorial Committee, Hannover.
- Olopade JO, Kwari HD, Agbashe IO, Onwuka SK. (2005). Morphometric Study of the Eyeball of Three Breeds of Goats in Nigeria. Int J Morphol. 23(4): 377-380.
- 15. Verma A, Pathak A, Farooqui MM, Prakash A, Kumar P. (2016). Gross and Morphometrical Observations of Eyeball in Buffalo Calf (Bubalus bubalus). Ruminant Sci. 5(2): 169-172.
- Barhaiya RK, Malsawmkima, Vyas YL, Bhayani. (2015). Gross Anatomical, Histomorphological and Biometrical Study of the Cornea in Adult Marwari Goat (Capra hircus). Indian J Vet Anat. 27: 24-6.
- Dalga S, Aksu SI, Aslan K, Deprem T, Uğran R. (2022). Anatomical and Histological Structures of Eye and Lacrimal Gland in Norduz and Morkaraman Sheep. Turkish J. Vet Anim Sci 46(2): 336-346.
- Abuagla IA, Ali HA, Ibrahim ZH. (2016). An Anatomical Study On the Eye of the One-Humped Camel (Camelus Dromedarius). IJVS. 5(3): 137-141.
- 19. Fornazari GA, Montiani-Ferreira F, de Barros Filho IR, Somma AT, Somma B. (2016). The Eye of the Barbary Sheep or Aoudad (Ammotragus lervia): Reference Values for Selected Ophthalmic Diagnostic Tests, Morphologic and Biometric Observations. Open Vet J. 6(2): 102-113.

Comparative Investigation of Bulbus Oculi'in Akkaraman and Morkaraman Sheep

- Shea JE, Hallows RK, Ricks S, Bloebaum RD. (2002). Microvascularization of the Hypermineralized Calcified Fibrocartilage and Cortical Bone in the Sheep Proximal Femur. Anat Rec. 268(4): 365-370.
- 21. Turner AS. (2002). The Sheep as a Model for Osteoporosis in Humans. Vet J. 163: 232-239.
- 22. Lill CA, Hesseln J, Schlegel U, et al. (2003). Biomechanical Evaluation of Healing in a Noncritical Defect in a Large Animal Model of Osteoporosis. J Orthop Res. 21: 836-842.
- 23. Hettwer W, Horstmann PF, Bischoff S, et al. (2019). Establishment and Effects of Allograft and Synthetic Bone Graft Substitute Treatment of a Critical Size Metaphyseal Bone Defect Model in the Sheep Femur. APMIS. 127(2): 53-63.
- 24. Pearce AI, Richards RG, Milz S, Schneider E, Pearce SG. (2007). Animal Models for Implant Biomaterial Research in Bone: a Review. Cell Mater. 13: 1–10.
- 25. Sakarya AH, Uyanik O, Karabagli M, Karaaltin MV. (2023). A Sheep Whole-eye Autotransplantation Model. Turk J Plast Surg. 31(4): 117-122.

[™] Corresponding Author:

Funda AKSÜNGER KARAAVCI Bingol University, Faculty of Veterinary Medicine, Department of Anatomy, Bingol, TÜRKİYE E-posta: fakaraavci@bingol.edu.tr