# OLGU SUNUMU / CASE REPORT

# Osteochondroma: An Unusual Cause of Stenosing Tenosynovitis of Peroneus Longus Tendon Associated With Os Peroneum

OSTEOKONDROM: OS PERONEUMUN EŞLİK ETTİĞİ NADİR STENOZAN PERONEUS LONGUS TENOSİNOVİT

Mahmut UĞURLU, MD,<sup>a</sup> Ismail DEMİRKALE, MD,<sup>b</sup> Murat BOZKURT, MD,<sup>c</sup> Metin DOĞAN, MD.<sup>a</sup> Nihat TOSUN, MD<sup>d</sup>

. Abstract \_

There are few reports interested on osteochondromas associated with stenosing tenosynovitis of peroneal tendons in the literature. Peroneal tendon problems associated with sesamoid bone called os peroneum are one of the causes of the lateral ankle pain. We report a young girl complaining from lateral foot pain who had tenosynovitis of the peroneal tendons due to osteochondroma of the peroneal tubercule associated with bilateral os peroneum

Key Words: Os perineum, osteochondroma, tenosynovitis

Turkish Medical Journal 2007, 1:96-99

\_ Özet

Peroneal tüberkülün osteokondromunun eşlik ettiği peroneal tendonların tenosinoviti ile ilgili az sayıda literatür mevcuttur. Peroneal tendon patolojileri ile birlikte sesamoid bir kemik olan os perineum lateral ayak ağrısına yol açabilmektedir. Lateral ayak ağrısın bulunan genç kız hastada bilateral os perineum ile birlikte tibial tüberkül osteokondromuna bağlı tenosinovit olgusu sunulmuştur.

Anahtar Kelimeler: Os perineum, osteokondrom, tenosinovit

steochondroma is the most common benign bone and cartilage tumor which is usually congenital and treatment of them is mostly observation.<sup>1</sup> Problems concerning the peroneus longus tendon frequently due to tenosynovitis or subluxation of the tendon.<sup>2-4</sup> Configuration and size of the peroneal tubercule is also important in peroneus tendon pathologies.<sup>5</sup> Peroneal tubercule osteochondromas can cause stenosing tenosynovitis and lateral sided ankle pain.<sup>6</sup> Os peroneum associated with tendon pathologies may also be a cause of lateral ankle pain.<sup>7</sup>

Yazışma Adresi/Correspondence: Dr. Mahmut UĞURLU,MD Atatürk Traning and Research Hospital 4<sup>th</sup> Orthopaedics and Traumatology Clinic, ANKARA drugurlu@vahoo.com

Copyright © 2007 by Türk Tıp Dergisi

This is the reported first case that exhibiting bilateral stenosing tenosynovitis associated with osteochondroma of calcaneus in a young girl with bilateral os peroneums.

## Case Report

A twenty-three years old girl who was complaining about bilateral foot pain was admitted to our hospital whose occupation is receptionist. This problem was first occured 5 weeks ago on the left side. Because of refraining the problematic side she had overused the healthy side and for this REThereupon pain was occurred bilaterally and prevented her duty.

Her main complaint was lateral foot pain increasing day by day especially during gait. The protuberances over the peroneal tubercles were

<sup>&</sup>lt;sup>a</sup>4th Orthopaedics and Traumatology Clinic, <sup>d</sup>1st Orthopaedics and Traumatology Clinic, Atatürk Research and Education Hospital, TR-06800 <sup>c</sup>Siirt State Hospital, Orthopaedics Clinic, TR-6100, SİİRT

b3rd Orthopaedics and Traumatology Clinic, Diskapi Yildirim Beyazid Research and Education Hospital, TR-06100, ANKARA, TURKEY

told to be grown up (Figure 1a,1b). The patient walked on the medial side of the foot because of pain. Although there was no history of trauma the patient had repetitive bilateral ankle sprains.

The prominences over the peroneal tubercles were painful and there were minimal tenderness by palpation. Although the strength test of peroneal muscles revealed normal findings; both subtalar and tibiotalar joint movements were restricted. The inversion manipulation of the tibotalar joint increased the pain.

Both plain radiographs and computerized tomography demonstrated marked hypertrophy of the peroneal tubercle (Figure 2a, 2b). A diagnosis of stenosing tenosynovitis of peroneal tendon associated with os peroneum and calcaneal osteochondroma was stated.

A surgical resection under spinal anesthesia was performed. Using an incision over the prominence the sheath of the peroneus longus tendon was exposed. The cartilaginous bony mass was exposed. The cartilaginous bony mass existed behind the sheat moreover enveloping it (Figure 3). The peroneus brevis tendon was intact and there was no evidence of peroneal tendon subluxation. The sheat of peroneus longus tendon was hypertrophied. With a little piece of sheat The mass was resected along with a piece of sheat by an osteo-

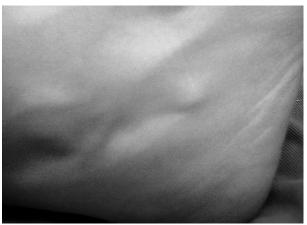

Figure 1a, 1b. The protuberances over the peroneal tkubercles.

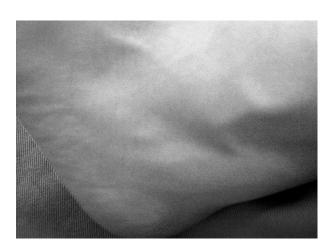

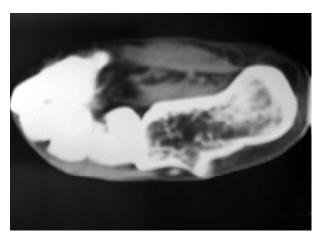

Figure 2a, 2b. CT images of protuberant peroneal tubercle.

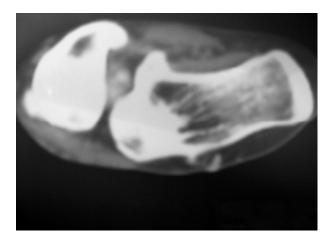

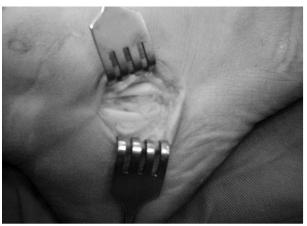

Figure 3. Intraoperative image of cartilaginous bony mass.

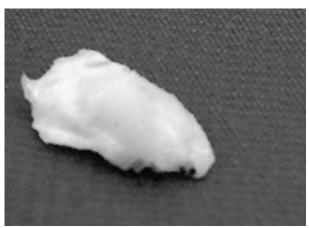

Figure 4. Excision material.

tome (Figure 4). Afterwards the sheat was sutured to the calcaneus primarily. The resected material was sent to the pathology laboratory for further examination. The pathologic diagnosis was notified as Stage I osteochondroma of calcaneus without malignant degeneration.

## Discussion

Osteochondroma is the most common benign bone and cartilage tumor which is usually congenital and treatment of them is mostly follow up. It is a cartilage-capped bony projection on the external surface of a bone. Because of trauma or perichondrial ring deficiency or an idiopathic cause a metaplastic cartilage is pretend to extend from the bone surface and form osteochondromas Although fewer then 1% malignant degeneration into secondary chondrosarcoma these cases have to be closely followed. The cartilage of the cap must be entirely excised to prevent the recurrence. Surgical excision is effective.

The peroneus longus muscle originates from the head of the fibula and the lateral condyle of the tibia. After passing inferior to the peroneal tubercle at the level of calcaneo-cuboid joint it turns to the direction of cuboid and inserts into the lateral aspect of the first metatarsal and medial cuneiform. The tendon averts the foot and plantar flexes the ankle. As far as to the distal tip of the fibula the peroneal tendons share the common sheat. Prob-

lems concerning the peroneus longus tendon frequently due to tenosynovitis or subluxation of the tendons

Even if the cause of stenosing tenosynovitis in this case was calcaneal osteochondroma, bilateral os peroneum was also diagnosed. Os peroneum is a sesamoid bone which is seen within the tendon of peroneus longus muscle. It is commonly partite. Fracture or displacement after this tendon rupture may be seen. Os peroneum fragment separation of 6 mm or more suggests os peroneum fracture and associated full-thickness peroneus longus tendon tear.<sup>10</sup>

Hypertrophy of the tubercule can cause stenosing tenosynovitis and impingment of peroneal tendons. <sup>2,3,4,7,11</sup> Configuration and size of the peroneal tubercule is also important in peroneus tendon pathologies and can be classified.<sup>5</sup>

There are few reports interested on osteochondromas associated with stenosing tenosynovitis of peroneal tendons in the literature. This is the first report that is exhibiting bilateral stenosing tenosynovitis associated with osteochondroma of calcaneus in a young girl with bilateral os peroneums.

The cause of stenosing tenosynovitis was entrapment of both sheat and tendon of peroneus longus because of underlying an osteochondroma. This sesamoid was found adjacent to the tumor that rousing the tenosynovitis caused by the osteochon-

droma. The symptoms were recovered after the operation.

Peroneal tendon problems associated with sesamoid bone called os peroneum are one of the causes of the lateral ankle pain. This clinical problem can be evaluated like medial ankle pain associated posterior tibial tendon problems related to os naviculare externa. Expanded clinical and anatomical studies of the peroneal tendon and bone of the lateral ankle will be enlightening for different causes of the chronic lateral ankle pain

### REFERENCES.

- Nakanishi H, Araki N, Mukai K, Ohno H, Matsui Y, Hosva T. Soft tissue osteocondroma in the calcaneal pad: A case report. J Foot Ankle Surg 2001;40:396-400.
- Bruce WD, Christofersen MR, Phillips DL. Stenosing tenosynovitis and impingment of the peroneal tendons associated with hypertrophy of the peroneal tubercule Foot Ankle Int 1999:20:464-7.
- Taki K, Yamazaki S, Majima T, Ohura H, Minami A. Bilateral stenosing tenosynovitis of the peroneus longus tendon associated with hypertrophied peroneal tubercle in a junior soccer player: A case report. Foot Ankle Int 2007;28:129-32.

- 4. Trevino S, Gould N, Korson R. Surgical treatment of stenosing tenosynovitis at the ankle. Foot Ankle, 1981;2:37-45.
- Hyer CF, Dawson JM, Philbin TM, Berlet GC, Lee TH: The peroneal tubercule: Description, classification, and relevance to peroneus longus tendon pathology. Foot Ankle Int 2005;26:947-50.
- Martin MA, Garcia L, Hijazi H, Sanchez MM. Osteochondroma of the peroneal tubercule A report of two cases. Int orthop 1995;19:405-7.
- 7. Pierson JL,Inglis AE. Stenosing tenosynovitis of the peroneus longus tendon associated with hypertrophy of the peroneal tubercle and an os peroneum. J Bone Joint Surg, 1992;74-A:440-2.
- Porter DE, Simpson AM. The neoplastic pathogenesis of solitary and multiple osteochondromas. J Pathol 1999;188:119-25.
- Bates DL, Osborne WM. Post-traumatic osteochondroma of the calcaneus. J Am Podiatr Med Assoc 1990;80:606-7.
- Brigido MK Fessell DP, Jacobson JA, Widman, DS,Craig JG, Jamadar JG, van Holsbeeck MT. Radiography and US of Os Peroneum Fractures and Associated Peroneal Tendon Injuries: Initial Experience. Radiology 2005;237:235-41.
- 11. Burman M. Stenosing tendovaginitis of the foot and ankle; studies with special reference to the stenosing tendovaginitis of the peroneal tendons of the peroneal tubercle. AMA Arch Surg 1953;67:686-98.