

TURKISH JOURNAL OF VETERINARY RESEARCH TJVR 2018;2(1):33-35

Published online at www.dergipark.gov.tr/tjvr

Case Report



Squamous Cell Carcinoma At The Tongue of a Cat

Mehmet Kazim Borku1Kadir Sevim1Erfaneh Pirpanahi2

Pinar Can² Ekrem Cagatay Colakoglu¹

¹Ankara University, Faculty of Veterinary Medicine, Department of Internal Medicine, Ankara, Turkey

²Ankara University, Faculty of Veterinary Medicine, Department of Surgery, Ankara, Turkey

Received: 18.12.2017 Accepted: 24.03.2018

ABSTRACT

Squamous cell carcinomas are malign tumors composed of squamous epithelium of skin and mucous membranes and showing squamous differentiation. A male, 11-year-old Chinchilla race cat was brought to Ankara University, Veterinary Faculty, Veterinary Hospital, Department of Internal Diseases with complaints of anorexia, weakness, dysphagia, fatigue and difficulty in swallowing solid food. Metronidazole (15 mg/kg, iv), amoxicillin-clavulanic acid (25 mg/kg, sc) and fluid treatment were administered to the patient, respectively. As a predisposing factor in the development of oral squamous cell carcinoma in cats, exposure to cigarette smoke, the use of flea collar, and especially nutrition with tuna fish- containing ingredients are mentioned.

Keywords: Carsinoma, cat

INTRODUCTION

Squamous cell carcinomas are malign tumors composed of squamous epithelium of skin and mucous membranes and showing squamous differentiation (Erer, 2000; Jubb, 1991). These tumors constitute 60-70% of malignant tumors in the cats (Stebbins et al., 1989). Locally invasive squamous cell carcinomas are reported to be located in sublingual/lingual region, maxillary, mandibular, cheek mucosa, lip or caudal pharyngeal regions in cats (Hayes et al., 2007). Although it is thought to have low metastatic characteristics for many years, a study reported that metastasis at the rate of 35.7% was found in mandibular lymph nodules (Gendler et al., 2010).

Environmental factors that predispose to the development of oral squamous cell carcinoma in cats are defined as exposure to cigarette smoke (Snyder et al., 2004), the use of flea collar (Bertone et al., 2003) and nutrition with tuna fish-containing ingredients

(Bertone et al., 2003). The deterioration of epidermal growth factor receptors in cells (Takeuchi and Ito, 2010) and the increase in the production of cyclooxygenase-1 (COX-1) (Hayes et al., 2006) endogenously predispose to tumor growth.

CASE

A male, 11-year-old Chinchilla race cat was brought to Ankara University, Veterinary Faculty, Veterinary Hospital, Department of Internal Diseases with complaints of anorexia, weakness, dysphagia, fatigue and difficulty in swallowing solid food. At the physical examination, it was determined that the tongue was deviated to the left side and kept in the same position continuously, and the right side of the tongue was thickened. Neurological examination

showed no abnormality. Urea (78.9 mg/dL), creatinine (1.92 mg/dL) CK increases (315.1 U/L) comorbid with

lymphopenia (0.8 109/mL) were detected in the patient.

Metronidazole (15 mg/kg, iv), amoxicillin-clavulanic acid (25 mg/kg, sc) and fluid treatment were administered to the patient, respectively. At general anesthesia, a biopsy was taken from the bulk at the root of the tongue with fine needle biopsy. The diagnosis of squamous cell carcinoma including epithelial cell layers in the pleomorphic structure in histopathologic sections; hyperchromatic, irregularly restricted, with large diameter, centrally located nuclei and eosinophilic cytoplasm was confirmed. After the biopsy, the patient died within approximately 2 weeks.

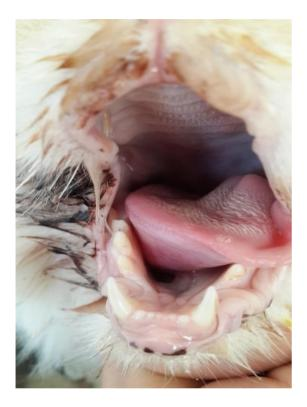

Figure 1 Tongue was positioned on the left side

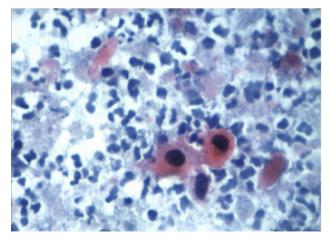

Figure 2 Histopathologically squamous cell carcinoma

DISCUSSION

As a predisposing factor in the development of oral squamous cell carcinoma in cats, exposure to cigarette smoke, the use of flea collar, and especially nutrition with tuna fish- containing ingredients are mentioned. Considering that this cat is constantly fed with canned foods and exposed to intense cigarette smoke, the effect of these factors on the development of squamous cell carcinoma at the tongue at cats should be taken into consideration.

Conflict of Interest: No conflict of interest was declared by the authors.

Financial Disclosure: The authors declared that this study has received no financial support.

REFERENCES

- Beam SL, Rassnick KM, Moore AS, McDonough SP. An immunohistochemical study of cyclooxygenase-2 expression in various feline neoplasms. Veterinary Pathology 2003; 40:496- 500.
- Bertone ER, Snyder LA, Moore AS. Environmental and Lifestyle Risk Factors for Oral Squamous Cell Carcinoma in Domestic Cats. Journal of Veterinary Internal Medicine 2003; 17, 557-562.
- Erer H. Veteriner Onkoloji 2000; 3.
- Fox LE, Rosenthal RC, King RR, Levine PB, Vail DM, Helfand SC, MacEwen EG, Perez- Soler R, Calderwood-Mays M, Kurzman ID. Use of cisbis-neodecanoato-trans-R,R-1, 2diaminocyclohexane platinum (II), a liposomal cisplatin analogue, in cats with oral squamous cell carcinoma. American Journal of Veterinary Research 2000; 61, 791-795.
- Gendler A, Lewis JR, Reetz JA, Schwarz T. Computed tomographic features of oral squamous cell carcinoma in cats: 18 cases (2002-2008). Journal of the American Veterinary Medical Association 2010; 236, 319-325.
- Hayes A, Scase T, Miller J, Murphy S, Sparkes A, Adams V. COX-1 and COX-2 Expression in Feline Oral Squamous Cell Carcinoma. Journal of Comparative Pathology 2006; 135, 93-99.

Borku et al.

- Hayes AM, Adams VJ, Scase TJ, Murphy S. Survival of 54 cats with oral squamous cell carcinoma in United Kingdom general practice: Paper. Journal of Small Animal Practice 2007; 48, 394-399.
- Hutson CA, Willauer CC, Walder EJ, Stone JL, Klein MK. Treatment of mandibular squamous cell carcinoma in cats by use of mandibulectomy and radiotherapy: seven cases (1987-1989). Journal of the American Veterinary Medical Association 1992; 201, 777-781.
- Jubb KVF KP, Palmer N. Pathology of Domestic Animals. 1991; Vol 1, 339-367.
- Leibman NF, Larson VF, Ogilvie GK Oral squamous cell carcinoma in cats. Handbook of Small Animal Gastroenterology 2003;380-382.
- Snyder LA, Bertone ER, Jakowski RM, Dooner MS, Jennings-Ritchie J, Moore AS. p53 expression and environmental tobacco smoke exposure in feline oral squamous cell carcinoma. Veterinary Pathology 2004; 41, 209-214.
- Stebbins KE, Morse CC, Goldschmidt MH Feline Oral Neoplasia: A Ten-Year Survey.

Veterinary Pathology 1989; 26, 121-128.

- Takeuchi K, Ito F. EGF receptor in relation to tumor development: Molecular basis of responsiveness of cancer cells to EGFRtargeting tyrosine kinase inhibitors. FEBS Journal 2010; 277, 316-326.
- Thrall DE, LaRue SM. Palliative radiation therapy. Seminars in veterinary medicine and surgery (small animal) 1995; 10, 205-208.
- Tiwari M. Primary intraosseous carcinoma of the mandible: A case report with literature r eview. Journal of Oral and Maxillofacial Pathology 2011; 15, 205-210.