

Prognostic significance of Wilms Tumor 1 (WT1) protein expression in breast cancer

Meme kanserinde Wilms Tümör 1 (WT1) protein ekspresyonunun prognostik önemi

Celaletdin Camcı¹, Mehmet Emin Kalender¹, Semra Paydaş², Alper Sevinç¹, Suzan Zorludemir³, Ali Suner¹

¹University of Gaziantep, Faculty of Medicine, Department of Medical Oncology, Gaziantep

²Çukurova University, Faculty of Medicine, Department of Medical Oncology, Adana

³Çukurova University, Faculty of Medicine, Department of Pathology, Adana

Abstract

Breast cancer is the most common cancer among women all over the world. Since the clinical outcome of breast cancer may differ among some women who have the same clinicopathological stage, researchers focused on additional prognostic parameters to predict the tumor behavior. The aim of this study was to investigate the prognostic value of Wilms Tumor 1 (WT1) expression in tumor tissues and to compare it with known prognostic variables in patients with breast cancer. In patients with breast cancer, we investigated the relationship between (WT1) protein expression in tumor and surrounding tissues and prognostic variables including age, pathologic type, axillary node involvement, estrogen receptor (ER) status, menopausal status, stage (TNM), tumor grade and treatment. Borderline significance was detected between WT1 monoclonal antibody (mAb) staining and premenopausal state ($p=0.051$). Additionally, surrounding tissue staining showed significant correlations with grade ($p=0.045$), stage ($p=0.026$), lymph node status ($p=0.026$), and axillary involvement ($p=0.02$), respectively. No correlation was demonstrated between relapse free survival, relapse sites and WT1 mAb staining of tumor and surrounding tissues ($p=0.36$). WT1 mAb staining was demonstrated in human breast cancer tissues, and in this study we have used monoclonal antibody against WT1 on paraffin-embedded tissue samples. The results indicate that WT1 expression by tumor is more evident in premenopausal state rather than postmenopausal period. To confirm the results, we need large scale studies on WT1 expression in breast cancer.

Keywords: Breast cancer; immunohistochemistry; prognosis; premenopausal; WT1

Özet

Meme kanseri tüm dünyada kadınlarda görülen en sık kanser tipidir. Aynı klinikopatolojik evredeki kadınlarda meme kanserinin klinik seyri farklı olabilir, bu yüzden araştırmacılar tümör davranışını tahmin edebilmek için ek prognostik parametrelere odaklanmışlardır. Bu çalışmanın amacı, meme kanseri hastalarında tümör dokusunda Wilms Tümör 1 (WT1) ekspresyonunun prognostik önemi ve bunun bilinen prognostik değişkenlerle karşılaştırılmasıdır. Meme kanserli hastalarda, tümör ve tümör dokusu çevresindeki dokularda WT1 protein ekspresyonu ile prognostik faktörlerden yaş, patolojik tip, aksiller lenf nodu tutulumu, östrojen reseptör (ER) durumu, menopoz durumu, evre (TNM), tümör gradı ve tedavi arasındaki ilişki araştırıldı. WT1 monoklonal antikor (mAb) ile premenopozal durum arasında orta derecede bir ilişki saptandı ($p=0.051$). Ek olarak, tümör çevresindeki doku ile tümör gradı ($p=0.045$), evre ($p=0.026$), lenf nodu ($p=0.026$) ve aksiller tutulum ($p=0.02$) arasında anlamlı ilişki saptandı. Nüksüz sağkalım, nüks bölgeleri ile tümör dokusu ve tümör çevresi dokudaki WT1 mAb arasında anlamlı ilişki gözlenmedi ($p=0.36$). İnsan meme kanseri dokularında WT1 mAb gösterilmiştir ve bu çalışmada parafindeki doku örneklerine karşı monoklonal antikorlar kullanıldı. Bu sonuçlar premenopozal dönemde tümör dokusunda WT1 ekspresyonunun postmenopozal döneme göre daha fazla olduğunu göstermektedir. Bu sonuçların teyid edilmesi için meme kanserinde WT1 ekspresyonu için daha büyük çalışmalara ihtiyaç vardır.

Anahtar kelimeler: Meme kanseri; immunohistokimya; prognoz; premenopoz; WT1

Introduction

Breast cancer is the most common cancer among women all over the world. Despite the improvements in diagnosis and therapy, breast cancer has still high morbidity and mortality rates. Since the clinical outcome of breast cancer may differ among some women who have the same clinicopathological stage, researchers focused on additional prognostic parameters to predict the tumor behavior. As cure is not possible in patients with advanced stage or relapsed disease after primary therapy, and only palliation can be achieved with chemoradiotherapy and/or other treatment modalities, the most important point is to predict the patients who will benefit from adjuvant chemo and/or radiotherapy, especially in the early stage.

Wilms tumor 1 (WT1) gene was originally isolated as a tumor suppressor gene. The expression of WT1 is

limited to kidney, testis, ovary, hematopoietic and myoepithelial progenitor cells in postnatal life and WT1 is overexpressed in approximately 90% of breast cancers (1). The aim of this study was to investigate the prognostic value of WT1 gene expression in tumor tissues and to compare it with known prognostic variables in patients with breast cancer.

Material and Methods

Sixty-six biopsy samples of breast cancer were included in this study. Parameters including age, histopathologic type, axillary node involvement, estrogen receptor (ER) status, menopausal status, stage (TNM) and therapy were recorded.

Tumor tissue samples were stained with hematoxyline and eosin for routine histopathological evaluation and grading. Microscopic grading of the tumor was made with Notthgan modification of Bloom-Richardson, and ABC method was used for immunohistochemical

İletişim/Correspondence to: Mehmet Emin Kalender, University of Gaziantep, Faculty of Medicine, Department of Medical Oncology, Gaziantep, TURKEY
Tel: +90 342 4720711 kalender@gantep.edu.tr

Received: 20.04.2011 **Accepted:** 26.04.2011
Geliş Tarihi: 20.04.2011 **Kabul Tarihi:** 26.04.2011

DOI: 10.5455/GMJ-30-2011-34
www.gantep.edu.tr/~tipdergi
ISSN 1300-0888

evaluation. Monoclonal mouse anti-human estrogen receptor kit (DAKO code # 7047; 1:50 dilution) was used for estrogen receptor analysis. Higher than 10% staining was accepted as positive for ER status. WT (F-6) mouse monoclonal antibody kit (Santa Cruz Biotechnology cat # sc-7385; 1:200 dilution) for WT1 was used to determine the WT1 protein expression. Staining was classified as 1+ to 3+ by the experienced pathologist (SZ). Fetal kidney tissue was used as a positive control for WT1 monoclonal antibody (mAb).

Statistical analysis was done by SPSS for Windows version 11.0. Correlations between clinical parameters and WT1 staining were tested with Chi-square and Fisher's exact tests, Mann-Whitney U and Kruskal-Wallis tests.

Results

Demographical, clinical and pathological parameters of patients were illustrated in Tables 1 and 2. WT1 mAb staining was shown in Figure 1.

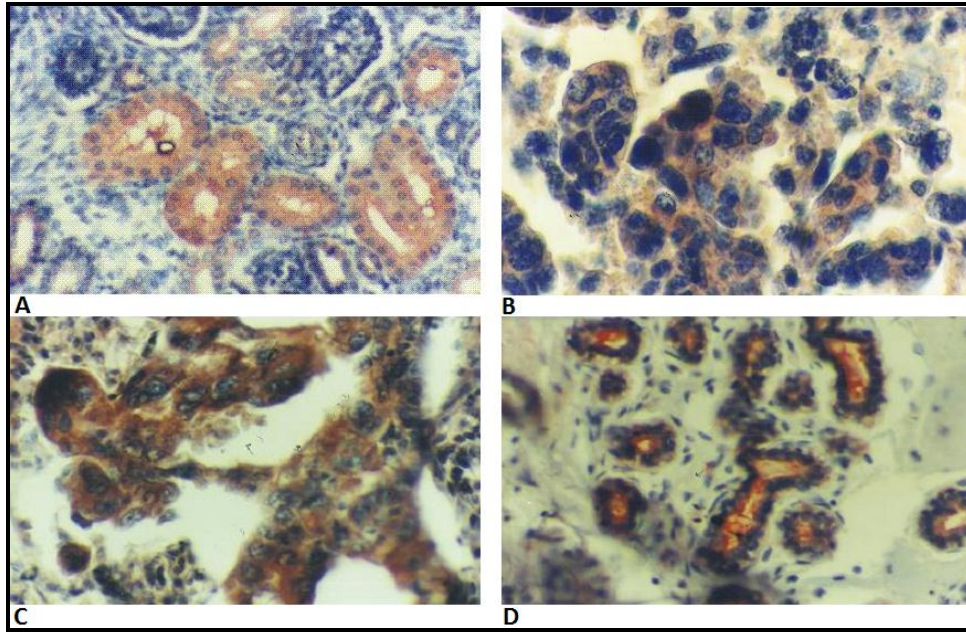

Figure 1. WT1 monoclonal antibody staining in fetal kidney (x100) (A), WT1 monoclonal antibody staining sparse cytoplasmic staining (x400) (B), WT1 monoclonal antibody staining dense cytoplasmic staining (x400) (C), WT1 monoclonal antibody staining in surrounding normal appearing tissue (x400) (D).

Table 1. Demographic and clinical features of the patients

Features	Number of patients	Mean±SD	(min-max)
Age	66	47.03±11.23	(25-85)
Premenopausal	41	40.12±5.42	(25-50)
Postmenopausal	25	58.36±8.79	(45-85)
Adjuvant therapy			
CMF±T	38		
CAF/CEF	16		
ADR/Epi+CMFx6	7		
Docetaxel+ADR	1		
AC	1		
Tamoxifen	3		
Relapse	11		
Bone	10		
Liver	2		
Pleura	2		
Soft tissue	2		
Contra lateral breast	2		

Abbreviations: CMF±T:Cyclophosphamide+Methotrexate+Fluorouracil±Tamoxifen; CAF/CEF:Cyclophosphamide+Adriamycin/Epirubicin+Fluorouracil; ADR/Epi+CMFx6:Adriamycin/Epirubicin+6 courses of CMF; AC:Adriamycin+Cyclophosphamide for four courses.

Table 2 Pathologic features of the patients

Features	No of patients	Premenapousal
Histopathology		
	Infiltrative ductal	55
	Infiltrative lobular	11
ER		
	Positive	33
	Negative	33
TNM staging		
	Stage I	11
	Stage II	34
	Stage III	17
	Stage IV	4
Tumor		
	T _x	1
	T _{is}	1
	T ₁	16
	T ₂	31
	T ₃	10
	T ₄	7
Node		
	N _x	1
	N ₀	27
	N ₁	28
	N ₂	10
Axillary node involvement		
	<4	18
	≥4	18
Grade		
	I	7
	II	42
	III	17

Table 3. WT1 mAb staining of tumor and surrounding normal appearing tissue

	WT1 at tumor	WT1 at surrounding tissue*
Nostaining	34 (51.5%)	24 (36.4%)
(+)Staining	21 (31.8%)	22 (33.6%)
(++)Staining	10 (15.2%)	-
(+++Staining	1 (1.5%)	-

*In 20 samples there was no surrounding normal appearing tissue.

WT1 monoclonal antibody staining in fetal kidney has been shown in Figure 1A. Both sparse and intense cytoplasmic (without nuclear) staining were detected in tumor samples (Figures 1B and 1C). Intense cytoplasmic and nuclear staining were detected at the surrounding normal appearing tissue (Figure 1D). All samples were

re-evaluated and graded and results were illustrated in Table 3.

Correlation between clinicopathological features and WT1 mAb staining were calculated with Chi-square and Fisher's exact tests and results were shown in Table 4. Borderline significance was detected between WT1 mAb staining at tumor tissue and premenopausal status (p=0.051) (56% for premenopausal, 40% for postmenopausal). In addition, surrounding tissue staining showed significant correlation between WT1 mAb staining and grade (p=0.045), stage (p=0.026), lymph node status (p=0.026) and axillary involvement (p=0.02), respectively. Subgroup analyses were illustrated in Table 5.

Table 4. Correlation between clinicopathologic features and WT1 mAb staining at tumor and surrounding tissue

	Grade	E.R.	Relapse	Hist. Diag.	Menopause	Number of LN	T	N	Stage
tWT1	p=0.15	P=0.23	p=0.12	p=0.91	p=0.051	p=0.28	p=0.90	p=0.96	P=0.46
sWT1	p=0.045	p=0.77	p=0.49	p=0.45	p=0.39	p=0.14	p=0.92	p=0.02	p=0.026

Abbreviations: ER: Estrogen receptor, Hist.diag: Histopathologic diagnosis, Number of LN: Number of lymph node, T: Tumor diameter, N: Lymph node involvement, tWT1:WT1 staining at tumor tissue, sWT1:WT1 staining at surrounding normal appearing tissue.

Table 5. WT1 mAb staining at surrounding normal appearing tissue

	Stained/total no of pt. (%)		p
Grade			
I	4/7(57)	Grade I vs. Grade II+III	0.045
II	12/42(29)		
III	6/17(35)		
Stage			
I	7/8 (87.5)	Stage I vs. Stage III+IV	0.75
II	9/24(37.5)	Stage II vs. Stage III+IV	0.074
III	6/12(50)	Stage I vs. Stage II	0.037
IV	0/2 (0)		
Lymph node			
N ₀	14/20(70)	N ₀ vs. N ₁₊₂	0.026
N ₁₊₂	8/25(32)		

No correlations between relapse free survival, relapse sites and WT1 mAb staining of tumor and surrounding tissues were found (p=0.36).

Discussion

Breast carcinoma is the most common tumor among women that causes morbidity and mortality. Some clinical and pathological prognostic parameters including histopathologic type, grade, steroid receptor status, TNM staging, menopausal status and cell cycle parameters (mitotic index, S-phase fraction, Ki67, PCNA, etc) was used for this purpose (2). These parameters are valuable in clinical practice but not ideal to predict the clinical outcome in all patients. For this reason it is important to detect the additional predictive factors determining the biology of the breast cancer.

Tumor suppressor gene activities have been widely studied in breast cancer. nm23 and p53 are the most commonly studied genes, and a correlation has been shown between good prognosis and normal expression (3-6). Wilms tumor 1 gene was originally isolated as a tumor suppressor gene. The expression of WT1 is limited to kidney, testis, ovary, hematopoietic and myoepithelial progenitor cells in postnatal life (1). WT1 is a member of tumor suppressor gene family and is responsible for pediatric Wilms tumor. It is located on 11p13 chromosome. Functional loss on this gene after deletion and/or mutation has been demonstrated in some but not all cases with Wilms tumor.

Wilms tumor 1 gene expression was evaluated with PCR on some solid tumor cell lines. Two of 4 breast cancer cell lines' WT1 expressions were detected and researchers suggested that the WT1 gene plays an essential role in the growth of solid tumors and performs as an oncogenic rather than a tumor suppressor gene function (7). Wilms tumor 1 expression has been studied in solid tumors but the results were not clear enough to demonstrate a possible relation between WT1 and tumor

biology. Higher WT1 expression has been demonstrated in malignant mesothelioma cells than normal mesothelial cells (8,9) and different degrees of WT1 expression have been found in leukemia (10), osteosarcoma (11), lung cancer (12), thyroid cancer (13), head and neck squamous cell carcinoma (14), colorectal adenocarcinoma (15) and desmoplastic small round cell tumors (16). Netinatsunthorn et al. (17) showed that the expression of WT1 gene may be an indicator of poor prognosis in patients with advanced serous epithelial ovarian carcinoma. Ninety nine patients were included in this study and 50.5% of patients showed WT1 staining. Five-year survival of non-staining patients and staining patients were 39.4% and 10.7% (p < 0.00005); five-year recurrence-free survival of these patients were 29.8% and ≤ 7.5% (p < 0.00005), respectively (17).

Wilms tumor 1 is overexpressed in approximately 90% of breast cancers (1). WT1 protein can suppress the transcription of some of the genes induced by growth factors. For example, the genes encoding insulin-like growth factor 1 (IGF-1) and epidermal growth factor receptor are thought to be a target for WT1. The IGF-1 receptor is important for the development and progression of breast cancer and IGF-1 receptor is downregulated by some transcription factors like WT1 protein (18). Expression of growth factors increases after WT1 inactivation and results in cell proliferation (19). Regulation of WT1 transcription is dependent on wild type p53. In the absence of this, WT1 will act as a transcription activator rather than suppressor (20). Reizner et al. showed that WT1 suppresses IGF-IR gene transcription in breast cancer cells and there was an association with estrogen receptor alpha. This finding suggested the potential role of the tumor suppressor activity of WT1 in breast cancer (21). However, another study showed that WT1 protein plays a role in progression and apoptosis on HER2/neu-overexpressing breast cancer cells. The decreased expression of WT1 led to cell cycle arrest at G1 phase and increased

apoptosis in HER2/neu-overexpressing breast cancer cells and this act was correlated with decreased cyclin D1 and Bcl-2 levels (22).

Overexpression of WT1 is associated with poor prognosis, especially worse 5-year disease-free survival in breast cancer (23). A study showed overexpression of WT1 at drug resistance cells after cytotoxic treatment (24). Levels of WT1 are correlated with proliferation of breast cancer cells and WT1 expression increase during proliferation of breast cancer cells stimulated by 17 beta-estradiol. If proliferation of cancer cells are inhibited by tamoxifen or all-trans-retinoic acid, the expression of WT1 decreased (25). Oji et al. (26) evaluated whether the overexpressed WT1 genes in breast cancer were mutant genes. They obtained breast cancer tissues from 36 patients and there were no mutations at the whole 10 exons of the WT1 gene in these cases. These results suggested that the wild-type of WT1 gene plays important role in primary breast cancer (26).

Wilms tumor 1 protein could be a target antigen for immunotherapy in some malignancies. Oka et al. (27) reported the results of a phase I clinical study of WT1 peptide-based immunotherapy for patients with lung cancer or breast cancer, acute myeloid leukemia, or myelodysplastic syndrome. They included 26 patients in this study and 18 patients completed WT1 vaccination. Twelve of the 20 patients could be assessed for the efficacy of WT1 vaccination and 12 patients showed clinical responses. These results suggested that WT1 vaccination could induce WT1-specific cytotoxic T lymphocytes (27). Moreover, Morita et al. (28) used WT1 peptide vaccine in 10 patients with refractory solid tumors at a phase I/II study. There was a partial response at 1 patient and stable disease at 5 patients with weekly WT1 peptide vaccine treatment (28). CD8+ CTL is one of the most important immune effector cells for tumor protection. WT1 is a potential target antigen for treatment of breast cancer. Gillmore et al. showed WT1 specific CTL killed only HLA-A2 (+) breast cancer cells treated with IFN- γ (1).

Loeb et al. (29) detected overexpression of WT1 protein in breast cancer cells by Western blotting method as 87 percent (27 of 31 patients). No WT1 overexpression in normal breast cells was observed and WT1 promoter has been found methylated in 32% of breast cancer cells (29). Silberstein et al. studied WT1 expression in human breast cancer by using immunohistochemistry and RT-PCR methods (30). They studied WT1 expression in 21 breast cancer and 15 normal breast tissues. In this study monoclonal antibody against amino-terminus of WT1 protein has been used, and positivity has been found in 6 samples (28.6%) of tumor tissues, however, positive staining has been found in 14 samples (93.3%) of normal breast tissues. Also Miyoshi et al. showed overexpression of WT1 in breast cancer compared with normal breast tissue ($P < 0.0005$) by quantitative RT-PCR analysis (23). In this study, WT1 protein expression was detected in 32 of 66 samples (48.5%).

We have not find any correlation between WT1 expression in tumor tissue and known prognostic indicators except menopausal status ($p=0.051$). Although statistical significance was not determined, WT1 staining was more evident in ER positive premenopausal tumor samples compared with ER negative tumors. However, correlation was observed in postmenopausal women in the opposite manner.

Additionally, correlation between some prognostic variables (grade, stage and lymph node involvement) and surrounding normal appearing tissue staining was demonstrated. Although the number of available tissue sample was low, staining with WT1 mAb was higher in surrounding tissue in grade I tumors when compared with grade II and III (57%, 29% and 35%, respectively). In terms of clinicopathological stage, stage I tumors showed significant staining (87.5%, 37.5%, 50%, 0% for stage I, II, III and IV, respectively). Moreover, WT1 mAb staining was 70% in N0 tumors and 32% in N1 and N2 tumors ($p=0.026$). There was no relation between relapse free survival and WT1 mAb staining both for tumor and surrounding tissue samples.

In conclusion, WT1 mAb staining was demonstrated in human breast cancer tissues, and in this study we have used monoclonal antibody against WT1 on paraffin-embedded tissue samples. The results indicate that WT1 expression by tumor is more evident in early stage and premenopausal state. We need the confirmation with large scale studies on WT1 expression in breast cancer.

References

1. Gillmore R, Xue SA, Holler A, Kaeda J, Hadjiminis D, Healy V, et al. Detection of Wilms' tumor antigen-specific CTL in tumor-draining lymph nodes of patients with early breast cancer. *Clin Cancer Res* 2006;12(1):34-42.
2. Fisher B, Osborne CK, Margolese RG, Bloomer WD. Neoplasm of the breast. In: Holland JF, Bast RC Jr, Morton DL, Frei E III, Kufe DW, Weichselbaum RR (eds). *Cancer Medicine*, Williams and Wilkins Co: International Edition, 1997: 2362-6.
3. Hennessy C, Henry JA, May FE, Westley BR, Angus B, Lennard TW. Expression of the antimetastatic gene nm23 in human breast cancer: an association with good prognosis. *J Natl Cancer Inst* 1991;83(4):281-5.
4. Nemoto T, Natarajan N, Bedwani R, Vana J, Murphy GP. Breast cancer in the medial half. Results of the 1978 national survey of the American College of Surgeons. *Cancer* 1983;51(8):1333-8.
5. Sauer T, Furu I, Beraki K, Jebsen PW, Ormerod E, Naess O. nm23 protein expression in fine needle aspirates from breast carcinoma: inverse correlation with cytologic grading, lymph node status and ploidy. *Cancer* 1998;84(2):109-14.
6. Thompson AM, Anderson TJ, Condie A, Prosser J, Chetty U, Carter DC, et al. p53 allele losses, mutations and expressions in breast cancer and their relationship to clinic-pathological parameters. *Int J Cancer* 1992;50(4):528-32.
7. Oji Y, Ogawa H, Tamaki H, Oka Y, Tsuboi A, Kim EH, et al. Expression of the Wilms' tumor gene WT1 in solid tumors and its involvement in tumor cell growth. *Jpn J Cancer Res* 1999;90(2):194-204.
8. Amin KM, Litzky LA, Smythe WR, Mooney AM, Morris JM, Mews DJ, et al. Wilms' tumor 1 susceptibility (WT1) gene products are selectively expressed in malignant mesothelioma. *Am J Pathol* 1995;146(2):344-56.
9. Kumar-Singh S, Segers K, Rodeck U, Backhovens H, Bogers J, Weyler J, et al. WT1 mutation in malignant mesothelioma and WT1 immunoreactivity in relation to p53 and growth factor

- receptor expression, cell-type transition, and prognosis. *J Pathol* 1997;181(1):67-74.
10. Menssen HD, Renkl HJ, Rodeck U, Kari C, Schwartz S, Thiel E. Detection of monoclonal antibodies of the Wilms' tumor (WT1) nuclear protein in patients with acute leukemia. *Int J Cancer* 1997;70(5):518-23.
 11. Haber DA, Englert C, Maheswaran S. Functional properties of WT1. *Med Pediatr Oncol* 1996;27(5):453-5.
 12. Tsuboi A, Oka Y, Osaki T, Kumagai T, Tachibana I, Hayashi S, et al. WT1 peptide-based immunotherapy for patients with lung cancer: report of two cases. *Microbiol Immunol* 2004;48(3):175-84.
 13. Oji Y, Miyoshi Y, Koga S, Nakano Y, Ando A, Nakatsuka S, et al. Overexpression of the Wilms' tumor gene WT1 in primary thyroid cancer. *Cancer Sci* 2003;94(7):606-11.
 14. Oji Y, Inohara H, Nakazawa M, Nakano Y, Akahani S, Nakatsuka S, et al. Overexpression of the Wilms' tumor gene WT1 in head and neck squamous cell carcinoma. *Cancer Sci* 2003;94(6):523-9.
 15. Oji Y, Yamamoto H, Nomura M, Nakano Y, Ikeba A, Nakatsuka S, et al. Overexpression of the Wilms' tumor gene WT1 in colorectal adenocarcinoma. *Cancer Sci* 2003;94(8):712-7.
 16. Benjamin LE, Fredericks WJ, Barr FG, Rauscher FJ 3rd. Fusion of the EWS1 and WT1 genes as a result of the t(11;22)(p13;q12) translocation in desmoplastic small round cell tumors. *Med Pediatr Oncol* 1996;27(5):434-9.
 17. Netinatsunthorn W, Hanprasertpong J, Dechsukhum C, Leetanaporn R, Geater A. WT1 gene expression as a prognostic marker in advanced serous epithelial ovarian carcinoma: an immunohistochemical study. *BMC Cancer*. 2006;6:90.
 18. Tajinda K, Carrol J, Roberts CR Jr. Regulation of insulin-like growth factor I receptor promoter activity by wild-type and mutant version of the WT1 tumor suppressor. *Endocrinology* 1999;140(10):4713-24.
 19. Cooper MG. Tumor suppressor genes. *The Cell: A Molecular Approach*, 1st edn, ASM press, 1997:626-7.
 20. Maheswaran S, Park S, Bernard A, Morris JF, Rauscher FJ 3d, Hill DE, et al. Physical and functional interaction between WT1 and p53 proteins. *Proc Natl Acad Sci USA* 1993; 90(11):5100-4.
 21. Reizner N, Maor S, Sarfstein R, Abramovitch S, Welshons WV, Curran EM, et al. The WT1 Wilms' tumor suppressor gene product interacts with estrogen receptor-alpha and regulates IGF-I receptor gene transcription in breast cancer cells. *J Mol Endocrinol* 2005;35(1):135-44.
 22. Tuna M, Chavez-Reyes A, Tari AM. HER2/neu increases the expression of Wilms' Tumor 1 (WT1) protein to stimulate S-phase proliferation and inhibit apoptosis in breast cancer cells. *Oncogene* 2005;24(9):1648-52.
 23. Miyoshi Y, Ando A, Egawa C, Taguchi T, Tamaki Y, Tamaki H, et al. High expression of Wilms' tumor suppressor gene predicts poor prognosis in breast cancer patients. *Clin Cancer Res* 2002;8(5):1167-71.
 24. Renshaw J, Orr RM, Walton MI, Te Poele R, Williams RD, Wancewicz EV, et al. Disruption of WT1 gene expression and exon 5 splicing following cytotoxic drug treatment: antisense down-regulation of exon 5 alters target gene expression and inhibits cell survival. *Mol Cancer Ther* 2004;3(11):1467-84.
 25. Zapata-Benavides P, Tuna M, Lopez-Berestein G, Tari AM. Downregulation of Wilms' tumor 1 protein inhibits breast cancer proliferation. *Biochem Biophys Res Commun* 2002;295(4):784-90.
 26. Oji Y, Miyoshi Y, Kiyotoh E, Koga S, Nakano Y, Ando A, et al. Absence of mutations in the Wilms' tumor gene WT1 in primary breast cancer. *Jpn J Clin Oncol* 2004;34(2):74-7.
 27. Oka Y, Tsuboi A, Taguchi T, Osaki T, Kyo T, Nakajima H, et al. Induction of WT1 (Wilms' tumor gene)-specific cytotoxic T lymphocytes by WT1 peptide vaccine and the resultant cancer regression. *Proc Natl Acad Sci USA* 2004;101(38):13885-90.
 28. Morita S, Oka Y, Tsuboi A, Kawakami M, Maruno M, Izumoto S, et al. A phase I/II trial of a WT1 (Wilms' tumor gene) peptide vaccine in patients with solid malignancy: safety assessment based on the phase I data. *Jpn J Clin Oncol* 2006;36(4):231-6.
 29. Loeb DM, Evron E, Patel CB, Sharma PM, Niranjana B, Buluwela L, et al. Wilms' tumor suppressor gene (WT1) is expressed in primary breast tumors despite tumor-specific promoter methylation. *Cancer Res* 2001;61(3):921-5.
 30. Silberstein GB, Van Horn K, Strickland P, Roberts CT Jr, Daniel CW. Altered expression of the WT1 Wilms tumor suppressor gene in human breast cancer. *Proc Natl Acad Sci USA* 1997;94(15):8132-7.