## BALIKESIR MEDICAL JOURNAL

# A forgotten cause of myocardial infarction in an octogenarian patient: Type 1 Kounis Syndrome

Yaşlı hastada miyokart infarktüsünün nadir bir nedeni: Tip 1 Kounis sendromu

# Tarık Yıldırım<sup>1</sup>, Seda Elcim Yıldırım<sup>1</sup>

1-Balıkesir Üniversitesi Tıp Fakültesi Kardiyoloji Anabilim Dalı, Balıkesir/Türkiye

#### Ö۶

81 yaş erkek hastaya, aile hekimi tarafından, diz ağrısı nedeni ile, nonsteroid antiinflamatuar bir ilaç olan dikolefanak sodium başlanmış. 100 mg diklofenak sodium intramuskuler verildikten 30 dakika sonar şiddetli göğüs ağrısı ve jeneralize eritem başlayan hasta ambulansla acil servise getirildi. Göğüsağrı nedeniyle çekilen EKG'de, D2, D3 aVF leadlerinde 2-3 mm ST elevasyonu diğer leadlerde resiprokal değişiklikler saptandı (Figure 1). Acil olarak katater labaratuarına alınan hastaya yapılan koroner anjiografide koroner arterlerin normal olduğu tespit edildi (Figure 2,3). Sonrasında Tip 1 Kounis tansı konulup intravenöz antihistaminik ve 40 mg prednizolon uygulandı. Hasta 2. gün taburcu edildi. Yaşlı hastalarda da tip 1 Kounis sendromu olabileceğini akılda tutmamız gerekir.

Anahtar Kelimeler: Kounis sendromu, diklofenak,

**Gönderilme Tarihi:** 31-07-2019 **Kabul Tarihi:** 21-12-2019

Atıf İçin: Tarık Yıldırım, Seda Elcim Yildırim, A forgotten cause of myocardial infarction in an octogenarian patient: Type 1 Kounis Syndrome Balıkesir Medical Journal,2019 3(3);165-167

#### **Abstract**

A non-steroidal antiinflammatory drug, diclofenac sodium, was initiated to 81 year-old male patient for his knee pain by a general practitioner. After 30 minutes of ingestion of 100 mg diclofenac sodium, severe chest pain and generalized erythema had started and he was brought to our emergency department by the ambulance staff. Owing to the chest pain , an ECG was performed and it revealed 2-3 mm ST segment elevation in DII-DIII and aVF leads and reciprocal changes in other leads (Figure 1A). Immediately the patient underwent to catheter laboratory and the coronary angiogram showed normal coronary arteries without any obstruction (Figure 2,3). Then Kounis Type 1 was diagnosed and intravenous antihistaminic and 40 mg of prednisolone was administered. The patient was discharged on the second day. Our case is an example of type 1 Kounis syndrome in an octogenarian patient which we should keep in mind.

Keywords: Kounis syndrome, diclofenac,

Sorumlu Yazar: Tarık Yıldırım

Balıkesir Üniversitesi Tıp Fakültesi Kardiyoloji Anabilim Dalı,

Balıkesir/ Türkiye e-mail: kdrtarik@gmail.com

DOI: 10.33716 bmedj.599198

## A forgotten cause of myocardial infarction in an octogenarian patient: Type 1 Kounis

### **Syndrome**

A non-steroidal antiinflammatory drug diclofenac sodium was initiated to 81 year-old male patient for his knee pain by a general practitioner. After 30 minutes of ingestion of 100 mg diclofenac sodium, severe chest pain and generalized erythema had started and he was brought to our emergency department by the ambulance staff.

Owing to chest pain an ECG was performed and it revealed 2-3 mm ST segment elevation in DII-DIII and aVF leads and reciprocal changes in other leads (Figure 1). Immediately the patient underwent to catheter laboratory and the coronary angiogram showed normal coronary arteries without any obstruction (Figure 2,3).

Then Kounis Type 1 was diagnosed and intravenous antihistaminic and 40 mg of prednisolone were administered (1). The patient was discharged on the second day. Our case is an example of type 1 Kounis syndrome in an octogenarian patient which we should keep in mind.

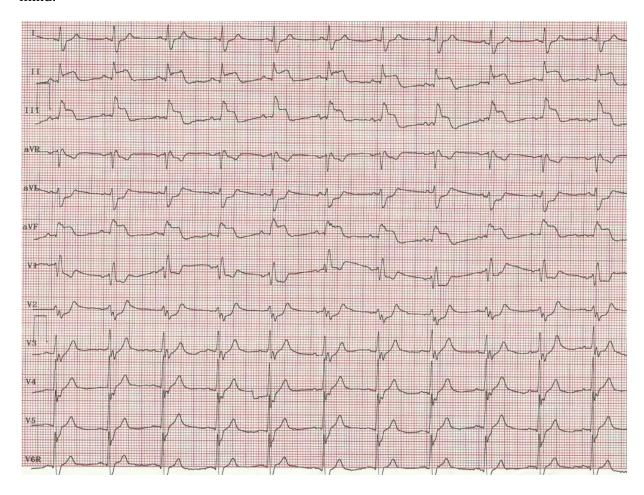

Figure 1. ST segment elevation in leads D2, D3 and aVF

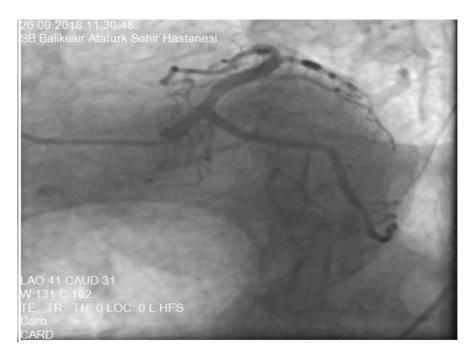

Figure 2.Anteroposterior caudal projection of circumflex and left anterior desendan artery

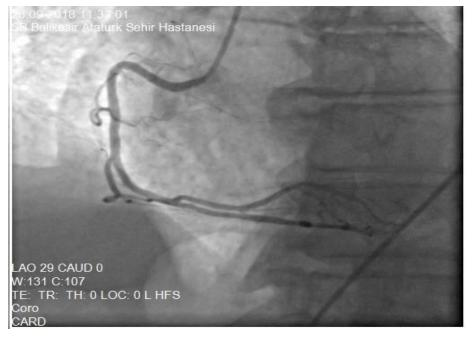

Figure 3. Left anterior oblique projection of Right coronary artery

## Refferences

1- Kounis NG. Kounis syndrome: an update on epidemiology, pathogenesis, diagnosis and therapeutic management. Clin Chem Lab Med. 2016;54(10):1545-59.