



EUROPEAN JOURNAL OF GENERAL MEDICINE

ISSN 1304 3889

EJGM

Volume 10 Suppl 1 Year 2013

Online submission
www.ejgm.org

EUROPEAN JOURNAL of GENERAL MEDICINE

An official Journal of the Health Science Research Society

The journal is currently indexed/included in Bioline International, Chemical Abstracts Service, CINAHL, EBSCO Information System, Swets Information Services Turkey Citation Index and Index Copernicus.

Cardiology Supplement

Guest Editors

Dr. Beyhan Eryonucu

Dr. Mehmet Kayrak

- Infectious Pericarditis
Boydakbese and Uçmak
- Pericarditis and Contemporary Practice
Turfan et al.
- The Association Between Psoriasis and Cardiovascular Diseases
Kalkan and Karadağ
- Indications for Percutaneous Closure in Adult Congenital Heart Defect
Ardıç and Kaya
- Non-Atherosclerotic Causes of Acute Coronary Syndrome and Management of The Patients
Altınoglu et al.
- Adverse Cardiac Effects Of Decongestant Agents
Kaya and Tunçöz
- Multiple Arterial Variants
Keskin et al.
- Angiography of Azygos Continuation of Inferior Vena Cava with Polysplenia
Suat Keskin
- Bilateral Coronary Artery-Pulmonary Artery Fistulas Presenting with Acute Coronary Syndrome
Çelik et al.
- Takayasu's Arteritis and Mitral Stenosis
Datta et al.
- Extensive Intestinal Ischemia After Acute Aortic Dissection
Ateş et al.
- Inferior Wall Aneurysm of the Left Ventricle and Severe Mitral Regurgitation Following Acute Myocardial Infarction
Yüksel et al.
- Spontaneous Coronary Artery Dissection Resulted From Severe Smoking and Prolonged Insomnia
Çeğin and Aydın
- Pleurodesis for Refractory Left-Sided Pleural Effusion Due to Cardiomyopathy in a Patient with Right-Sided Destroyed Lung
Çelik et al.
- Imaging Features of Isolated Unilateral Pulmonary Artery Agenesis
Batur et al.
- The Unusual Localization of Right Hepatic Artery Multiple Anatomic Variants in Celiac Axis
Arslan et al.
- Acute Myocardial Infarction in a Young Woman With Heterozygous Polymorphism for Methylene tetrahydrofolate Reductase and Prothrombin Gene Mutation
Demir and Altunbaş
- Sinus Node Dysfunction and Atrial Fibrillation Associated with Isolated Sinoatrial Node Artery Ectasia
Karabulut and Uzunlar
- Double Aortic Arch with Mirror-Image Dextrocardia
Altın et al.
- Pseudoephedrine-induced Ventricular Tachycardia
Tahmaz et al.
- Myopericarditis Caused by H1N1 Virus Infection
Canga et al.
- Early Dislodgement of Drug-Eluting Coronary Stent from The Balloon Catheter
Doğru et al.
- In Ectopic Origin of the Left Coronary Artery from the Right Sinus of Valsalva
Arıcı and Demir
- Disintegration of a Balloon-Expandable Stent in the Iliac Artery Upon Delivery
Özkan et al.
- Anomalous Right Coronary Artery Originating from the Left Sinus of Valsalva
Sönmez et al.
- A Rare Vasculitis of Childhood, Takayasu Arteritis
Ece et al.
- Widespread Scarring in Apical Hypertrophic Cardiomyopathy
İstanoğlu et al.



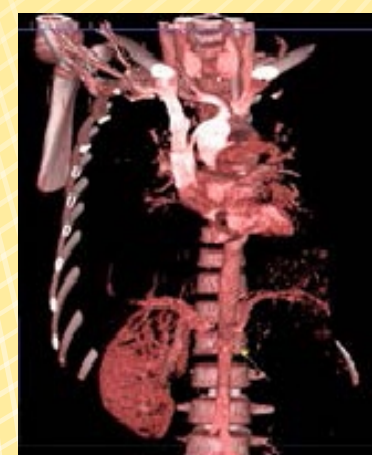

Volume 10 Supplement 1 Year 2013