

ARE MAXILLARY AND SPHENOID SINUS VOLUMES PREDICTORS OF GENDER AND AGE? A CONE BEAM COMPUTED TOMOGRAPHY STUDY

ABSTRACT

Objectives: This study aimed to analyze the applicability of maxillary sinus (MS) and sphenoid sinus (SS) volumes in determining gender and age.

Materials and Methods: This retrospective study included cone beam computed tomography images of 164 MSs and 164 SSs of 82 patients (40 females and 42 males). Right, left, and total MS and SS volumes were estimated. The independent samples t-test, logistic regression, and Pearson correlation coefficient were used to explore their accuracy in determining age and gender.

Results: Males had greater right SS, average, and total SS volumes than females (p=0.007, p=0.013, and p=0.013, respectively). The right SS volume had the best predictive power (65.9%) for gender. A regression formula using this parameter alone showed satisfactory accuracy. No significant correlations were found between age and MS or SS volumes (p>0.05).

Conclusions: The SS volume is a valuable tool in determining gender, whereas neither MS nor SS are reliable predictors of age. A simple gender determination is possible with our regression formula using the right SS volume. Further studies are needed to investigate the role of paranasal sinus volumes with a view to develop formulations in determining age and gender in different populations.

Keywords: Maxillary sinus, sphenoid sinus, cone beam computed tomography, forensic sciences, forensic dentistry.

*Alaettin Koç¹

ORCID IDs of the authors: A.K. 0000-0001-9984-6900

¹ Van Yüzüncü Yıl University Faculty of Dentistry, Department of Oral and Maxillofacial Radiology, Van, Turkey.

 Received
 : 16.09.2020

 Accepted
 : 15.11.2020

*Corresponding Author:

How to Cite: Koç A. Are Maxillary and Sphenoid Sinus Volumes Predictors of Gender and Age? A Cone Beam Computed Tomography Study. Cumhuriyet Dent J 2020;23:4: -.

Van Yüzüncü Yıl University Faculty of Dentistry, Department of Oral and Maxillofacial Radiology, Van, Turkey.

Phone:
 +90 432 225 17 44
 Fax:
 +90 432 225 17 47
 E-mail:
 alttnkc@gmail.com

INTRODUCTION

Genderual dimorphism can exist in nearly all skeletal parts of adults. It may be determined by environmental factors such as genetic factors, nutritional status, and lifestyle, but ethnic background may also play a role. Thanks to morphological and metric properties of cranial structures, a person's gender can be determined with an accuracy rate of over 60%.¹

Prior to the advent of computed tomography (CT), cadaveric studies and two-dimensional radiographs were used to measure paranasal sinus size. The use of CT has greatly contributed to the diagnosis of paranasal sinus diseases. For instance, studying the variations of certain anatomical structures, such as the sinus septa, pneumatization, and ostia, has now made it possible to perform detailed analyses of those structures.²

Age determination is often of critical importance.³ For example, determination of legal or illegal immigrants may directly affect the legal procedures followed. In autopsies, the paranasal sinuses can be used to determine a person's gender. Even if body parts lose their anatomical properties in an accident or disaster, the paranasal sinuses may remain intact by virtue of their sheltered position within the cranium, where anthropometric measurements play an important role.⁴

The genderual uniqueness of anatomic structures can be clearly viewed on tomographic images. Several studies have reported the usefulness of the paranasal sinuses in gender determination, particularly in postmortem examinations.^{3,5,6} Other studies, however, have argued that the paranasal sinuses do not possess a dimorphic character.⁷⁻⁹ Thus, no clear consensus exists in this regard.

The sphenoid bone, which neighbors the optic nerve, cavernous sinus, and pituitary gland, is a unique and strategically located cranial bone. The sphenoid sinuses (SS) are located inside that bone. The development of the SSs begins in intrauterine life and is completed by the age of 14 years. Their size may vary according to age, gender, and ethnicity.¹⁰ The development of the maxillary sinus (MS), on the other hand, begins in the prenatal period and continues until the age of 18 years.⁸

In this study, we investigated the applicability of SS and MS volumes in determining gender and age using cone beam CT (CBCT) images of an Eastern Turkish population.

MATERIALS AND METHODS Study Sample

This retrospective study used CBCT images of SSs and MSs of female and male residents of Eastern Turkey. A power analysis was conducted using G*power version 3.1.9.2 (Franz Faul, University of Kiel, Germany). The analysis showed that a minimum sample size of 68 patients would be required to determine statistical significance with 95% confidence, 95% test power, and an effect size of d = 0.88.

According to the power analysis results, the study included 82 patients, 40 females and 42 males, and examined the CBCT images of 164 SSs and 164 MSs. The mean age of the patients was 37.3 years (range: 14-71 years). The patients had undergone tomography imaging for dental impacted teeth. implant planning, dental anomalies, odontogenic or non-odontogenic lesions, and root fractures. The inclusion criteria were a patient age of 14 years or older, adequate image quality, and absence of craniofacial abnormalities. Patients who had a history of trauma to or any lesions in the sinus region and patients whose CBCT images were of poor quality were excluded. This study was approved by the Ethics Committee of Van Yüzüncü Yıl University (approval no. YYU-2018/12/07-10).

CBCT Scanning

The CBCT images were acquired using a 3D eXam device (KaVo, Biberach, Germany). The scan parameters were as follows: 18.54 mAs, 120 kVp, 8.9 s scan time, 160×130 field of view (FOV), and 0.3 mm voxel size.

Sinus Volume Measurements

The CBCT images were converted to DICOM format and transferred to 3D-DOCTOR (Able Software Corp., Lexington, MA, USA) to estimate the right, left, and total SS and MS volumes. The program's segmentation function allows the coloring of sinuses according to their density in axial sections. Manual correction was performed when the color-tagged areas did not accurately match the borders of the sinuses. After the sinus borders were drawn, the software combined the segmented areas in each section to obtain a three-dimensional (3D) model (Figure 1).

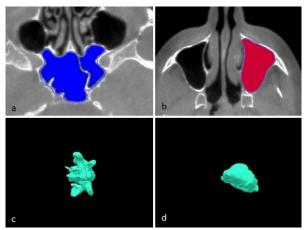

Fig. 1. Segmentation of maxillary and sphenoid sinuses on sectional cone-beam computed tomography images (a, b). Three-dimensional model of maxillary and sphenoid sinuses after volume estimation using semiautomatic segmentation (c, d).

The volumes were then estimated automatically. All measurements were performed by a single oral and maxillofacial radiologist with five years' experience in CBCT and volumetric measurements. Repeated measurements on the images of 20 patients were performed to estimate intra-reader reliability.

Statistical Analysis

Statistical analyses were performed using NCSS (Number Cruncher Statistical System) 2007 (NCSS, LLC., Kaysville, UT, USA). Descriptive (means and statistics standard deviations, medians, frequencies, and ranges) were used to analyze the study data. The normality of the distribution of quantitative variables was evaluated with the Shapiro-Wilk test and graphical analyses. The independent samples ttest was used to compare normally distributed variables between males and females. Logistic regression analysis was used to determine the patients' gender using the volume variables. Correlations between age and volumes were assessed using Pearson's correlation analysis. The level of statistical significance was set to p < 0.05. The intraclass correlation coefficient (ICC) was used to evaluate intra-examiner reliability.

RESULTS

Males had greater right, mean, and total SS volumes than females (p = 0.007, p = 0.013, and p = 0.013, respectively). No significant differences between males and females were found with respect to right, left, and mean MS and left SS volumes (Table 1).

 Table 1. Gender-based comparison of paranasal sinus volumes (mm³)

	Male		Female		
	Mean±SD	Min-Max	Mean±SD	Min-Max	р
Right MS	13248.08 ± 5747.61	2341.78-24711.99	$12063.93{\pm}4608.12$	4270.37-22847.94	0.308
Left MS	14059.72 ± 5494.37	3076.72-23975.23	12228.41±4633.38	3415.72-21165.49	0.108
MS average	13653.9±5387.16	2709.25-23227.47	12146.17±4500.29	3943.43-20310.36	0.174
Right SS	5160.94±2603.3	953.39-12319.08	3727.46±2037.65	483.91-8464.45	0.007*
Left SS	4555.36±2867.1	602.98-13109.32	4129.63±1977.14	537.81-9839.21	0.438
SS average	4858.15±1801.13	1367.98-9409.9	3928.55±1481.49	1218.89-7257.99	0.013*
Total SS	9859.26±3655.25	2776.22-19096.69	7972.7±3006.57	2473.64-14729.56	0.013*

SD standard deviation, Min minimum, Max maximum

A logistic regression model using the right MS volume accurately predicted 66.7% of males, 42.5% of females, and 54.9% of total patients. A model using the left MS volume accurately predicted 64.3% of males, 50% of females, and 57.3% of total patients. A model using the mean MS volume accurately predicted 64.3% of males, 45% of females, and 54.9% of total patients. A model using the right SS

volume accurately predicted 64.3% of males, 67.5% of females, and 65.9% of total patients. A model using the left SS volume accurately predicted 54.8% of males, 37.5% of females, and 46.3% of total patients. A model using the mean SS volume accurately predicted 61.9% of males, 62.5% of females, and 62.2% of total patients. A model using the total SS volume accurately predicted 61.9% of

males, 62.5% of females, and 62.2% of total patients. A model using all sinus volumes accurately predicted 64.3% of males, 65% of females, and 64.6% of total patients (Table 2).

Correctly classified; n (%)				
	Male	Female	Total	
Right MS	28 (66.7)	17 (42.5)	45 (54.9)	
Left MS	27 (64.3)	20 (50)	47 (57.3)	
MS average	27 (64.3)	18 (45)	45 (54.9)	
Right SS	27 (64.3)	27 (67.5)	54 (65.9)	
Left SS	23 (54.8)	15 (37.5)	38 (46.3)	
SS average	26 (61.9)	25 (62.5)	51 (62.2)	
Total SS	26 (61.9)	25 (62.5)	51 (62.2)	
All sinuses	27 (64.3)	26 (65)	53 (64.6)	

n number

All variables were included as independent variables, and logistic regression analysis with the backward elimination method was performed. The resulting model identified only the right SS volume as an independent predictor. In a regression model using the right SS, no improvement in accuracy was observed when any other variable was included. In the regression formula (Eq. 1), male = 0 and female = 1. Values of 0.5 or greater were considered as indicating females, and those below 0.5 were considered as indicating males.

Gender = $1.142 - 2.71 \times 10^{-4} \times right SS volume (mm³) (1)$

No significant correlation was found between age and any sinus volume (Table 3). Thus, no reliable age-based model could be designed. Excellent intra-examiner reliability (ICC=0.988) was estimated for repeated measurements.

Table 3. Coefficients of the correlations between age and paranasal sinus volumes

	Age		
	r	р	
Right MS	-0.018	0.870	
Left MS	-0.091	0.417	
MS average	-0.057	0.615	
Right SS	-0.115	0.305	
Left SS	0.053	0.639	
SS average	-0.043	0.702	
Total SS	-0.043	0.702	

DISCUSSION

In this study, we investigated the applicability of MS and SS volumes to determine age and gender in an Eastern Turkish population, aiming to develop predictive models. Of all the MS parameters, the left MS volume had the highest prediction accuracy. The SS parameters had a higher prediction accuracy; among them, the right SS volume showed the highest accuracy. The model using all sinus volumes was less accurate than the model using the right SS alone. These results suggest that the right SS volume alone can accurately predict gender, obviating the need for including all sinus volumes.

Technological advances have made CBCT imaging a more accessible technique. Besides its clinical applications, it has now become a tool of forensic medicine. For instance, if previously acquired CBCT images of a person are available, they can be used to identify that person in cases of mass deaths, such as those occurring during wars, natural disasters, or airplane crashes. Registries of postmortem personal identification show that the frontal bone and sinus remain unaffected in only one-tenth of the cases, whereas the cranial region involving the SS is nine times less affected.⁵ This suggests that it is reasonable to use more sheltered anatomic structures, such as the SS, for postmortem personal identification instead of

anatomical structures like the frontal sinus and MS, which are close to the body surface and thus more susceptible to trauma. Furthermore, the greater degree of anatomical variation compared to the MS, such as asymmetric right and left SSs, and the absence of a septum dividing the two sides or accessory septa in some individuals, make the SS unique among anatomical structures. SS morphological examinations Both and dimensional measurements enable prompt personal identification.

Several studies have attempted to predict age and gender using MS and SS volumes of patients of various populations.^{1-6,9} Previous studies have utilized two-dimensional imaging techniques to determine the applicability of paranasal sinuses to determine gender and age. Luo *et al.*¹¹ explored gender determination by estimating the area of the frontal sinus on lateral cephalograms of 475 patients and found that, when combined, the parameters of the frontal sinus index and area predicted gender in 76.6% of the cases. Sidhu *et al.*¹² measured the area of the MS and its perimeter using lateral cephalograms of 50 patients, reporting a predictive accuracy of 76%.

Other studies have attempted to predict age and gender based on linear measurements using 3D techniques. Rani et al.3 reported that MS length, width, and height on MR images can be used to determine age and gender. Uthman et al.4 analyzed the helical CT images of 88 patients to determine gender. They found that MS length was the best parameter and reported an accuracy rate of 73.9% when all MS parameters were combined. Bangi et al.13 performed linear measurements on CT images of 100 patients' MSs to determine gender, reporting an average accuracy rate of 88%. Conversely, in our study, the MS volume was not a reliable predictor of gender. In line with our results, Barghouth et al.7, Degirmenci et al.⁸, Ariji et al.¹⁴, and Koppe et al.15 found that the MS volume did not show dimorphism. Kajoak et al.16 performed linear measurements on CT images of SSs in a Sudanese population and reported that the studied parameters showed significant differences not only between genders but also from other

populations. Other studies, in line with our findings, have reported significantly greater SS volumes in males.^{2,17} Previous studies have reported conflicting results regarding the applicability of SS volumes to gender predictions. Some studies found that SS volumes did not show genderual dimorphism.^{9,18,19}

The development of 3D modeling software for 3D imaging techniques has enabled gender predictions based not only on linear measurements but also on volume estimations of paranasal sinuses. Farias Gomes et al.²⁰ performed linear measurements and volumetric estimations of MSs in 60 patients. They found that MS length was the most dimorphic parameter (77.7% accuracy) and reported that their regression model accurately predicted the gender of 84% of the patients. Oliveira et al.9, on the other hand, measured SS volumes on the CT images of 47 patients and found no significant differences according to gender. Similarly, measuring SS volumes on the CBCT images of 172 patients, Nejaim et al.¹⁸ failed to detect a significant correlation between gender and SS volume.

Regarding age prediction based on paranasal sinus volumes, the results reported in the literature are also contradictory. Yonetsu *et al.*¹⁹ found no correlation between age and SS size calculated on CT images. Similarly, Radulesco *et al.*²¹ and Jun *et al.*²² found no correlations between age and MS volumes on CT images. Likewise, Oliveira *et al.*⁹ reported that SS volume did not significantly correlate with age. In line with these findings, we found no correlations between age and SS or MS volumes. Conversely, Cohen *et al.*² reported a significant age-dependent volume reduction in MS and SS, although they found no correlation between the frontal sinus volume and age.

As can be seen, previous studies have reported varying predictive accuracies of paranasal sinus measurements in determining gender and age. These inconsistencies are possibly due to differences in patient populations, sample sizes, radiographic techniques, and data analyses. It is also possible that the volume measurement method and the software used may affect the results. For

Koç A.

instance, Möhlhenrich *et al.*²³ suggested that paranasal sinus volume estimation using formulas obtained from linear measurements does not provide accurate results. Moreover, whereas some studies used stereological methods applied to tomographic sections to estimate the volumes of sinuses and various organs, others have used 3D models to estimate the volumes of certain anatomical structures.^{2,24} It has been reported that semiautomatic segmentation, by which threedimensional modeling can be performed, is superior to stereological methods for volume estimation on CBCT images and can provide up to three times more practical volumetric estimations.²⁵

CONCLUSIONS

This study found no correlations between age and MS or SS volumes. Conversely, MS and SS volumes were more reliable predictors of gender. However, it is reasonable to use SS rather than MS parameters, as they show higher accuracy in gender predictions. The right SS volume can be used alone. Our regression model shows acceptable accuracy in predicting gender. Thus, CBCT with a relatively lower dose, a smaller FOV, and high precision is preferable for performing all measurements and evaluations.

ACKNOWLEDGEMENTS

None

CONFLICT OF INTEREST STATEMENT

The author declare no conflict of interest.

Maksiller ve Sfenoid Sinüs Hacimleri Cinsiyet ve Yaş Hesaplamada Belirleyici midir? Bir Konik Işınlı Bilgisayarlı Tomografi Çalışması

ÖΖ

Amaç: Bu çalışmanın amacı; maksiller sinüs (MS) ve sfenoid sinüs (SS) hacimlerinin cinsiyet ve yaş tahminindeki rolünü analiz etmektir. Gereç ve Yöntemler: Bu retrospektif çalışmada 82 hastaya (40 kadın, 42 erkek) ait 164 MS ve 164 SS'ün konik ışınlı bilgisayarlı tomografi (KIBT) görüntüleri kullanılmıştır. Sağ MS, sol MS, sağ SS, sol SS, total SS ve total MS hacimleri hesaplanmıştır. Hacimlerin cinsiyet ve yaş tayinindedi rolünü analiz etmek için bağımsız örneklem testi, lojistik regresyon analizi ve Pearson korelasyon analizi kullanılmıştır. Bulgular: Erkekler daha büyük sag SS, ortalama SS, ve total SS

hacimlerine sahiptir (p=0,007, p=0,013, p=0,013, sırasıyla). Sağ SS hacmi, cinsiyeti belirlemede en yüksek tahmin gücüne (%65,9) sahiptir. Tek başına bu parametrenin kullanıldığı regresyon modelinde, tatmin edici doğruluk elde edilmiştir. Yaş ve herhangi bir hacim değeri arasında korelasyon bulunmamıştır (p>0,05). Sonuçlar: SS hacminin cinsiyet belirlemede değerli bir araç olduğu sonucuna varılmıştır, buna rağmen, ne MS ne de SS yaş tayininde belirleyici değildir. Daha basit bir cinsiyet tayini, bizim regresyon formülünde sağ SS boyutları kullanılarak yapılabilir. Farklı hasta populasyonlarındaki hastaların paranazal sinüs hacimlerini kullanarak, yaş ve cinsiyet tayinini formüllerle belirleyecek ileri çalışmalara ihtiyaç duyulmaktadır. Anahtar Kelimeler: maksiller sinüs, sfenoid sinüs, konik ışınlı bilgisayarlı tomografi, adli bilimler, adli diş hekimliği.

REFERENCES

1. Przystańska A, Rewekant A, Sroka A, Gedrange T, Ekkert M, Jończyk-Potoczna K, et al. Sexual dimorphism of maxillary sinuses in children and adolescents - A retrospective CT study. Ann Anat 2019;11:151437.

2. Cohen O, Warman M, Fried M, Shoffel-Havakuk H, Adi M, Halperin D, Lahav Y. Volumetric analysis of the maxillary, sphenoid and frontal sinuses: A comparative computerized tomography based study. Auris Nasus Larynx 2018;45:96-102.

3. Rani SU, Rao GV, Kumar DR, Sravya T, Sivaranjani Y, Kumar MP. Age and gender assessment through three-dimensional morphometric analysis of maxillary sinus using magnetic resonance imaging. J Forensic Dent Sci 2017;9:46.

4. Uthman AT, Al-Rawi NH, Al-Naaimi AS, Al-Timimi JF. Evaluation of maxillary sinus dimensions in gender determination using helical CT scanning. J Forensic Sci 2011;56:403-408.

5. Cappella A, Gibelli D, Cellina M, Mazzarelli D, Oliva AG, De Angelis D, et al. Three-dimensional analysis of sphenoid sinus uniqueness for assessing personal identification: a novel method based on 3D-3D superimposition. Int J Legal Med 2019;133:1895-1901.

6. Wanzeler AMV, Alves-Júnior SM, Ayres L, da Costa Prestes MC, Gomes JT, Tuji FM. Sex estimation using paranasal sinus discriminant analysis: a new

approach via cone beam computerized tomography volume analysis. Int J Legal Med 2019;133:1977-1984.

7. Barghouth G, Prior JO, Lepori D, Duvoisin B, Schnyder P, Gudinchet F. Paranasal sinuses in children: size evaluation of maxillary, sphenoid, and frontal sinuses by magnetic resonance imaging and proposal of volume index percentile curves. Eur Radiol 2002;12:1451-1458.

8. Değermenci M, Ertekin T, Ülger H, Acer N, Coşkun A. The Age-Related Development of Maxillary Sinus in Children. J Craniofac Surg 2016;27:e38-44.

9. Oliveira JM, Alonso MB, de Sousa E Tucunduva MJ, Fuziy A, Scocate AC, Costa AL. Volumetric study of sphenoid sinuses: anatomical analysis in helical computed tomography. Surg Radiol Anat 2017;39:367-374.

10. Özer CM, Atalar K, Öz II, Toprak S, Barut Ç. Sphenoid Sinus in Relation to Age, Gender, and Cephalometric Indices. J Craniofac Surg 2018;29:2319-2326.

11. Luo H, Wang J, Zhang S, Mi C. The application of frontal sinus index and frontal sinus area in sex estimation based on lateral cephalograms among Han nationality adults in Xinjiang. J Forensic Leg Med 2018;56:1-4.

12. Sidhu R, Chandra S, Devi P, Taneja N, Sah K, Kaur N. Forensic importance of maxillary sinus in gender determination: A morphometric analysis from Western Uttar Pradesh, India. Eur J Gen Dent 2014;3:53-56.

13. Bangi BB, Ginjupally U, Nadendla LK, Vadla B. 3D evaluation of maxillary sinus using computed tomography: A Sexual dimorphic study. Int J Dent 2017;2017:9017078.

14. Ariji Y, Kuroki T, Moriguchi S, Ariji E, Kanda S. Age changes in the volume of the human maxillary sinus: a study using computed tomography. Dentomaxillofac Radiol 1994;23:163-168.

15. Koppe T, Nagai H. Growth pattern of the maxillary sinus in the Japanese macaque (Macaca fuscata): reflections on the structural role of the paranasal sinuses. J Anat 1997;190:533-544.

16. Kajoak SA, Ayad CE, Abdalla EA, Mohammed MN, Yousif MO, Mohammed AM. Characterization of sphenoid sinuses for Sudanese population using computed tomography. Glob J Health Sci 2013;6:135-141.

17. Oliveira JX, Perrella A, Santos KC, et al. Accuracy assessment of human sphnoidal sinus volume and area measure and its relationship with sexual dimorphism using the 3D-CT. J. Health Sci Inst 2009;27:390–393.

18. Nejaim Y, Farias Gomes A, Valadares CV, Costa ED, Peroni LV, Groppo FC, et al. Evaluation of volume of the sphenoid sinus according to sex, facial type, skeletal class, and presence of a septum: a conebeam computed tomographic study. Br J Oral Maxillofac Surg 2019;57:336-340.

19. Yonetsu K, Watanabe M, Nakamura T. Age-related expansion and reduction in aeration of the sphenoid sinus: volume assessment by helical CT scanning. AJNR Am J Neuroradiol 2000;21:179-182.

20. Farias Gomes A, de Oliveira Gamba T, Yamasaki MC, Groppo FC, Haiter Neto F, Possobon RF. Development and validation of a formula based on maxillary sinus measurements as a tool for sex estimation: a cone beam computed tomography study. Int J Legal Med 2019;133:1241-1249.

21. Radulesco T, Michel J, Mancini J, Dessi P, Adalian P. Sex Estimation from Human Cranium: Forensic and Anthropological Interest of Maxillary Sinus Volumes. J Forensic Sci 2018;63:805-808.

22. Jun BC, Song SW, Park CS, Lee DH, Cho KJ, Cho JH, et al. The analysis of maxillary sinus aeration according to aging process; volume assessment by 3-dimensional reconstruction by high-resolutional CT scanning. Otolaryngol Head Neck Surg 2005;132:429–434.

23. Möhlhenrich SC, Heussen N, Peters F, Steiner T, Hölzle F, Modabber A. Is the Maxillary Sinus Really Suitable in Sex Determination? A Three-Dimensional Analysis of Maxillary Sinus Volume and Surface Depending on Sex and Dentition. J Craniofac Surg 2015;26:e723-726.

24. Ural A, Songu M, Adibelli ZH, Candan H. A stereological study on the correlation of inferior turbinate hypertrophy and paranasal sinus disease. Eur Arch Otorhinolaryngol 2014;271:2437-2441.

25. Koç A, Sezgin ÖS, Kayıpmaz S. Comparing different planimetric methods on volumetric estimations by using cone beam computed tomography. Radiol Med 2020;125:398-405.