STRESS ULCER: A MORPHOLOGICAL APPROACH

(Received 2 April, 1994)

S.Arbak, Ph.D.*** / F. Şen, M.D.***** / F. Ercan, M.Sc.**** İ. Alican, M.D.**** / N. Aslan, M.D.****** / B.Ç. Yeğen, M.D.** S. Oktay, Ph.D, M.D. * / K. Berkman, M.D.*

- Professor, Department of Pharmacology, Faculty of Medicine, Manmara University, İstanbul, Turkey.
 Associate Professor, Department of Physiology, Faculty of Medicine, Manmara University, İstanbul, Turkey.
- *** Assistant Professor, Department of Histology and Embryology, Faculty of Medicine, Marmara University, Istanbul, Turkey.
- **** Assistant Professor, Department of Physiology, Faculty of Medicine, Marmara University, Istanbul, Turkey.
- ***** Specialist, Department of Histology and Embryology, Faculty of Medicine, Marmara University, Istanbul, Turkey.
- ****** Research Assistant, Department of Histology and Embryology, Faculty of Medicine, Marmara University, Istanbul, Turkey.
- ******* Research Assistant, Department of Pharmacology, Faculty of Medicine, Marmara University, Istanbul, Turkey.

SUMMARY

The effects of starvation and cold-restraint stress on the rat stomach mucosa were investigated. Mucosal damage was evaluated using light, transmission (TEM) and scanning (SEM) electronmicroscopy. Light microscopy revealed hemorrhagic areas as well as cellular damage in the mucosa. At TEM level, severe degenerative changes were especially observed at parietal cells and chief cells of the fundic mucosa. SEM demonstrated a totally necrotic appearance of the mucosa at the ulcer region with widened gastric pits devoid of lining epithelium. We conclude that experimental stress conditions produce severe gastric mocosal damage.

Key Words : Stress ulcer, Gastric mucosa, Morphology, Microscopy.

INTRODUCTION

In literature, it is mentioned that stress conditions cause severe damage in the gastric mucosa (1-3) which was thought to occur as a result of autonomic nervous system activation (2-4). In our study, we want to investigate rat fundic mucosa in an experimental stress ulcer model at light, transmission and scanning electronmicroscopy and we want to relate these morphological observations to the ulcer pathophysiology.

MATERIALS AND METHODS

Wistar albino rats of both sexes (200-250 gr.) were fed on a standard diet and water ad libitum. The control group (n=8) was deprived of food for 3 h. Animals in the stress group (n=13) were immobilized in plastic restraining devices at 2-4 °C for 3 hours following a 48 h of starvation period. After stress application, animals were decapitated. Fundus material was taken from the macroscopically defined ulcer regions. For LM, TEM and SEM investigations, all the tissue specimens were taken from the same ulcer region. Fundus specimens were fixed in 10% formalin solution for light microscopy. The sections (4-5 um) from paraffin blocks were stained with Haematoxylin - Eosin and investigated at Olympus BH-2 light microscope. The stomach was also examined macroscopically to determine the ulceration index as described by Senay et al. (5).

For transmission electronmicroscopic (TEM) examination, stomach fragments of about 1 mm³ were fixed in 5 % phosphate-buffered glutaraldehyde (pH 7.4) and postfixed in 1 % OsO_4 solution for 1 hour. The specimens were dehydrated in graded alcohol series (30%, 50%, 70%, 90%, 96% and 100%). Following Epon 812 embedding, semithin sections of 1 um were stained with Azur B and examined at Olympus BH-2 light microscope. Ultrathin sections (400-600 A°) were stained with uranyl acetate and lead citrate and examined in a JEOL 1200 SX transmission electronmicroscope.

For scanning electronmicroscopy (SEM), tissue samples, fixed and dehydrated as mentioned above, were transferred into amyl acetate solution and then dried in a critical point dryer (Biorad). Specimens were coated with gold using a sputter-coater (Biorad 502 SC) and examined in a scanning electronmicroscope (JEOL 5200).

RESULTS

Control group

Light microscopical examination of control group revealed a normal rat fundic mucosa. Intact surface mucous cells were columnar. Gastric pits were of the expected depth. Neck portion of the gastric glands consisted of mucous neck cells while their bases contained parietal cells, chief cells and enteroendocrine cells. Mucous neck cells were irregular in shape with a basally located nuclei. Parietal cells were pyramidal with one or two centrally located nuclei. Their cytoplasms were intensely eosinophilic. Chief cells were noticed with a rounded and intense basophilic cytoplasm (Fig.1)

At TEM level, parietal cells were distinguished with their charactheristic intracellular secretory canaliculi lined by numerous microvilli. Adjacent to canaliculi, an extensive tubulovesicular system was observed. Numerous mitochondria were present around the intracellular secretory canaliculi. Chief cells represented typical protein-secreting cell ultrastructure with extensive granular endoplasmic reticulum and well-developed Golgi complex. Endocrine cells were within the fundic glands with their characteristic secretory granules. Granular endoplasmic reticulum and Golgi complex were sparse (Fig.2).

Scanning electronmicroscopical investigation of the control group revealed closely packed, polygonal surface mucous cells and narrow openings to the gastric pits (Fig. 3).

Stress group

At light microscopy, stress group fundic mucosa showed a prominent cellular damage. Disrupted surface mucous cells were vacuolated and had pyknotic nuclei. In addition to luminal damage, cells lining the fundic glands were also disrupted and exfoliated (Fig. 4). In that group, distinct exravasated free erythrocytes both in lamina propria and luminal surface reflected an obvious hemorrhage which was also observed at muscularis mucosa, submucosa and muscularis layers indicating a true ulcer formation (Figs. 4,5) which was confirmed by an ulcer index of 13.5-3.3 mm.

Ultrastructurally, at TEM level, we especially investigated parietal and chief cells. An obvious cellular damage was noted in the stress group. Pyknotic nuclei of parietal cells presented prominently enlarged perinuclear spaces (Fig. 6). Extremely widened intracellular secretory canaliculi reflected an extreme acid secretion. Restricted tubulovesicular system of the parietal cells was prominent (Figs. 6. 7.8). Numerous mithochondria around the canaliculi possessed degenerated cristae (Figs. 6,8). Chief cells' nuclei represented enlarged perinuclear spaces (Fig. 7). Extremely dilated endoplasmic reticulum membranes reflected a high degree of cell damage. Abundant secretory granules filled the apical cell cytoplasm (Fig 7). Endocrine cells were observed with their secretory granules. Their organelles did not reflect a cellular damage (Fig. 6). Mast cells, as a connective tissue component, were noticed with numerous granules (Fig.9).

Scanning electronmicroscopical investigations revealed that;

a) in region with a normal appearance close to the ulcer area, flat epithelial cells and loose cellular interactions were observed. Few scattered erythrocytes were dispersed (Fig.10).

b) in ulcer area, a totally necrotic appearance was dominant. Epithelial cells were no longer observed individually. Only degenerated remnants of cells were present. Gastric pits were observed widened and devoid of lining epithelium (Fig. 11). In the center of ulcer, a hemorrhagic area was noticed with numerous erythrocytes of abnormal morphology (echinocytes) as a sign of extravasation (Fig.12). A characteristic network of fibrin coat and individual epithelial cells without cellular junctions were also noted at the SEM observations of the ulcer group (Fig. 13).

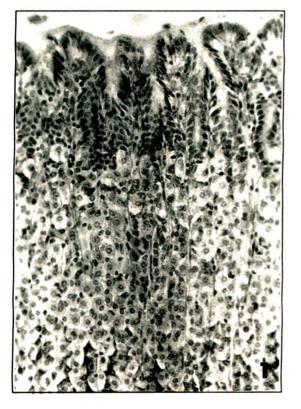

Fig 1. Control group: normal state of rat fundic mucosa is observed. H.E. stain, X 132.

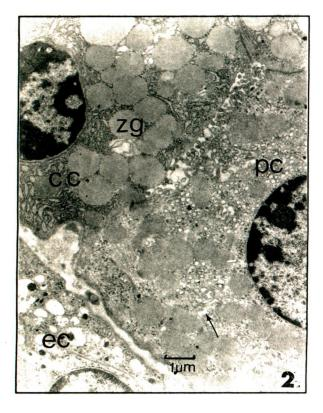

Fig 2. Control group at TEM level: parietal cells (pc), chief cells (cc), endocrine cells (ec) reflect a normal ultrastructure. Arrow:intracellular secretory canaliculi; zg:zymogenic granules.



Fig 3. SEM investigation of the control group: tightly bound polygonal surface mucous cells (*) and narrow openings to the gastric pits (arrow).



Fig 4. Light microscopy of the stress group. H.E stain, X 33

- 5
- Fig 5. Stress group light micrograph indicates disrupted surface mucous cells (arrow). Distinct free erythorcytes at the mucosa are seen. Inset: vacuolated glandular cells. H.E stain, X132.

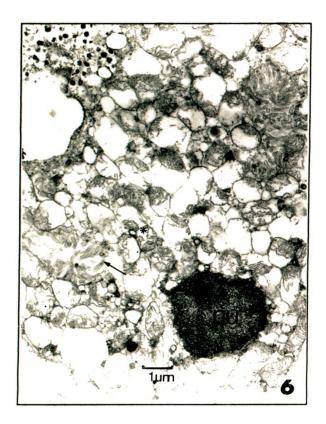

Fig 6. Stress group at TEM level shows pyknotic nucleus (nu), mitochondrial crista damage (*), enlarged intracellular secretory canaliculi (arrow) in a parietal cell. ec: endocrine cell.

Fig 7. TEM observation of the stress group: cellular damage at the parietal cells (pc) and chief cells (cc) is observed. Inset: zymogenic granules (zg) of another chief cell located in the same ulcer area.

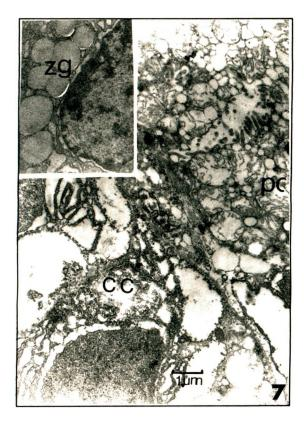

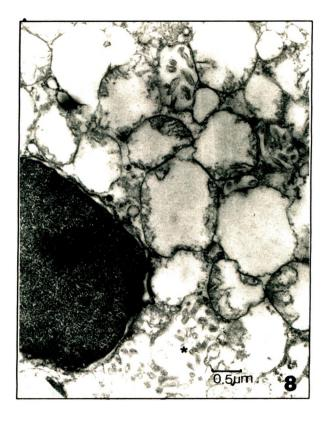

Fig 8. Stress group electronmicrograph: widened intracellular secretory canaliculi (*) and mitochondrial degeneration at a parietal cell.

- Fig 9. Mast cell with numerous secretory granules (*) is observed at the stress group electronmicrograph.



Fig 10. Periphery of the ulcer zone; surface mucous cells were flattened with irregular cell borders. Wide openings to the gastric pits (*), few erythrocytes, necrotic area (arrow).



Fig 11. Ulcer area; remnants of degenerated epithelial cells. Gastric pits (*) are widened and devoid of epithelium.



Fig 12. Hemorrhagic area; Erythrocytes with distorted morphology. Characteristic echinocytes (arrow) are present.

Fig 13. Individual epithelial cells without cellular junctions. A characteristic fibrin coat (arrow) is present.

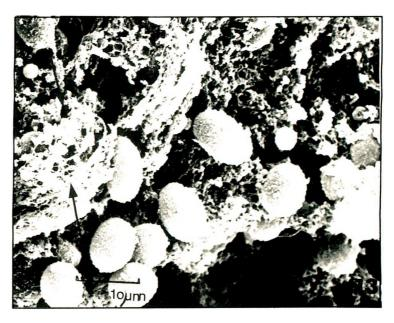

DISCUSSION

According to some investigators, stress ulcer formation is primarily mediated by a marked increase in gastric muscular contractility and ischemia (4,6). Parallel to the ulcer formation, both an increase in gastric lipid peroxidation level and a decrease in glutathione level were described (7). Investigators mentioned the high degree of gastric mucosa cellular degeneration and related it to increased levels of lipid peroxidation as a result of stress application (7-9). Calcium was also mentioned as an important point in the ulcer formation in which increased gastric muscle Ca++ levels were correlated with the magnitude of gastric lesions observed (10,11).

We define the parietal and chief cells as the most affected cells of the stress group. Extremely widened intracellular secretory canaliculi of the parietal cells implied an extreme HCI secretion (Figs.6,7,8). While those canaliculi were swollen, tubulovesicular structures around them were restricted (Figs. 7,8). That morphological appearance was interpreted as a membrane transport from tubulovesicular structures toward the widened intracellular secretory canaliculi. In literature, that reverse correlation between them was mentioned (12). Chief cells of the stress group were noticed with extremely dilated granular endoplasmic reticulum membranes. Apical secretory granules reflected their storage phase (Fig. 7). Those findings were correlated with literature mentioning an obvious increase in pepsinogen synthesis at the acidic medium. It could be explained that extreme HCI secretion by parietal cells might induce pepsinogen synthesis of the chief cells (13).

Some authors suggested that increased histamine release from mast cells could induce HCI secretion (9,13,14). The mast cells with numerous granules in the stress group could support that suggestion (Fig. 9).

Hemorrhagic regions observed at light and scanning electron microscopical level were distinct especially at the upper gastric mucosa (Figs. 4,5,10,12). Those observations were parellel to the literature (15,16). We want to correlate that findings to the cellular damage observed at TEM level (Figs. 6,7,8). A delay in vascular supply due to the hemorrhage could cause an ischemia and that may provoke the mentioned cellular degeneration.

As a conclusion, indiviual findings at the level of light, transmission and scanning electron microscopy were parallel and showed correlation with the physiologic and biochemical approaches of the experimental stress ulcer.

REFERENCES

- 1. Tamatsu S, Yamauchi N, et al. Brain corticotropinrealeasing factor acts as inhibitors of stressinduced gastric erosion in rats. Life Sci 1990; 47:925-932.
- 2. Hernandez ED, Morin P, Salaiz AB, et al. Brain ACTH prevents stress gastric lesions in rats. Brain Res Bulletin 1990;25:605-607.
- 3. Henke PQ, Sullivan RM, Ray A. Interactions of thyrotropinreleasing hormone (TRH) with neurotensin and dopamine in the central nucleus of the amygdala during stress ulcer formation in rats. Neurosci Lett 1989;91(1): 95-100.
- Kleiman RL, Adair CO, Ephgrave KS. Stress ulcers. Current understanding of pathogenesis and prophylaxis. Drug Intell Clin Pharm 1988;22(6):452-460.
- 5. Senay EC, Levine RJ. Synergism between cold and restraint for rapid production of stress ulcers in rats. Proc Soc Exp Biol Med 1967;124:1221-1223.
- 6. Robert A, Leung FW, Kaiser DO, Outh PH: Potention of aspirin-induced gastric lesions by exposure to cold in rats. Role of acid secretion, mucosal blood flow and gastric mucosal prostanoid content. Qastroenterol 1989;97:1147-1158.
- 7. Yegen B, Dedeoglu A, Aykaç I, Oktay S, Yalçın S. Elfect of cold-restraint stress on glutathione and lipid peroxide levels in the liver and glandular stomach of rats. Pharmacol Res 1990;22(1):45-48.
- 8. Mizuni T, Doteuchi M. Lipid peroxidation: A possible role in gastric damage induced by ethanol in rats. Life Sci 1986;38:2163-2167.
- 9. Szelengi I, Brune K. Possible role of oxygen free radicals in ethanol-induced gastric mucosal damage in rats. Digestive Dis Sci 1988;33:865-871.
- 10. Koo MW, Cho CH, Ogle CW. The antiulcer effect of verapamil in relation to gastric calcium levels in stressed rats. Pharmacol Biochem Behav 1989;7:34-73.
- 11. Szeleng I. Calcium, histamin and pentagastrin: Speculations about the regulations of gastric acid secretion at cellular level. Agents Actions, 1980;10:187-190.
- 12. Junqueira LC, Carneiro J, Kelley RO. Basic Histology. 6th Ed. Connecticut: Appleton and Lange 1989:294.
- 13. Johnson RL. Physiology of gastrointestinal tract. 2nd Ed. New York: Raven Press, 1987:545.
- 14. Otani K, Yamaura S, Yuda Y, et al. Histochemical studies on the anti-ulcer effect of bamboo grass in rats. Int J Tissue React 1990;12(6):319-332.
- 15. Brant EV, Karmen LS, Gregory S, et al. Prostaglandin-induced gastric mucosal protection against stress injury. Ann of Surg 1989; 209 (3) 289-296.
- 16. Van Ritter C, Hinder FRCS, Oosthuizen LQ, et al. Gastic mucosal lesions induced by hemorrhagic shock in baboons. Digestive Dis and Sci 1988;33(7):857-864.