

ORIGINAL RESEARCH

THE ROLE OF CONTRASTED DYNAMIC MULTI-DETECTOR COMPUTERIZED TOMOGRAPHY IMAGING ON SURGICAL DECISION MAKING IN BREAST CANCER PATIENTS

Taner Yiğit¹, Ünsal Coşkun², Öner Menteş¹, Cengizhan Yiğitler¹, Bülent Güleç¹, Müjdat Balkan¹, Orhan Kozak¹, Turgut Tufan¹

¹Gülhane Askeri Tıp Akademisi, Genel Cerrahi AD, Ankara, Türkiye ²Gülhane Askeri Tıp Akademisi, Rehabilitasyon Hastanesi, Ankara, Türkiye

ABSTRACT

Objective: The success of surgical treatment of breast carcinoma depends mainly on prevention of local recurrence. Nowadays magnetic resonance imaging is being intensively used for the diagnosis of breast lesions. In this study we investigated the effect of the multi-detector computed tomography as an alternative to magnetic resonance in the evaluation of satellite breast cancer and the relation of the tumor margins with surrounding tissue, which plays an important role in local recurrence.

Methods: In an 18 months' period, 30 patients with breast cancer, for whom breast-conserving surgery was planned, were given a multi-detector computed tomography in the preoperative period.

Results: In two (10%) patients a very close correlation between the tumor and pectoral fascia was found; in three (15%) patients a satellite tumor focus was detected. It was also reported that one of these patients had both satellite lesions and a primary tumor-pectoral fascia connection. Four patients received a modified radical mastectomy in accordance with their informed consent.

Conclusion: Multi-detector computed tomography is a good alternative for magnetic resonance imaging in some cases and provides useful data in the determination of satellite tumor focus and the relation of the primary tumor to the pectoral fascia.

Keywords: Breast cancer, Multi-detector CT, Diagnosis, Treatment

MEME KANSERLİ HASTALARDA CERRAHİ TEDAVİNİN PLANLANMASINDA KONTRASTLI DİNAMİK MULTİ-DEDEKTÖR TOMOGRAFİ GÖRÜNTÜLEMENİN ROLÜ

ÖZET

Giriş: Meme kanserinin cerrahi tedavisinin başarısı temel olarak hastalık tekrarının önlenmesi prensibine dayanmaktadır. Günümüzde manyetik rezonans görüntüleme meme kanserinin tanısında yoğun olarak kullanılmaktadır. Buna karşın kapalı alan korkusu olan hastalara bu tetkikin uygulanmasında güçlükler ve kolay ulaşılabilirliğin kısıtlı olması manyetik rezonans görüntülemenin uygulanabilirliğinin sınırlamaları olarak karşımıza çıkmaktadır. Bu çalışmada bölgesel hastalık tekrarı gelişiminde önemli etkenlerden olan tümörün çevre yapılarla olan ilişkisi ve uydu tümör odaklarının varlığının incelenmesinde kontrastlı dinamik çok detektörlü tomografinin manyetik rezonans görüntülemeye alternatif olarak kullanılabilirliğini araştırdık. **Materyal Yöntem:** 18 aylık dönem içinde meme kanseri tanısı konmuş ve meme koruyucu cerrahi planlanan toplam 30 hastaya kontrastlı dinamik çok detektörlü tomografi uygulandı.

Sonuçlar: İki hastada (10%) tümörün pektoral kas kılıfına çok yakın sonlandığı, üç hastada (15%) uydu tümör odağı varlığı tespit edildi. Bu hastaların birinde ise uydu tümör odağına ilave olarak pektoral kas kılıfına yakın sonlanma tespit edildi. Hastaların dördüne de aydınlatılmış onamları alınarak meme koruyucu cerrahi yerine modifiye radikal mastektomi ameliyatı uygulandı.

Tartışma: Kontrastlı dinamik çok detektörlü tomografi, seçilmiş vakalarda manyetik rezonans görüntülemeye iyi bir alternatiftir. Kontrastlı dinamik çok detektörlü tomografi ile ana tümörün pektoral kas kılıfına ile olan ilişkisi ve uydu tümör odakları hakkında yararlı veriler elde edilebilmektedir. **Anahtar Kelimeler:** Meme kanseri, Çok detektörlü CT, Tanı, Tedavi

Marmara Medical Journal 2006;19(3);109-115

Marmara Medical Journal 2006;19(3);109-115 Taner Yiğit, et al. The role of contrasted dynamic multi-detector computerized tomography imaging on surgical decision making in breast cancer patients



INTRODUCTION

Breast cancer (BC) occurs in more than 8% of women during their lifetime and this ratio continues to increase ^{1,2}. Thus, it is one of the major causes of death among women 40-55 years of age ^{3,4}. Despite the advantages in both diagnostic tool and treatment strategies, the mortality rates of BC still remain significant. Currently, the overall survival rate is 73% at five years and 59% at 10 years ².

While mastectomy was formerly the mainstay of treatment, today breast-conserving surgery (BCS), which offers nearly similar survival rates, is extensively used. Even if disease-free and overall survival rates are nearly similar, local recurrence rates are higher after BCS than after mastectomy^{5-7.} Many factors such as the patient's age, tumor size, pregnancy, collagen vascular disease, resection margin, satellite tumor focus, tumor nature, axillary lymph node involvement, tumor grade, mononuclear cell infiltration, were reported as accounting for local recurrence in previous studies ⁸⁻¹². Among the factors listed above, resection margin and satellite tumor focus are unique factors which can be controlled during the preoperative period.

In this prospective study, we aimed to evaluate the potential role of contrasted dynamic multidetector computed tomography (MDCT) as an additional imagining modality in the detection of occult satellite tumors in the targeted breast tissue and the relationship of the tumors with surrounding tissue and pectoral fascia. All of these are important regarding local recurrence in patients with a diagnosis of BC. Furthermore, we also evaluated the effect of the contrasted dynamic MDCT on the treatment planning of breast cancer.

PATIENTS AND METHODS

The study comprises all patients who applied to the breast clinic between September 2003 and February 2005 either for routine breast checkups or for a breast mass diagnosed by selfexamination. Among these patients, women who were diagnosed with BC by physical examination, ultrasonography (USG), mammography and pathological analysis were identified as potential candidates for BCS and were recruited for the study. Candidacy of the patients for BCS was determined using four major criteria; a) physical examination, b) laboratory tests (USG, mammography and pathology), c) patient's choice d) surgeon's experience.

All patients were given a thorough physical examination at the time of first admission. The dimensions of the lesion, condition of the contra lateral breast and both axilla were noted along with a detailed patient history. All patients were given bilateral breast and axillary USG and mammography as a standard procedure for screening. Patients with a suspicious malignant breast lesion were reevaluated with focused USG and also given a fine needle aspiration biopsy (FNB) or open biopsy. Patients given and diagnosed with open biopsy were excluded from the study in order to prevent possible side effects of the procedure on the contrasted dynamic MDCT results. Patients having T1-T2 tumor and candidates for BCS were assigned to the study group. Patients' preference of treatment as to which operation they wanted was determined after detailed information giving concerning complications, recurrence and disease-free-overall survival rates, and effect on their quality of life after surgery and radiotherapy following the BCS. According to these data, patients who selected mastectomy were excluded from the study. Finally, patients with T1 and T2 tumors, who chose BCS, were included in the study and all data of these patients including age, USG, mammography, MDCT and FNC results, tumor histology, size. localization and TNM classification were recorded.

All patients who were recruited for the study were given a contrasted dynamic MDCT two days before the surgery. Patients were examined before and after the contrast injection. Patients who were known to have an allergic reaction for contrast dye were not given the contrasted dynamic MDCT and were also excluded from the study. Before the contrasted images of the breast tissue were made, plain images were collected. Using an MDCT scanner (Picker, MX Twin, Israel) set for 1-mm collimation and a pitch of 5.5, we scanned our patients from the level of the axilla to the lower edge of the breast. Patients were asked to hold their breath four times both before and 1, 3, and 8 min after an IV rapid bolus administration of nonionic contrast material. We infused 100 mL nonionic contrast material of (Ultravist [iopromid], Schering, Germany) at a rate of 3.0 mL/sec. The data were reconstructed at 0.6 mm increments. Patients underwent MDCT in the supine position because it allowed surgical

Marmara Medical Journal 2006;19(3);109-115 Taner Yiğit, et al. The role of contrasted dynamic multi-detector computerized tomography imaging on surgical decision making in breast cancer patients



simulation on three-dimensional data displays. After reconstruction, the images were transferred to a workstation. Multiplanar reconstructions (axial, coronal, and sagittal) and maximal intensity projections were used for the evaluation of tumors. One radiologist reviewed all detected lesions for morphologic features and time-density curve patterns. All detected lesions were classified as either mass or nonmass enhancing lesions. For mass lesions, margin, shape and enhancement patterns were evaluated. Irregular contour and shape, early contrasting and washout were assigned as malignancy criteria.

Patients' candidacy for BCS was reevaluated according to contrasted dynamic MDCT results. Patients with a satellite tumor requiring large breast tissue excision and / or patients with a lesion which was related to the pectoral fascia were designated as patients who were not eligible for BCS. These groups of patients were also informed about the potential risks of BCS under these conditions and they were prepared to undergo mastectomy with their informed consent. Accuracy of the contrasted dynamic MDCT results was controlled by retrospectively comparing these data with excision materials' pathology results.

Primary outcomes of this study were finding a ratio of the patients who were given MDCT and diagnosed having additional tumor with/or pectoral muscle infiltration to the total number of cohort who were recruited to the study. Hereby, we aimed to investigate of the accuracy of MDCT in protection to the patients from local recurrence. All steps of this study design were approved by the Gulhane Military Medical Academy Human Subject Review Committee and meet the guidelines of this governmental agency.

RESULTS

Thirty elegible patients were identified and recruited for the study. The mean age of the patients was 46.7 (range 33-66) years old.

All patients were reported as having one solid lesion in their breast detected by USG and mammography. Malignancies in all patients were diagnosed using FNB. According to the FNB results, three (10%) patients had infiltrative lobular carcinoma, two patients (6.6%) had infiltrative ductal + infiltrative lobular carcinoma (mixed type) and 25 (83,4%) patients had infiltrative ductal carcinoma (Fig. 1). Clinical TNM classification of the patients revealed that 11(36.6%) patients had T1N1M0 tumors, six (20%) patients had T1N2M0 tumors, five (16.7%) patients had T2N0M0 tumors and five (16.7%) patients had T2N1M0 tumors and five (16.7%) patients had T2N2M0 tumors (Fig. 2).

Mean tumor size was 21.7 (range10-40) mm.The tumor was localized in the upper outer lobe in 17(56.6%) patients, lower outer lobe in 4 (13.3%) patients, lower inner lobe in 2 (6.6%) patients and upper inner lobe of the left breast in 7 (23.5%) patients.

Contrasted dynamic MDCT results revealed that 2 (6.7%) patients had a tumor with a very close margin or connection to the pectoral fascia (Fig.3), 3(10%) patients had a satellite tumor, which had not been noticed in the USG and mammography during the preoperative period (Fig. 4) (Table-I). One of these two patients with pectoral connection also had satellite tumor focus. Detailed specifications of those four patients have been given in table. (Table-II) Finally, these 4 (13.3%) patients who seemed to have contraindication for BCS were given a modified radical mastectomy (MRM) with their informed consent.

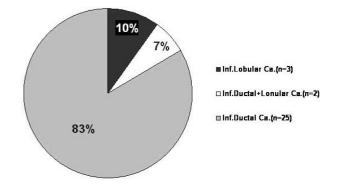

Fig. 1: Distribution of the tumor according the pathological classification.

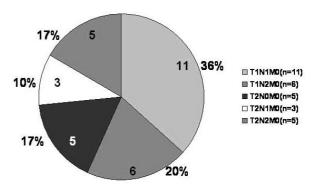

Fig. 2: Distribution of the tumor according the TNM classification

Marmara Medical Journal 2006; 19(3); 109-115 Taner Yiğit, et al. The role of contrasted dynamic multi-detector computerized tomography imaging on surgical decision making in breast cancer patients

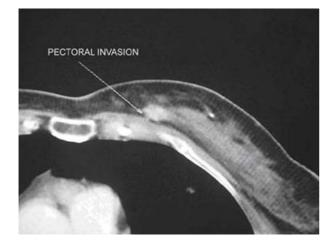

Fig. 3: Pectoral invasion of the primary tumor.

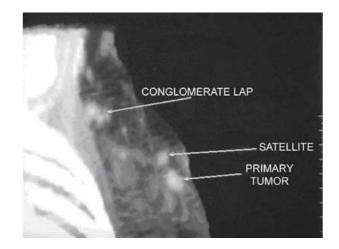

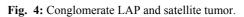

Table 1: Primary tumor and axillary assessment results according to the contrasted dynamic MDCT

Single lesion	Single lesion Satellite lesion		Satellite lesion + Pectoral Invasion
26(%86.7)	2(%6.7%)	1(3.3%)	1(3.3%)

Table II: Detailed specifications of patients diagnosed satellite tumor and pectoral invasion detected with MDCT

	Patient 1	Patient 2	Patient 3	Patient 4
Age	35	35	48	40
Tumor Localization	Upper outer	Upper outer	Upper outer	Lower inner
Satellite	No	Yes	Yes	No
Pectoral invasion	Yes	Yes	No	Yes

Patients who had abnormal findings in contrasted dynamic MDCT and who were given MRM were reevaluated during the postoperative period using pathology examination results. Two pectoral fascia connections and two satellite tumors, noticed in contrasted dynamic MDCT, were confirmed with pathology results. As for other satellite tumor focus, it was not confirmed by pathology. But this patient also had a pectoral fascia involvement, which was identified by contrasted dynamic MDCT and further confirmed by pathology examination.

DISCUSSION

Surgical treatment of breast carcinoma has improved in recent decades. While mastectomy has been the historical mainstay of surgical treatment of stage-I and stage-II BC for decades and although mastectomy continues to be appropriate for some patients, nowadays many authors recommend BCS for surgical treatment of BC. Clinical trials have revealed that overall and disease-free survival rates are equal or nearly equal for mastectomy and BCS with postoperative radiotherapy.^{5-7,13,14}

BCS has advantages in helping the patient retain a better body image, better sexual condition and less negative effect on a patient's emotional state. It also offers better quality of life ^{15,16}. Although it has many advantages, local recurrence rates have been reported as 3-17% after the BCS and 2-10% for mastectomy ⁷. Even local recurrence rates have been reported higher than for mastectomy with similar rates for distant metastasis. Overall mortality and BC specific mortality rates have already been reported ¹⁷.

Local recurrence has a negative effect on a patient's quality of life. Furthermore, additional operation requirements make this clinical dilemma difficult to accept for the patient. In order to prevent local recurrence of the cancer, everything possible will be attempted according to the patient's wishes and, hopefully, such efforts will increase the patient's satisfaction with treatment. Multicentricity and positive or close resection margin are two important factors in the development of local recurrence. Patients with satellite tumors are poor candidates for BCS¹⁶. usually require Satellite tumors extensive resections and negatively affect cosmetic outcome. Additionally in case of misdiagnosis, satellite tumors cause local recurrence after BCS. Liberman et al.¹⁸ reported that magnetic resonance imaging identified additional occult lesions in addition to the index breast lesion in 19(27%) of 70 consecutive women. Studies have shown unacceptably high false-negative rates for both USG and mammography, with detection of very few clinically occult carcinomas^{19,20}.

To minimize the risk of local recurrence, the surgical management of breast cancer relies on complete excision of the tumor with a margin of normal tissue²¹. The local recurrence rates at 5 vears have been reported as between 2% and 24% for patients with invaded margins, 6%-16% with close margins, and 2%-7% with clear margins²²⁻²⁴. The initial surgical biopsy of breast cancer results with positive margins were between 45% to 54% of the patients ^{25,26}. Although Schmitt-Urlich et al ²⁵ demonstrated that local recurrences could be virtually eliminated by adjusting the magnitude of the extension site boost dose to the relative degree of margin clearance, some authors claimed that with proper selection criteria, it may be safe to omit adjuvant radiotherapy in patients with adequate margins ^{27,28}. It is obvious that a clear margin is important in preventing local recurrence and intensive radiotherapy protocols. Additional diagnostic tools aim to identify any occult satellite lesions or penetration of the tumor to the deeper tissues (pectoral fascia) and are beneficial in preventing patients from local recurrence.

Recently magnetic resonance imagining (MRI) of the breast gained a role in clarifying uncertain cases (suspicious tumor focus which can not be identified with conventional techniques) after mammography and / or USG, and in detecting multifocal, multisentric, and bilateral breast cancers²⁹⁻³². Nevertheless, a not negligible number of patients cannot undergo MRI examination due to certain contraindications, serious claustrophobic syndrome or lack of a machine. In this study we aimed to verify the diagnostic value of contrasted dynamic MDCT in patients with certain conditions listed above. Data obtained in this study revealed that 4 patients for whom a BCS was planned were not suited for this operation due to satellite tumor focus and /or close margin of tumor to the pectoral fascia. These 4 patients' operation strategies were changed from BCS to MRM. We think that by doing so we prevented our patients from local recurrence. which may have developed in the future. Bilateral thoracic wall examination capacity, suitability for easier approach to imaging-guided fine needle aspiration and hookwire localization are the other advantages provided by contrasted dynamic MDCT ³³⁻³⁵. The main problem related to the use of contrasted dynamic MDCT in the diagnosis of BC is the X-ray exposure. A previous study, comparing the radiation doses delivered to the breast during conventional breast CT with those involved in mammography, revealed that for conventional CT the doses are almost 10 times higher than those administrated in standard mammographic examination ³⁶. In our opinion,this is sufficient reason to choose MRI over CT in the diagnosis of BC. On the other hand, extra X-Ray exposure of healthy breasts and lungs seems negligent in patients diagnosed with BC because these patients are usually going to have postoperative radiotherapy after having undergone BCS. Additionally, a study performed by Boone et al ³⁷ in 2001 revealed that the total X-Ray dose in the CT performed with 80 kVp, 300 mAs and 5 mm slice are nearly equal with X-Ray dose in mammography performed to the 5 cm compressed breast tissue. They also reported that the X-Ray dose is one-third less in CT than when using mammography of a large breast, which is thicker than 5 cm with compression. Allergic reaction to the contrast agent used for CT is another side effect of the CT. But we believe that this possibility is not a contraindication for CT because it is not any higher in CT than in other radiological contrasted procedures.

In conclusion, contrasted dynamic MDCT offers valuable data in the determination of satellite tumor focus and the relation of the primary tumor to the pectoral fascia especially for patients with certain contraindications for MRI and claustrophobia and in case of absence of the MRI unit. We believe that MDCT is a good alternative to MRI in patients who are planning to have a BCS and requiring additional radiologic

Marmara Medical Journal 2006; 19(3); 109-115 Taner Yiğit, et al. The role of contrasted dynamic multi-detector computerized tomography imaging on surgical decision making in breast cancer patients

imagining technique to clarify additional breast pathology and tumor characteristics before the preoperative period.

REFERENCES

- 1. Alberg AJ, Visvanathan K, Helzisouer K.J. Epidemiology, prevention, and early detection of breast cancer. Curr Opin Oncol 1998; 10: 492-497.
- 2. Espie M. Treatment of breast cancer. Presse Med 1998; 27: 1332-1335.
- **3.** Gairard B, Mathelin C, Schaffer P, Brettes JP. Breast cancer: epidemiology, risk factors, screening. Rev Prat 1998; 48: 21-27.
- Mettlin C, Smart CR. Breast cancer detection guidelines for women aged 40 to 49 years: rationale for the American Cancer Society reaffirmation of recommendations. American Cancer Society. CA Cancer J Clin 1994; 44: 248-255.
- 5. Arriagada R, Le MG, Rochard F, Contesso G. Conservative treatment versus mastectomy in early breast cancer: patterns of failure with 15 years of follow-up data. Institut Gustave-Roussy Breast Cancer Group. J Clin Oncol 1996; 14: 1558-1564.
- 6. Blichert-Toft M, Rose C, Andersen JA, Overgaard M, Axelsson CK, Andersen KW, Mouridsen HT. Danish randomized trial comparing breast conservation therapy with mastectomy: six years of life-table analysis. Danish Breast Cancer Cooperative Group. J Natl Cancer Inst Monogr 1992; 11: 19-25.
- 7. Early Breast Cancer Trialists' Collaborative Group. Effects of radiotherapy and surgery in early breast cancer. An overview of the randomized trials. N Engl J Med 1995; 333: 1444-1445.
- **8.** Borger J, Kemperman H, Hart A, Peterse H, van Dongen J, Bartelink H. Risk factors in breast-conservation therapy. J Clin Oncol 1994;12: 653-660.
- 9. Soran A, Vogel V. Optimal Management of Primary Breast Cancer. Breast J 1999; 5: 81-93.
- Vezeridis MP, Bland KI. Surgical and medical management of in situ and early stage breast carcinoma. In: Singletary SE, ed. Breast cancer. New York: Springer, 1999: 132-148.
- **11.** Kurtz JM, Jacquemier J, Torhorst J, et al. Conservation therapy for breast cancers other than infiltrating ductal carcinoma. Cancer 1989; 63: 1630-1635.
- Dalberg K, Mattsson A, Rutqvist LE, Johansson U, Riddez L, Sandelin K. Breast conserving surgery for invasive breast cancer: risk factors for ipsilateral breast tumor recurrences. Breast Cancer Res Treat 1997; 43: 73-86.
- **13.** Fisher B, Anderson S, Redmond CK, Wolmark N, Wickerham DL, Cronin WM. Reanalysis and results after 12 years of follow-up in a randomized clinical trial comparing total mastectomy with lumpectomy with or without irradiation in the treatment of breast cancer. N Engl J Med 1995; 333: 1456-1461.
- 14. Veronesi U, Luini A, Galimberti V, Zurrida S. Conservation approaches for the management of stage I/II carcinoma of the breast: Milan Cancer Institute trials. World J Surg 1994; 18: 70-75.
- **15.** McKee MD, Cropp MD, Hyland A, Watroba N, McKinley B, Edge SB. Provider case volume and outcome in the evaluation and treatment of patients with mammogram-detected breast carcinoma. Cancer 2002; 95:704-712.

- 16. Wolmark N, Wang J, Mamounas E, Bryant J, Fisher B. Preoperative chemotherapy in patients with operable breast cancer: nine-year results from National Surgical Adjuvant Breast and Bowel Project B-18. J Natl Cancer Inst Monogr 2001;30:96-102.
- Meric-Bernstam F. Breast conservation in breast cancer: surgical and adjuvant considerations. Curr Op Obst Gynecol 2004;16:31-36.
- **18.** Liberman L, Morris EA, Dershaw DD, Abramson AF, Tan LK. MR imaging of the ipsilateral breast in women with percutaneously proven breast cancer. Am J Roentgenol 2003; 180:901-910.
- **19.** Edeiken S. Mammography in the symptomatic woman. Cancer 1989;63:1412-1414.
- **20.** Jackson VP. What is the role of sonographic breast imaging for detecting occult cancer in a patient with a strong family history of breast cancer and mammographically dense breasts without obvious masses? AJR 1995; 165:1004
- **21.** Noguchi S, Koyama H, Kasugai T, et al. A case-control study on risk factors for local recurrences or distant metastases in breast cancer patients treated with breast-conserving surgery. Oncology 1997:54:468-474.
- Smitt MC, Nowels KW, Zdeblick MJ. The importance of the lumpectomy surgical margins status in long term results of breast conservation. Cancer 1995; 76:259-261.
- **23.** Solin LJ, Fowble BL, Schultz DJ, et al. The significance of the pathology margins of the tumor excision on the outcome of patients treated with definitive irradiation for early stage breast cancer. Int J Radiat Oncol Biol Phys 1991; 21: 279-287.
- 24. Spivack B, Khanna MM, Tafra L, et al. Margin status and local recurrence after breast-conserving surgery. Arch Surg 1994; 129: 952-957.
- 25. Schmidt-Ullrich R, Wazer DE, Tercilla O, et al. Tumor margin assessment as a guide to optimal conservation surgery and irradiation in early stage breast carcinoma. Int J Radiat Oncol Biol Phys. 1989;17:733-738.
- **26.** Mokbel K, Ahmed M, Nash A, Sacks N. Re-excision in non-palpable breast cancer. J Surg Oncol 1995;58:225-228.
- **27.** Silverstein MJ. Ductal carcinoma in situ of the breast: controversial issues. Oncologist 1998;3:94-103.
- **28.** Veronesi U, Luini A, Del Vecchio M, et al. Radiotherapy after breast-preserving surgery in women with localized cancer of the breast. N Engl J Med. 1993;328:1587-1591
- **29.** Heywang SH, Wolf A, Pruss E. MRI of the breast with Gd-DTPA: use and limitations. Radiology 1989;171:95-103.
- **30.** Heywang-Kobrunner SH, Beck R. Contrast-enhanced MRI of the breast. 2nd ed. Berlin: Springer-Verlag, 1995
- **31.** Kaiser WA, Hahn D. Multifocality of breast cancer detected with dynamic MR mammography. In: Abstracts book 8th European Congress of Radiology. Berlin: Springer International, 1993:152.
- **32.** Melani E, Sardanelli F, Ottonello C. Magnetic resonance mammography in suspected tumor recurrences. Radiol Med 1995;3:219-224.
- **33.** Sardanelli F, Calabrese M, Zandrino F, et al. Dynamic helical CT of breast tumors. J Comput Assist Tomogr 1998;22:398-407
- **34.** Van Gelderen WF. Computed tomography of the breast: a valuable adjunct to mammography in selected cases. Australas Radiol 1995;39:176-178.

Marmara Medical Journal 2006;19(3);109-115 Taner Yiğit, et al. The role of contrasted dynamic multi-detector computerized tomography imaging on surgical decision making in breast cancer patients



- **35.** Spillane RM, Whitman GJ, Me Carthy KA, Hulka CA, Hall DA, Kopans DB. Computed tomography-guided needle localization of nonpalpable breast lesions: review of 24 cases. Acad Radiol 1996;3:115-120.
- **36.** Evans SH, Davis R, Cooke J, Anderson W. A comparison of radiation doses to the breast in computed tomographic chest examinations for two scanning protocols. Clin Radiol 1989;40:45-46.
- **37.** Boone JM, Nelson TR, Lindfors KK, Seibert JA. Dedicated breast CT:radiation dose and image quality evaluation. Radiology 2001;22:657-667.