http://dergipark.org.tr/en/pub/anatomy Received: January 4, 2023; Accepted: April 11, 2023 doi:10.2399/ana.23.1349590



# Morphological analysis of the distal femur: a radiological study

## Cem Özcan 厄

Department of Orthopedics and Traumatology, İzmir Katip Çelebi University, School of Medicine, İzmir, Türkiye

#### Abstract

**Objectives:** The morphology of the femur in both proximal and distal parts has been the subject of various studies. The dimensions of the distal femur are important in prosthesis and implant design, especially for knee joints in cases such as total knee arthroplasty. This study aims to enrich the limited literature on distal femur morphology by using computed tomography images of 100 dry femur bones obtained from the human skeleton.

**Methods:** Computed tomography sections were evaluated for the distal parts of 100 dry human femur bones and parameters such as mediolateral length, anteroposterior width, and medial and lateral condyle widths were measured. Measurement data were presented as means and standard deviations.

**Results:** As a result of the measurements, the mean mediolateral length was 76.1 mm and the mean anteroposterior width was 59.9 mm. The femoral aspect ratio was 1.27.

**Conclusion:** Understanding the variations in distal femur morphology will reduce the risk of bone-size mismatch in total knee replacement designs.

Keywords: computed tomography; distal femur; morphology; total knee arthroplasty

Anatomy 2023;17(1):1-4 ©2023 Turkish Society of Anatomy and Clinical Anatomy (TSACA)

#### Introduction

The femur is the largest bone in the human body, and its morphology in both the proximal and distal parts has been the subject of various studies.<sup>[1,2]</sup> Studies of femur morphology can be performed using techniques based on data from radiography, computed tomography (CT), and magnetic resonance imaging (MRI). CT data can be obtained in both two-dimensional and three-dimensional formats.<sup>[3–5]</sup>

The dimensions of the distal femur are important in prosthesis and implant design, especially for knee joints in cases such as total knee arthroplasty.<sup>[6,7]</sup> For the design of the knee implant, implant geometry and size are important factors affecting the durability of the prosthesis. Optimizing the size of the implant coating surface area between the bone and the implant component may help prolong the life of prostheses as it reduces stress around the bone and wear on the tibial insert.<sup>[8]</sup> Distal femur morphology varies greatly and components are produced in a limited range of sizes and morphologies,

primarily for economic reasons. Surgeons often have to compromise when choosing the size of a component, which can disrupt rotation and the stability of soft tissues. It has been reported that the components are too large for 66% to 76% of patients undergoing total knee arthroplasty.<sup>[9]</sup>

This study aims to enrich the limited literature on distal femur morphology by using CT images obtained from 100 dry femur bones from human skeletons.

# **Materials and Methods**

The data source of our study comprised the records of 100 dry adult femur bones for which CT images had been performed in a different study. Bones with pathologies such as fractures, tumors, abnormal deformities, or previous surgeries as well as avascular necrosis, hip dysplasia, or slipped capital femoral epiphysis related to the femoral head were excluded from the study. All female and male bones that did not meet any of the exclusion criteria and exhibited no bone pathologies were included in the study. The results of

### 2 Özcan C

CT images (including 3D reconstructions of the femurs) were reviewed to obtain data on morphometric properties. All scans had been performed at a cross-sectional thickness of 0.6 mm (256-slice multidetector scanner; Siemens, Erlangen, Germany). All measurements were made by the author who has more than 10 years of orthopedic experience. The measurements were repeated 2 times and the arithmetic average of the 2 values was used.

Parameters noted in the CT records and their definitions are as follows (**Figure 1**):

- **Mediolateral length (ML-L):** The distance between the lateral epicondyle and the most prominent point of the medial epicondyle.
- Anteroposterior width (AP-W): The distance between the most anterior cortex point and the line connecting the most posterior point of the lateral and medial condylar.
- Medial anteroposterior width (MAP-W): The distance between the most anterior and posterior point of the medial condyle.
- Lateral anteroposterior width (LAP-W): The distance between the most anterior and posterior point of the lateral condyle.
- **Medial condyle width (MC-W):** The distance between the most medial point and the most lateral point of the medial condyle.

- Lateral condyle width (LC-W): The distance between the most medial point and the most lateral point of the lateral condyle.
- Intercondylar notch width (IN-W): Width of the intercondylar notch.
- Femoral aspect ratio (ML-L/AP-W): The ratio of mediolateral length to anteroposterior width.

#### Results

As a result of the measurements, the mean mediolateral length was 76.1 mm and the mean anteroposterior width was 59.9 mm. The femoral aspect ratio was 1.27. All measurements of distal femur morphology are shown in **Table 1**.

# Table 1 Morphometric parameters of the distal femur.

Parameters	Mean±SD
ML-L (mediolateral length)	76.1±6.2
AP-W (anteroposterior width)	59.9±5.4
MAP-W (medial anteroposterior width)	65.2±5.4
LAP-W (lateral anteroposterior width)	67.8±5.2
MC-W (medial condyle width)	27.3±3.1
LC-W (lateral condyle width)	25.8±2.9
IN-W (intercondylar notch width)	23.8±3.0
ML-L/AP-W (femoral aspect ratio)	1.27±0.1

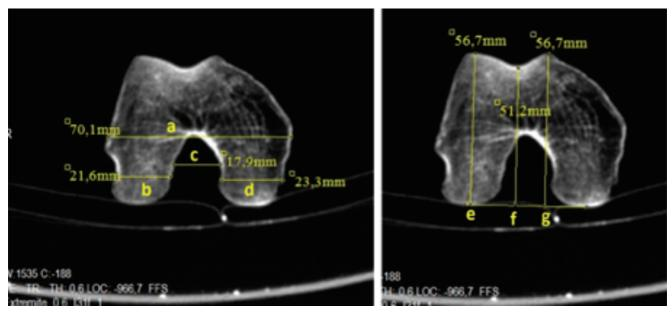

Figure 1. Measurements on CT axial section. The measurements in the figure represent the results in one case. a: mediolateral length, b: lateral anteroposterior width, c: intercondylar notch width, d: medial condyle width, e: lateral anteroposterior width, f: anteroposterior width, g: medial anteroposterior width.

# Discussion

The morphometric parameters of the distal femur are frequently used in various applications such as gender determination, racial and ethnic identification, and determination of baseline data for the design of knee prostheses.<sup>[1,6]</sup> Our study has aimed to enrich the limited literature on distal femur morphology by analyzing CT data obtained for dry bones.

The present study showed that, the mediolateral length of the distal femur was 76.1 mm and the anteroposterior width was 59.9 mm. It was observed that the mediolateral length of the femur was greater than the anteroposterior width, and the ML-L/AP-W ratio was 1.27. This ratio was determined by Phombut et al.<sup>[10]</sup> to be 1.26, showing close similarity to our study.

With improvements in quality of life, changes in lifestyle habits, and increasing life expectancy, the incidence and detection rates of knee diseases are increasing every year. Total knee arthroplasty has made great progress in the general context of the development of orthopedic science in recent years with its wide range of indications and has come to the fore as an important treatment method to improve knee function and quality of life in patients with osteoarthritis, rheumatoid arthritis, and severe knee arthrosis. However, 20% of patients undergoing total knee arthroplasty still report dissatisfaction after surgery.<sup>[11]</sup> Postoperative outcomes after total knee arthroplasty are closely related to knee prosthesis design and prosthesis placement level. For this reason, it is very important that the intraoperatively applied prosthesis fit the patient's knee geometry. Initial designs for total knee arthroplasty included only one-dimensional femoral components, but knowledge of knee anatomy and prosthetic design have improved significantly over the years.<sup>[12]</sup> With the increase in studies indicating the differences in distal femur and proximal tibia morphology, manufacturers have introduced implants of different sizes on a wider scale.<sup>[2,13-17]</sup> Incompatibility between the prosthesis and the osteotomy surface leads to chronic knee pain, instability, and decreased range of motion and may ultimately affect the normal function of the joint.<sup>[18]</sup> An overly large femoral component causes soft tissue compression, which in turn causes painful irritation of the knee tendons and ligaments, while a small femoral component causes increased blood loss through the exposed spongiosa bone. Mueller et al.<sup>[19]</sup> reported an increase in midflexion instability in small-sized femurs and attributed this to a decrease in posterior offset. We think that anatomical studies evaluating distal femur morphology in different race, gender, and age groups should be emphasized in light of the danger of incompatibility of total knee prosthesis designs with bone morphology.

The study had some limitations. First, the study material was dry bone, and dry bone that has lost its vitality and water content may change in volume. Second, we did not have access to data such as the genders, ethnicities, or ages of the skeletons from which these bones originated, and the effects of those variables on femur morphology are well known. In spite of these limitations, however, we think that the measurements we have made based on CT images represent safer results compared to other radiographic measurements, and we anticipate that our study will contribute to the literature when evaluated together with other similar studies.

#### **Conflict of Interest**

The author declare no conflict of interest.

#### **Ethics Approval**

Since the study was conducted from our dry bone CT archive, it does not need ethics committee approval.

#### Funding

The author did not receive financial support from any person or institution for this study.

#### References

- Kim DI, Kwak DS, Han SH. Sex determination using discriminant analysis of the medial and lateral condyles of the femur in Koreans. Forensic Sci Int 2013;233:121–5.
- Mahfouz M, Abdel Fatah EE, Bowers LS, Scuderi G. Three-dimensional morphology of the knee reveals ethnic differences. Clin Orthop Relat Res 2012;470:172–85.
- Pinskerova V, Nemec K, Landor I. Gender differences in the morphology of the trochlea and the distal femur. Knee Surg Sports Traumatol Arthrosc 2014;22:2342–9.
- Cavaignac E, Ancelin D, Reina N, Telmon N, Chiron P. Geometric morphometric analysis reveals ethnic group related differences in the distal femur. Journal of Orthopedic and Trauma Surgery 2016;102: S181.
- Bansal V, Mishra A, Verma T, Maini D, Karkhur Y, Maini L. Anthropometric assessment of tibial resection surface morphology in total knee arthroplasty for tibial component design in Indian population. J Arthrosc Jt Surg 2018;5:24–8.
- Cheng FB, Ji XF, Lai Y, Feng JC, Zheng WX, Sun YF, Fu YW, Li YQ. Three dimensional morphometry of the knee to design the total knee arthroplasty for Chinese population. Knee 2009;16:341–7.
- Yue B, Varadarajan KM, Ai S, Tang T, Rubash HE, Li G. Gender differences in the knees of Chinese population. Knee Surg Sports Traumatol Arthrosc 2011;19:80–8.
- Koh YG, Jung KH, Hong HT, Kim KM, Kang KT. Optimal design of patient-specific total knee arthroplasty for improvement in wear performance. J Clin Med 2019;8:2023.
- Mahoney OM, Kinsey T. Overhang of the femoral component in total knee arthroplasty: risk factors and clinical consequences. J Bone Joint Surg Am 2010;92:1115–21.

#### 4 Özcan C

- Phombut C, Rooppakhun S, Sindhupakorn B. Morphometric analysis and three-dimensional computed tomography reconstruction of Thai distal femur. Applied Sciences 2021;11:1052.
- Gunaratne R, Pratt DN, Banda J, Fick DP, Khan RJK, Robertson BW. Patient dissatisfaction following total knee arthroplasty: a systematic review of the literature. J Arthroplasty 2017;32:3854–60.
- Insall JN, Hood RW, Flawn LB, Sullivan DJ. The total condylar knee prosthesis in gonarthrosis. A five to nine-year follow-up of the first one hundred consecutive replacements. J Bone Joint Surg Am 1983;65:619–28.
- Hitt K, Shurman 2nd JR, Greene K, McCarthy J, Moskal J, Hoeman T, Mont MA. Anthropometric measurements of the human knee: correlation to the sizing of current knee arthroplasty systems. J Bone Joint Surg Am 2003;85:115–22.
- Lonner JH, Jasko JG, Thomas BS. Anthropomorphic differences between the distal femora of men and women. Clin Orthop Relat Res 2008;466:2724–9.

- Barrett WP. The need for gender-specific prostheses in TKA: does size make a difference? Orthopedics 2006;29:S53–5.
- MacDonald SJ, Charron KD, Bourne RB, Naudie DD, McCalden RW, Rorabeck CH. The John Insall Award: gender-specific total knee replacement: prospectively collected clinical outcomes. Clin Orthop Relat Res 2008;466:2612–6.
- Merchant AC, Arendt EA, Dye SF, Fredericson M, Grelsamer RP, Leadbetter WB, Post WR, Teitge RA. The female knee: anatomic variations and the female-specific total knee design. Clin Orthop Relat Res 2008;466:3059–65.
- Kawahara S, Okazaki K, Okamoto S, Iwamoto Y, Banks SA. A lateralized anterior flange improves femoral component bone coverage in current total knee prostheses. Knee 2016;23:719–24.
- Mueller JKP, Wentorf FA, Moore RE. Femoral and tibial insert downsizing increases the laxity envelope in TKA. Knee Surg Sports Traumatol Arthrosc 2014;22:3003–11.

**ORCID ID:** C. Özcan 0000-0002-1541-2484 Correspondence to: Cem Özcan, MD Department of Orthopedics and Traumatology, İzmir Katip Celebi University, School of Medicine, İzmir, Türkiye Phone: +90 532 623 18 20 e-mail: cemozca@gmail.com Conflict of interest statement: No conflicts declared.

# deo**med**.

This is an open access article distributed under the terms of the Creative Commons Attribution-NonCommercial-NoDerivs 4.0 Unported (CC BY-NC-ND4.0) Licence (http://creativecommons.org/licenses/by-nc-nd/4.0/) which permits unrestricted noncommercial use, distribution, and reproduction in any medium, provided the original work is properly cited. *How to cite this article*: Özcan C. Morphological analysis of the distal femur: a radiological study. Anatomy 2023;17(1):1–4.