Case Report

Journal of Emergency Medicine Case Reports

A Different View of Minoca; A Rare Case of Coronary Cameral Fistula

irem Oktay Oğul¹, Enes Ali Aslan¹, Yakup Alsancak¹, Sefa Tatar¹ Necmettin Erbakan University Faculty of Medicine, Department of Cardiology, Konya, Türkiye

Abstract

Coronary cameral fistula (CCF) is defined as an abnormal connection between the coronary artery and the heart chambers. Although rare, most area symptomatic. It is less likely to be seen in older age. It usually starts from the right coronary artery and ends in the right ventricle or right atrium. Often detected incidentally, CCFs can also present with symptoms of heart failure or rarely with anginal symptoms. We report a case of coronary cameral fistula presenting with a prediagnosis of acute coronary syndrome in our clinic. We aimed to contribute to the literature by sharing a rare case of coronary cameral fistula presenting with a diagnosis of acute coronary syndrome especially in emergency departments.

Keywords: Angina pectoris, coronary angiography, coronary cameral fistula, stealing syndrome

Introduction

A coronary cameral fistula is defined as an abnormal connection between the coronary artery and the heart chambers (1). The most common coronary artery fistula is the fistula originating from the right coronary artery and spillingin to the right ventricle. Fistula sterminating in the left atrium or left ventricle are rare (2). In particular, CCFs originating from all three epicardial coronary arteries are rare but can be clinically significant. These cases may present with acute coronary syndrome causing steal syndrome. Since there is often no underlying obstructive lesion, these cases may be diagnosed as myocardial infarction with out obstructive coronary arteries (MINOCA) (3).

Case Report

A 51 years old male patient was admitted to the emergency room with a complaint of stabbing chest pain for the last one week. In his anamnesis, he described that the chest pain increased with exertion and radiated to the back. It was learned that he had no known disease and coronary history, was a 20 pack/year smoker, had no family history and was not taking any medication regularly. Vital signs in the emergency room

revealed a blood pressure of 120/80 mmHg, pulse rate of 85 perminute and saturation was 95%. Electrocardiography (ECG) showed sinus rhythm V 1-6 with T negativity 85/ min (Figure-1). Echocardiography revealed no wall motion defect and no major valve pathology. Laboratory findings showed renal function tests within normal range, C-reactive protein within normal range, haemoglobulin level 17.6 gr/ dl, HS Troponin-T level 12.9 ng/l (upper limit 14 ng/l). At 3 hours, the control HS Troponin-T level was 69.2 ng/l and the patient was hospitalized in the coronary intensive care unit with a prediagnosis of acute coronary syndrome. Coronary angiography was performed during follow-up. Angiography showed dilatation in the main coronary artery (LMCA), ectasia in the left anterior descending artery (LAD) and circumflex artery (CX), and diffuse tortuosity in the coronaries. CCF formed by the LAD, CX and right coronary artery (RCA) together and spilledin to the left ventricle. Opaque filling was observed in the left ventricle (Figure-2). Although the patient had a low body mass index, dilatation of the coronary arteries was thought to be the effect of steal syndrome caused by multiple fistulas. The patient was admitted to the coronary intensive care unit with medical follow-up. The patient's medical treatment was adjusted as acetylsalicylicacid (ASA) 100 mg pill 1x1, metaprolol 50

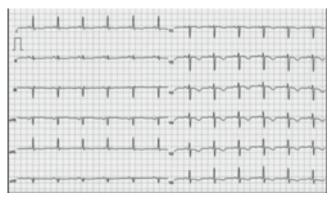

Figure 1. T negativity in leads V1-6 in normal sinus rhythm

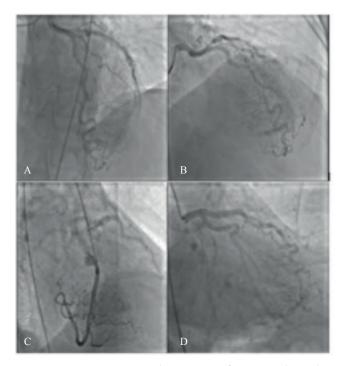

Figure 2. Coronary angiography images. Left anterior descending artery (A,B), right coronary artery (C) and circumflex artery (D) and left ventricular microfistulas in different views

mg pill 1x1, and rosuvastatin 20 mg pill 1x1 due to an LDL cholesterol level of 149 mg/dl. In the patient who currently had nosigns of heart failure, medical treatment was decided primarily in terms of CCF. The patient was discharged with the recommendation of out patient follow-up.

Discussion

CCFs are rare coronary anomalies. Especially CCFs opening into the left ventricle are less common in the literature (1). When we look at the etiology, the most common cause of CCFs is abnormal embryogenesis (4). While the diagnosis can be made at any age, the diagnosis is usually made in early childhood when a heart murmur occurs in an asymptomatic child or in a child with symptoms of heart failure. However, cases of CCF diagnosed at an advanced age with anginal complaints and signs of acute heart failure are seen in the literature (5). It may cause anginal symptoms by causing heart failure symptoms and steal syndrome. (6). When we look at the literature, we can see that patients with CCF also present with acute coronary syndrome (2, 4, 5). As in the case reported by Alsancak Y et al., CCFs originating from all three coronary arteries cause steal syndrome and are often diagnosed with a prediagnosis of acute coronary syndrome (7). The absence of an occlusive lesion after angiography in these patients with high troponin levels suggests atherosclerosis at the microvascular level and the diagnosis of MINOCA (3).

Conclusion

Angiography performed with suspicion of stenosis in the coronary arteries and finding a CHF instead of a stenosis may be considered lucky in these patients. The size of the fistula and the possibility that it may lead to heart failure in the follow-up will be the other side of the unlucky coin.

Consent statement: Written informed consent was obtained from the patient(s) for publication of this case report, including accompanying image.

Declaration of competing interest: The remaining authors declare that they have no competing interests.

References

- 1. Mansour, M.K. and S. Nagalli, Coronary cameral fistula. 2020.
- Minhas, A.M.K., et al., Coronary-cameral fistula connecting the left anterior descending artery and the first obtuse marginal artery to the left ventricle: a rare finding. Case Reports in Cardiology, 2017. 2017.
- 3. Pepine, C.J., ANOCA/INOCA/MINOCA: Open artery ischemia. American heart journal plus: cardiology research and practice, 2023. 26: p. 100260.
- 4. Sharma, U.M., A.F. Aslam, and T. Tak, Diagnosis of coronary artery fistulas: clinical aspects and brief review of the literature. International Journal of Angiology, 2013: p. 189-
- 5. Bigdelu, L., et al., Coronary cameral fistula manifested as angina pectoris in a 40-year old female. European Journal of Case Reports in Internal Medicine, 2023. 10(12).
- 6. Angelini, P., et al., Coronary artery anomalies. 1999: Baltimore: Lippincott Williams & Wilkins.
- 7. Alsancak, Y., et al., An Impressive Image of a Coronary-Cameral Fistula: A New Case Report. Erciyes Medical Journal, 2017.39(3).