A Potential Danger for Children: Anthrax

Çocuklar İçin Potansiyel Bir Tehlike: Şarbon

Osman YEŞİLBAŞ¹, Zerrin Karakuş EPÇAÇAN², Ela CEM², Bekir ÇELEBİ³

- ¹ Pediatric İntensive Care Specialist, University of Health Sciences, Van Training and Research Hospital, Van, Turkey
- ² Pediatrist, University of Health Sciences, Van Training and Research Hospital, Pediatrics, Van, Turkey
- ³ Doctor of Veterinary Medicine, Public Health Institution of Turkey, National High Risk Pathogens Reference Laboratory, Ankara, Turkey

Sorumlu Yazar / Corresponding Author

Dr. Osman YEŞİLBAŞ

Specialist of Pediatric Intensive Care, University of Health Sciences, Van Training and Research Hospital, Van, Turkey

Tel: +90 533 541 97 22,

E-mail: drosmanyesilbas@gmail.com

Geliş tarihi / Received: 27.03.2018 Kabul tarihi / Accepted: 13.07.2018

Herein we report a cutaneous anthrax in a child from eastern region of Turkey. A six-year-old girl has admitted pediatric emergency clinic with a black eschar on her right thumb. The patient's parents described an erythematous painless papule on this region starting five days ago. There was no prior history of insect bite or trauma. Her parents job was livestock farming and living in an area endemic for anthrax. The body temperature was 36.7°C, pulse rate was 105/min, blood pressure was 95/65 mm/Hg, and respiratory rate was 24/min. A 1.5x1.5 cm irregular and black skin eschar was detected on the right thumb with central necrotic appearance (Figure 1). Examination of other systems was normal. Laboratory examinations showed that the leukocyte count was 12770 mm³ and Creactive protein level was 0.55 mg/dL (normal: 0-0.8 mg/dL). Other laboratory results were normal. Lesion swab and blood samples were taken for Bacillus anthracis culture but no bacterial growth was observed. Although blood polymerase chain reaction (PCR) was negative, PCR of the swab specimen obtained from lesion was positive for B. anthracis plasmids (pXO1 and pXO2) (Figure 2). According to the WHO guidelines, the primers PA5-PA8 for the amplification of the protective antigen broad region of plasmid pXO1 and the CAP 1234-CAP 1301 primers for amplification of the plasmid pXO2 capsular region were used in the PCR reaction (4). The PCR reaction was run on a Qiagen RotorGene 6000 (Hilden Germany) Real-time instrument using Evagreen qPCR master mix (Bio-Rad Lab Inc USA). Cutaneous anthrax was diagnosed and the patient was hospitalized.

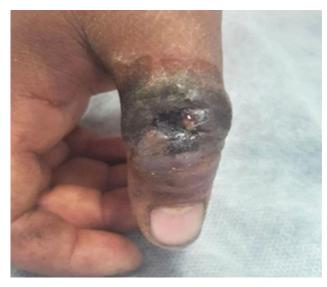

Figure 1. A 1.5x1.5 cm irregular and black skin eschar on the right thumb with central necrotic appearance

Yeşilbaş et al. Cutaneous Anthrax

Intravenous ampicillin-sulbactam was administered for five days. The lesion began to heal after the fifth day of treatment and the patient was discharged from hospital with intramuscular ampicillin-sulbactam.

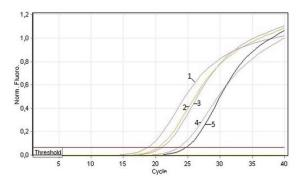

Figure 2. Real-time PCR amplification plot: 1- PA *B.anthracis* Max Sterne strain, 2 –PA *B.anthracis* Wild strain (RSKK 97018), 3- CAP *B.anthracis* wild strain (RSKK 97018), 4- CAP Patient swap sample, 5-PA Patient swap sample

Bacillus anthracis, the etiological agent of cutaneous anthrax, is a gram-positive, rod-shaped, sporulating and toxin-producing bacterium. Cutaneous anthrax is the least severe and the most common form of the disease (approximately 95 % of all reported cases). The other more severe forms of the disease are gatrointestinal and inhalational anthrax. Anthrax is hyperendemic/epidemic in Turkey particularly in the eastern and southeastern regions (1,2). The diagnosis of anthrax depends on clinical suspicion and the cutaneous anthrax lesion is so characteristic therefore the diagnosis is usually not overlooked. In recent years, PCR-based systems have successfully performed in suspicious cases in addition to culture and gram staining methods (2,3).

Cutaneous anthrax should be considered in any patient with a painless black necrotic eschar who lives in an endemic area.

Conflict of Interest: No conflict of interest was declared by the authors.

References

- Head BM, Rubinstein E, Meyers AF. Alternative pre-approved and novel therapies for the treatment of anthrax. BMC Infect Dis 2016;16(1):621.
- Tekin R, Sula B, Deveci O, Tekin A, Bozkurt F, Ucmak D, et al. Cutaneous anthrax in Southeast Anatolia of Turkey. Cutan Ocul Toxicol 2015;34(1):7-11.
- Ozanich RM, Colburn HA, Victry KD, Bartholomew RA, Arce JS, Heredia-Langner A, et al. Evaluation of PCR Systems for Field Screening of Bacillus anthracis. Health Secur 2017;15(1):70-80.
- WHO/EMC/ZDI/98.6. Guidelines for the Surveillance and Control of Anthrax in Human and Animals. 3rd edition. Principal Author: PCB Turnbull