Can leflunomide prevent methotrexate induced liver toxicity?

Leflunomid methotrexat'a bağlı karaciğer toksisitesini önleyebilir mi?

Ufuk Kutluana, Nevin Oruç, Selma Dinçer Tekekoğlu, Neşe Çallı Demirkan, Beyza Akdağ, Mustafa Yılmaz, Nadir Yönetçi, Ömer Özütemir

Gönderilme tarihi: 03.02.2017

Kabul tarihi: 26.03.2018

Abstract

Purpose: Long-term clinical use of methotrexate is connected with a raised risk of liver injury and fibrosis. Leflunomide is a disease-modifying drug. Leflunomide has a powerful inhibitory effect on nuclear factor kappa B activation. Leflunomide also presents antioxidant activity. In this experimental study, we aimed to investigate the effects of leflunomide treatment on methotrexate -induced hepatotoxicity.

Materials and methods: Thirty-nine rats were divided into 4 groups. A single dose of 20mg/kg methotrexate was injected intraperitoneally for methotrexate-induced hepatotoxicity. After induction, leflunomide (10 mg/kg) was administered into the stomach for consecutive 5 days. Then, serum samples and homogenated liver tissues were collected for analyzed serum alanine aminotransferase, alkaline phosphatase, superoxide dismutase activity, myeloperoxidase activity, glutathione levels and assessment of histopathology.

Results: Leflunomide treatment significantly ameliorated total histopathologic score according to semiquantitative scale compared to the untreated group, (Pathological score 1.1+0.7 versus 5.1+2 respectively, p<0,01). Leflunomide treatment significantly ameliorated Kuppfer cell activation. (Elevation of the activated Kupffer cells score were 0.2+0.6 and 2.5+1.01 respectively, p = 0.001). The serum alanine aminotransferase, alkaline phosphatase levels were lower and glutathione levels, myeloperoxidase activity, and superoxide dismutase activity were similar between leflunomide treated and untreated methotrexate toxicity groups.

Conclusion: Leflunomide treatment ameliorated methotrexate induced liver toxicity in this experimental model.

Key words: Leflunomide, methotrexate, liver toxicity

Kutluana U, Oruç N, Dinçer-Tekekoğlu S, Çallı-Demirkan N, Akdağ B, Yılmaz M, Yönetçi N, Özütemiz Ö. Can Leflunomide prevent methotrexate induced liver toxicity? *Pam Med J* 2018;11(3):321-327.

Özet

Amaç:Uzun dönem methotrexat kullanımı artmış karaciğer hasarı ve fibrozis riski ile ilişkilidir. Leflunomid hastalık modifiye edici bir ilaçtır. Leflunomid nükleer faktör kappa B aktivasyonunun güçlü bir inhibitörüdür. Aynı zamanda anti-oksidan aktivitesi de vardır. Bu deneysel çalışmada methotrexat'ın neden olduğu karaciğer toksisitesinde leflunomid tedavisinin etkinliği araştırılmıştır.

Gereç ve yöntem: 39 rat 4 gruba ayrılmıştır. Methotrexat'a bağlı karaciğer toksisitesi tek doz 20mg/kg methotrexat'ın periton içine injeksiyonu ile oluşturulmuştur. Ardından leflunomid 5 gün boyunca 10 mg/ kg dozda verilmiştir. Ardından serum örnekleri ve homojenize karaciğer örnekleri toplanmıştır. Serum alanın aminotransferaz, alkalın fosfataz, superoxide dismutaz, myeloperoxidaz aktivitesi, glutatyon düzeyleri çalışılmış ve histopatolojik değerlendirme yapılmıştır.

Bulgular: Leflunomid tedavisi tedavi almayan gruba göre karaciğer semikantitatif skalaya bağlı histopatolojik değerlendirmede anlamlı düzelme sağlamıştır (Patolojik skor 1.1+0.7 ve 5.1+2, p<0,01). Leflunomid tedavisi Kuppfer hücre aktivasyonunu anlamlı derecede iyileştirmiştir. (Aktive Kuppfer hücre skorunda yükselme 0.2+0.6 ve 2.5+1.01, p = 0.001). Leflunomid tedavisi alan grupta Methotrexat toksisite grubuna göre serum alanın aminotransferaz, alkalın fosfataz düzeyleri düşük, glutatyon seviyesi, superoxide dismutaz ve myeloperoxidaz aktivitesi benzer bulunmuştur.

Sonuç: Bu deneysel modelde leflunomid tedavisi methotrexat'a bağlı karaciğer toksisitesini iyileştirmektedir.

Ufuk Kutluana, Dr.Öğr.Üyesi, Uşak Üniversitesi Tıp Fakültesi Gastroenteroloji Bilim Dalı, UŞAK, e-posta: drufukkanas@gmail.com (orcid. org/0000-0002-2323-5756) (Sorumlu Yazar)

Nevin Oruç, Prof.Dr., Ege Üniversitesi Tıp Fakültesi Gastroenteroloji Bilim Dalı, İZMİR, e-posta: nevin.oruc@ege.edu.tr (orcid.org/0000-0002-3057-6452)

Selma Dinçer Tekekoğlu, Uzm.Dr. Pamukkale Üniversitesi Tıp Fakültesi İç Hastalıkları Ana Bilim Dalı, DENİZLİ, e-posta:selmatekekoglu@ mynet.com(orcid.org/0000-0002-5824-3158)

Neşe Çallı Demirkan , Prof. Dr., Pamukkale Üniversitesi Tıp Fakültesi Patoloji Bilim Dalı, DENİZLİ, e-posta: ndemirkan@pau.edu.tr (orcid. org/0000-0001-5860-100X)

Beyza Akdağ , Prof. Dr., Pamukkale Üniversitesi Tıp Fakültesi Biyoistatistik Bilim Dalı, e-posta: bakdag@pau.edu.tr (orcid.org/ 0000-0002-2570-3445)

Mustafa Yılmaz, Prof. Dr., Pamukkale Üniversitesi Tıp Fakültesi Gastroenteroloji Bilim Dalı, DENİZLİ, e-posta: mustafayilmaz@pau.edu.tr (orcid. org/0000-0003-4541-172X)

Nadir Yönetçi Prof. Dr., Pamukkale Üniversitesi Tıp Fakültesi Gastroenteroloji Bilim Dalı, DENİZLİ, e-posta: nyonetci@pau.edu.tr (orcid. org/0000-0001-5920-4372)

Ömer Özütemiz , Prof. Dr., Ege Üniversitesi Tıp Fakültesi Gastroenteroloji Bilim Dalı, İZMİR, e-posta: omer.ozutemiz@ege.edu.tr(orcid.org/0000-0002-6960-4043)

Anahtar sözcükler:Leflunomid, methotrexat, karaciğer toksisitesi

Kutluana U, Oruç N, Dinçer-Tekekoğlu S, Çallı-Demirkan N, Akdağ B, Yılmaz M, Yönetçi N, Özütemiz Ö. Leflunomid methotrexat'a bağlı karaciğer toksisitesini önleyebilir mi? *Pam Tıp Derg* 2018;11(3);321-327.

Introduction

Methotrexate (MTX), is an inhibitor of folic acid synthesis. MTX have been used to treat psoriasis, psoriatic and rheumatoid arthritis, leukemia, sarcoidosis, vasculitis and inflammatory bowel disease [1].

Long-term clinical use of MTX is connected with a raised risk of liver injury and fibrosis [2]. About 3% of rheumatoid arthritis (RA) patients, on low dose MTX evolve critical liver fibrosis [3]. Additionally, patients with psoriasis have a much more significant risk for liver fibrosis, with reported incidences ranging from 8 to 23%, leading to recommendations for assessment of liver damage after every 1.5 g of total intake [4]. MTX-induced liver toxicity is an outcome of many factors including total applied dosage, hepatoxicity predisposing factors, underlying disease and presence of genetic and molecular apoptotic factors [5].

Leflunomide (N-[4-tri-urormethylphenyl]-5methylisoxazol-4-carboxamide) was created as disease-modifying antirheumatic drug [6]. Leflunomide is a pro-drug that is metabolized to active A77 1726 (N- [4-tri-urormethylphenyl]-2-cyano-3-hydroxy-crotonic acid amide). A77 1726, is a potent inhibitor of nuclear factor kappa β (NF-K β) activation induced by tumor necrosis factor (TNF) and various inflammatory agents [7]. In addition, Leflunomide presents antioxidant activity. Leflunomide inhibits the release of reactive oxygen species (ROS) from leukocytes [8]. Ozturk et al. [9] showed that leflunomide had antioxidant properties in septic rats. Manna [10] demonstrated that Leflunomide reduced TNF related cellular responses and blocked TNF-induced caspase activation and decreased TNF-induced ROS generation and lipid peroxidation. Yao et al. [11] demonstrated that leflunomide diminished proinflammatory cytokines with the formation of malondialdehyde (MDA) and nitric oxide (NO) and raised antioxidant activity in CCl4-induced liver injury. Leflunomide is also commonly used in combination with MTX in certain autoimmune disorders. However, there is no experimental or clinical study investigating the effects of leflunomide in MTX toxicity.

In this study, we aimed to explore the role of leflunomide in the prevention of MTX induced hepatoxicity.

Materials and methods

All experiments were conducted with approval of the Animal Research Committee at Pamukkale University Medical Center, Denizli, Turkey (Date: 17.02.2009, Number: B.30.2.P AÜ.0.01.00.00.400-1/10). Wistar albino rats purchased from Pamukkale University Faculty of Medicine Research Laboratory. All experiments were conducted with the approval of the Animal Research. The experimental study included 39 male Wistar albino rats (185-254 g). Before experiments, animals were given free passage to food and water. The room was maintained on a 12 hours light-dark cycle and at a temperature of 24°C. Food was withdrawn 12 hours before the experiment.

MTX (Methotrexate; Onco-Tain Mayne Pharma Pty Ltd) was injected intraperitoneally. After one dose of MTX (in physiological saline, mg/kg), either carboxymethylcellulose 20 (Group 1, n=9) or leflunomide (Arava; Aventis Pharmaceuticals) 9 mg/kg/day (group 2, *n*=10) was given intragastrically for the sequential 5 days. Because of leflunomide was insoluble in water; 1% sodium carboxymethylcellulose (CMC) was used as a vehicle. In this study, the model of the MTX-induced liver toxicity was applied according to Uraz et al. [12] and leflunomide was administered according to a previous report [11]. In group 3, following a single dose, intraperitoneally saline injection leflunomide was administered 9 mg/kg/day intragastrically for the consecutive 5 days. In group 4 following a single dose intraperitoneally physiological saline injection,1% CMC was given intragastrically for the sequential 5 days. After 5 days, all the animals were sacrificed. After decapitation, intracardiac blood was collected and liver was removed. The liver tissue samples

were put in 10% neutral buffered formaldehyde solution for histopathological examination or stored at -70 C for subsequent determination of activities of myeloperoxidase (MPO), superoxide dismutase (SOD) and glutathione (GSH) levels. Serum alanine aminotransferase (ALT) and alkaline phosphatase (ALP) were measured using Abbott Architect C8000 autoanalyzer with commercial kits. The results are expressed as IU/L.

Biochemical analysis

Glutathione (GSH) assays

GSH assay was applied according to the previous report in the literature [13]. Tissue GSH levels are indicated as µmolGSH/g tissue.

Myeloperoxidase (MPO) activity

MPO activity was measured according to the previous report in the literature [14]. Results were expressed as U/g tissue.

Superoxide dismutase (SOD) activity

Total liver SOD activity was determined according to the previous report in the literature [15]. SOD activity was expressed as U/mg protein.

Histopathological preparation and analysis

Microscopic scoring was evaluated by one experienced pathologist, who was unaware of the treatment groups. The light microscopic investigation was done following stained hematoxylin and eosin (H&E). Histopathological examination was graded according to two different systems. First, semiquantitative oxidant liver injury was graded according to Demling and Sener et al [16, 17]. Second, MTX induced liver toxicity was graded according to the Roenigk classification ranging from grade 1 to grade 4 [18].

Statistical analyses

SPSS 10.0 package program was used for analyses. Methods including Kruskal Wallis Variance Analysis, Post-hoc comparisons, Mann Whitney U test, Bonferroni Correction were used for calculation. The statistical signification was set at p<0.05.

Results

Administration of one dose MTX 20 mg/ kg induced liver toxicity characterized by high concentrations of serum ALT, and ALP levels which were 56.7+9.13 IU/L, 514+120 IU/L in group 1. Control group 4 had ALT and ALP levels 27+13 IU/L and 103+121 IU/L respectively (p=0.0001). Histopathologic score according to semiquantitative scale were significantly higher in MTX induced liver injury group 1 compared to control group 4. (5.1+2 vs 2.1+1.8 score p=0.03). Rising in Kuppfer cell activation is one of the criteria in semiguantitative scale. Increase in the number of activated Kupffer cells score of group 1 were detected significantly higher than that of group 4 (2.5+1.01 versus 0.9+1.1, p=0.01), (Figure 1a). Tissue GSH levels of the group 1 were measured significantly lower than that of the group 4 (9.6+1.4µmolGSH/ g tissue versus 13,01+1.8 μ mol GSH/ g tissue p=0.02). Results of biochemical tests including levels of ALT, ALP, GSH, SOD, and MPO are summarized in Table 1.

Table 1. Biochemical results and tissue glutathione (GSH), superoxide dismutase (SOD),myeloperoxidase (MPO) levels of groups.

Groups	ALT (IU/L)	ALP (IU/L)	GSH (µmolGSH/ g tissue)	SOD (U/mg prot)	MPO (U/mg prot)
1. MTX+CMC	56.7 <u>+</u> 9.13*	514 <u>+</u> 120*	9,6 <u>+</u> 1.3†	4.7 <u>+</u> 0.2	7.8 <u>+</u> SD 3.2
2.MTX+leflunomide	40.68 <u>+</u> 13.6	169 <u>+</u> 234	10,9 <u>+</u> 0.8	5.2 <u>+</u> SD 0.60	5.65 <u>+</u> SD 1.9
3. Leflunomide	33 <u>+</u> 12	211 <u>+</u> 48.0	11,02 <u>+</u> 1.4	5.1 <u>+</u> SD 0.63	3.5 <u>+</u> 1.3
4. CMC (Control)	27 <u>+</u> 13	103 <u>+</u> 121	13,01 <u>+</u> 1.8	5.4 <u>+</u> 0.8	4.6 <u>+</u> 0.9

MTX, methotrexate; ALT, alanine aminotransferase; CMC, sodium carboxymethylcellulose.

*p < 0.05. Group 1 compared to group 2, group 3 and 4.

tp< 0.05. Group 1 compared to group 4.

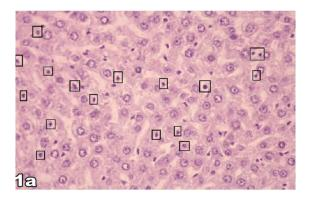

Figure 1a. Histopathological section of liver showing an increase in the number of activated Kupffer cells (square) which is one of the criteria in semiquantitative oxidant liver injury score (H&E stain x400).

Group 2 was treated with both MTX an leflunomide in order to evaluate effects of leflunomide on MTX toxicity.Serum ALT levels of the group 2 were measured significantly lower than the levels of group 1 (40.68+13.6 IU/L versus 56.7+9.13 IU/L, p=0.0001). Serum ALP levels of the group 2 were measured significantly lower than that of the group 1 (169+234 IU/L versus 514+120 IU/L, p=0.0001). GSH levels of tissue in the group 2 were measured higher than that of group 1, but the difference was not significant (10.93±0.8 µmolGSH/ g versus 9.6±1.41 µmolGSH/ g, p>0.05). Tissue SOD levels of the group 2 were measured slightly higher than that of the group 1. (5.2±0.6 U/ mg versus 4.7+0.2 U/mg, p>0.05). Although statistically non-significant tissue MPO levels in group 2 were measured lower than that of the group 1 (5.6±1.9 U/mg versus 7.8±3.2 U/mg, *p*>0.05).

Total histopathologic score according to semiquantitative s cale in group 2 was lower than group 1 (1.1+0.7 versus 5.1+2 respectively, p=0.0001). Leflunomide significantly ameliorated Kuppfer cell activation. Rising in the number of activated Kupffer cells score was suppressed from 2.5+1.01 to 0.2+0.6, p<0.001 in group 1 and group 2 respectively (Figure 1b). Results of semiquantitative oxidant liver injury score of all groups are summarized in Figure 2.

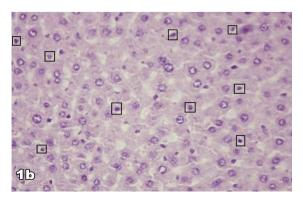

Figure 1b. Histopathological section of liver from MTX group treated with leflunomide showing less increase in the number of activated Kupffer cells (square) which is one of the criteria in semiquantitative oxidant liver injury score (H&E stain x400).

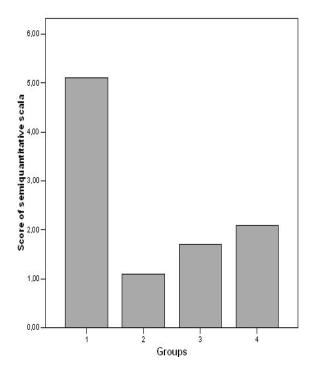

Figure 2. Results of the semiquantitative oxidant liver injury score of all groups. Total score in MTX + leflunomide (Group 2) group was significantly lower than MTX + CMC (Group 1) (1.1+0.7 versus 5.1+2 respectively, p<0.01).

According to Roenigk classification, 22.1% of rats were grade1 and 77.8% of rats were grade 2 in group 1. According to Roenigk classification, 100% of rats were grade1 in group 2. The difference between group 1 and 2 was statistically significant (p=0.001). This difference between two group Roenigk score a

consequence of significantly different nuclear pleomorphism score which is one of the criteria in Roenigk classification. Rising in the number of activated Kupffer cells score was found 2.25+1.38 in the liver specimens of grade 2 according to Roenigk classification. Rising in the number of activated Kupffer cells score was found 0.84+1.04 in the liver specimens of grade 1 according to Roenigk classification. This difference was statistically significant (p<0.001). In this study fibrosis or cirrhosis were not detected in any of the liver specimens.

Discussion

The results of our study showed that leflunomide treatment ameliorated MTX induced liver toxicity. It has been suggested that combined therapy with MTX and leflunomide was safe in a previous report [19]. However, it is not known if MTX toxicity is less common in patients using leflunomide concomitantly for their autoimmune diseases.

MTX induced hepatotoxicity appears to be an outcome of the interaction of many factors: [9]. Cytosolic NADP-dependent dehydrogenase and NADP malic enzymes are suppressed by MTX. Diminished reserve of NADP caused by MTX decreases glutathione levels which eventually make hepatocytes tender to damage from reactive oxygen molecules like superoxide anions, hydroxyl radicals, hydrogen peroxide and hypochlorite radicals [20]. The new investigations about the mechanism of MTX related liver injury concentrate on apoptosis and apoptotic genes [9]. Caspase activity found to be directly associated with apoptosis [21].

A metabolite of leflunomide, A77 1726, is a powerful inhibitor of NF-KB activation [13]. Leflunomide presents antioxidant activity [14,15] and has a suppressive effect on TNF-induced caspase activation [16]. Although many treatment modalities such as ursodeoxycholic acid [12], N-acetylcysteine [22], grape seed extract [23] and melatonin in MTX induced liver toxicity treatment were experienced [24]. Beneficial effects of leflunomide have been demonstrated on experimental models of liver injury including CCI, induced [11], biliary obstructed [25], T cellmediated [26] or acetaminophen-induced liver injuries [27] in previous reports. In this study, we found that leflunomide significantly suppressed histopathologic damage and decreased serum levels of ALT, ALP in MTX induced liver toxicity. The liver GSH, MPO, and SOD levels were similar between leflunomide treated and untreated groups. These results suggest that the effect of leflunomide on MTX induced liver toxicity was independent of its antioxidant activity.

leflunomide In this study treatment significantly decreased the number of activated Kupffer cells in MTX induced liver toxicity. Little is known about the MTX induced liver toxicity and its relation to Kupffer cell activation in the literature. Hall et al. [28] demonstrated enlarged and activated Kupffer cells in an experimental model of MTX induced liver toxicity in rats. Our results suggested that MTX induced liver toxicity was strongly related to Kupffer cell activation. Beside, Kupffer cell activation was highly correlated with worse Roenigk histopathologic grade. Kupffer cells are the largest group of the mononuclear phagocytic system [29]. Many of the immunological critical roles of Kupffer cells are related their high activity of the NF-KB family of transcription factors [30]. Many inhibitors of NF-KB, such as caffeic acid [31], pyrrolidine dithiocarbamate [32] resveratrol [33], silymarin [34], thalidomide [35], spiriluna [36] and berberine [37] have shown antinecrotic, anticholestatic, antifibrotic and anticancer activities in the liver. Bilasy SE et al [38] reported that leflunomide and MTX combination had more hepatotoxic effect in a rat model of RA. Curtis et al. [39] suggested that the combination of MTX and leflunomide was associated with more risk of hepatotoxicity than MTX monotherapy in human. Our study is in disagreement with these reports. In our experiment, biochemical results and histopathologic analysis of liver suggested that leflunomide significantly ameliorates MTX induced liver toxicity.

One of the limitations of our study is lack of fibrosis in our MTX induced liver injury model in experimental groups. Therefore we were not able to test the effects of leflunomide in MTX induced liver fibrosis. As already known cumulative MTX usage may lead advanced liver fibrosis and even cirrhosis in patients and the potential effect of leflunomide on liver fibrosis should be investigated in similar experimental models. Lack of NF-KB measurement is also another limitation of our study. However, potent inhibitory effects of leflunomide on NF-KB is already known and was expected as one of the protective mechanism of it on MTX injury in this study. In conclusion, our study shows that leflunomide has protective properties in MTX triggered liver toxicity and the preventive effect of leflunomide on the MTX induced liver toxicity may be related to its effect on inhibition of Kuppfer cell activation. Further experimental studies are needed to explain exact mechanism of protective effects of leflunomide on MTX induced liver toxicity. Prospective clinical studies surging the prevalence of liver toxicity in long-term MTX and leflunomide usage in, as for example, RA patients might also give hints about the clinical reflection of our experimental study.

Acknowlegment: The authors declare no conflict of interest.

References

- Feagan BG, Alfadhli A. Methotrexate in inflammatory bowel disease. Gastroenterol Clin North Am 2004;33:407-420
- Richard S, Guerret S, Gerard F, Tebib JG, Vignon E. Hepatic fibrosis in rheumatoid arthritis patients treated with methotrexate: application of a new semi-quantitative scoring system. Rheumatology (Oxford)2000;39:50-54.
- Beyeler C, Reichen J, Thomann SR, Lauterburg BH, Gerber NJ. Quantitative liver function in patients with rheumatoid arthritis treated with low dose methotrexate: A longitudinal study. Br J Rheumatol 1997;36:338-344.
- Boffa MJ, Chalmers RJ, Haboubi NY, Shomaf M, Mitchell DM. Sequential liver biopsies during long-term methotrexate treatment for psoriasis: A reappraisal. Br J Dermatol 1995;133:774-778.
- Neuman MG, Cameron RG, Haber JA, Katz GG, Malkiewicz IM, Shear NH. Inducers of cytochrome P450 2E1 enhance methotrexate induced hepatotoxicity. Clin Biochem 1999;32:519-536.
- Mladenovic V, Domljan Z, Rozman B et al. Safety and effectiveness of leflunomide in the treatment of patients with active rheumatoid arthritis. Results of a randomized, placebo-controlled, phase II study. Arthritis Rheum 1995;38:1595-1603.
- MannaSK, Aggarwal BB. Immunosuppressive leflunomide metabolite (A77 1726) blocks TNF-dependent nuclear factor-kappa β activation and gene expression. J Immunol. 1999;162:2095-2102.
- Bartlett RR, Anagnostopulos H, Zielinski T, Mattar T, Schleyerbach R. Effects of leflunomide on immune responses and models of inflammation. Springer Semin Immunopathol 1993;14:381-394

- Özturk E, Demirbilek S, BegecZ, et al. Does leflunomide attenuate the sepsis-induced acute lung injury? Pediatr Surg Int 2008;24:899-905
- Manna SK, Mukhopadhyay A, Aggarwal BB. Leflunomide suppresses TNF-induced cellular responses: effects on NF-kappa B, activator protein-1, c-Jun N-terminal protein kinase, and apoptosis. J Immunol. 2000;165:5962-5969.
- Yao HW, Li J, Chen JQ, Xu SY. Inhibitory effect of leflunomide on hepatic fibrosis induced by CCl₄ in rats. Acta Pharmacol Sin 2004;25:915-920.
- Uraz S, Tahan V, Aygun C, et al. Role of ursodeoxycholic acid in prevention of methotrexate-induced liver toxicity. Dig Dis Sci 2008;53:1071-1077.
- Akerboom TP, Sies H. Assay of glutathione, glutathione disulfide and glutathione mixed disulfides in biological samples. Methods Enzymol 1981;77:373-382.
- Hillegass LM, Griswold DE, Brickson B, Albrightson WC, Assessment of myeloperoxidase activity in whole rat kidney. J Pharmacol Methods 1990;24:285-295.
- Sun Y, Oberley LW, Li Y. A simple method for clinical assay of superoxide dismutase. Clin Chem 1988;34:497-500.
- Demling R, Lalonde C, Knox J, Youn Y, Zhu D, Daryani R. Fluid resuscitation with deferoxamine prevents systemic burn induced oxidant injury. J Trauma 1991;31:538-543.
- Sener G, Toklu H, Kapucu C, et al. Melatonin protects against oxidative organ injury in a rat model of sepsis. Surg Today 2005;35:52-59.
- Roenigk HH, Auerbach R, Weinstein GD. Use of methotrexate in psoriasis. Arch Dermatol 1972;105:363-365.
- Alves JA, Fialho SC, Morato EF, et al. Liver toxicity is rare in rheumatoid arthritis patients using combination therapy with leflunomide and methotrexate. Rev Bras Reumatol. 2011;51:141-144.
- Borg EJ, Seldenrijk CA, Timmer R. Liver cirrhosis due to methotrexate in a patient with rheumatoid arthritis. Neth J Med 1996;49:244-246.
- 21. Kobayashi K, Terada C, Tsukamoto I. Methotrexateinduced apoptosis in hepatocytes after partial hepatectomy. Eur J Pharmacol 2002;438:19-24.
- Cetinkaya A, Bulbuloglu E, Kurutas EB, Kantarceken B. N-acetylcysteine ameliorates methotrexateinduced oxidative liver damage in rats. Med Sci Monit 2006;12:274-278.
- 23. Cetin A, Kaynar L, Kocyigit I. et al. Role of grape seed extract on methotrexate induced oxidative stress in rat liver. Am J Chin Med 2008;36:861-872.
- Jahovic N, Cevik H, Sehirli AO, Yeğen BC, Sener G. Melatonin prevents methotrexate-induced hepatorenal oxidative injury in rats. J Pineal Res 2003;34:282-287.

- Karaman A, Iraz M, Kirimlioglu H, Karadag N, Tas E, Fadillioglu E. Hepatic damage in biliary-obstructed rats is ameliorated by leflunomide treatment. Pediatr Surg Int 2006;229:701-708.
- Imose M, Nagaki M, Kimura K, et al. Leflunomide protects from T-cell-mediated liver injury in mice through linhibition of nuclear factor kappa β. Hepatology 2004;40:1160-1169.
- Latchoumycandane C, Seah QM, Tan RC, Sattabongkot J, Beerheide W, Boelsterli UA. Leflunomide or A77 1726 protect from acetaminophen-induced cell injury through inhibition of JNK-mediated mitochondrial permeability transition in immortalized human hepatocytes. Toxicol Apol Parmacol 2006;217:125-133.
- Hall PD, Jenner MA, Ahern MJ. Hepatotoxicity in a rat model caused by orally administered methotrexate. Hepatology 1991;14:906-910.
- 29. Mackay IR. Hepatoimmunology: A perspective. Immunol Cell Biol 2002;80:36-44.
- Muriel P. NF-kappaB in liver diseases: a target for drug therapy. J Appl Toxicol 2009;29:91-100.
- Perez-Alvarez V, Bobadilla RA, Muriel P. Structure-hepatoprotective activity relationship of 3,4-dihydroxycinnamic acid (caffeic acid) derivatives. J Appl Toxicol 2001;21:527-531.
- Bruck R, Schey R, Aeed H, Hochman A, Genina O, Pines M. A protective effect of pyrrolidine dithiocarbamate in a rat model of liver cirrhosis. Liver Int 2004;24:169-176.
- Chávez E, Reyes-Gordillo KR, Segovia J, et al. Resveratrol prevents fibrosis, NF-kappaB activation and TGF-beta increases induced by chronic CCl4 treatment in rats. J Appl Toxicol 2008;28:35-43.
- Muriel P, Mourelle M. Prevention by silymarin of membrane alterations in acute CC14 liver damage. J Appl Toxicol 1990;10:275-279.
- Muriel P, Rivera-Espinoza Y. Beneficial drugs for liver diseases. J Appl Toxicol 2008;28:93-103.
- 36.Khafaga AF, EI-Sayed YS. Spirulina ameliorates methotrexate hepatotoxicity via antioxidant, immune stimulation, and proinflammatory cytokines and apoptotic proteins modulation.Life Sci 2018;196:9-17.
- Mehrzadi S, Fatemi I, Esmaeilizadeh M. Ghaznavi H, Kalantar H, Goudarzi M. Hepatoprotective effect of berberine against methotrexate induced liver toxicity in rats. Biomed Pharmacother 2018;97:233-239.
- Bilasy SE, Essawy SS, Mandour MF, Ali EA, Zaitone SA. Myelosuppressive and hepatotoxic potential of leflunomide and methotrexate combination in a rat model of rheumatoid arthritis. Pharmacol Rep 2015;67:102-114.
- Curtis JR, Beukelman T, Onofrei A, et al. Elevated liver enzyme tests among patients with rheumatoid arthritis or psoriatic arthritis treated with methotrexate and/or leflunomide. Ann Rheum Dis 2010;69:43-47.